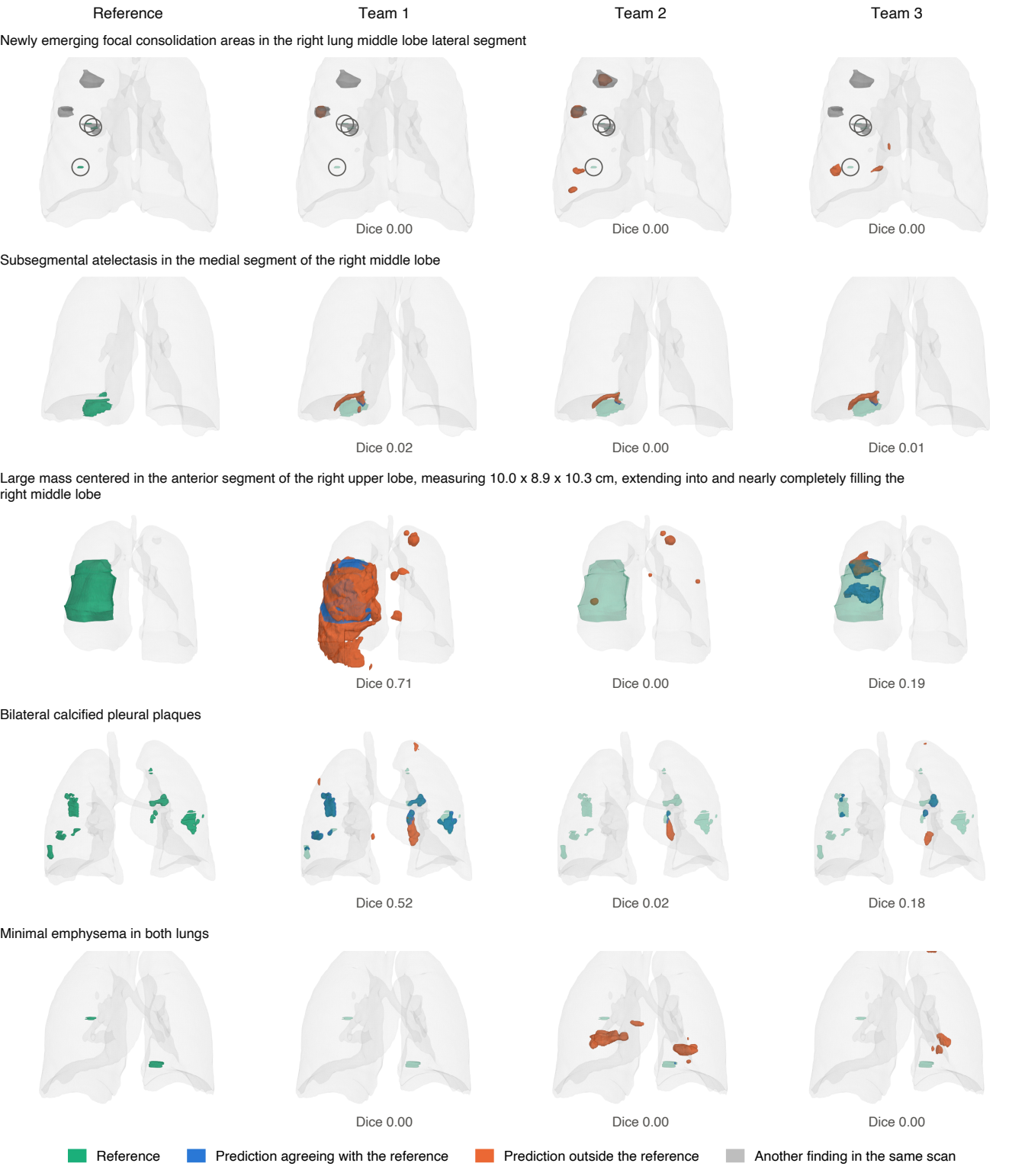

Reference
Team 1
Team 2
Team 3
Newly emerging focal consolidation areas in the right lung middle lobe lateral segment
Dice 0.00
Dice 0.00
Dice 0.00
Subsegmental atelectasis in the medial segment of the right middle lobe
Dice 0.02
Dice 0.00
Dice 0.01
Large mass centered in the anterior segment of the right upper lobe, measuring 10.0 x 8.9 x 10.3 cm, extending into and nearly completely filling the right middle lobe
Dice 0.71
Dice 0.00
Dice 0.19
Bilateral calcified pleural plaques
Dice 0.52
Dice 0.02
Dice 0.18
Minimal emphysema in both lungs
Dice 0.00
Dice 0.00
Dice 0.00
Reference
Prediction agreeing with the reference
Prediction outside the reference
Another finding in the same scan