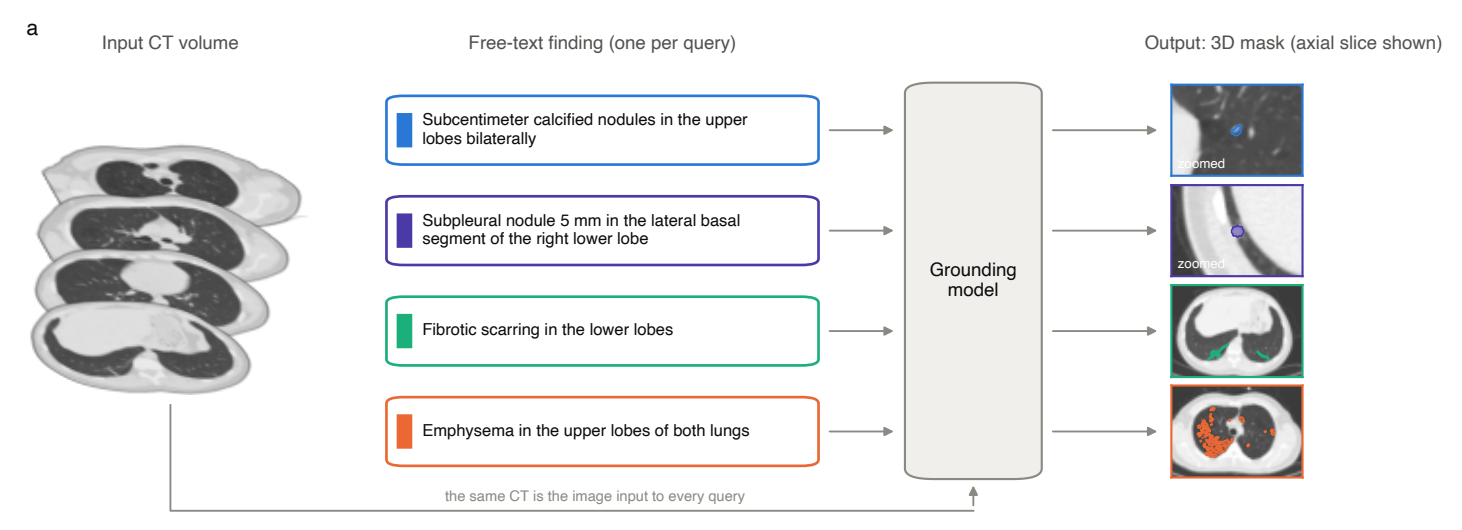

a
Input CT volume
Free-text finding (one per query)
Output: 3D mask (axial slice shown)
Subcentimeter calcified nodules in the upper lobes bilaterally
Subpleural nodule 5 mm in the lateral basal segment of the right lower lobe
Fibrotic scarring in the lower lobes
Emphysema in the upper lobes of both lungs
Grounding model
zoomed
zoomed
the same CT is the image input to every query