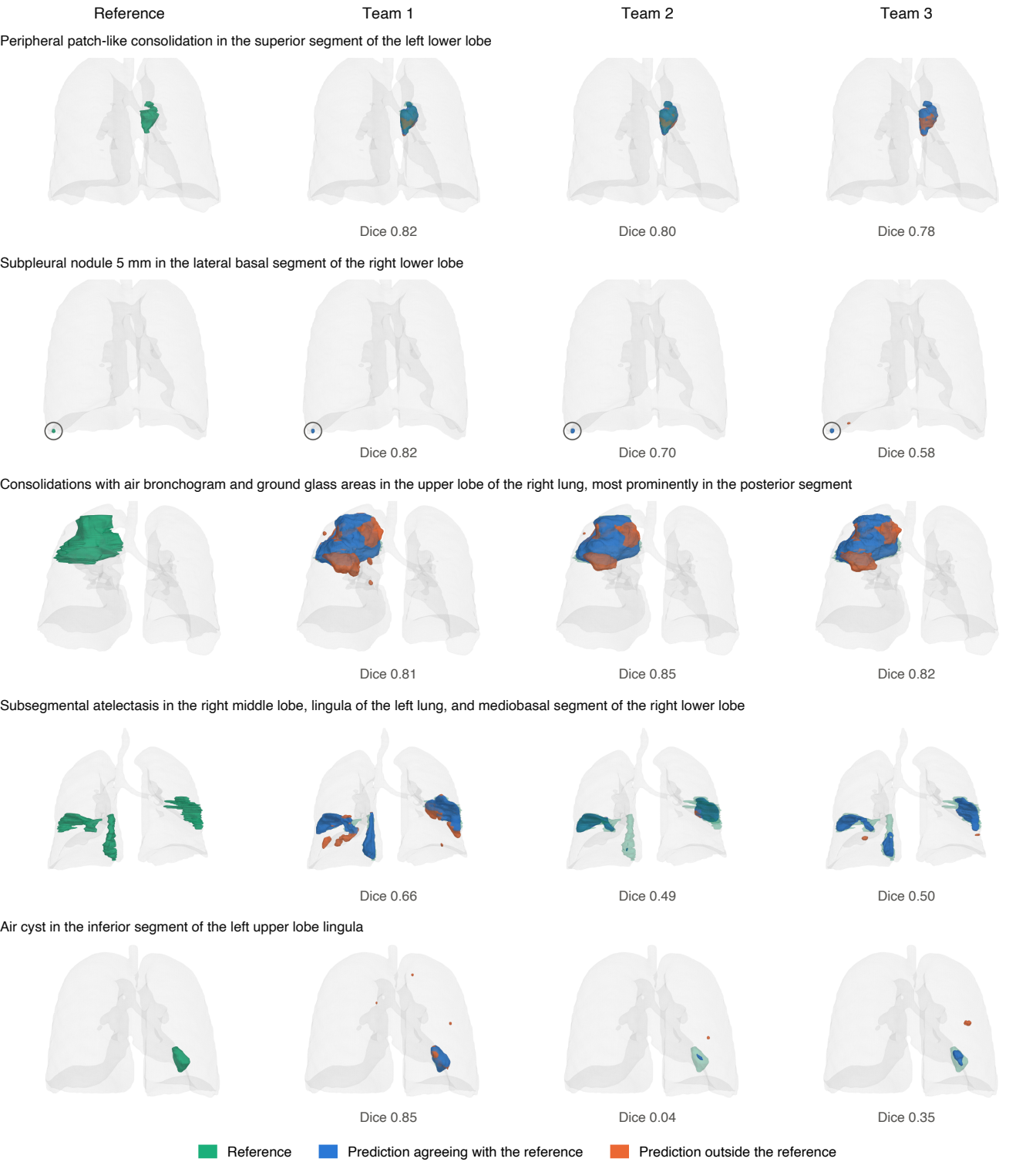

Reference
Team 1
Team 2
Team 3
Peripheral patch-like consolidation in the superior segment of the left lower lobe
Dice 0.82
Dice 0.80
Dice 0.78
Subpleural nodule 5 mm in the lateral basal segment of the right lower lobe
Dice 0.82
Dice 0.70
Dice 0.58
Consolidations with air bronchogram and ground glass areas in the upper lobe of the right lung, most prominently in the posterior segment
Dice 0.81
Dice 0.85
Dice 0.82
Subsegmental atelectasis in the right middle lobe, lingula of the left lung, and mediobasal segment of the right lower lobe
Dice 0.66
Dice 0.49
Dice 0.50
Air cyst in the inferior segment of the left upper lobe lingula
Dice 0.85
Dice 0.04
Dice 0.35
Reference
Prediction agreeing with the reference
Prediction outside the reference