

Healthcare Facilities Analysis Report

Country, State, City

▼

Facilities

▼

Patients

▼

Doctors

▼

Symptoms

▼

Treatments

▼

Visit_Date

▼

Drug_Name

▼

Tests

▼

All

▼

All

▼

All

▼

All

▼

All

▼

All

▼

1/7/2022

📅

12/28/2022

📅

All

▼

All

▼

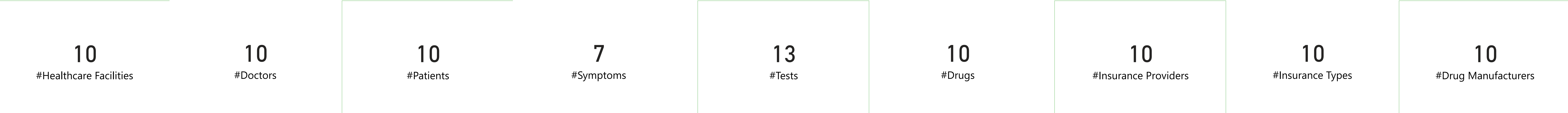

Distribution of Healthcare Facilities Worldwide

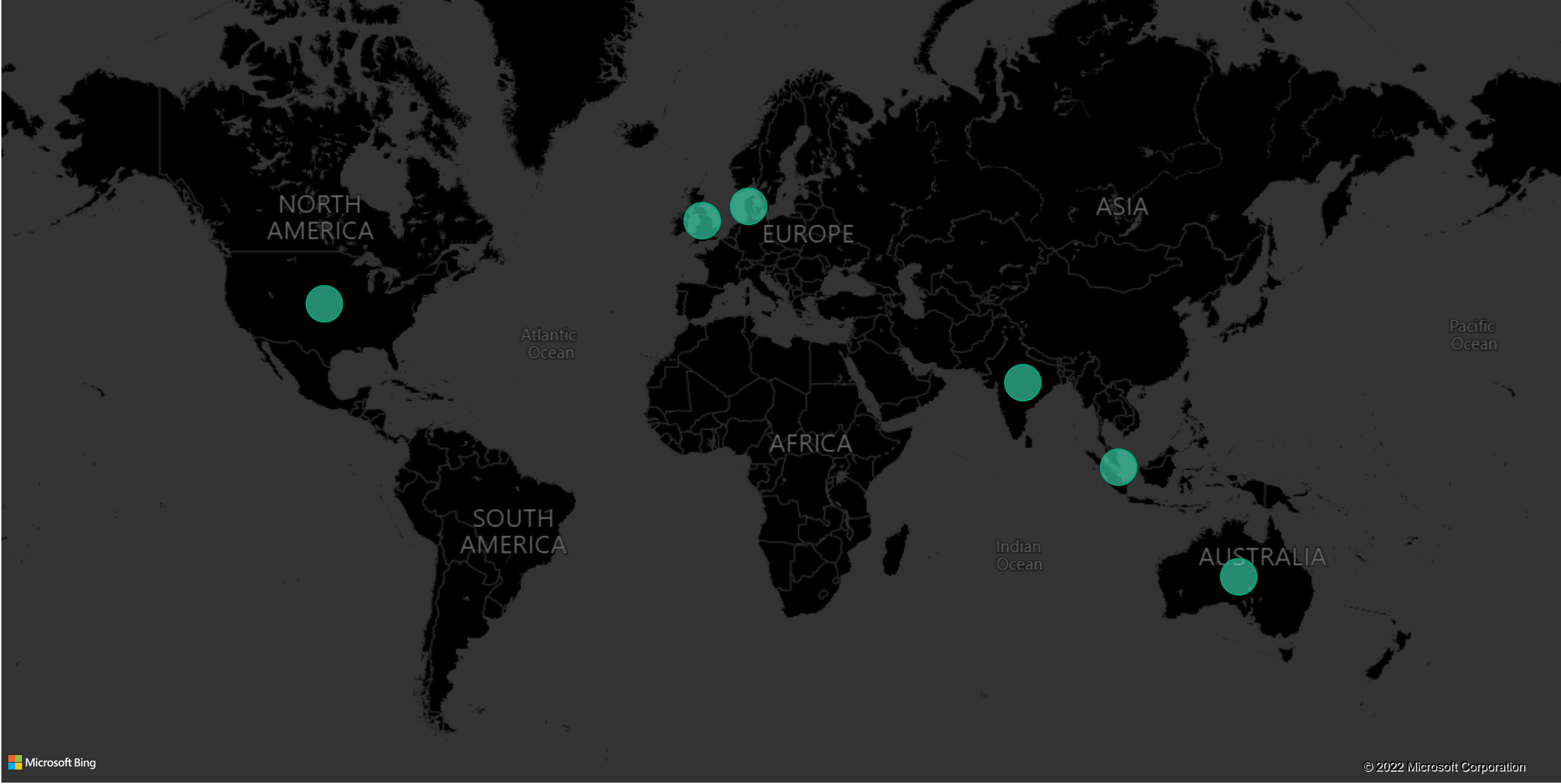

Distribution of Patients in Healthcare Facilities

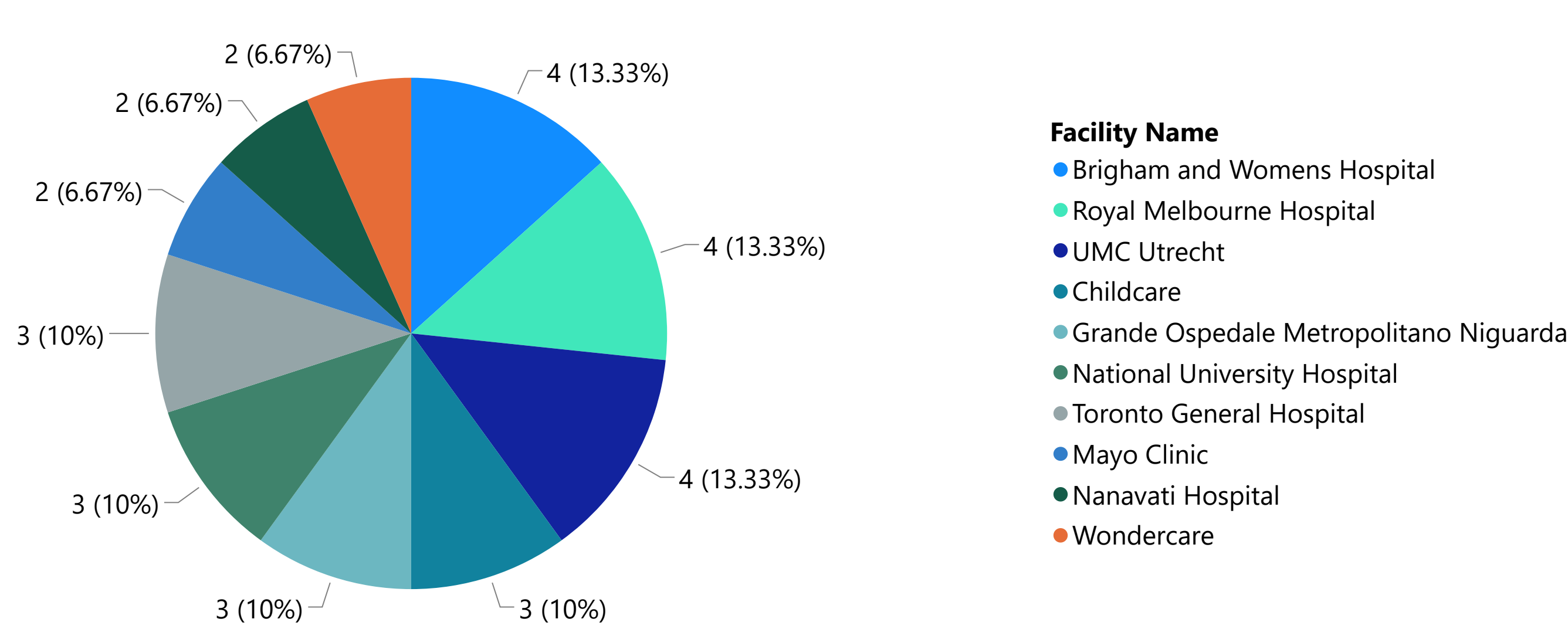

#No of Symptoms by Age Groups

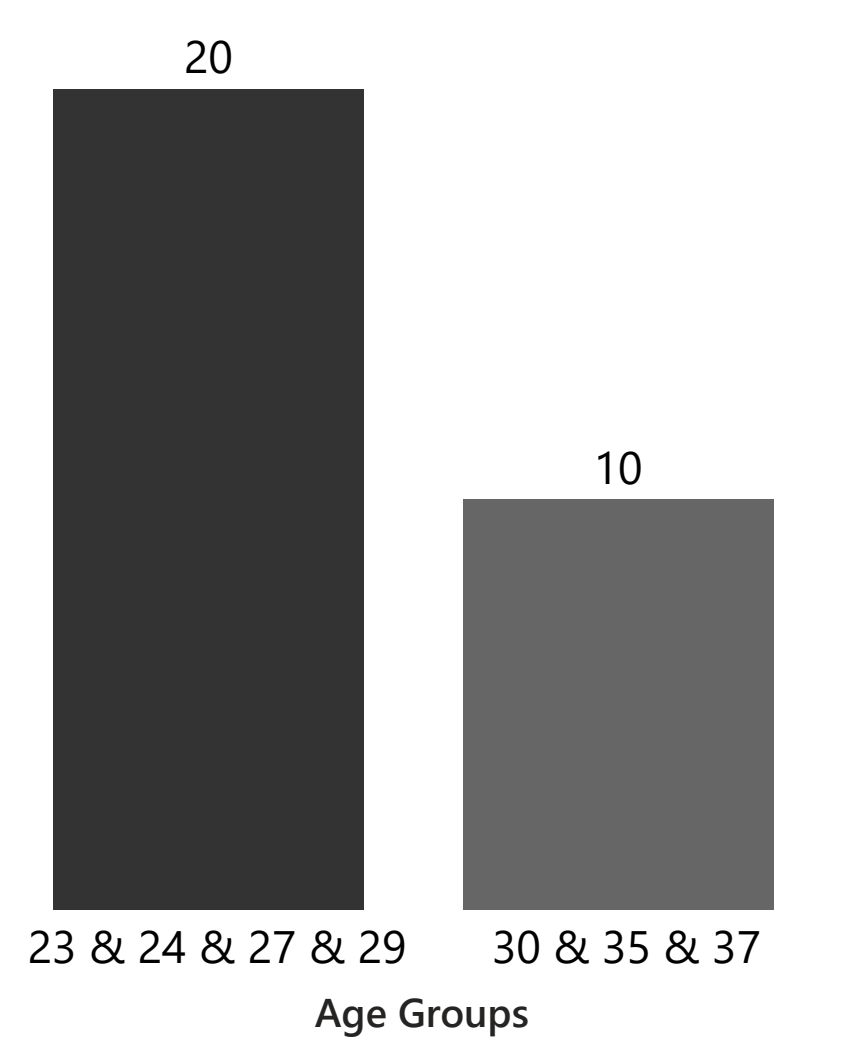

Distribution of Patients in Healthcare Facilities

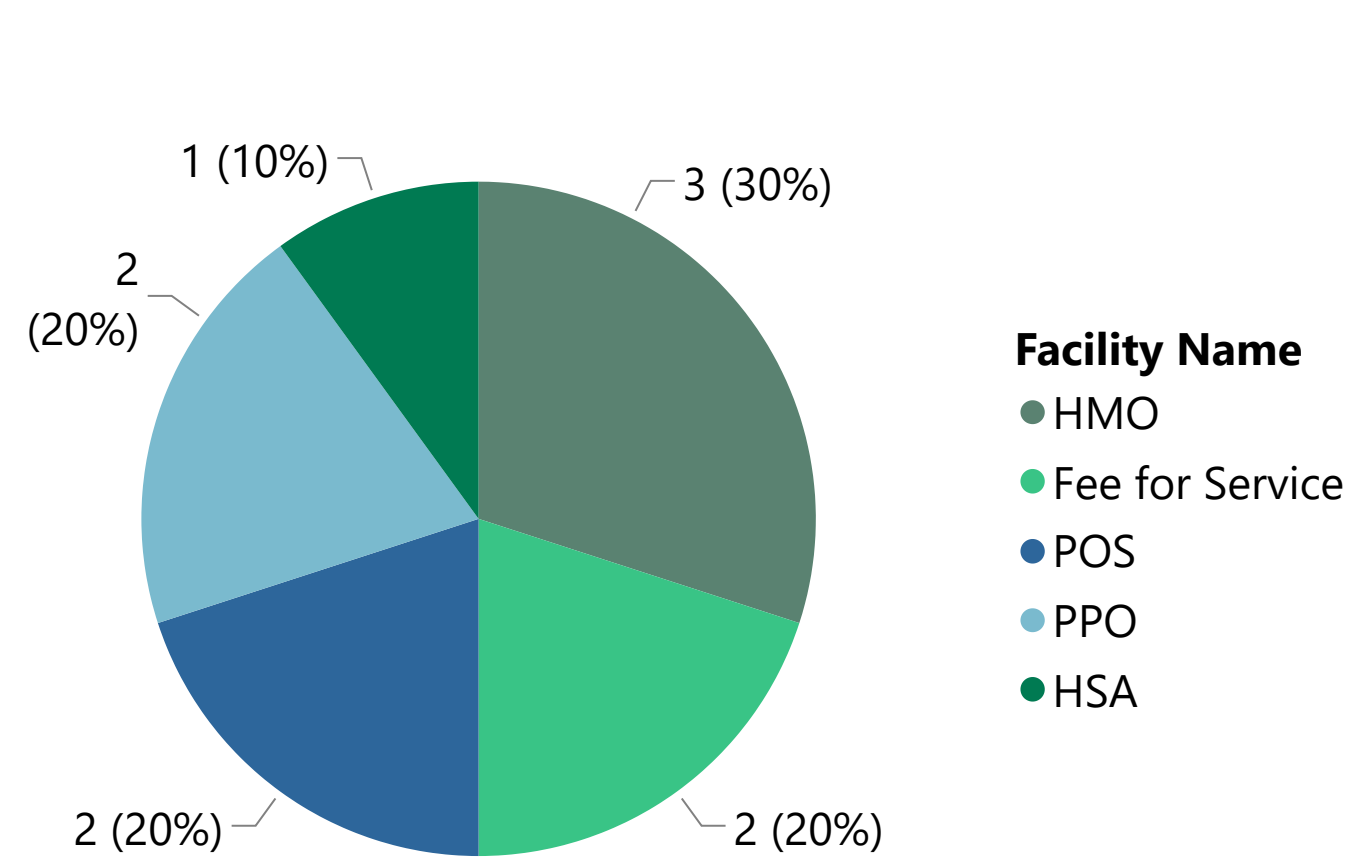

Distribution of Patients per Insurance Type

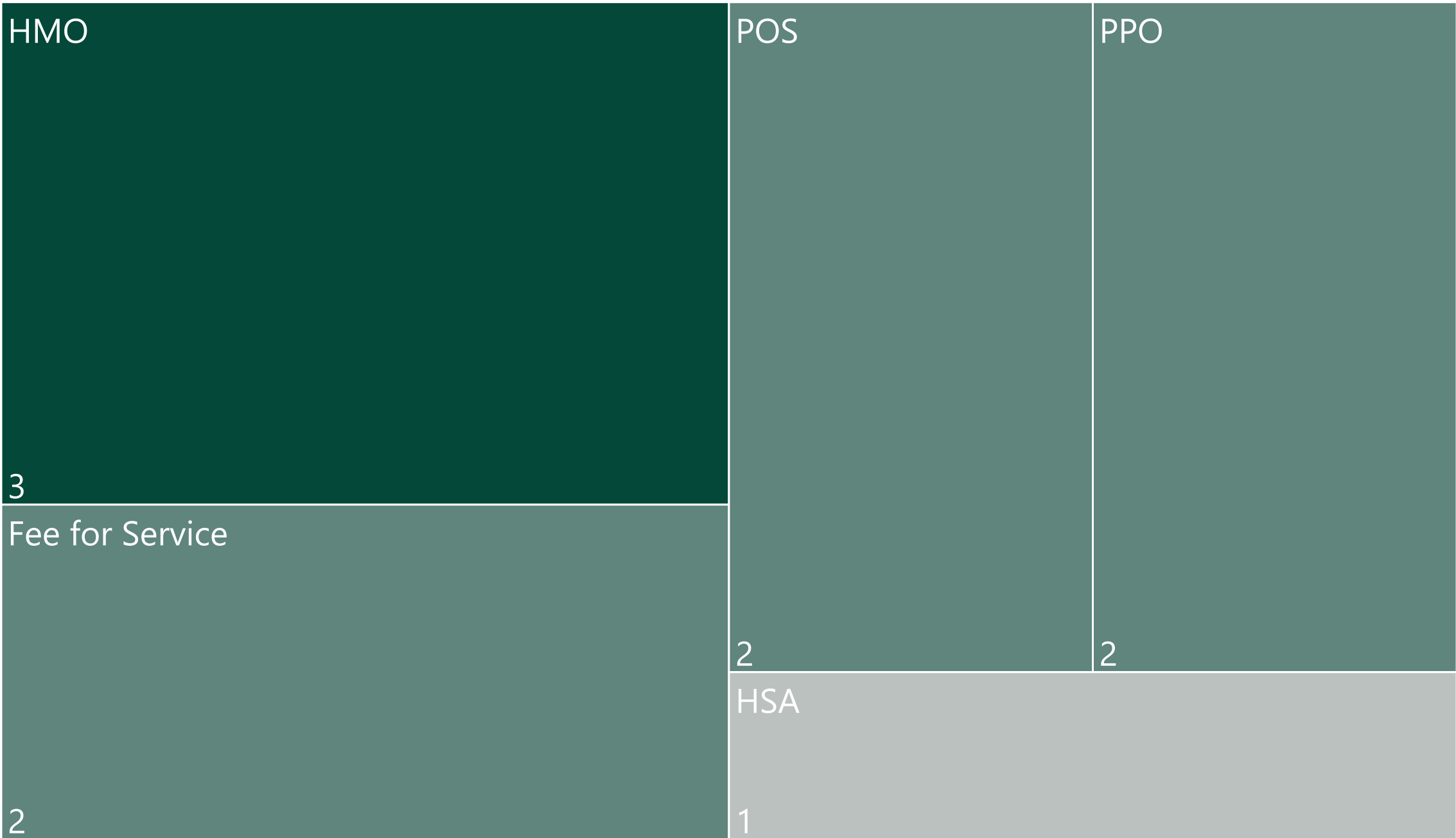

Comparison of Number of Patients by Severity

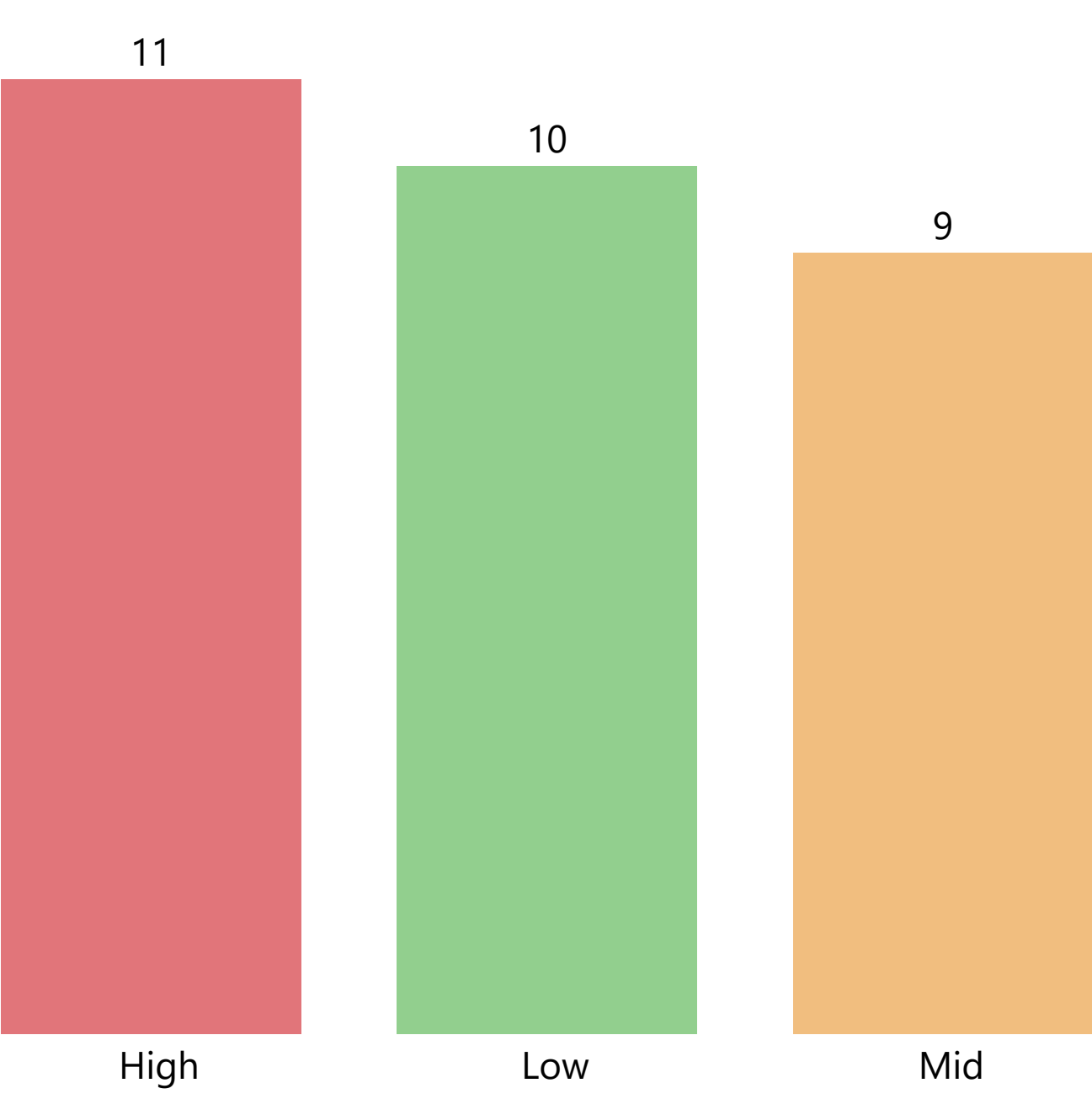

Trend of Patient Visits over Years

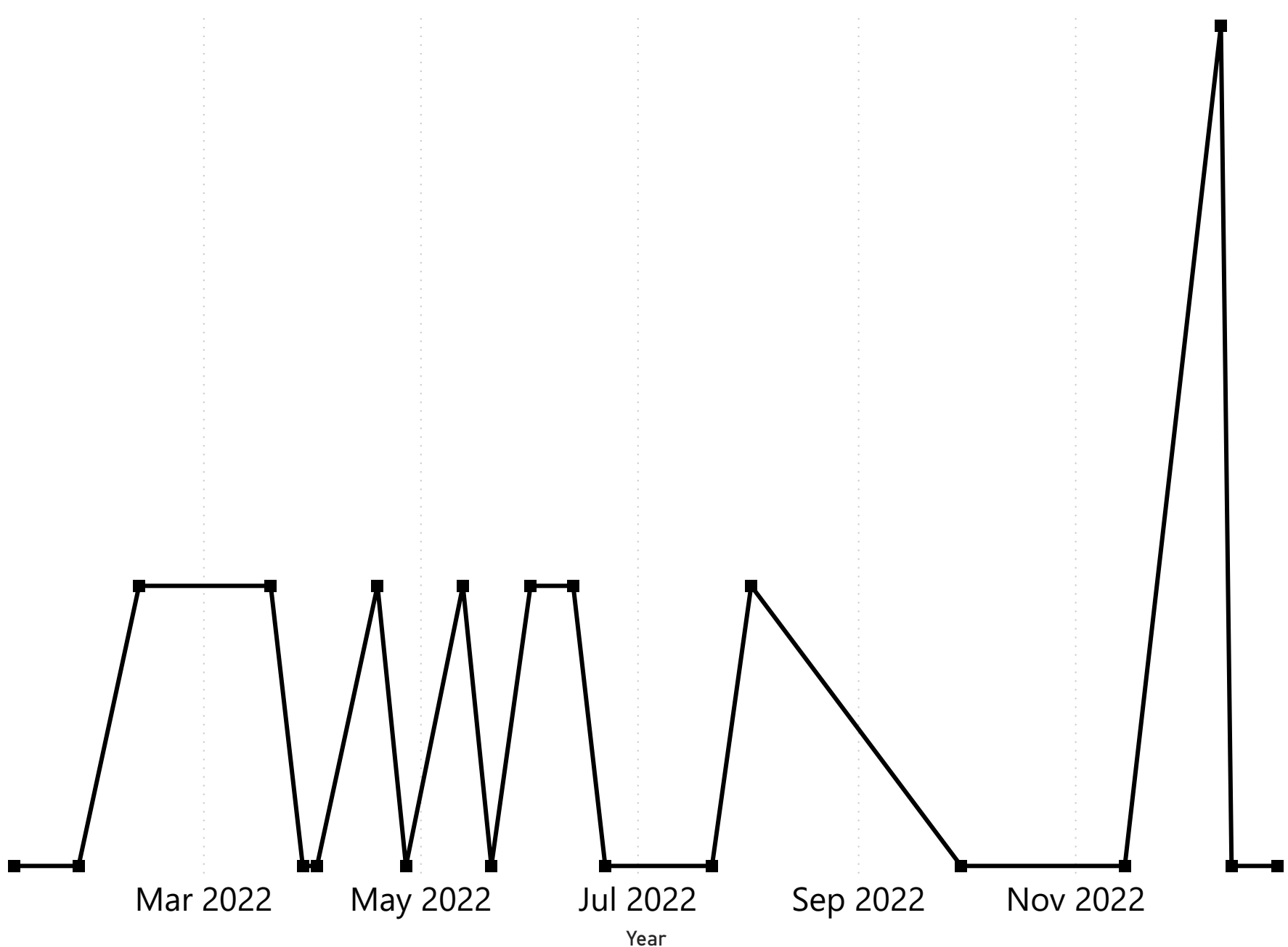

Comparison of Drugs across Symptoms

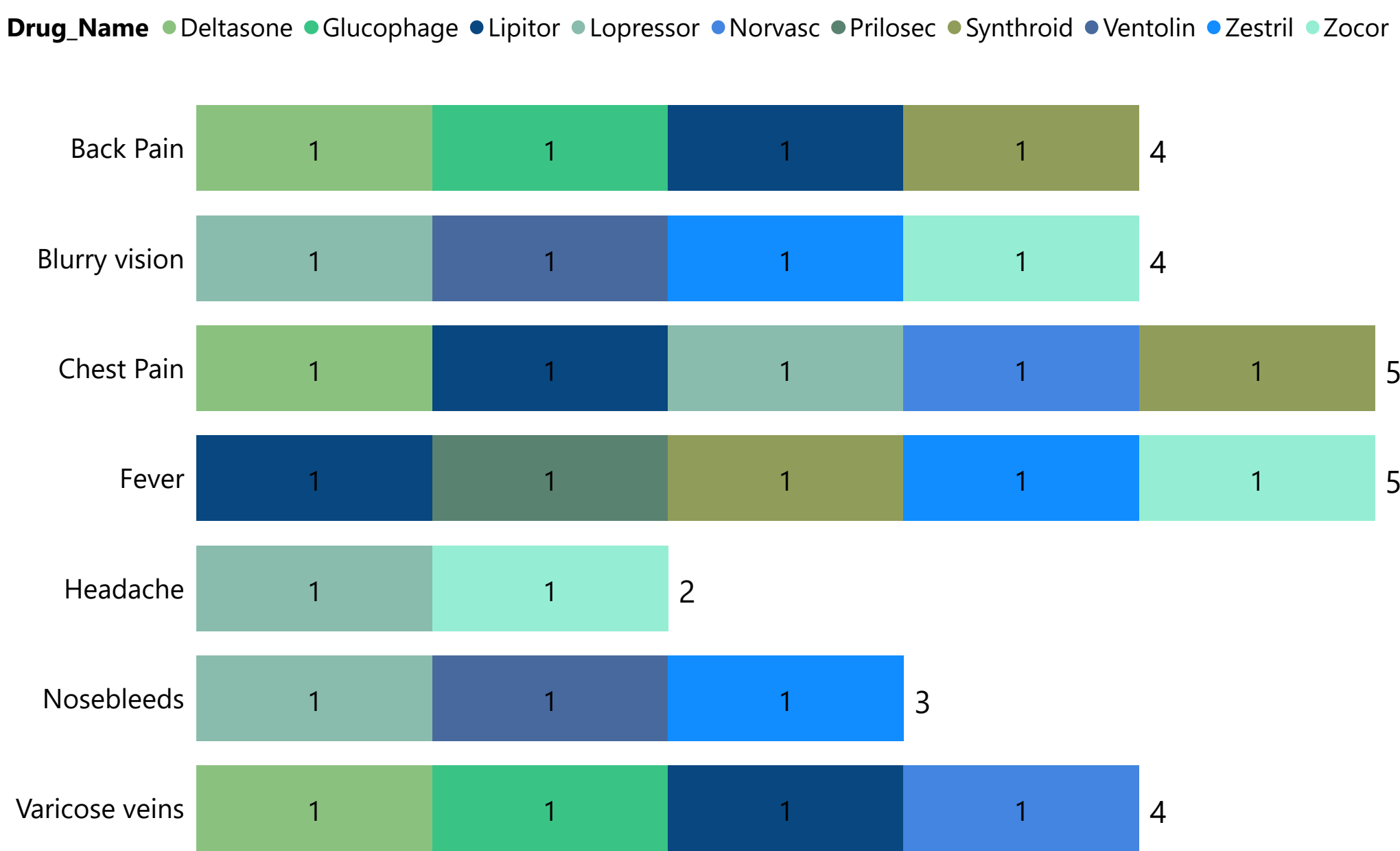



Healthcare Facilities Detailed Report

Country, State, City

Facilities

Patients

Doctors

Symptoms

Treatments

Visit_Date

Drug_Name

Tests

All

All

All

All

All

All

1/7/2022

12/28/2022

All

All

Patient Name	Age	Symptom	Country	Gender	Facility_Name	Doctor_Name	Drug Name	Test Name	Test Category	Results	Report_Date
Roy Bing	30	Fever	UK	Male	Wondercare	Chin Yen	Zestril	Bone membrane	X-Ray	Negative	12/17/2022
Roy Bing	30	Varicose veins	UK	Male	UMC Utrecht	Paul Dewane	Deltasone	Bone membrane	X-Ray	Negative	01/27/2022
Ronie Jones	23	Headache	USA	Male	Brigham and Womens Hospital	John Marshall	Lopressor	CT-Scan	Sonography	Positive	06/02/2022
Ronie Jones	23	Nosebleeds	USA	Male	Royal Melbourne Hospital	Plank Oto	Lopressor	EEG	Sonography	Negative	08/05/2022
Ronie Jones	23	Varicose veins	USA	Male	Grande Ospedale Metropolitano Niguarda	Manuel Ani	Glucophage	Bone membrane	X-Ray	Positive	12/17/2022
Rishi Kumar	24	Blurry vision	India	Male	Royal Melbourne Hospital	Plank Oto	Lopressor	lipid panel (cholesterol test)	Blood Test	Negative	06/15/2022
Rishi Kumar	24	Headache	India	Male	UMC Utrecht	Paul Dewane	Zocor	CT-Scan	Sonography	Negative	04/21/2022
Rishi Kumar	24	Nosebleeds	India	Male	Nanavati Hospital	Maria Dmello	Zestril	EEG	Sonography	Positive	03/30/2022
Rishi Kumar	24	Varicose veins	India	Male	UMC Utrecht	Paul Dewane	Norvasc	Bone membrane	X-Ray	Negative	01/09/2022
Rick Johnson	35	Blurry vision	USA	Non-Binary	National University Hospital	Parthiv Patel	Ventolin	lipid panel (cholesterol test)	Blood Test	Negative	10/01/2022
Rick Johnson	35	Blurry vision	USA	Non-Binary	Brigham and Womens Hospital	John Marshall	Zestril	lipid panel (cholesterol test)	Blood Test	Positive	11/17/2022
Rick Johnson	35	Fever	USA	Non-Binary	Royal Melbourne Hospital	Plank Oto	Prilosec	Covid-19	Covid Test	Positive	03/22/2022
Peter Mcdonald	37	Back Pain	Italy	Male	Toronto General Hospital	Green Field	Deltasone	Bone membrane	X-Ray	Positive	05/15/2022
Peter Mcdonald	37	Back Pain	Italy	Male	Childcare	Quincy Joseph	Synthroid	Bone membrane	X-Ray	Negative	12/15/2022
Peter Mcdonald	37	Fever	Italy	Male	Brigham and Womens Hospital	John Marshall	Zocor	Chest Xray	X-Ray	Positive	04/22/2022
Mark Kelter	30	Blurry vision	France	Male	Nanavati Hospital	Maria Dmello	Zocor	lipid panel (cholesterol test)	Blood Test	Negative	03/22/2022
Mark Kelter	30	Chest Pain	France	Male	Wondercare	Chin Yen	Norvasc	Chest Xray	X-Ray	Positive	12/16/2022
Justin Timberlake	24	Back Pain	USA	Male	Grande Ospedale Metropolitano Niguarda	Manuel Ani	Glucophage	Bone membrane	X-Ray	Negative	02/15/2022
Justin Timberlake	24	Chest Pain	USA	Male	Royal Melbourne Hospital	Plank Oto	Lopressor	Chest Xray	X-Ray	Positive	04/04/2022
Julie Geller	29	Back Pain	Ireland	Female	National University Hospital	Parthiv Patel	Deltasone	Bone membrane	X-Ray	Negative	06/24/2022
Julie Geller	29	Back Pain	Ireland	Female	Mayo Clinic	Mike Pearl	Lipitor	Bone membrane	X-Ray	Negative	12/30/2022
Julie Geller	29	Chest Pain	Ireland	Female	National University Hospital	Parthiv Patel	Synthroid	Chest Xray	X-Ray	Positive	02/14/2022
Julie Geller	29	Fever	Ireland	Female	Toronto General Hospital	Green Field	Prilosec	Covid-19	Covid Test	Positive	05/23/2022
John Smith	27	Chest Pain	Germany	Male	Toronto General Hospital	Green Field	Deltasone	Chest Xray	X-Ray	Positive	07/24/2022
John Smith	27	Chest Pain	Germany	Male	Mayo Clinic	Mike Pearl	Lipitor	Chest Xray	X-Ray	Positive	04/29/2022
John Smith	27	Fever	Germany	Male	Brigham and Womens Hospital	John Marshall	Lipitor	Covid-19	Covid Test	Positive	12/15/2022
Jhanvi Shetty	23	Fever	India	Female	Childcare	Quincy Joseph	Synthroid	Covid-19	Covid Test	Positive	08/04/2022
Jhanvi Shetty	23	Headache	India	Female	UMC Utrecht	Paul Dewane	Zocor	CT-Scan	Sonography	Negative	05/15/2022
Jhanvi Shetty	23	Nosebleeds	India	Female	Childcare	Quincy Joseph	Ventolin	EEG	Sonography	Negative	06/03/2022
Jhanvi Shetty	23	Varicose veins	India	Female	Grande Ospedale Metropolitano Niguarda	Manuel Ani	Lipitor	Bone membrane	X-Ray	Positive	06/16/2022

Year	Back Pain	Cough	Diabetes	Fever	Headache	Hypertension	Leg Symptoms	Pneumonia	Total
2022	5	3	4	5	3	3	4	3	30
January							2		2
7							1		1
25							1		1
February	1	1							2
11	1	1							2
March			1	1		1			3
20			1	1					2
29						1			1
April		1			1			2	4
2		1							1
19					1			1	2
27								1	1
May	1			1	1				3
June	1		1		1	1	1		5
July		1							1
August				1		1			2
2				1		1			2
September			1						1
November			1						1
December	2			2			1	1	6
Total	5	3	4	5	3	3	4	3	30

Doctor_Name	Gender	Degree	License_Number	License_Expiration_Date	Status	Emp_End_Date	Emp_Start_Date	Phone_Number
Chin Yen	Male	MD	MD2301	11/02/2013	License Expired		07/09/2001	7672321123
Green Field	Female	DCM	DCD9051	10/02/2026	License Active	09/12/2024	09/12/2012	6521234212
John Marshall	Male	MBBS	CAR1232	02/01/2020	License Expired		02/12/2012	9872123421
Manuel Ani	Male	DMD	DMD0321	10/02/2023	License Active	11/28/2027	11/24/2000	9821233212
Maria Dmello	Female	DMD	DMD2351	10/02/2023	License Active		03/24/2021	8572212123
Mike Pearl	Male	DMD	DMD2211	10/15/2025	License Active		10/30/2018	8098213412
Parthiv Patel	Male	MD	MD5063	11/02/2026	License Active	01/12/2026	01/15/2006	8542134651
Paul Dewane	Male	MBBS	CAR2351	11/02/2020	License Expired	12/01/2028	11/12/2012	3399997791
Plank Oto	Non-Binary	DMD	DMD1022	04/02/2024	License Active	05/06/2023	12/12/2012	3682135276
Quincy Joseph	Female	DCM	DCM2021	12/02/2022	License Active		06/10/2022	8892342143