

X-ray Report

Info

Patient Name:	Abu Yani
Patient ID:	1001

Diagnosis:

Has a medium tumor

X-ray Image:

patient name

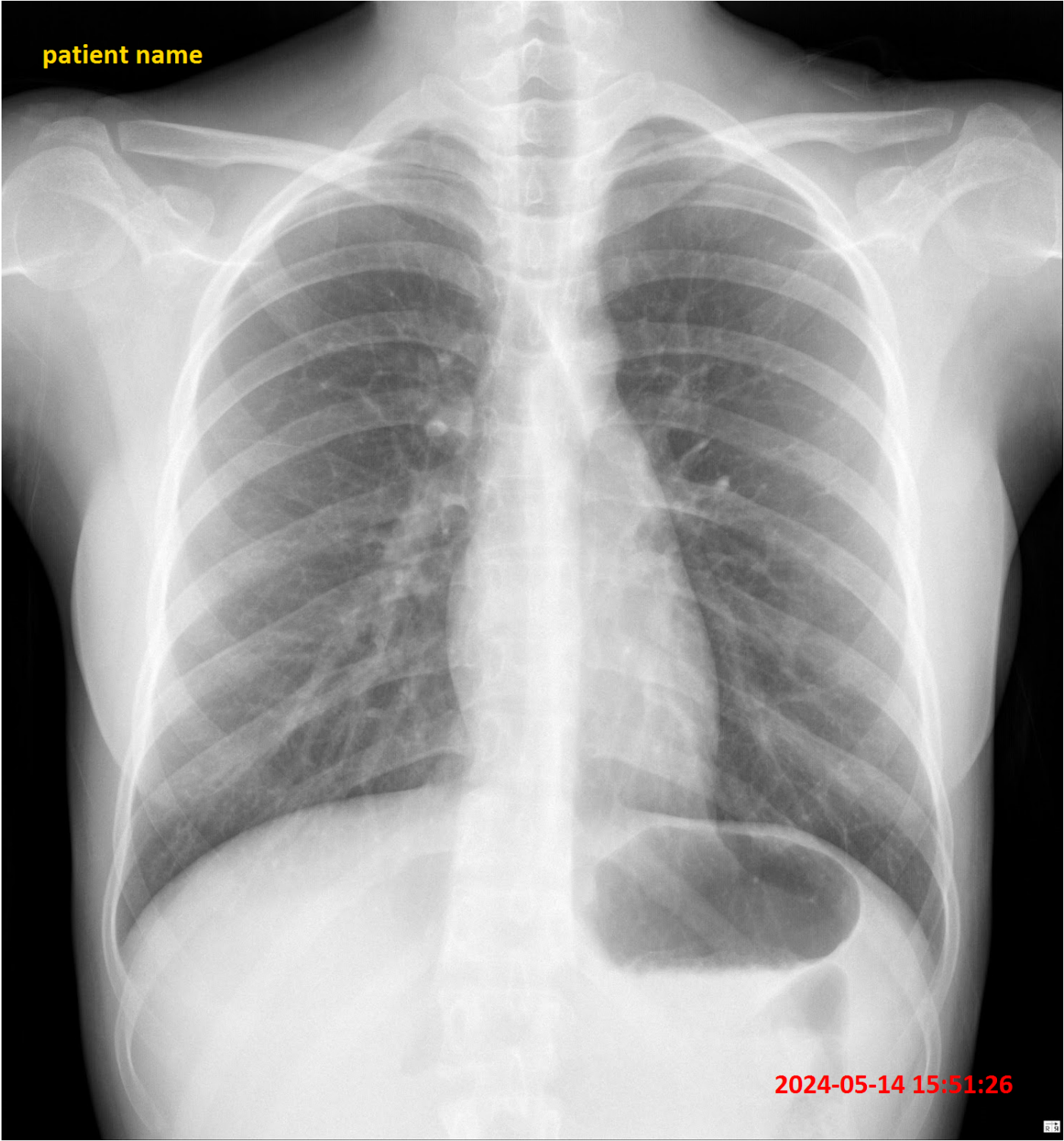

2024-05-14 15:51:26