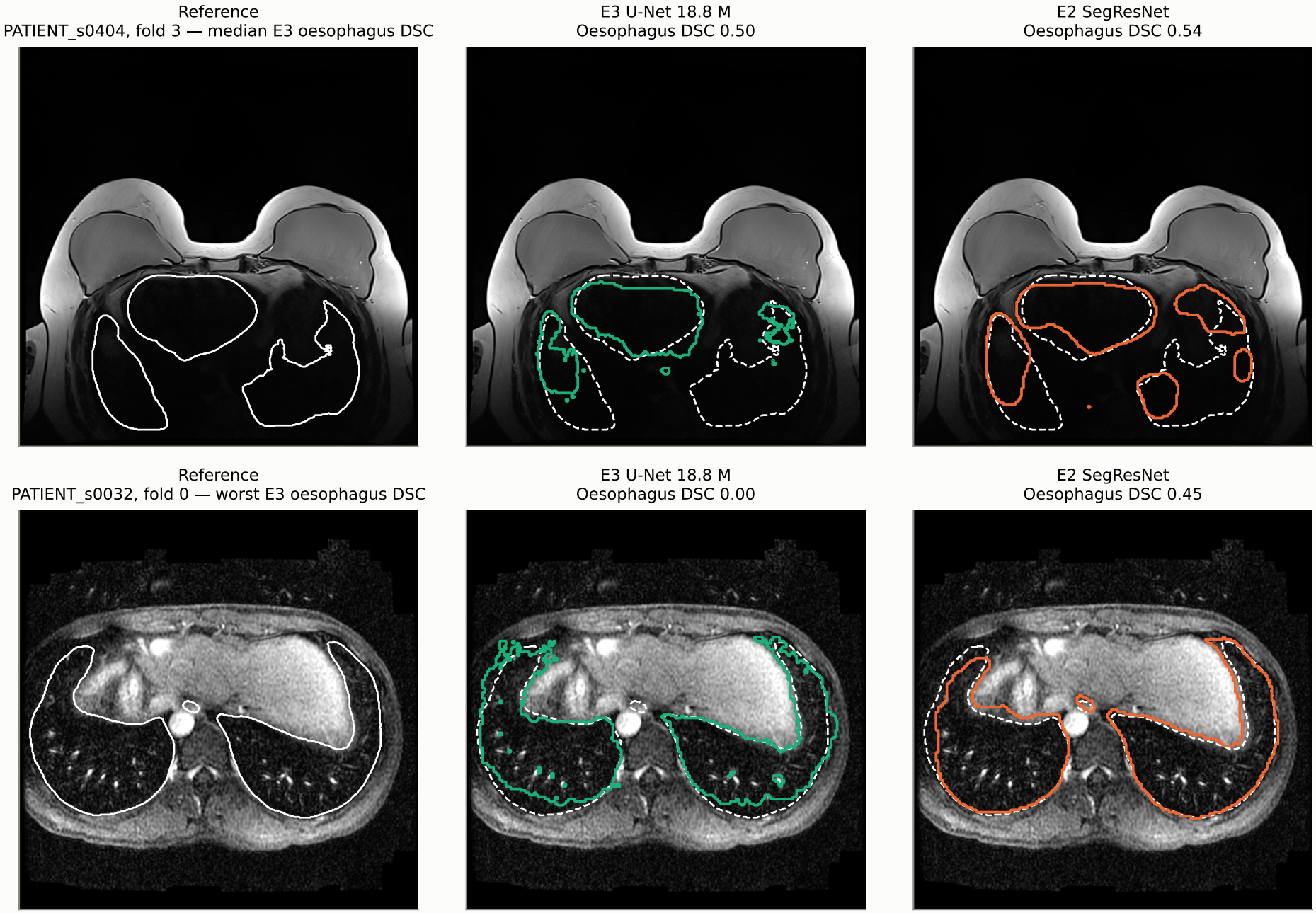


White: reference (dashed in prediction columns). Colour: model prediction (4 OAR). Axial slice through the centre of the reference oesophagus; display orientation not radiological.