RADIOLOGY DEPT - DIGITAL CHEST X-RAY (PA VIEW)

Patient: John Kumar | Radiodensity: Normal | Infiltrate: None



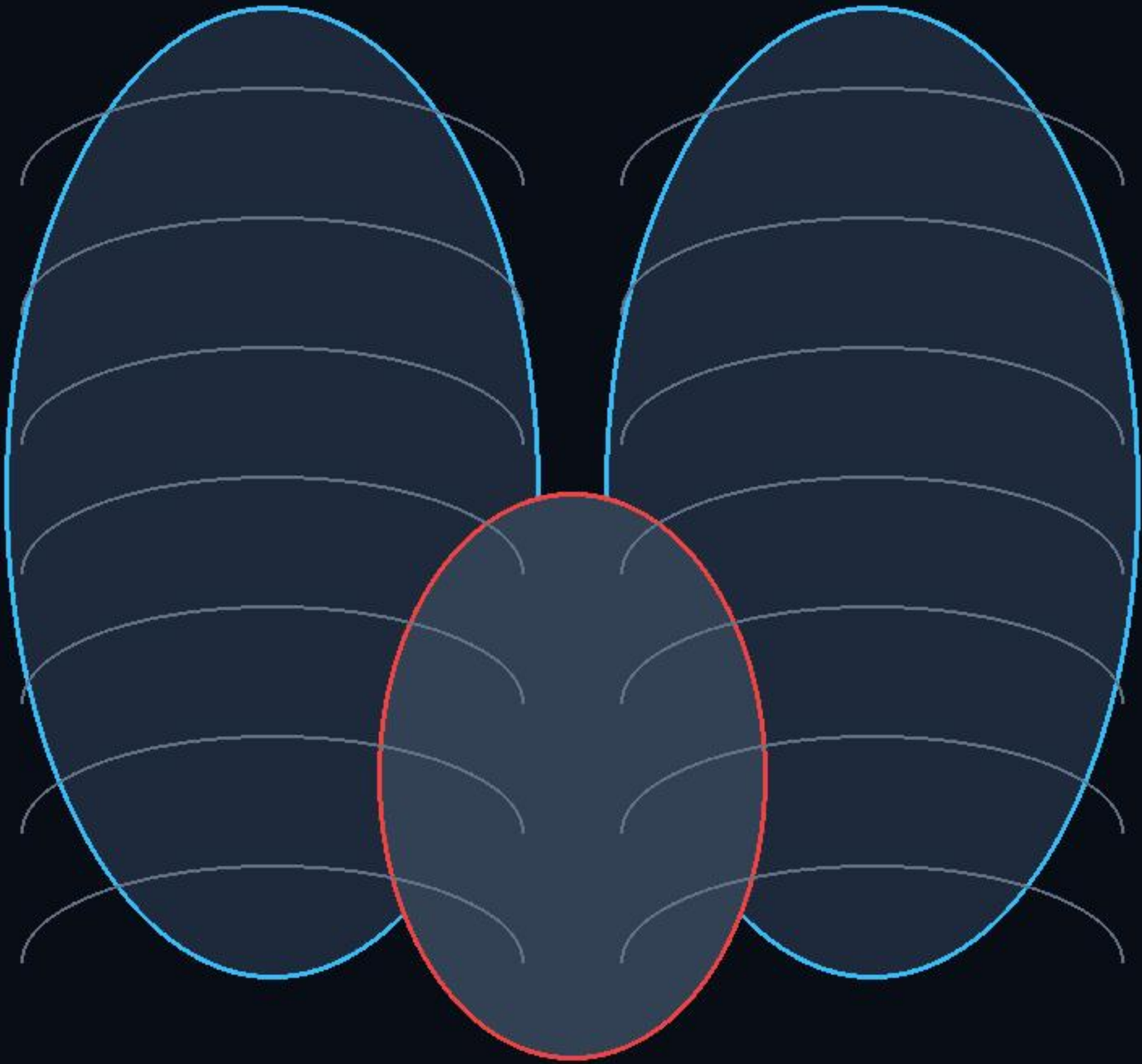

COMPUTER VISION RADIOLOGY FINDINGS:

- ☑ Lungs: Clear pulmonary fields. No focal opacity or consolidation.
- ☑ Heart Size: Normal Cardiothoracic Ratio (CTR < 0.50).
- ☑ Impression: Normal Posteroanterior Chest Radiograph.