

CLASIFICACIÓN DEL CÁNCER DEL TIPO DE CÁNCER DE MAMA POR MEDIO DE IMÁGENES RADIOGRÁFICAS

Jorge Zapata

400

300

200

100

0

Mama

Estomago

Colon

Cuello Utero

Hígado

Páncreas

Pulmón

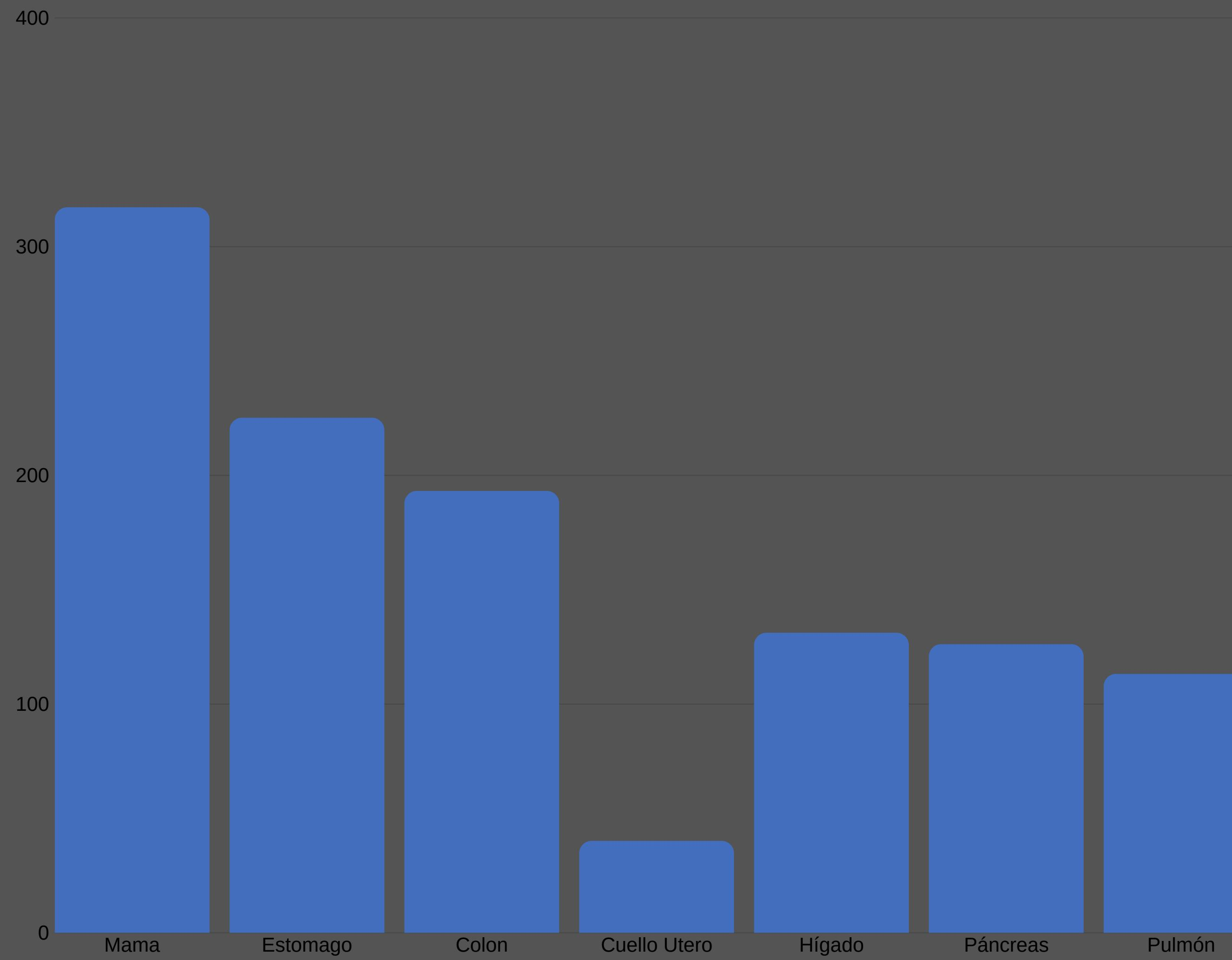

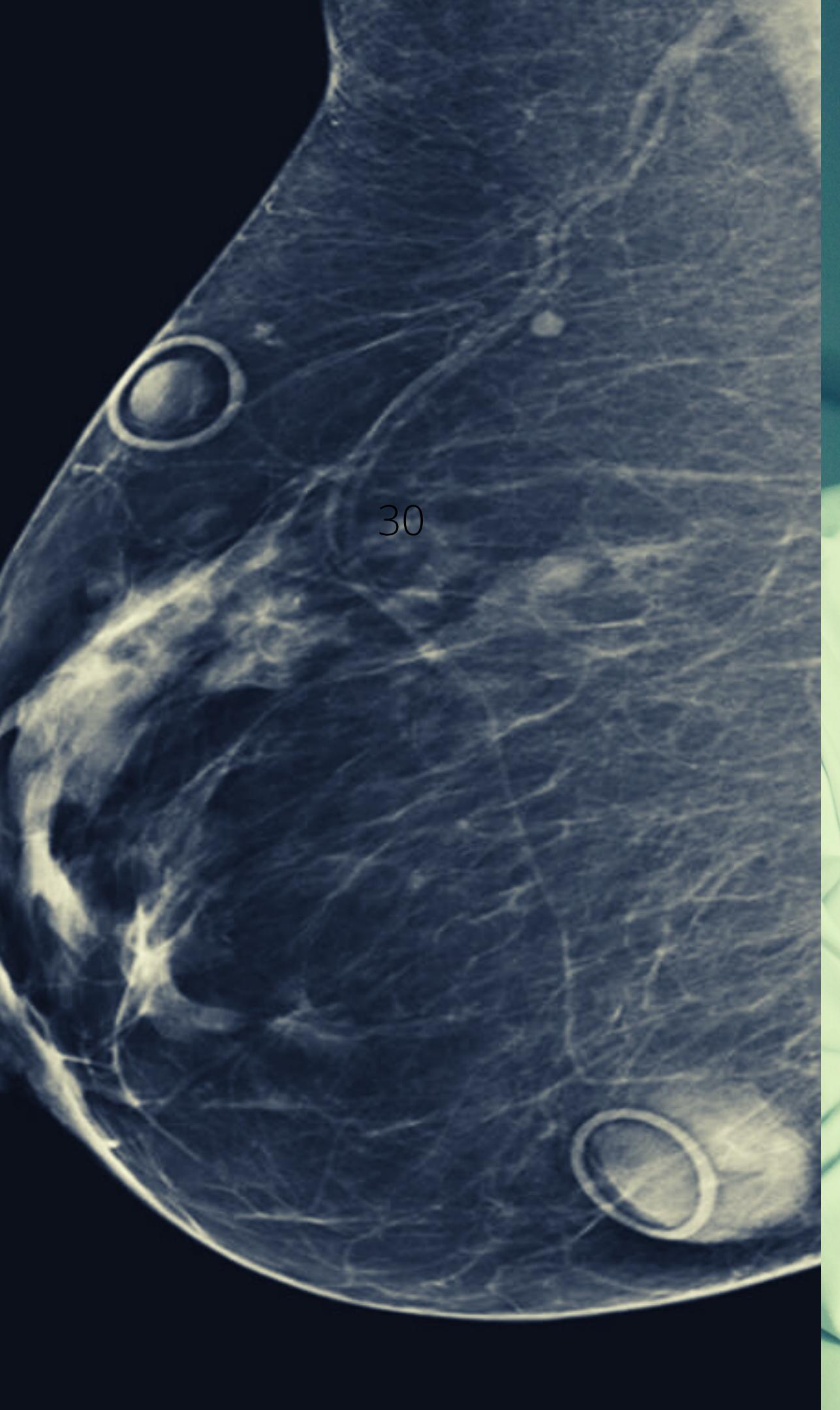

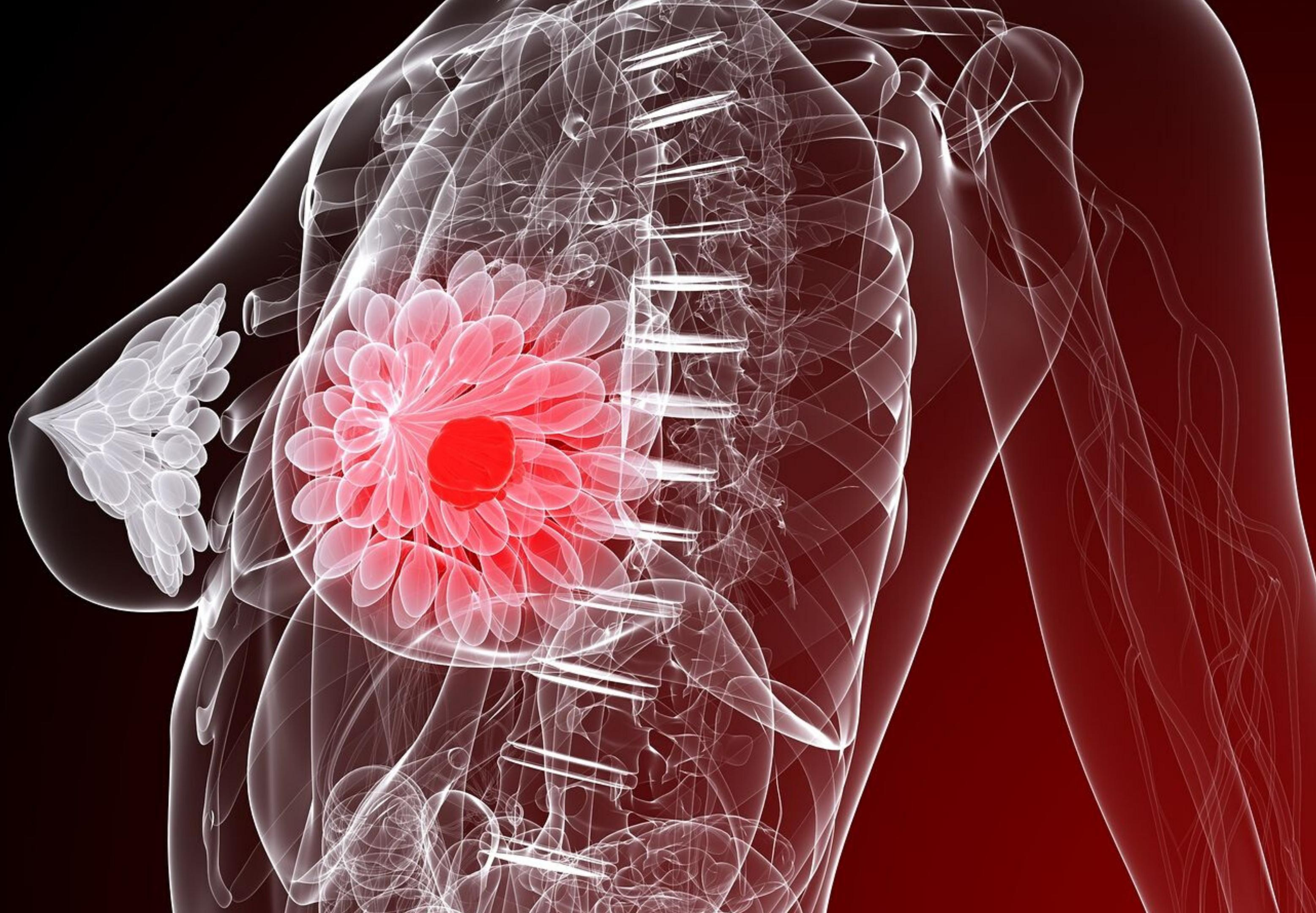

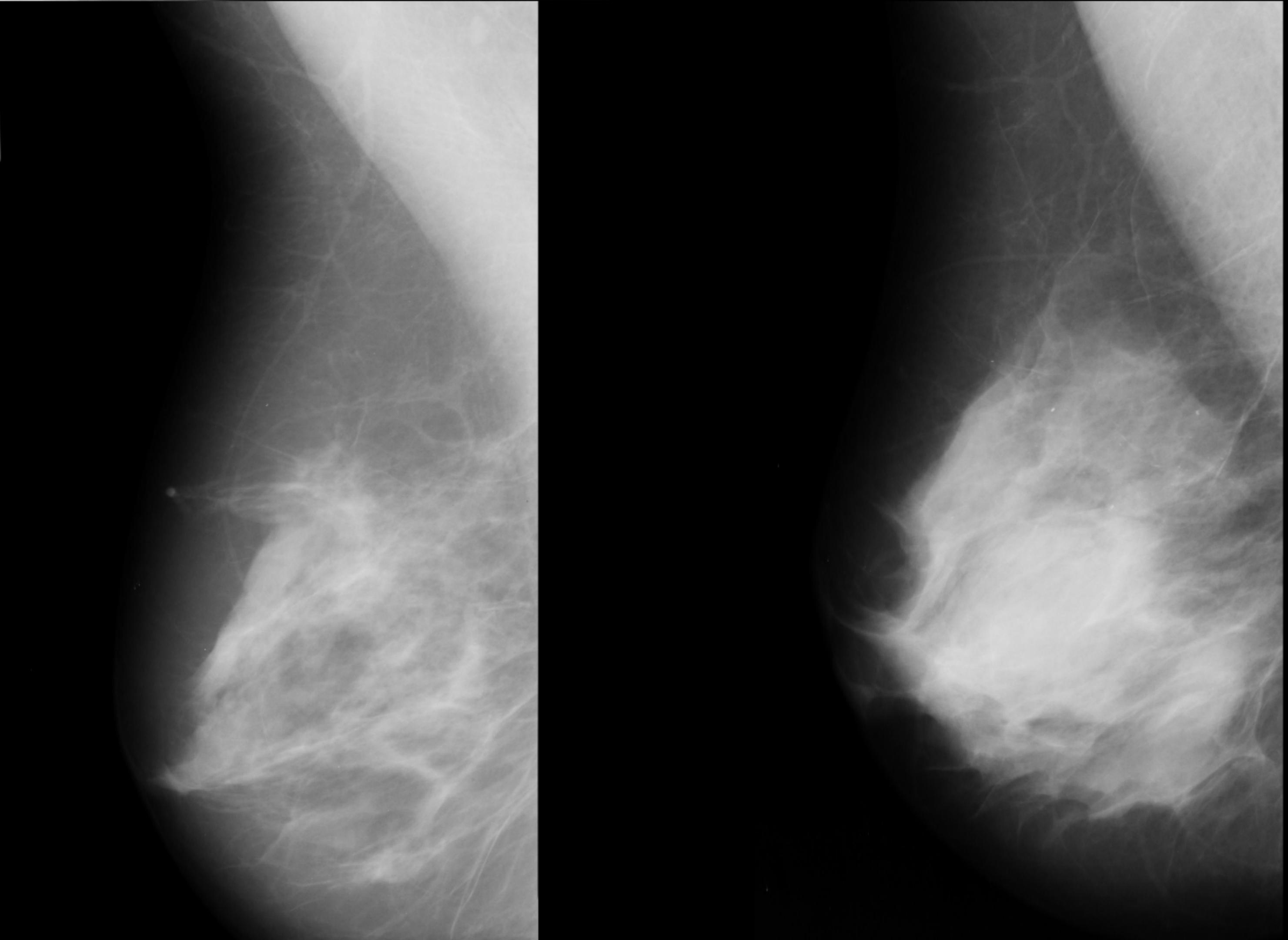

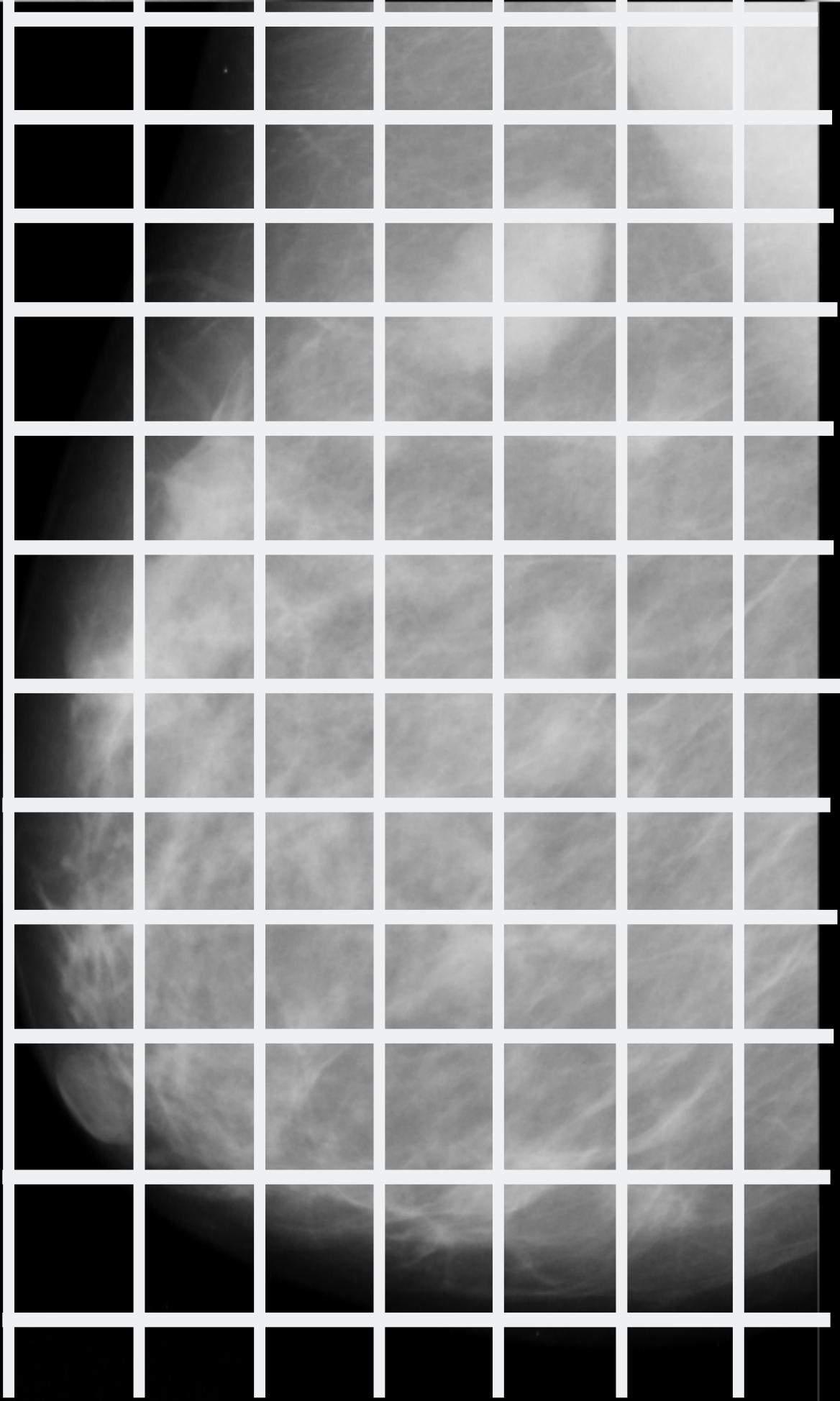

55	60	85	60	12	55	89	70	41	32
46	85	29	29	60	60	60			



45	78	14	12	23	98	...
----	----	----	----	----	----	-----

HISTOGRAMAS ORIENTADOS AL GRADIENTE

45	78	14	12	23	98	...
----	----	----	----	----	----	-----

HISTOGRAMA





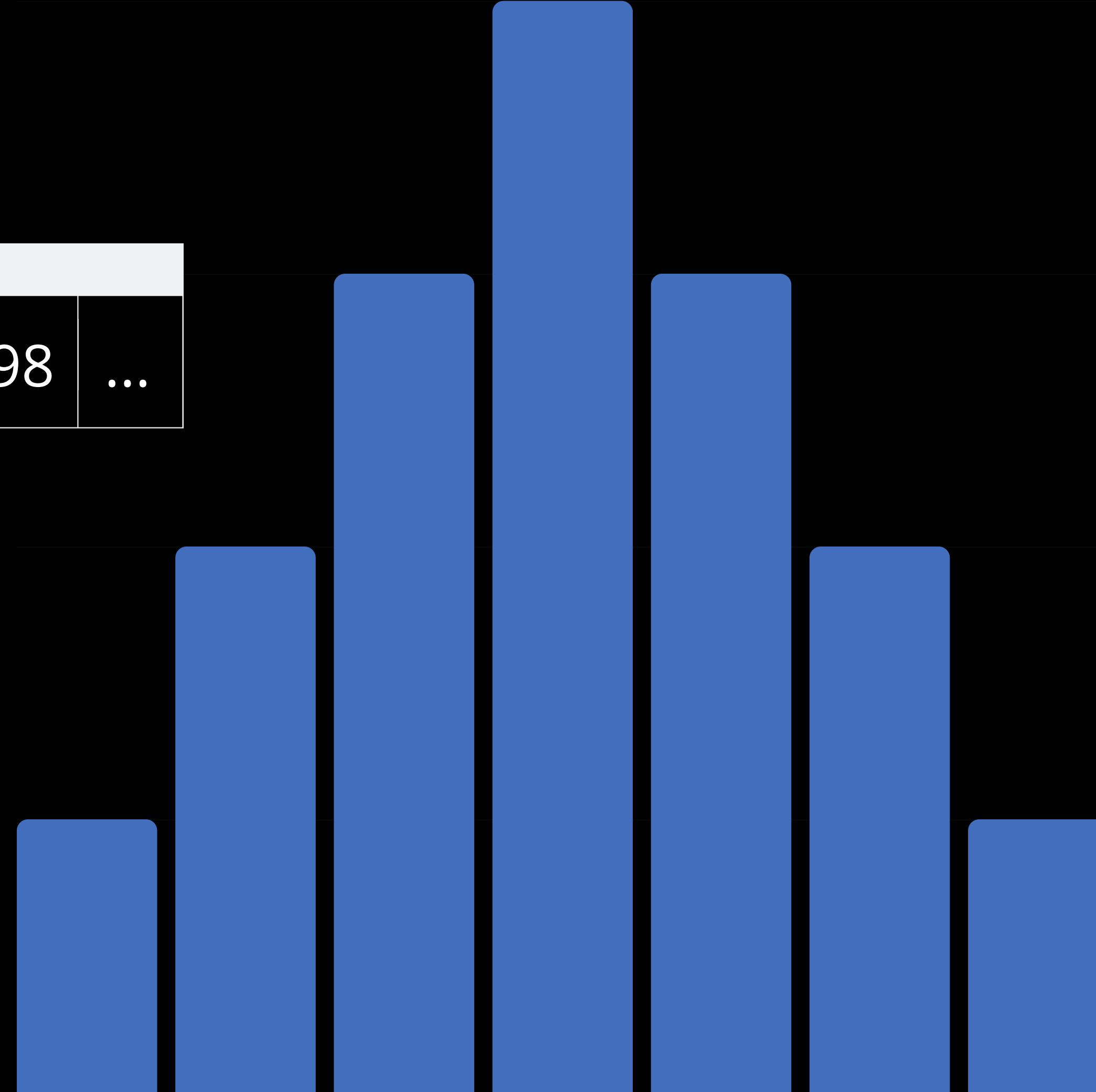

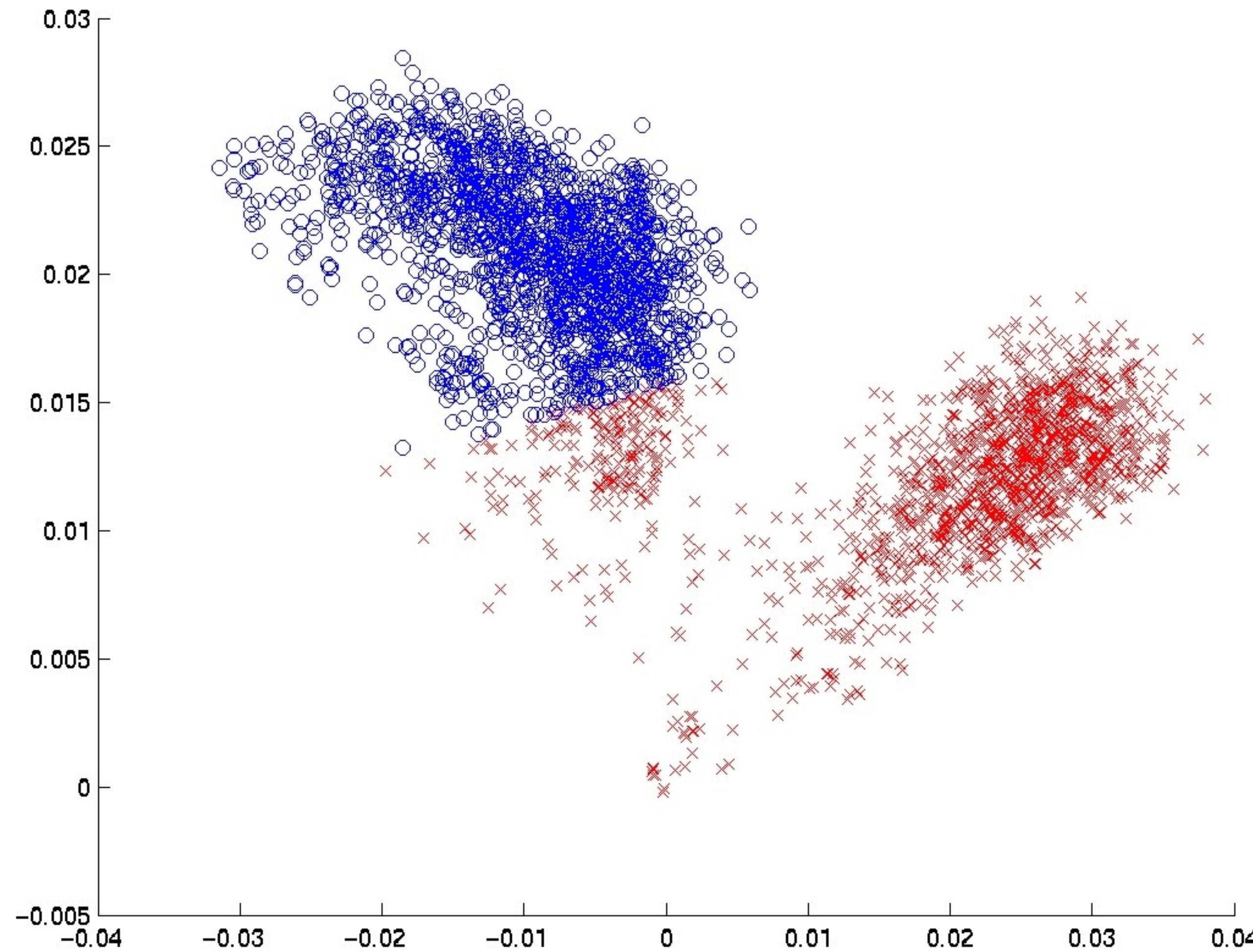

Prediction: b191

Original: b223

