

# Image Library

All images

Galleries

🔍 Search Images

## Filter images by

### Skin of colour



☐ On/Off toggle

### Body location



☐ Scalp

☐ Ear

☐ Eye

☐ Nose

☐ Mouth

☐ Lip

☐ Face

☐ Neck

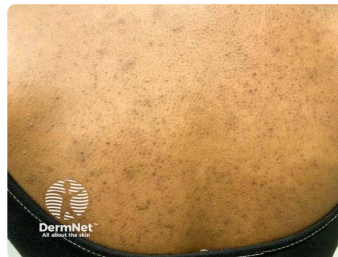

Comedonal acne with post-inflammatory hyperpigmentation

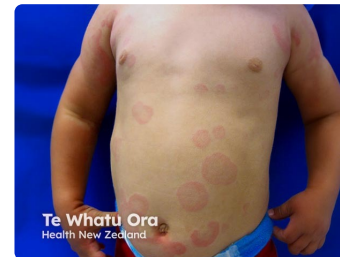

Urticaria in a child

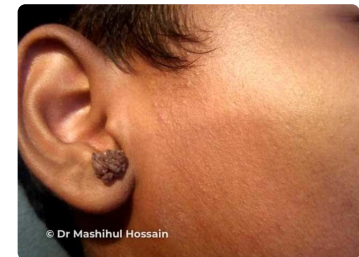

Viral wart: earlobe

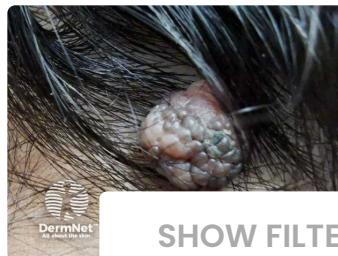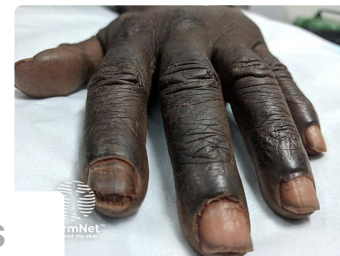

SHOW FILTERS

- ☐ Shoulder
- ☐ Arm
- ☐ Hand
- ☐ Nails
- ☐ Chest
- ☐ Abdomen
- ☐ Back
- ☐ Flank
- ☐ Hip
- ☐ Buttocks
- ☐ Genitals
- ☐ Anus
- ☐ Leg
- ☐ Foot

## Age



- ☐ 0-5
- ☐ 6-9
- ☐ 10-19
- ☐ 20-29
- ☐ 30-39
- ☐ 40-49
- ☐ 50-59
- ☐ 60-69
- ☐ 70+

Dermal naevus, skin type 5, macro 3

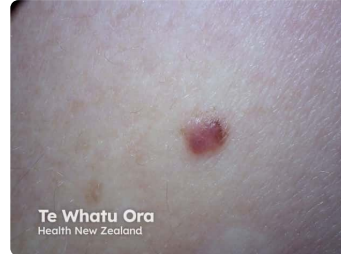

Amelanotic melanoma

Onychomycosis showing pigmentation of the plate and subungal hyperkeratosis, (ONYC-patient6)

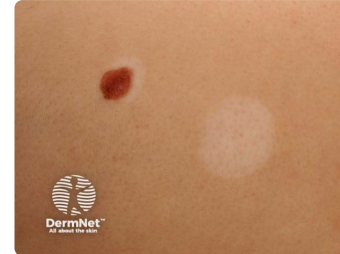

Halo mole

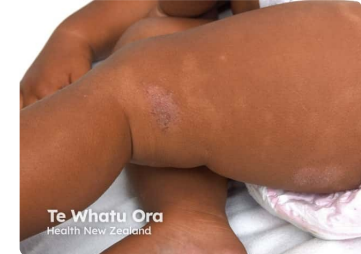

Discoid eczema in an infant, (ND-patient6)

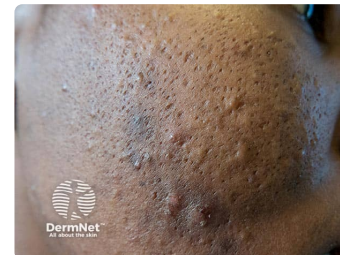

Ice-pick scars over the cheeks

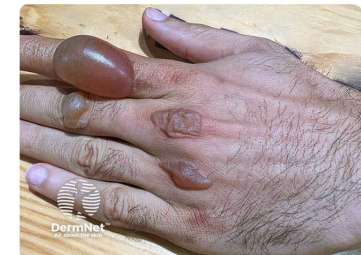

Blistering due to accidental spillage of hot cooking oil onto the back of the hand

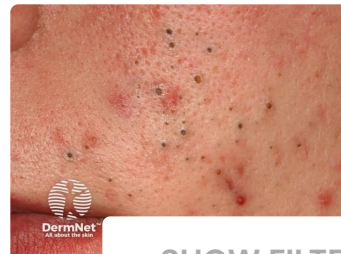

Comedo

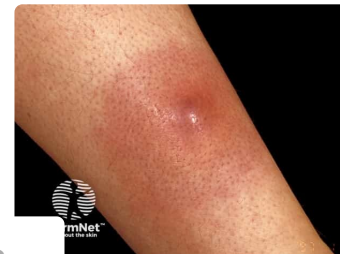

Surrounding cellulitis

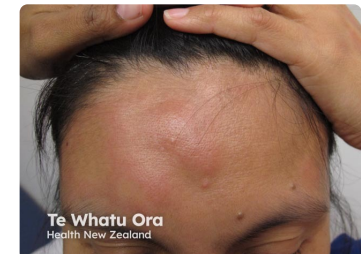

Urticaria in skin of colour

SHOW FILTERS

Sex	+			
Category	+			
Lesion Type	+			
Colour	+			
Distribution	+			
Shape	+			
Characteristics	+			
		 <p>Te Whatu Ora Health New Zealand</p> <p>An in situ melanoma on the ear lobe – note slight irregularity of margin</p>	 <p>Te Whatu Ora Health New Zealand</p> <p>Cutaneous squamous cell carcinoma in skin of colour.</p>	
		 <p>DermNet™ All about the skin</p> <p>Well-defined scaly plaque psoriasis on the knee</p>	 <p>Dr Mashihul Hossain</p> <p>Acanthosis nigricans on the neck</p>	 <p>DermNet™ All about the skin</p> <p>Facial and lid angioedema due to food allergy</p>
			 <p>DermNet™ All about the skin</p> <p>Honey-coloured crusted lesions in facial impetigo</p>	 <p>Te Whatu Ora Health New Zealand</p> <p>Fine pale scaly lesions of pityriasis versicolor</p>

SHOW FILTERS

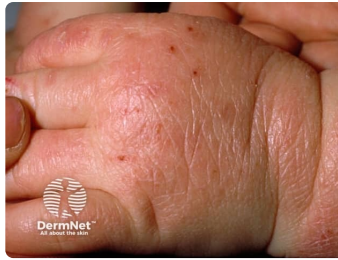

Infantile atopic dermatitis, hand

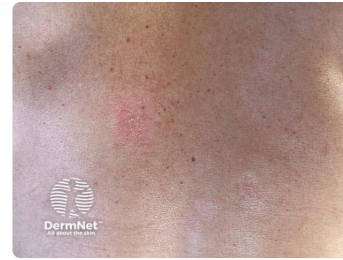

Early superficial plaques of psoriasis on the back - gentle scratching will accentuate the typical silvery scale

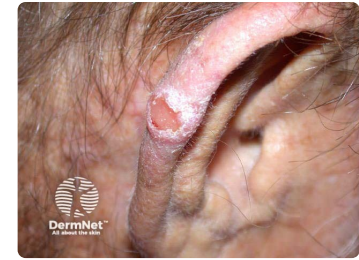

Squamous cell carcinoma

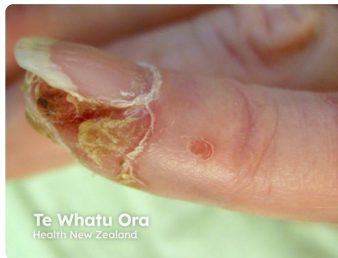

Intraepidermal squamous cell carcinoma

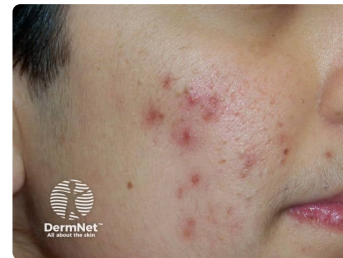

Facial acne

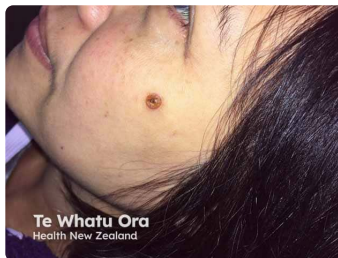

Keratoacanthoma face

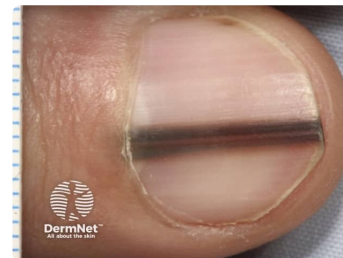

melanonychia

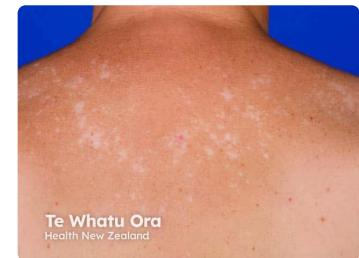

Small patch vitiligo over the trunk

SHOW FILTERS



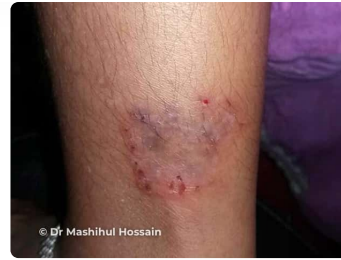

Tinea corporis: leg

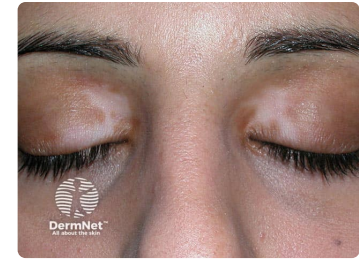

Vitiligo affecting the upper and lower lids symmetrically

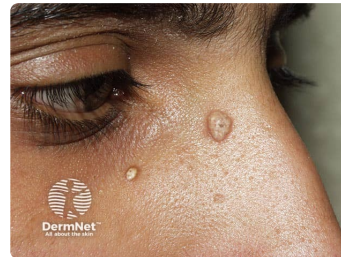

A subepidermal calcified nodule on the nose

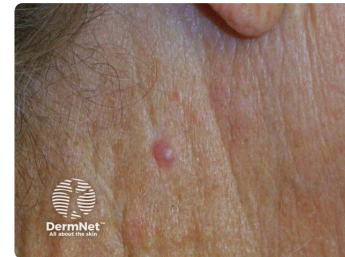

Basal cell carcinoma affecting the face

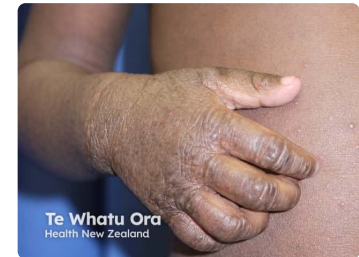

Atopic hand dermatitis and follicular pattern on the trunk

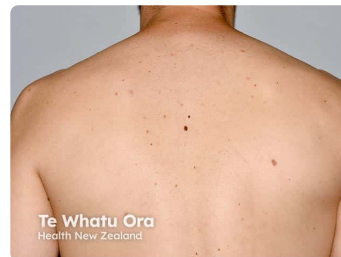

Two dark lesions on the mid-upper back - both in situ melanomas, (MIS-patient1)

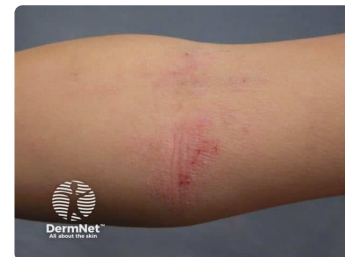

Atopic dermatitis

SHOW FILTERS

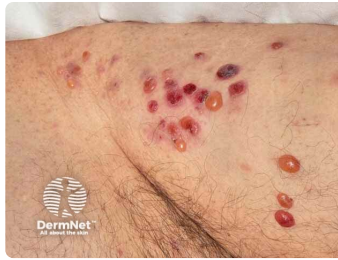

Tense and resolving blisters of bullous pemphigoid on upper thigh, skin of colour

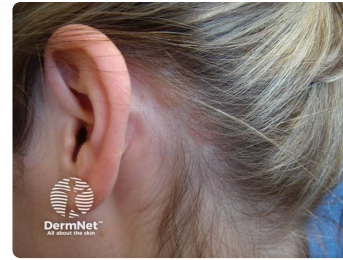

Psoriasis of the scalp

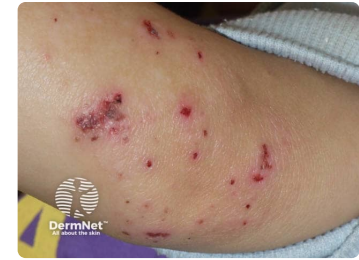

Patchy eczema on the arm, (AD-patient2)

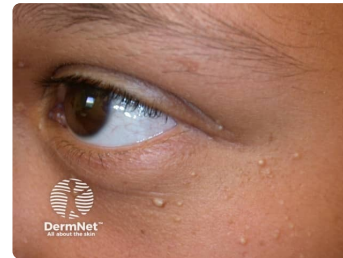

Cyst

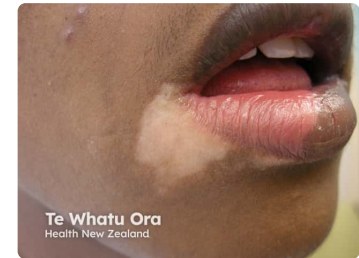

Vitiligo

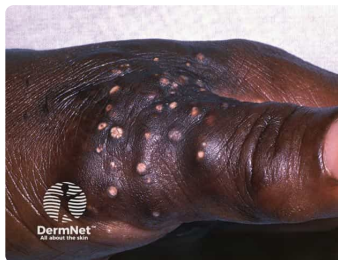

Multiple lesions of calcinosis cutis on the base of the thumb, (CC-patient2)

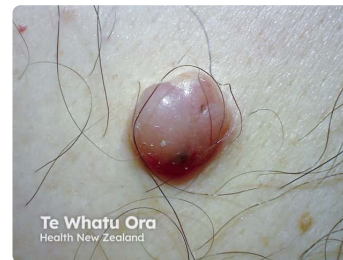

Left Scapula

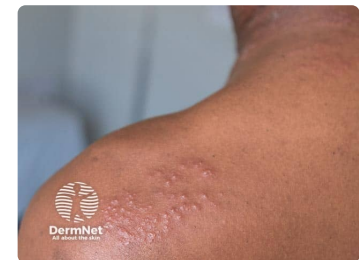

Clustered vesicles of herpes zoster infection in HIV

SHOW FILTERS

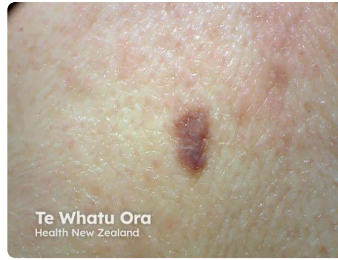

A pigmented lesion on the trunk with irregularity of colours; histology showed an in situ melanoma, (MIS-patient3)

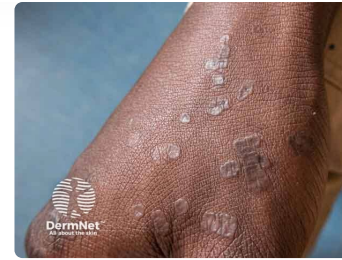

Lichen planus in skin of colour



Alopecia areata of the top of the scalp

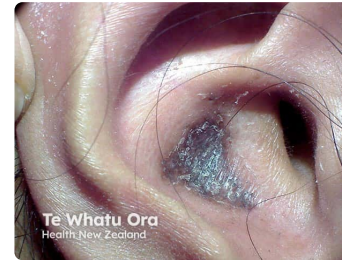

Conchal bowl discoid lupus erythematosus (Shuster sign), (DLE-patient4)

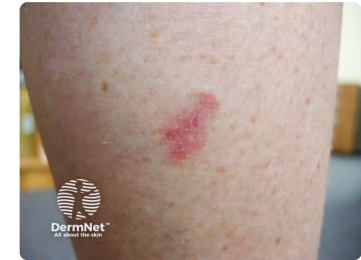

Superficial basal cell carcinoma, leg