Example dermatoscopic image per diagnostic class

Melanocytic nevi
(nv)



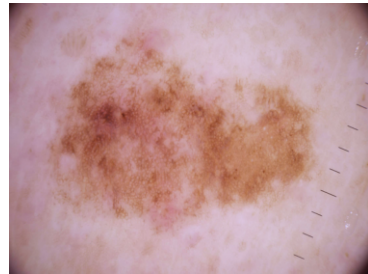

Benign keratosis
(bkl)



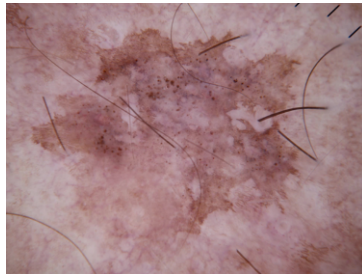

Melanoma
(mel)



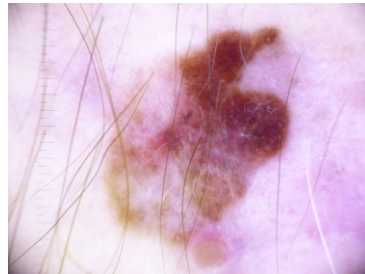

Basal cell carcinoma
(bcc)



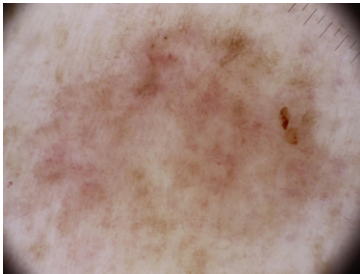

Actinic keratoses
(akiec)



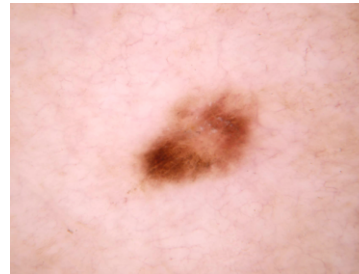

Vascular lesions
(vasc)



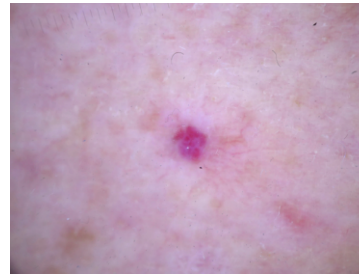

Dermatofibroma
(df)

