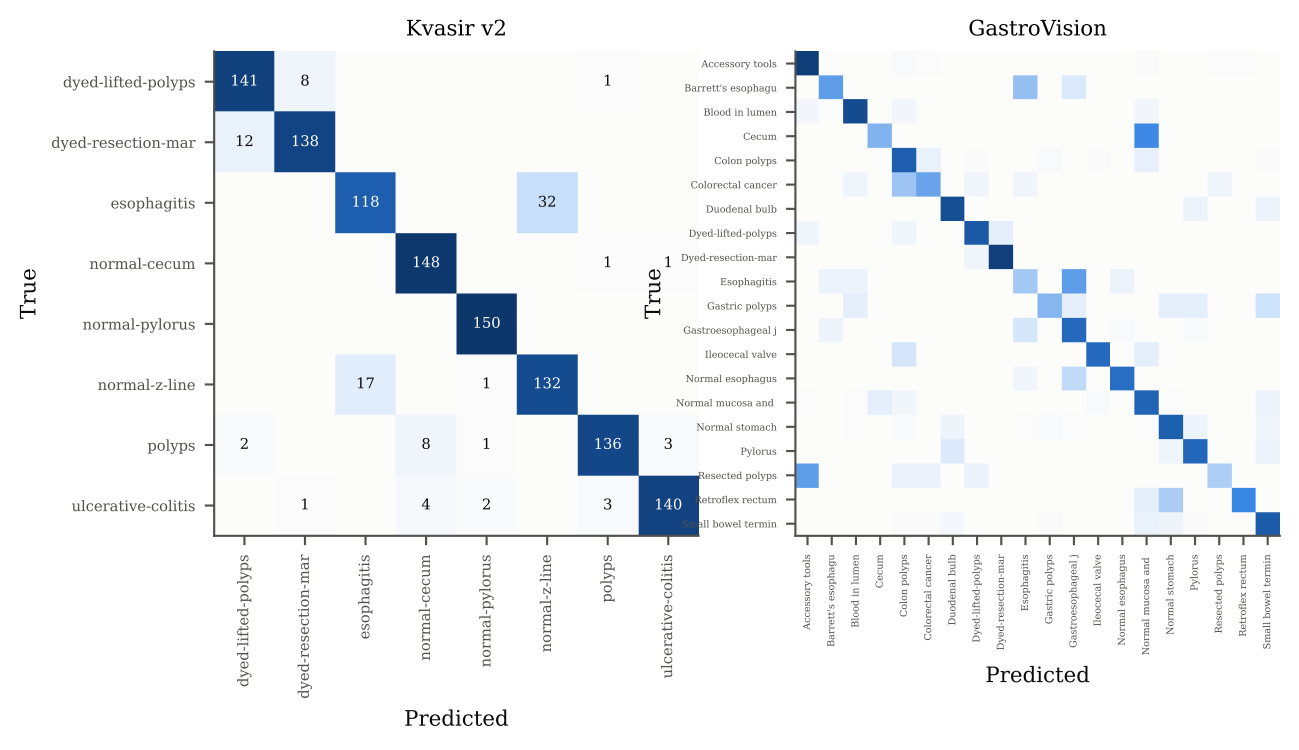
Kvasir v2
True
Predicted
dyed-lifted-polyps
dyed-resection-mar
esophagitis
normal-cecum
normal-pylorus
normal-z-line
polyps
ulcerative-colitis
141
8
1
12
138
118
32
148
1
150
17
1
132
2
8
1
136
3
1
4
2
3
140
GastroVision
True
Predicted
Accessory tools
Barrett's esophagu
Blood in lumen
Cecum
Colon polyps
Colorectal cancer
Duodenal bulb
Dyed-lifted-polyps
Dyed-resection-mar
Esophagitis
Gastric polyps
Gastroesophageal j
Ileocecal valve
Normal esophagus
Normal mucosa and
Normal stomach
Pylorus
Resected polyps
Retroflex rectum
Small bowel termin