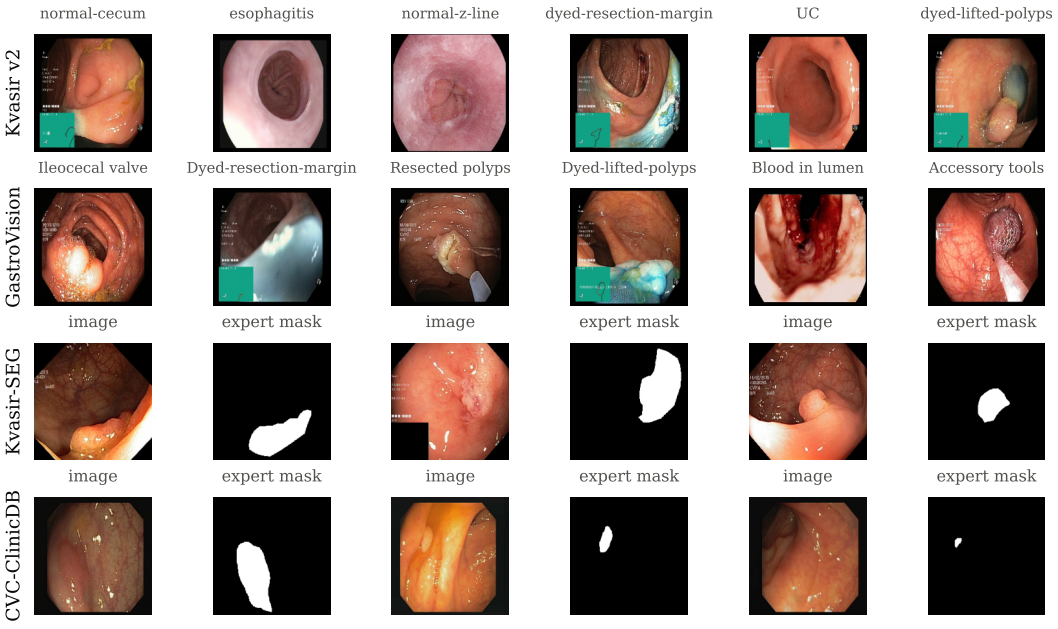

normal-cecum
esophagitis
normal-z-line
dyed-resection-margin
UC
dyed-lifted-polyps
Kvasir v2
Ileocecal valve
Dyed-resection-margin
Resected polyps
Dyed-lifted-polyps
Blood in lumen
Accessory tools
GastroVision
image
expert mask
image
expert mask
image
expert mask
Kvasir-SEG
image
expert mask
image
expert mask
image
expert mask
CVC-ClinicDB