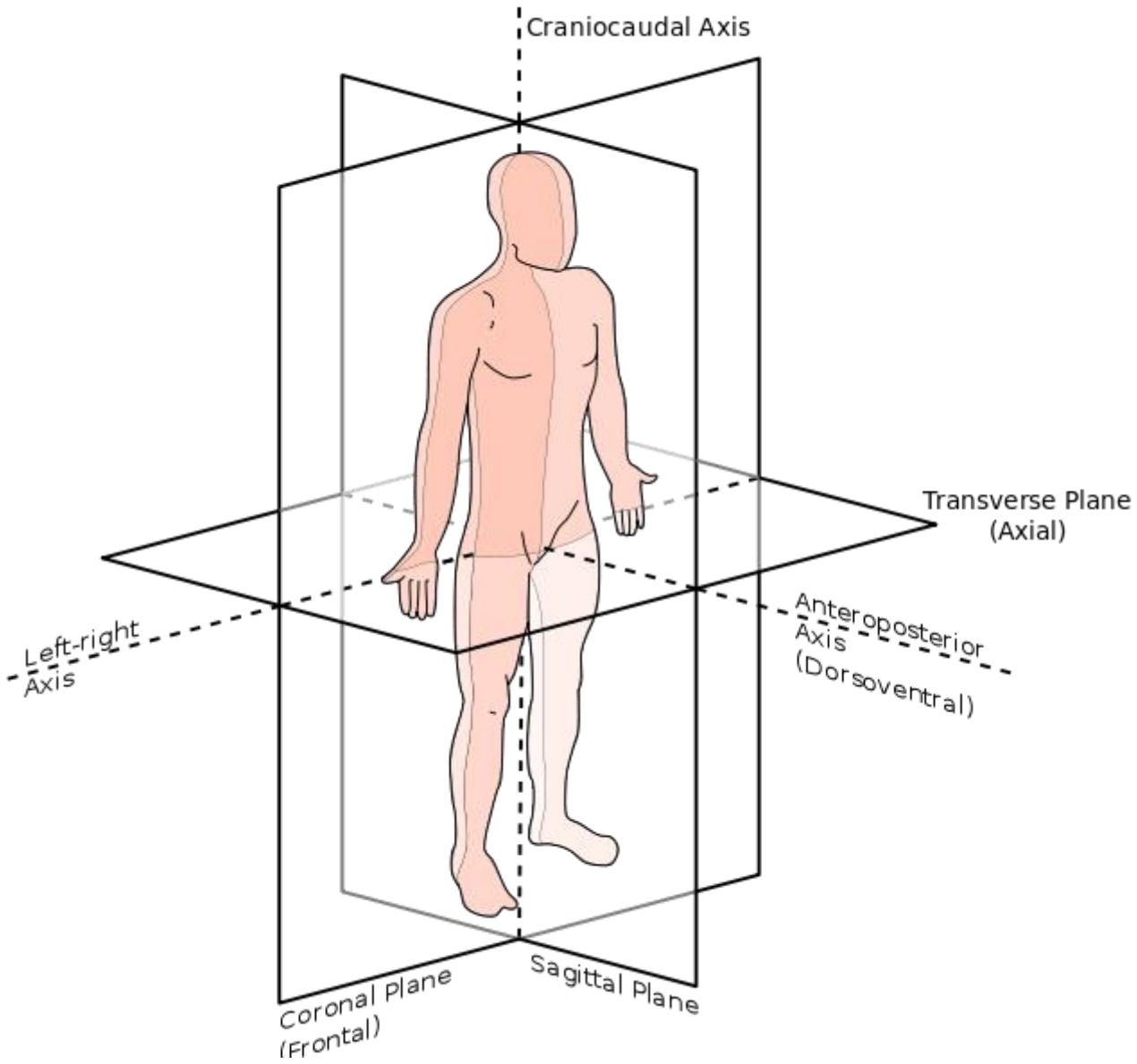

Craniocaudal Axis
Transverse Plane
(Axial)
Left-right
Axis
Anteroposterior
Axis
(Dorsoventral)
Coronal Plane
(Frontal)
Sagittal Plane