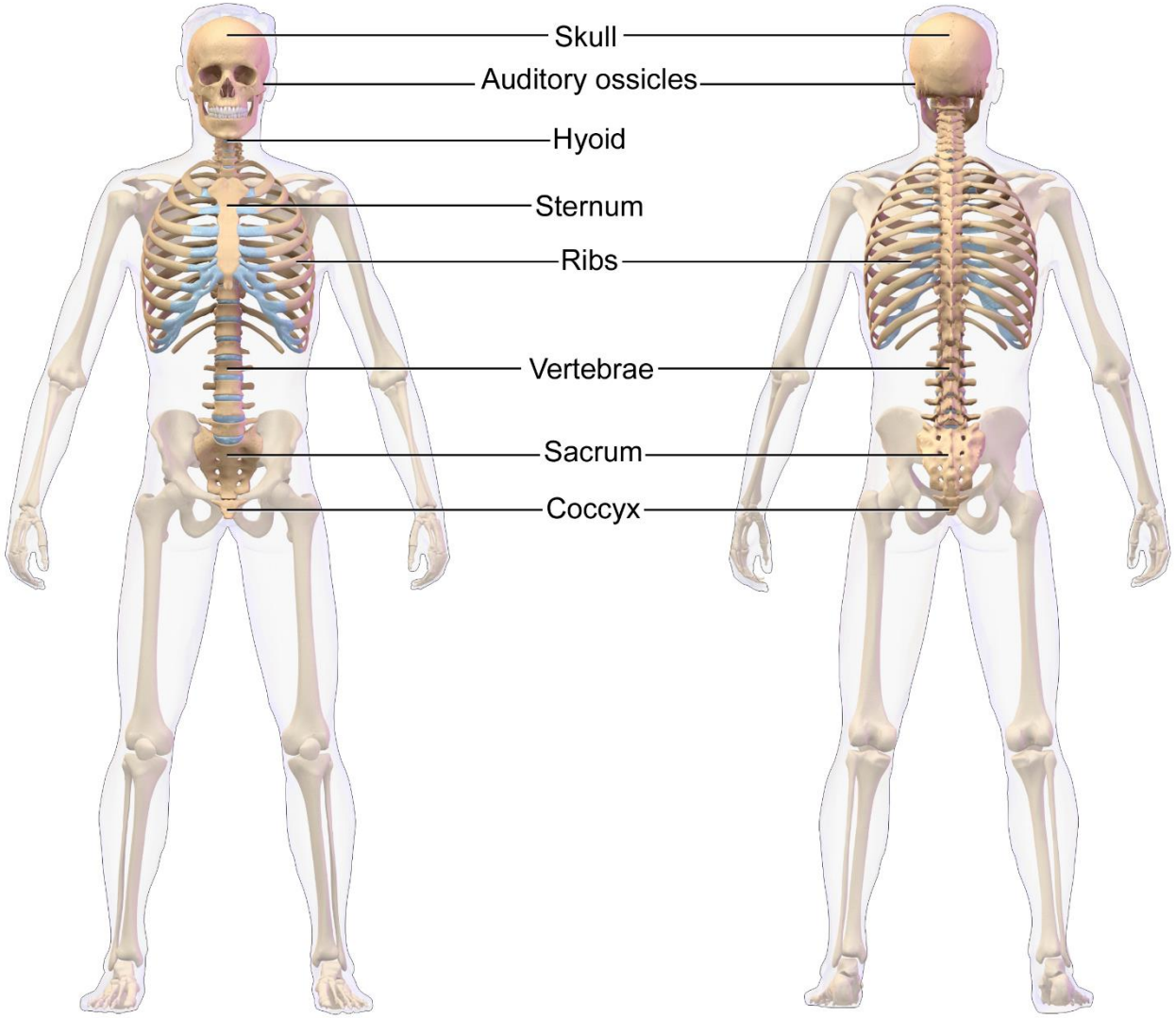
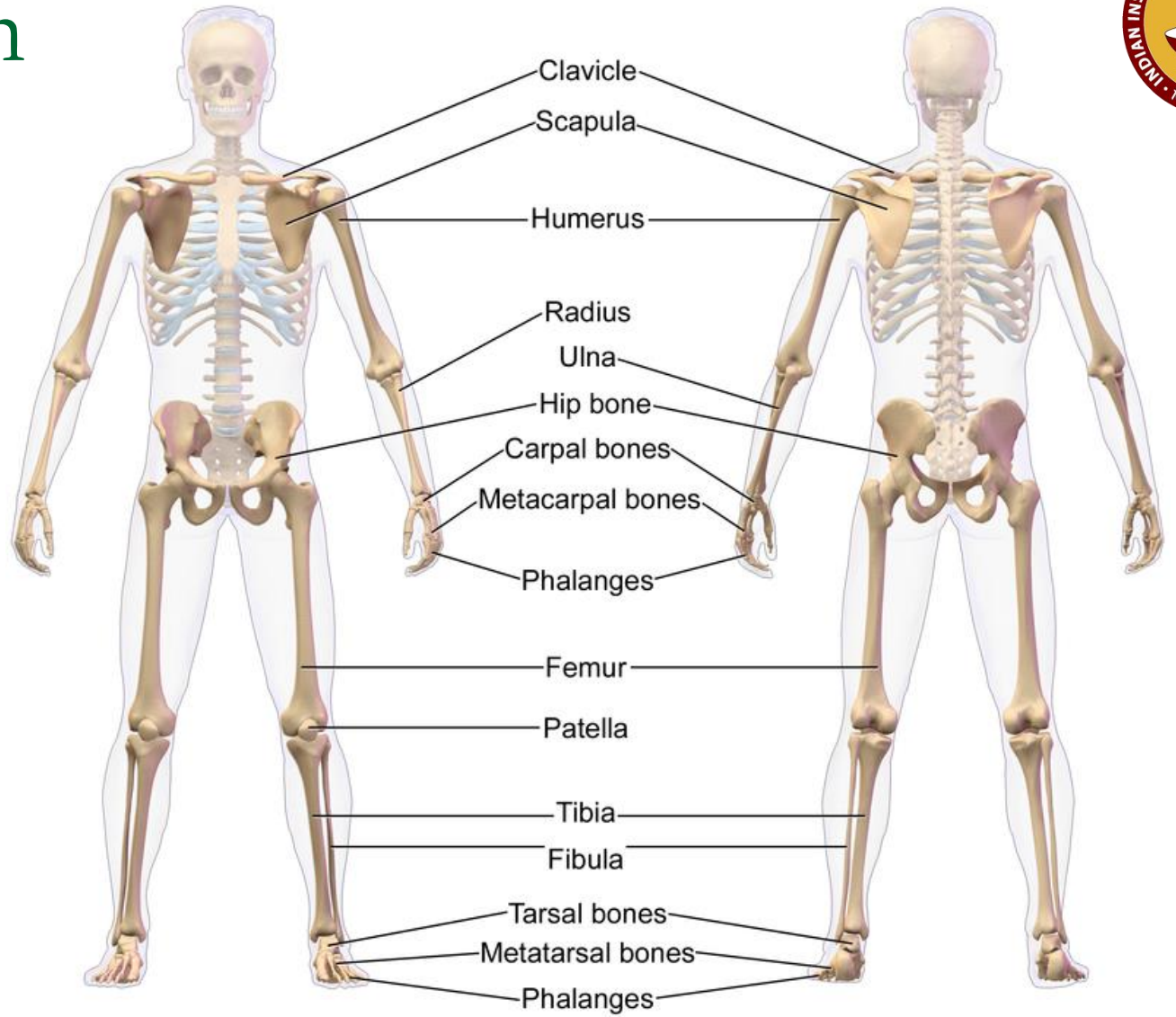
Axial skeleton



Blausen.com staff (2014). "Medical gallery of Blausen Medical 2014". WikiJournal of Medicine 1 (2). DOI:10.15347/wjm/2014.010. ISSN 2002-4436

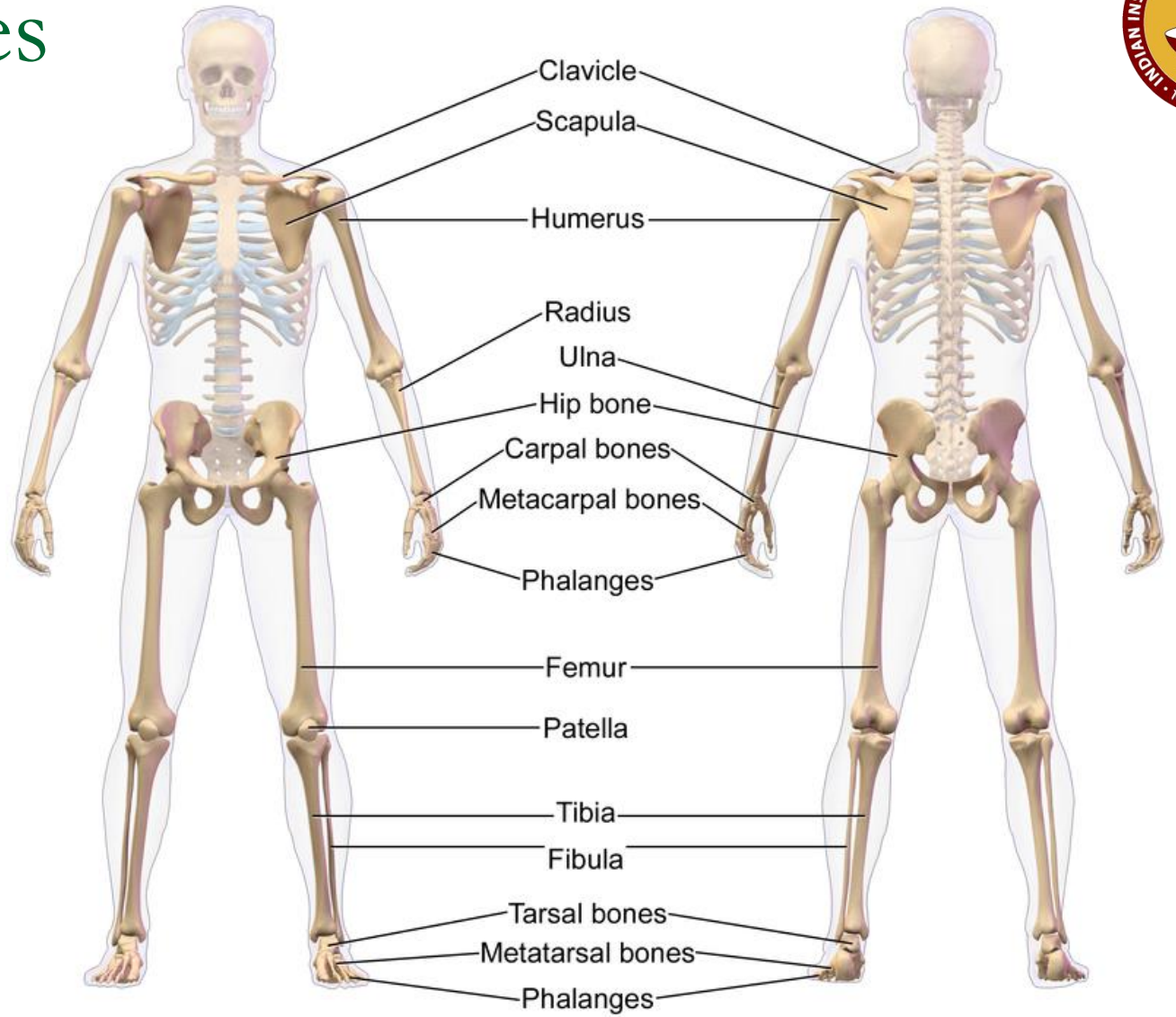
Appendicular skeleton



Blausen.com staff (2014). "Medical gallery of Blausen Medical 2014". WikiJournal of Medicine 1 (2). DOI:10.15347/wjm/2014.010. ISSN 2002-4436. – Own work, CC BY-SA 3.0, https://commons.wikimedia.org/w/index.php?curid=27700914

Classification of bones

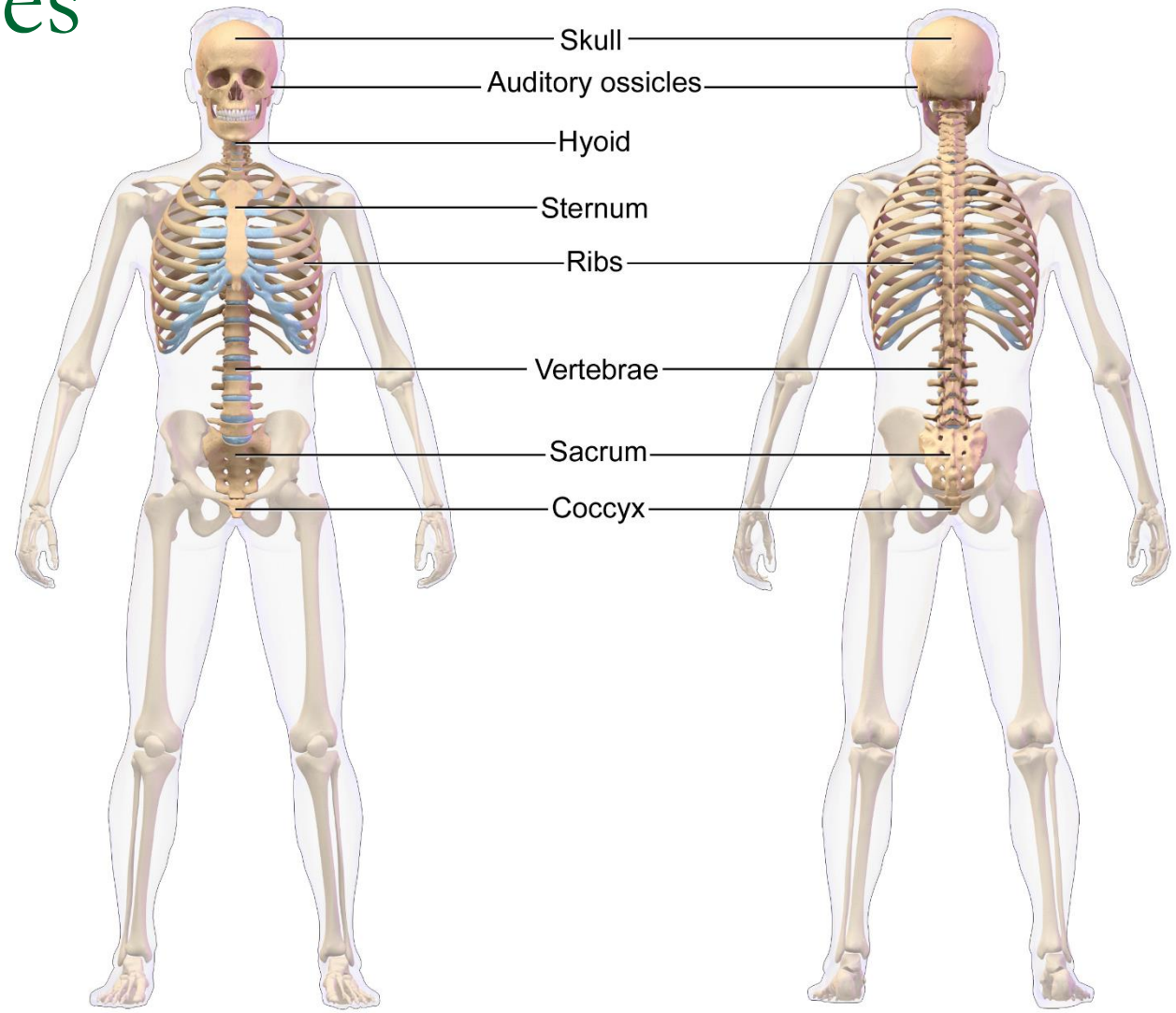
- Long bones
- Short bones
- Sesamoid bones
- Flat bones
- Irregular bones



Blausen.com staff (2014). "Medical gallery of Blausen Medical 2014". WikiJournal of Medicine 1 (2). DOI:10.15347/wjm/2014.010. ISSN 2002-4436. – Own work, CC BY-SA 3.0, https://commons.wikimedia.org/w/index.php?curid=27700914

Classification of bones

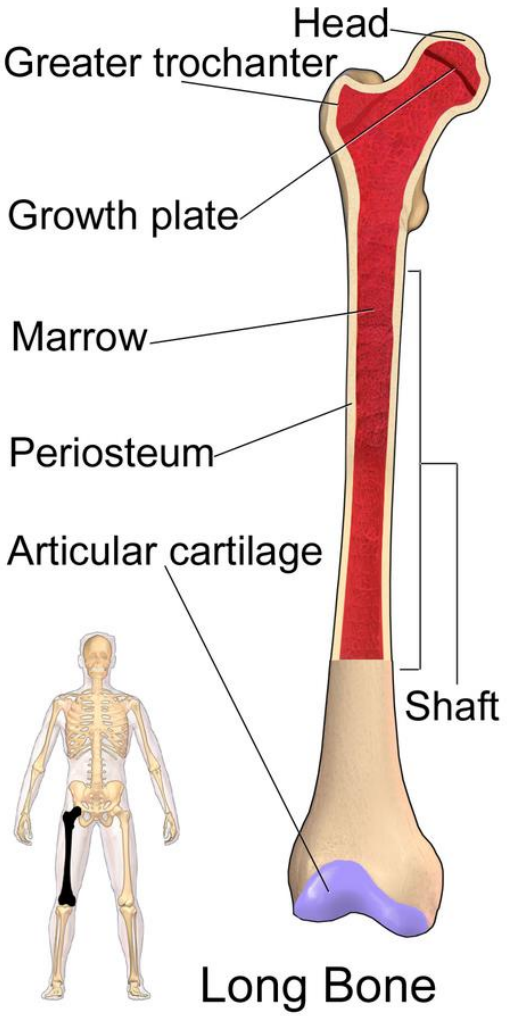
- Long bones
- Short bones
- Sesamoid bones
- Flat bones
- Irregular bones



Blausen.com staff (2014). "Medical gallery of Blausen Medical 2014". WikiJournal of Medicine 1 (2). DOI:10.15347/wjm/2014.010. ISSN 2002-4436

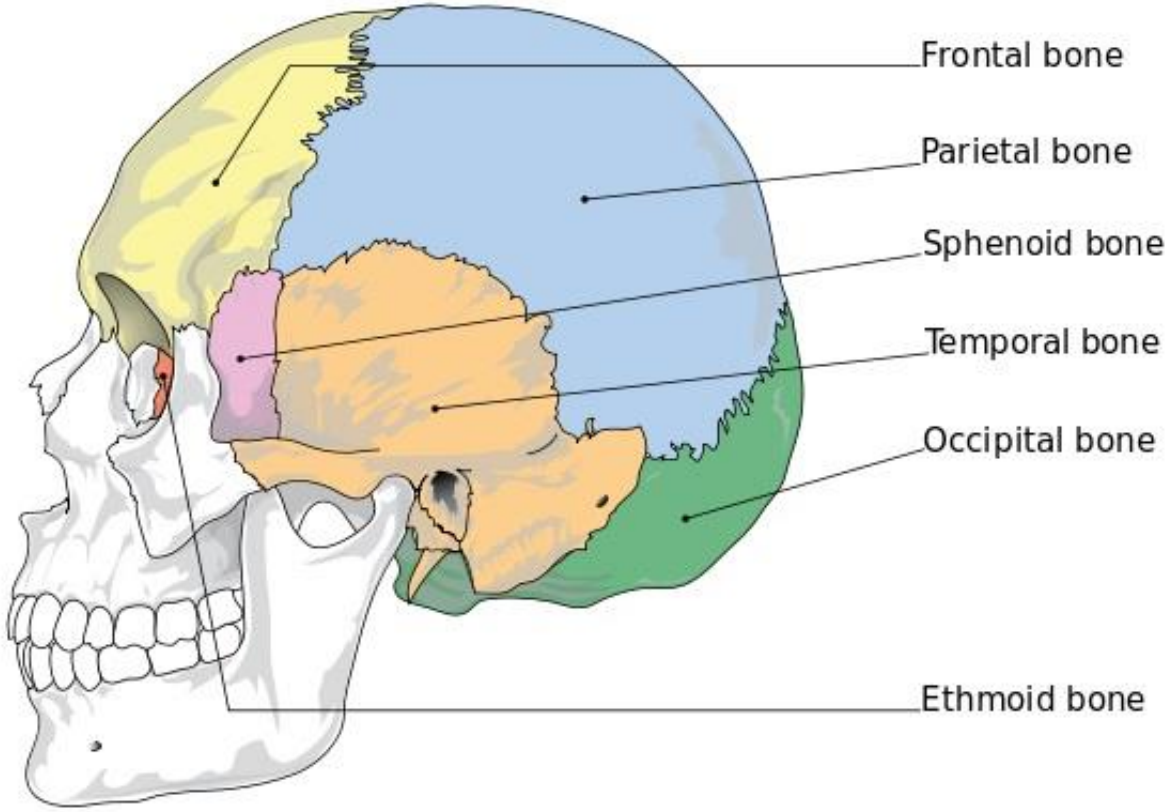
Classification of bones

- Long bones
- Short bones
- Sesamoid bones
- Flat bones
- Irregular bones



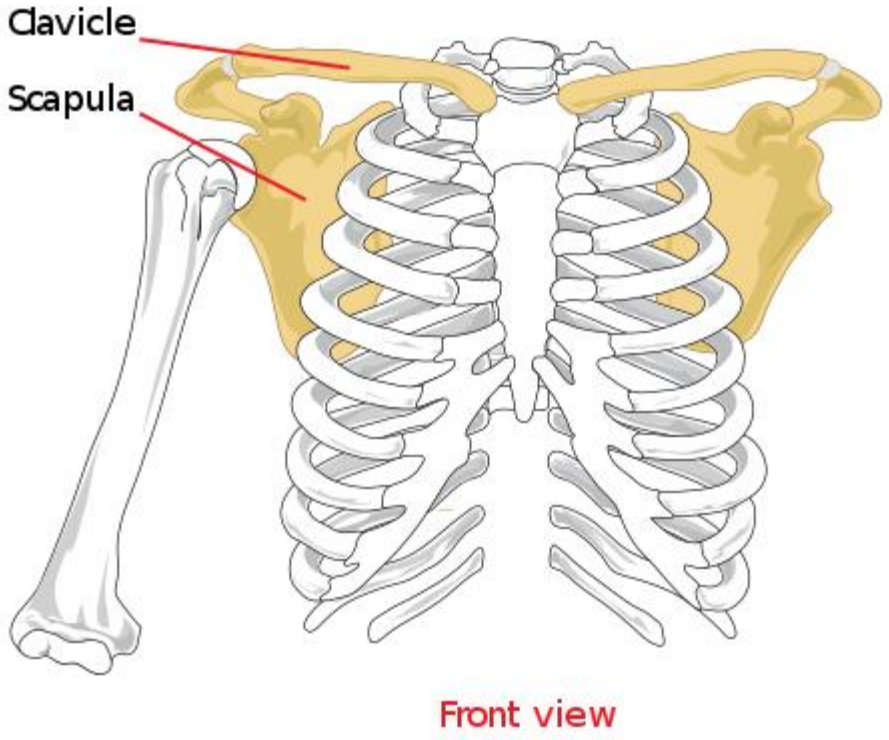
Blausen.com staff (2014). "Medical gallery of Blausen Medical 2014". WikiJournal of Medicine 1 (2). DOI:10.15347/wjm/2014.010. ISSN 2002-4436. – Own work, CC BY 3.0, https://commons.wikimedia.org/w/index.php?curid=27796927

Bones – skull



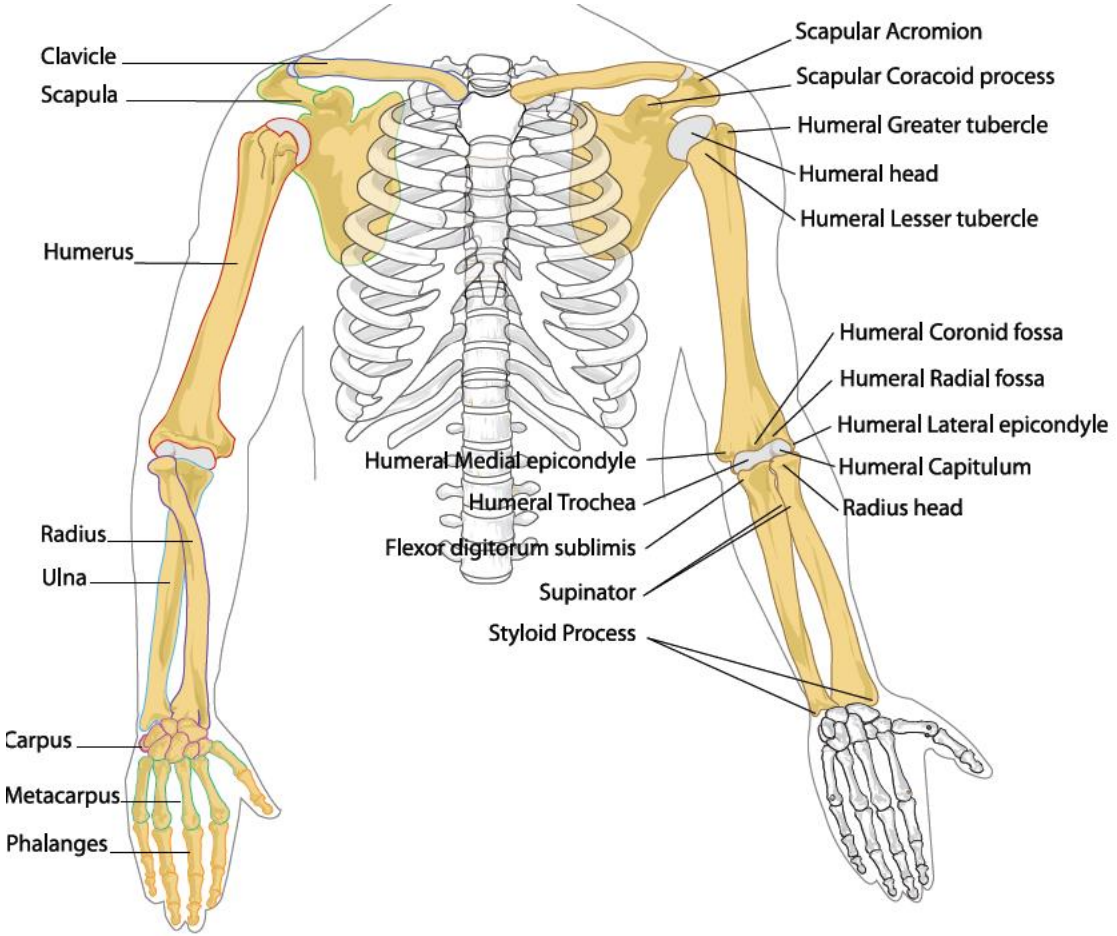
By Edoarado - Own work based on: Human skull side simplfied (bones).svg., CC0, https://commons.wikimedia.org/w/index.php?curid=18330184

Bones – pectoral or shoulder girdle



By LadyofHats Mariana Ruiz Villarreal - i did it myself, Public Domain, https://commons.wikimedia.org/w/index.php?curid=1522088

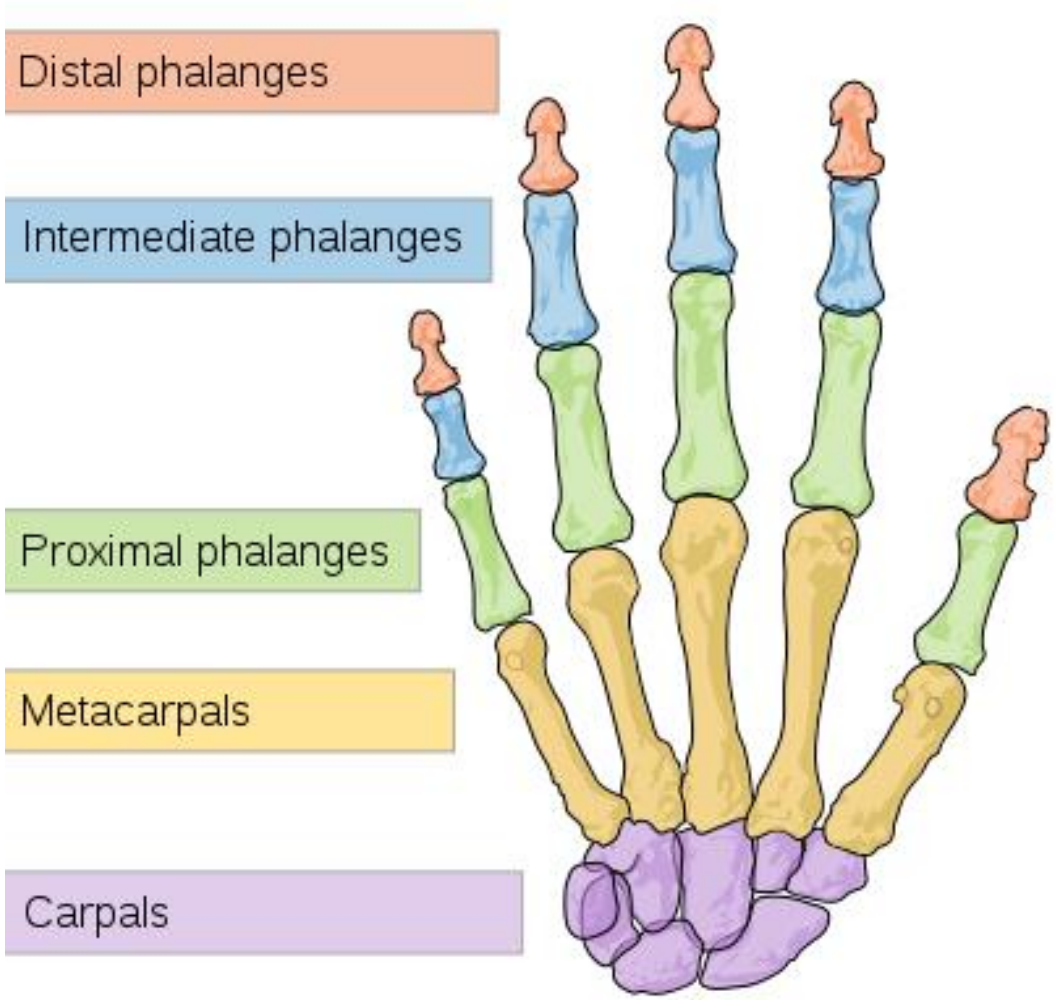
Bones – upper limb



By LadyofHats Mariana Ruiz Villarreal - Some of my sources: [1], Gray's Anatomy "Williams and Warwick", Atlas der anatomie des menschen "Sobotta",Anatomia del cuerpo humano "Yokochi, Rhoen, weinreb", and a lamina printed by "rdiger-anatomie GmbH"- LadyofHats, Public Domain, https://commons.wikimedia.org/w/index.php?curid=1522438

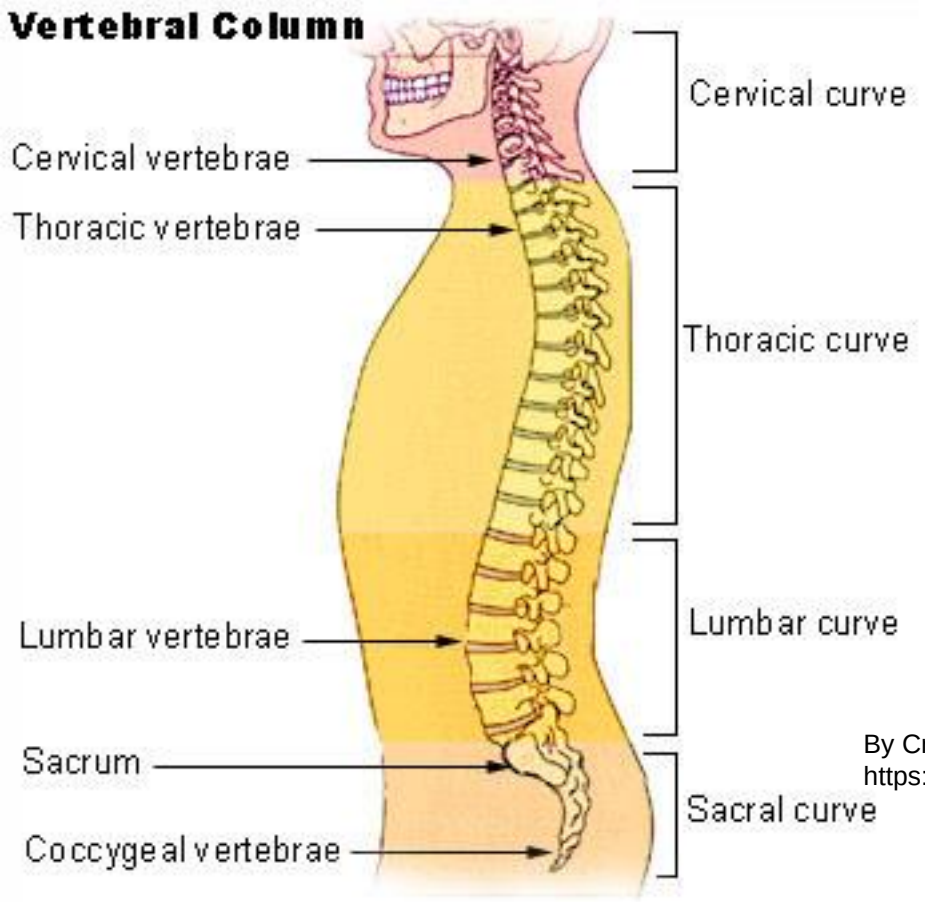
Classification of bones

- Long bones
- Short bones
- Sesamoid bones
- Flat bones
- Irregular bones

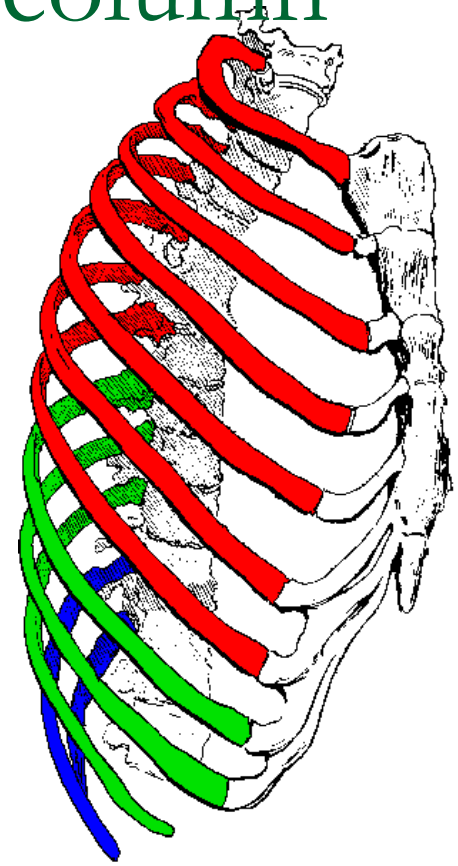


By Mariana Ruiz Villarreal (LadyofHats); retouches by Nyks - Own work. Image renamed from Image:Human hand bones simple-edit1-2.svg, Public Domain, https://commons.wikimedia.org/w/index.php?curid=3949051

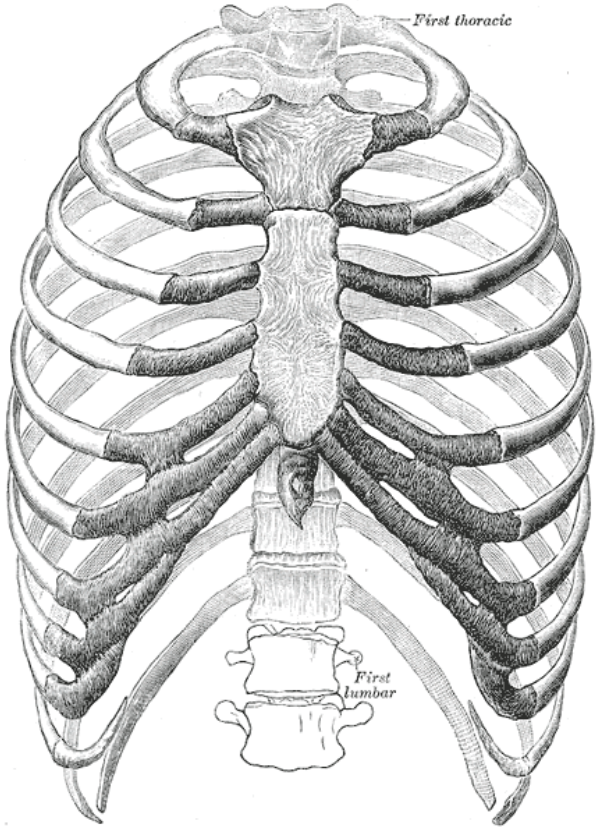
Bones – ribs and spinal column



By . - http://training.seer.cancer.gov/module_anatomy/unit3_5_skeleton_divisions.html, Public Domain, https://commons.wikimedia.org/w/index.php?curid=1394201

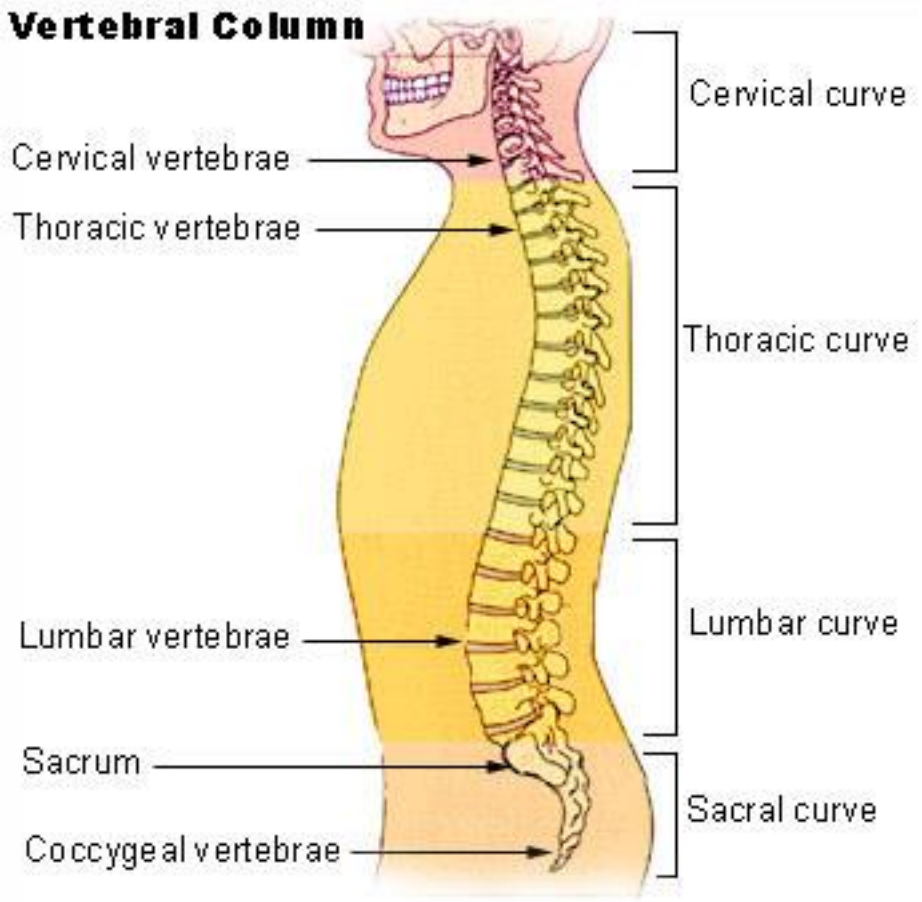


By Cristobal carrasco - Own work, Public Domain, https://commons.wikimedia.org/w/index.php?curid=8922104

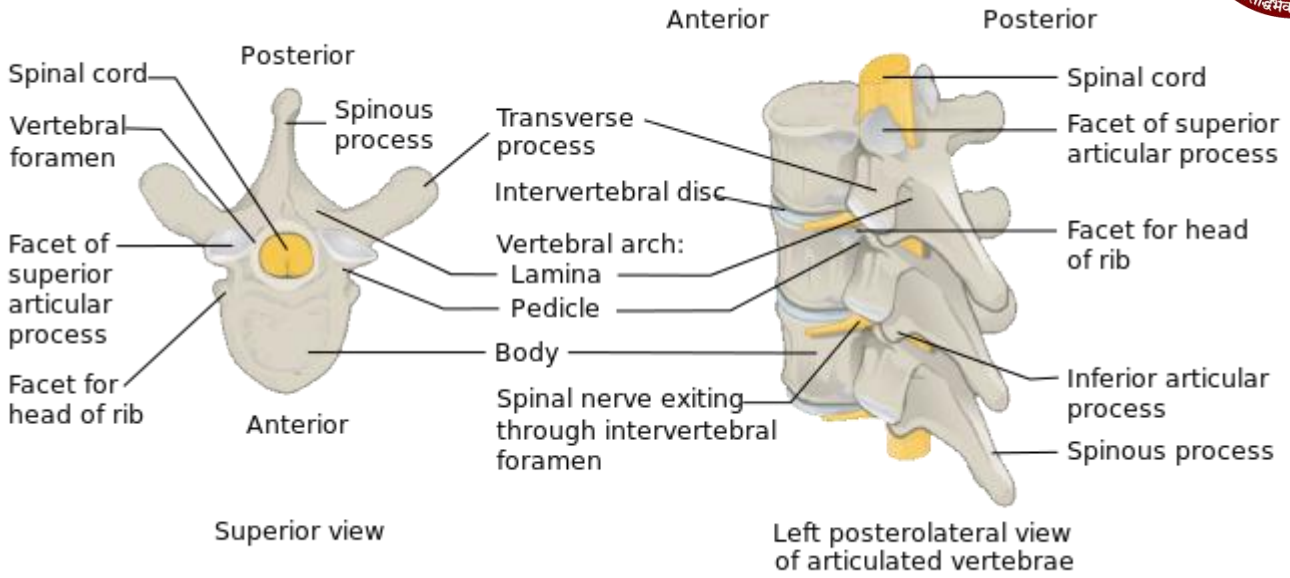


Henry Vandyke Carter [Public domain], via Wikimedia Commons

Bones – spinal column

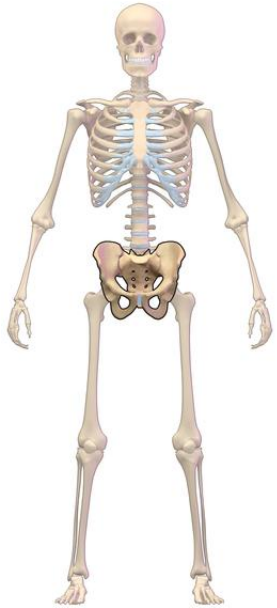


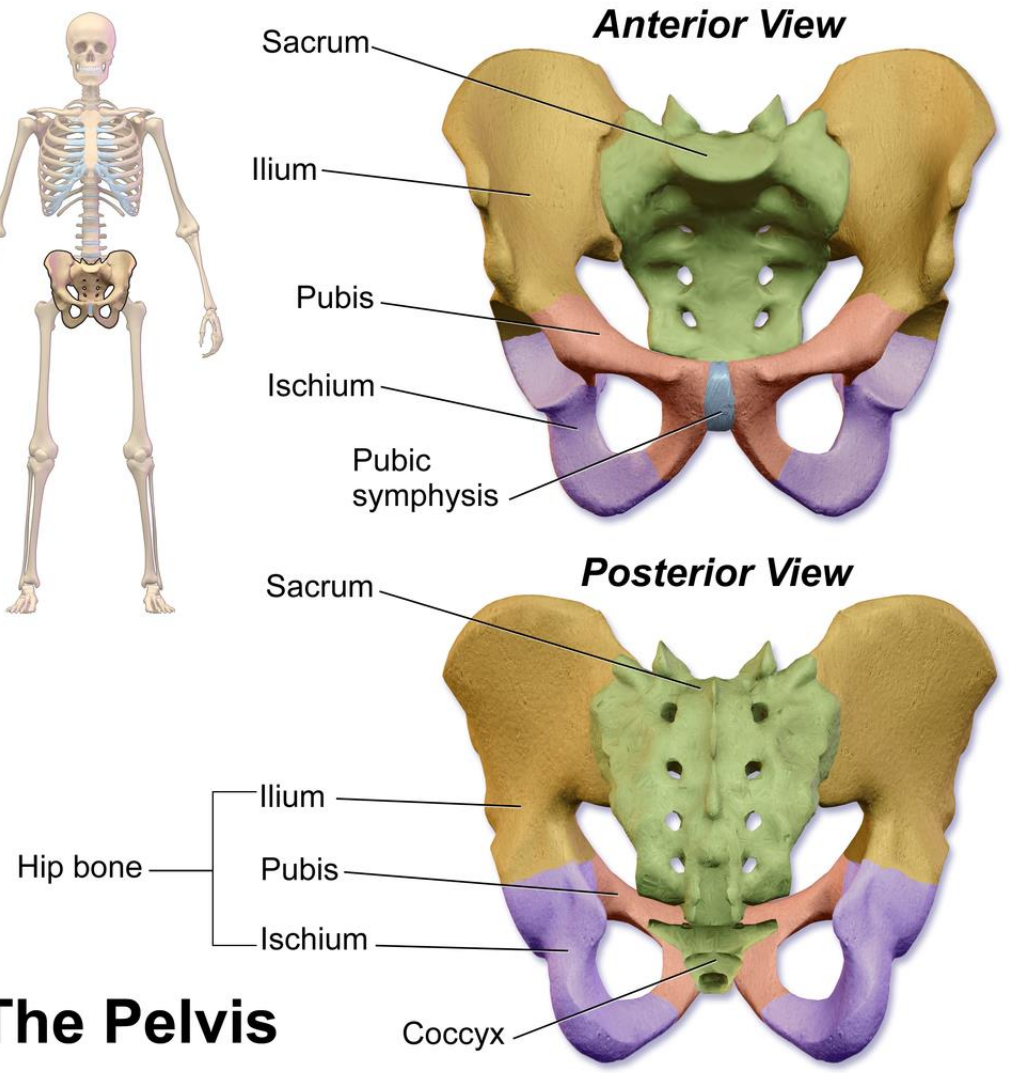
By . - http://training.seer.cancer.gov/module_anatomy/unit3_5_skeleton_divisions.html, Public Domain, https://commons.wikimedia.org/w/index.php?curid=1394201



By Jmarchn - Own work, CC BY-SA 3.0, https://commons.wikimedia.org/w/index.php?curid=45612499

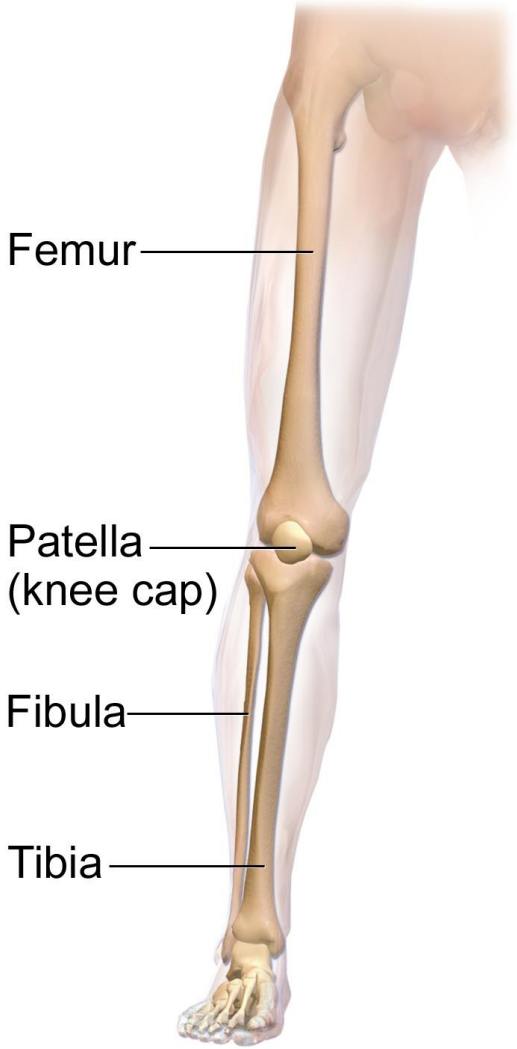
Bones – pelvic girdle



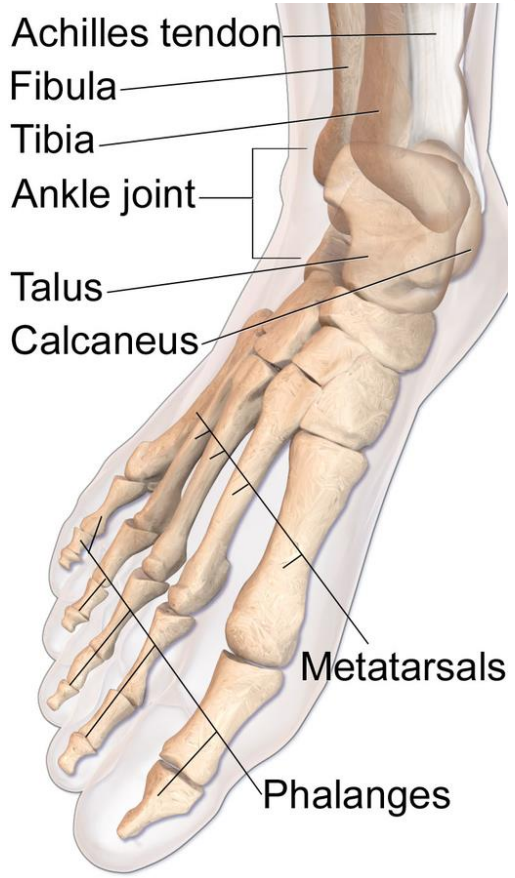


Blausen.com staff (2014). "Medical gallery of Blausen Medical 2014". WikiJournal of Medicine 1 (2). DOI:10.15347/wjm/2014.010. ISSN 2002-4436. (Own work) [CC BY 3.0 (http://creativecommons.org/licenses/by/3.0)], via Wikimedia Commons

Bones – leg and foot



Leg Bones



Lower Leg and Foot

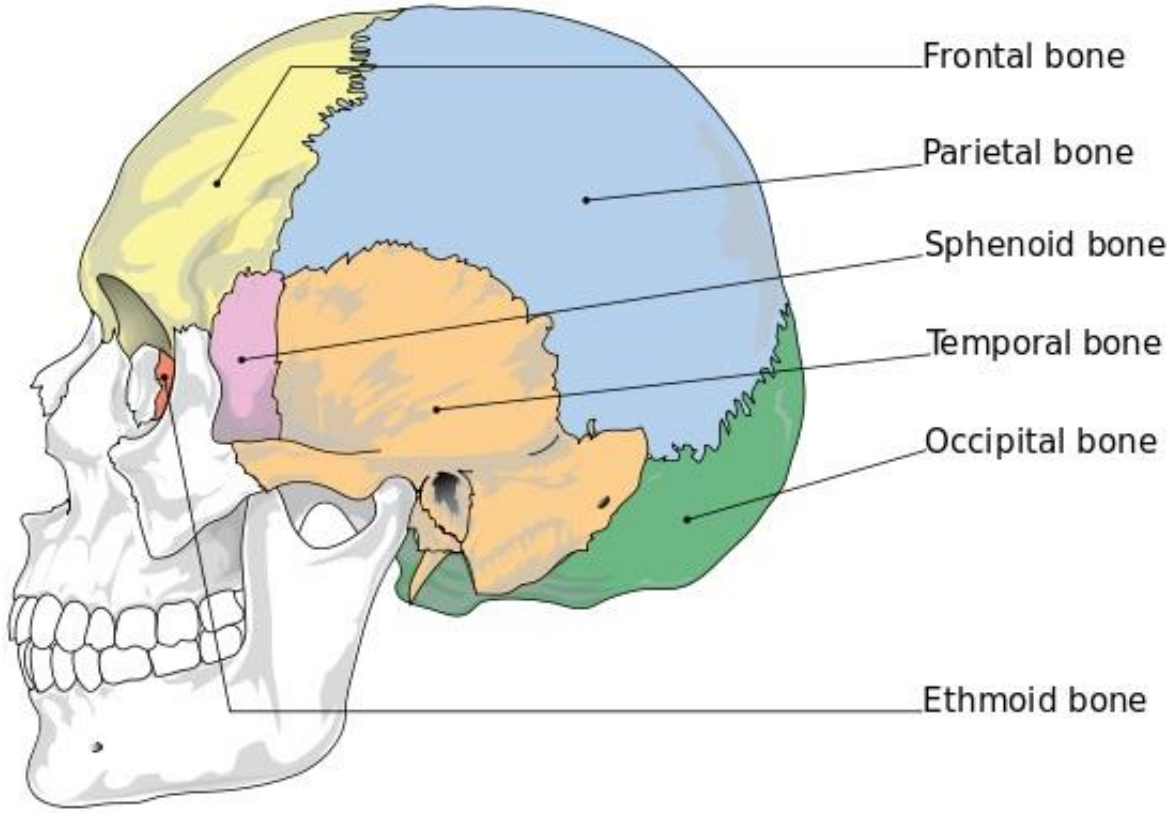
Blausen.com staff (2014). "Medical gallery of Blausen Medical 2014". WikiJournal of Medicine 1 (2). DOI:10.15347/wjm/2014.010. ISSN 2002-4436. (Own work) [CC BY 3.0 (http://creativecommons.org/licenses/by/3.0)], via Wikimedia Commons

Classification of joints

- Fibrous or Synarthrodial joints
- Cartilaginous or Amphiarthrodial joints
- Synovial or Diarthrodial joints

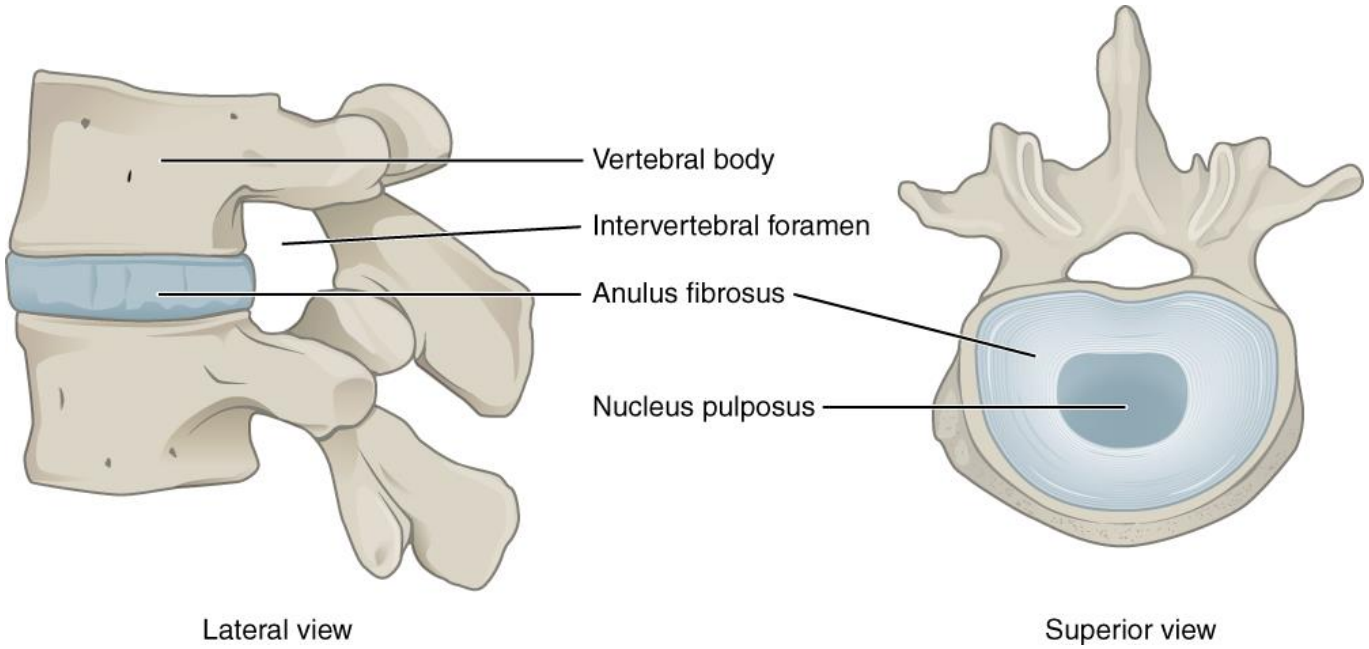
Blausen.com staff (2014). "Medical gallery of Blausen Medical 2014". WikiJournal of Medicine 1 (2). DOI:10.15347/wjm/2014.010. ISSN 2002-4436

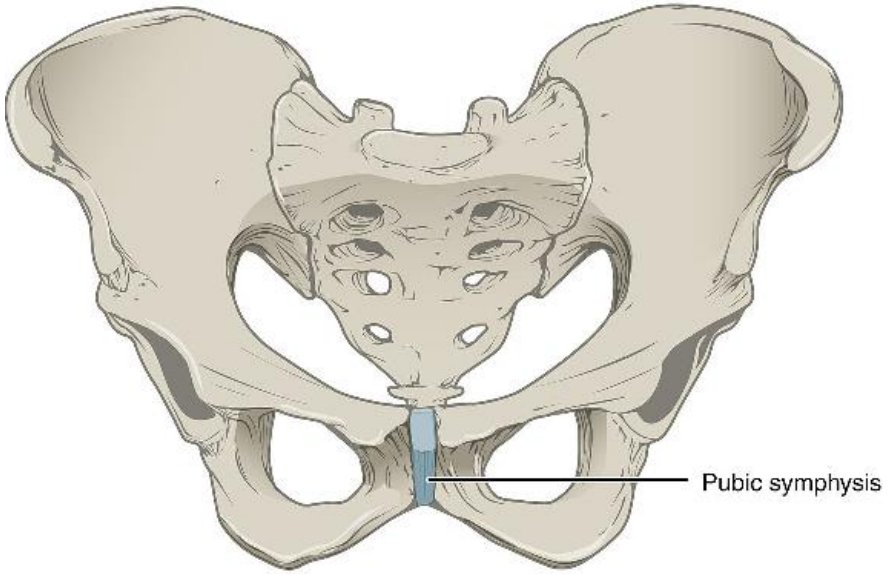
Classification of joints



By Edoarado - Own work based on: Human skull side simplfied (bones).svg., CC0, https://commons.wikimedia.org/w/index.php?curid=18330184

Classification of joints

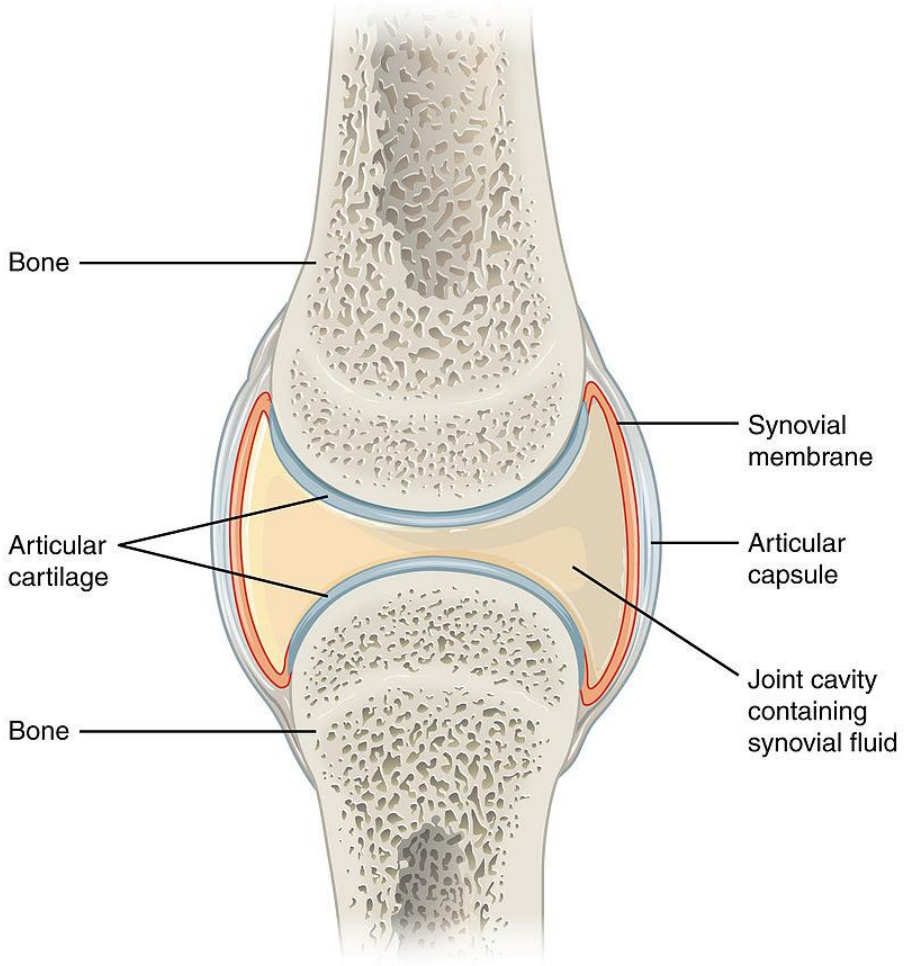


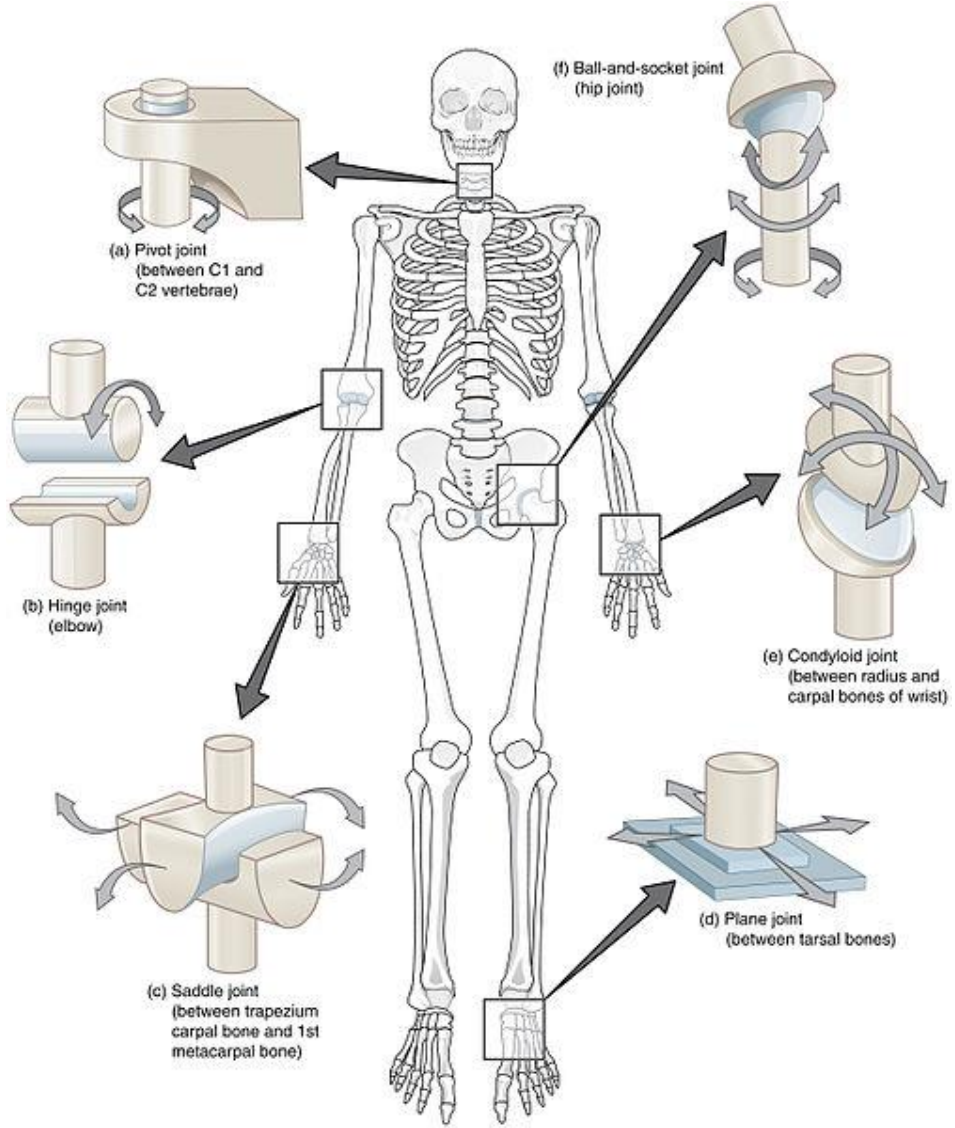


By OpenStax College - Anatomy & Physiology, Connexions Web site. http://cnx.org/content/col11496/1.6/, Jun 19, 2013., CC BY 3.0, https://commons.wikimedia.org/w/index.php?curid=30131531

By OpenStax College - Anatomy & Physiology, Connexions Web site. http://cnx.org/content/col11496/1.6/, Jun 19, 2013., CC BY 3.0, https://commons.wikimedia.org/w/index.php?curid=30131446

Classification of joints





By OpenStax College - Anatomy & Physiology, Connexions Web site. http://cnx.org/content/col11496/1.6/, Jun 19, 2013., CC BY 3.0, https://commons.wikimedia.org/w/index.php?curid=30131665

By OpenStax College [CC BY 3.0 (http://creativecommons.org/licenses/by/3.0)], via Wikimedia Commons