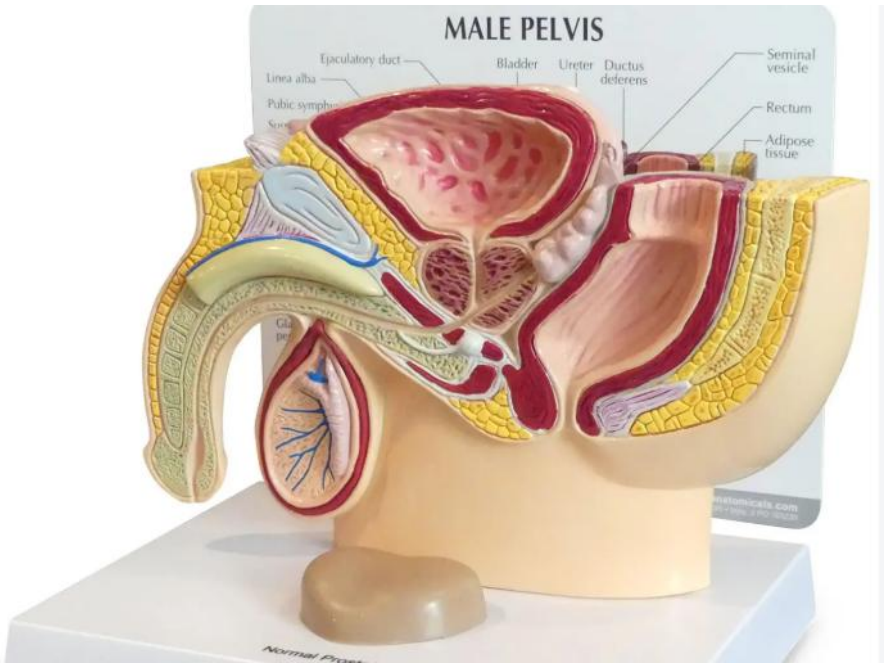

MALE PELVIS
Ejaculatory duct
Linea alba
Pubic symphysis
Bladder
Ureter
Ductus deferens
Seminal vesicle
Rectum
Adipose tissue

