

Patient Information

Patient ID	RTA-2405	Name	Rupaaa
Age / Sex	23 yrs / M	Diabetes	3 years duration
Previous DR	Unknown	HbA1c	—
Prev. Screening	—	Screening Date	10 Sep 2026

Image Quality Assessment

Eye	Status	Focus	Brightness	Contrast	FOV	Enhanced
Left	GOOD	730	73	100	92	No
Right	—	—	—	—	—	—

AI Screening Results

LEFT EYE	RIGHT EYE
Grade 3 Severe NPDR	— Not analysed
REFERABLE	—
Confidence: 20% calibrated / 20% raw	Confidence: —
Image Quality: Good	Image Quality: N/A

Left Eye — Grade Probability Distribution

Grade 0 — No DR		20.0%
Grade 1 — Mild		20.0%
Grade 2 — Moderate		20.0%
Grade 3 — Severe		20.0%
Grade 4 — Proliferative		20.0%

Visual Evidence

Left Eye — Retinal Analysis



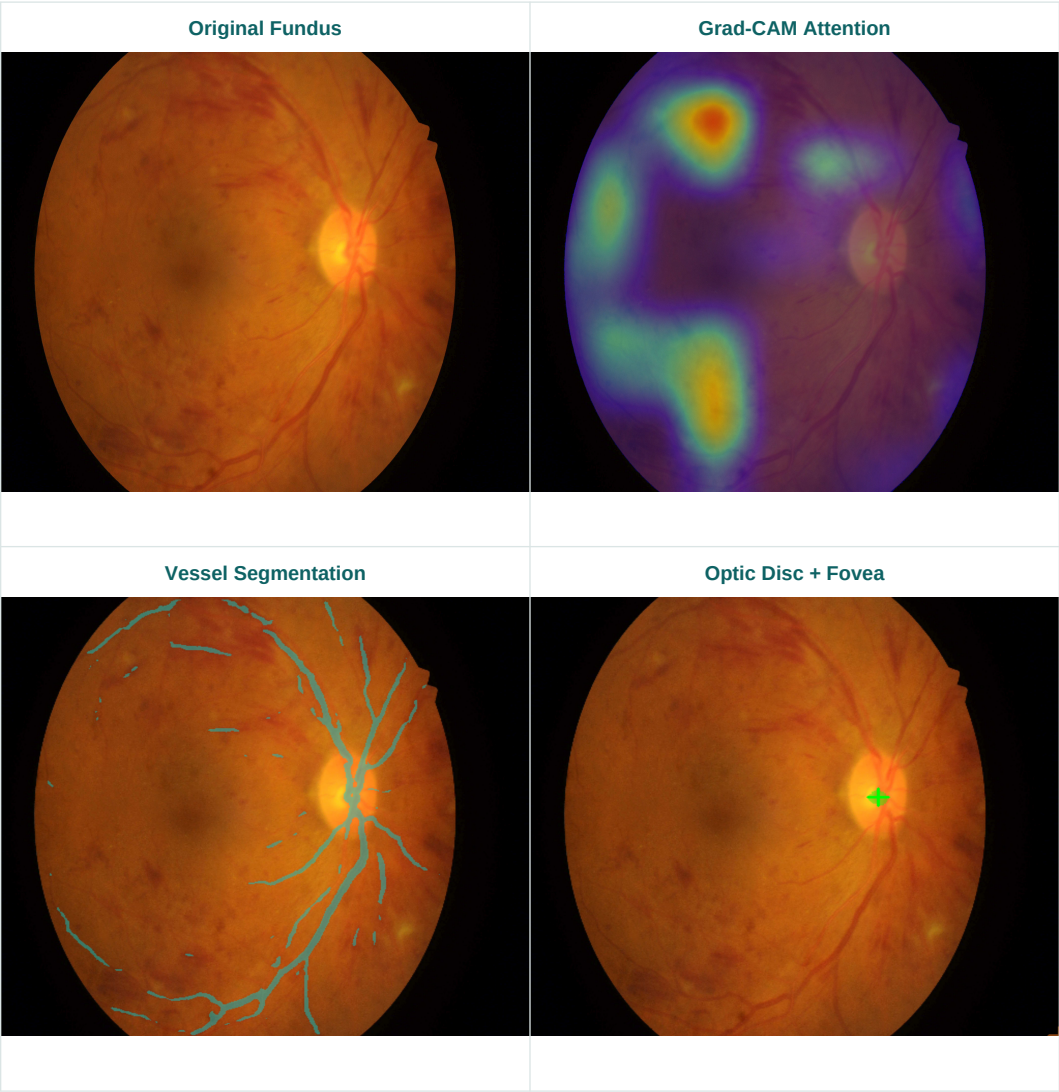

Lesion Analysis

■■ Lesion analysis not yet available.

Automated microaneurysm, exudate, hemorrhage, and neovascularization detection will be included in a future platform update.

Referral Recommendation

■ **PRIORITY REFERRAL**

Patient requires immediate referral to an ophthalmologist for detailed clinical evaluation and management.

Ophthalmologist Review

Reviewer	Dr. Smith
Decision	🔍 Assessment Modified
Final Grade (L/R)	Grade 3 / Grade None
Final Referral	Referable

Notes	Need Urgent Treatment
Reviewed at	10 Sep 2026, 15:35

AI pipeline completed in 31.3 seconds.

DISCLAIMER: This report is generated by the RetinaAI AI-assisted screening system (SIH 26038) and is intended for use as a clinical decision-support tool only. AI outputs are not a substitute for professional medical examination. Final clinical decisions must be made by a qualified healthcare professional. Grad-CAM attention maps indicate model focus regions and are not equivalent to lesion segmentation masks.

Generated by RetinaAI · SIH 26038 · 10 Sep 2026 21:06