

Patient Information

Patient ID	RTA-2407	Name	Raju
Age / Sex	33 yrs / M	Diabetes	9 years duration
Previous DR	Proliferative DR	HbA1c	—
Prev. Screening	—	Screening Date	11 Sep 2026

Image Quality Assessment

Eye	Status	Focus	Brightness	Contrast	FOV	Enhanced
Left	GOOD	714	67	100	87	No
Right	—	—	—	—	—	—

AI Screening Results

LEFT EYE	RIGHT EYE
Grade 0 No DR	— Not analysed
NON-REFERABLE	—
Confidence: 51% calibrated / 60% raw	Confidence: —
Image Quality: Good	Image Quality: N/A

Left Eye — Grade Probability Distribution

Grade 0 — No DR		60.0%
Grade 1 — Mild		35.0%
Grade 2 — Moderate		3.2%
Grade 3 — Severe		1.3%
Grade 4 — Proliferative		0.5%

Visual Evidence

Left Eye — Retinal Analysis



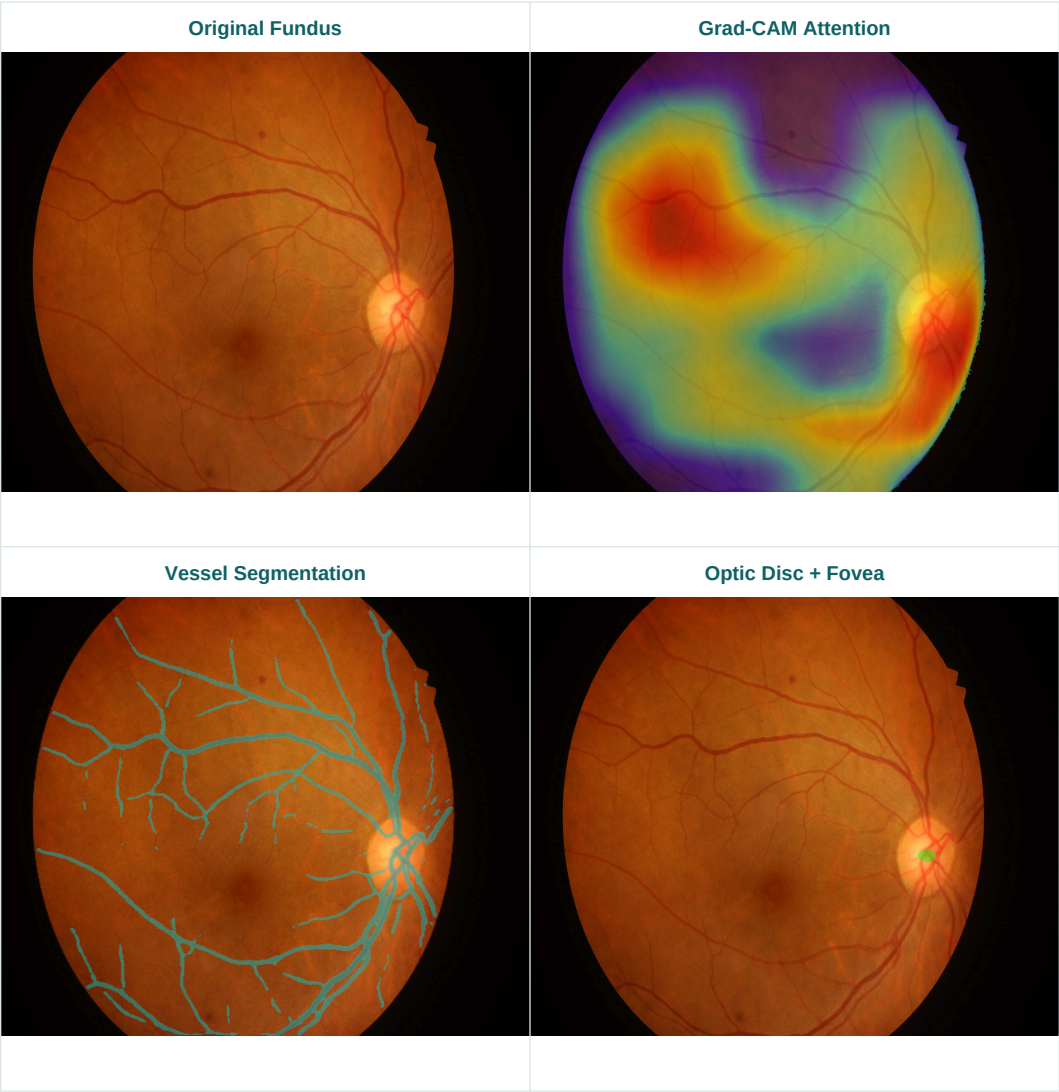

Lesion Analysis

Left Eye — Lesion Analysis

Lesion Type	Status	Confidence	Count
Microaneurysm	Detected	90%	9
Exudate	Detected	90%	2
Hemorrhage	Detected	90%	3
Neovascularization	Not detected	0%	—

Referral Recommendation

✓ ROUTINE FOLLOW-UP

Routine annual screening recommended. No immediate referral indicated.

DISCLAIMER: This report is generated by the RetinaAI AI-assisted screening system (SIH 26038) and is intended for use as a clinical decision-support tool only. AI outputs are not a substitute for professional medical examination. Final clinical decisions must be made by a qualified healthcare professional. Grad-CAM attention maps indicate model focus regions and are not equivalent to lesion segmentation masks.

Generated by RetinaAI · SIH 26038 · 11 Sep 2026 23:31