

Patient Information

Patient ID	RTA-2408	Name	harshal
Age / Sex	21 yrs / M	Diabetes	3 years duration
Previous DR	Severe NPDR	HbA1c	3.6
Prev. Screening	—	Screening Date	11 Sep 2026

Image Quality Assessment

Eye	Status	Focus	Brightness	Contrast	FOV	Enhanced
Left	GOOD	730	73	100	92	No
Right	—	—	—	—	—	—

AI Screening Results

LEFT EYE
Grade 3 Severe NPDR
REFERABLE
Confidence: 74% calibrated / 86% raw
Image Quality: Good

RIGHT EYE
— Not analysed
—
Confidence: —
Image Quality: N/A

Left Eye — Grade Probability Distribution

Grade 0 — No DR	0.1%
Grade 1 — Mild	0.1%
Grade 2 — Moderate	0.8%
Grade 3 — Severe	86.2%
Grade 4 — Proliferative	12.8%

Visual Evidence

Left Eye — Retinal Analysis



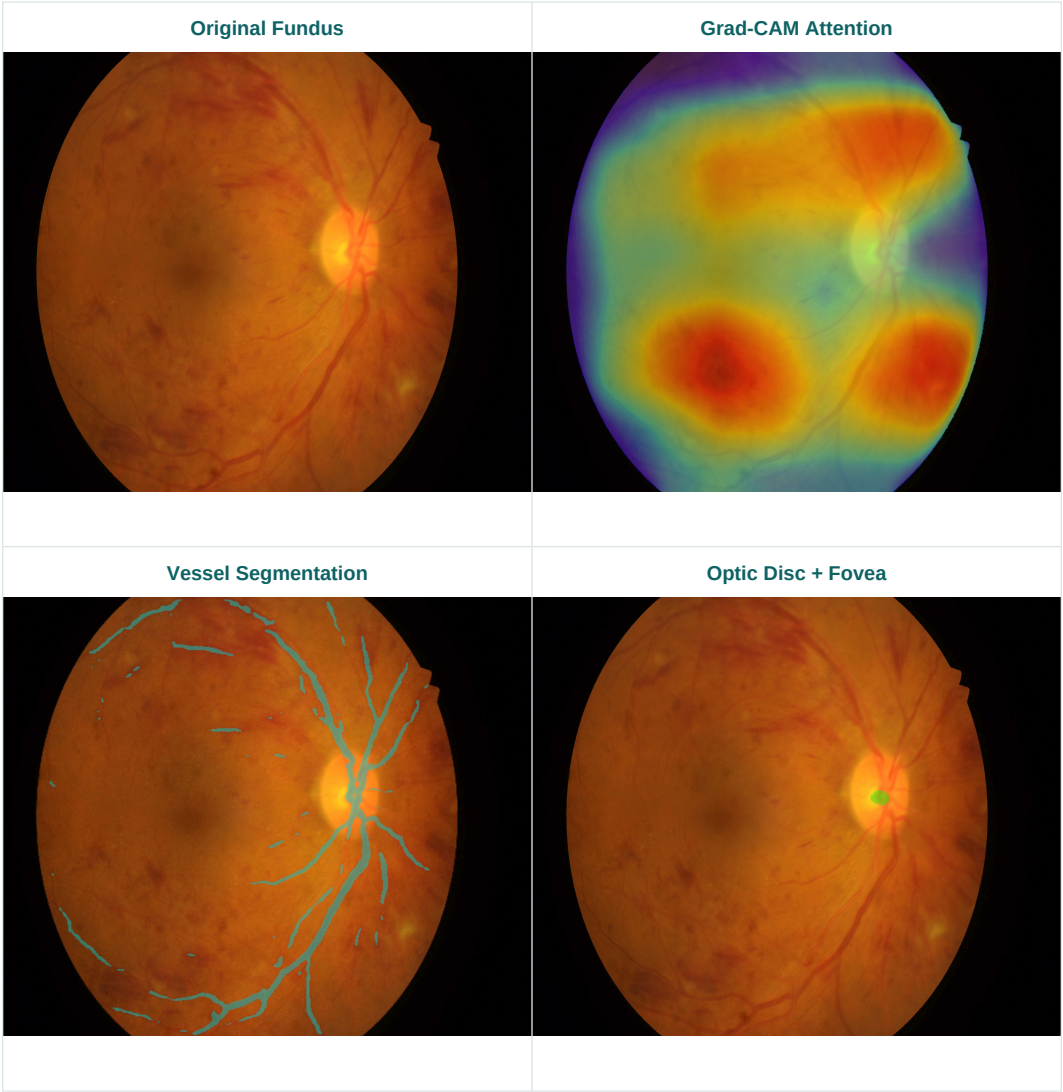

Lesion Analysis & Microvascular Pathology

Left Eye — Microvascular Lesion Breakdown

Left Eye · Lesion Overlay



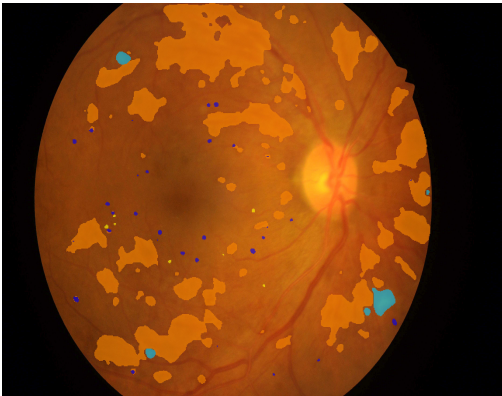

Lesion Type	Status	Confidence	Count
Microaneurysms	Detected	90%	31
Intraretinal Hemorrhages	Detected	90%	73
Hard Exudates	Detected	90%	12
Neovascularization	Not detected	—	0

● **High microvascular lesion load**

Total **116** focal lesions quantified via 5-fold ensemble.

• **Macular Advisory:** Hard exudates present — evaluate foveal proximity for DME risk.

Key: ■ Microaneurysms ■ Hemorrhages ■ Exudates

Referral Recommendation

PRIORITY REFERRAL

Patient requires immediate referral to an ophthalmologist for detailed clinical evaluation and management.

Ophthalmologist Review

Reviewer	Dr. Smith
Decision	✓ AI Result Confirmed
Final Grade (L/R)	Grade 3 / Grade None
Final Referral	Referable
Notes	—
Reviewed at	11 Sep 2026, 19:31

AI pipeline completed in 20.7 seconds.

DISCLAIMER: This report is generated by the RetinaAI AI-assisted screening system (SIH 26038) and is intended for use as a clinical decision-support tool only. AI outputs are not a substitute for professional medical examination. Final clinical decisions must be made by a qualified healthcare professional. Grad-CAM attention maps indicate model focus regions and are not equivalent to lesion segmentation masks.