

Patient Information

Patient ID	RTA-2409	Name	Pranav
Age / Sex	67 yrs / M	Diabetes	5 years duration
Previous DR	Mild NPDR	HbA1c	7.5
Prev. Screening	—	Screening Date	11 Sep 2026

Image Quality Assessment

Eye	Status	Focus	Brightness	Contrast	FOV	Enhanced
Left	GOOD	706	83	100	92	No
Right	—	—	—	—	—	—

AI Screening Results

LEFT EYE	RIGHT EYE
Grade 2 Moderate NPDR	— Not analysed
REFERABLE	—
Confidence: 41% calibrated / 51% raw	Confidence: —
Image Quality: Good	Image Quality: N/A

Left Eye — Grade Probability Distribution

Grade 0 — No DR		10.2%
Grade 1 — Mild		7.0%
Grade 2 — Moderate		51.4%
Grade 3 — Severe		28.7%
Grade 4 — Proliferative		2.8%

Visual Evidence

Left Eye — Retinal Analysis



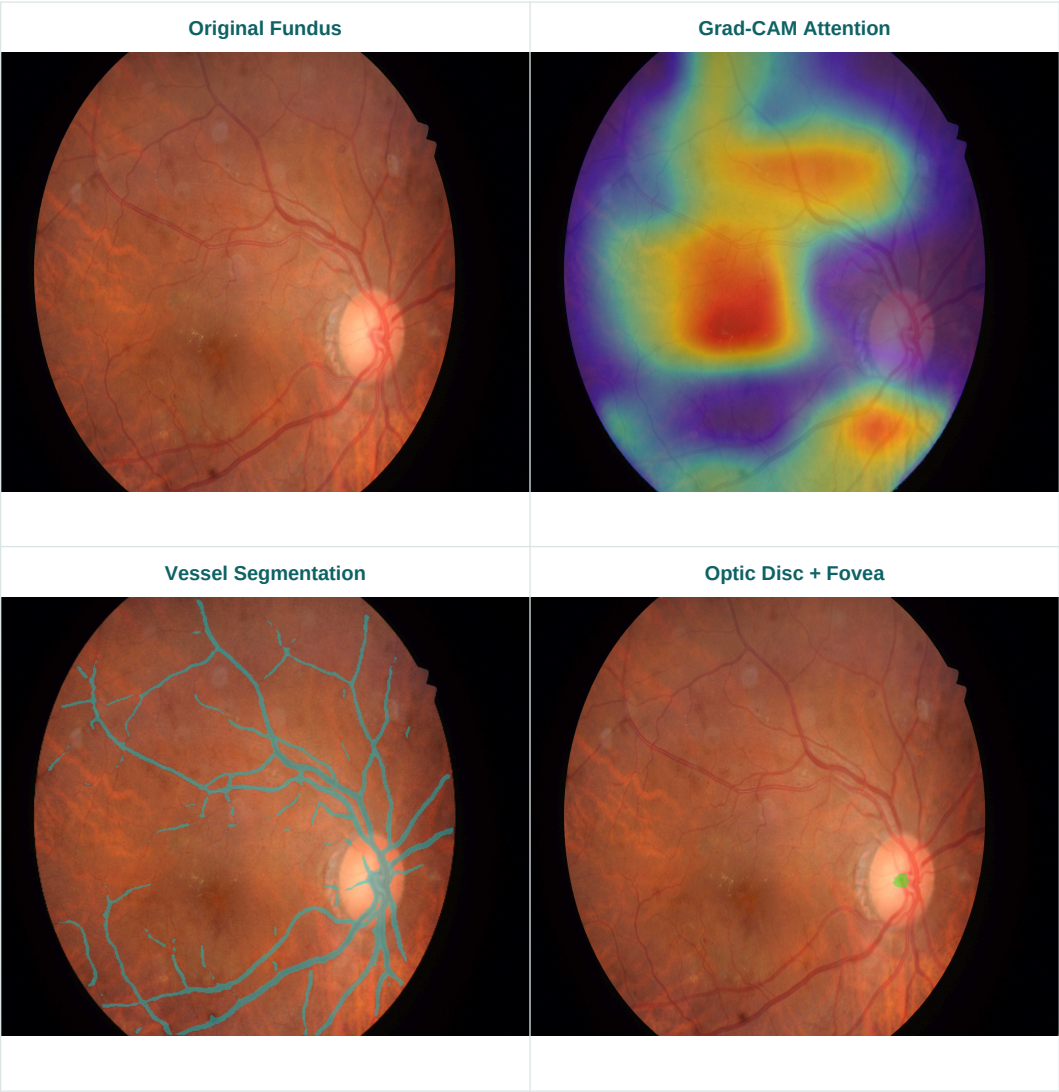

Lesion Analysis

Left Eye — Lesion Analysis

Lesion Type	Status	Confidence	Count
Microaneurysm	Detected	90%	20
Exudate	Detected	90%	28
Hemorrhage	Detected	90%	10
Neovascularization	Not detected	0%	—

Referral Recommendation

PRIORITY REFERRAL

Patient requires immediate referral to an ophthalmologist for detailed clinical evaluation and management.

Ophthalmologist Review

Reviewer	Dr. Smith
Decision	■ Flagged for Further Review
Final Grade (L/R)	Unchanged
Final Referral	Unchanged
Notes	—
Reviewed at	11 Sep 2026, 19:11

AI pipeline completed in 34.2 seconds.

DISCLAIMER: This report is generated by the RetinaAI AI-assisted screening system (SIH 26038) and is intended for use as a clinical decision-support tool only. AI outputs are not a substitute for professional medical examination. Final clinical decisions must be made by a qualified healthcare professional. Grad-CAM attention maps indicate model focus regions and are not equivalent to lesion segmentation masks.

Generated by RetinaAI · SIH 26038 · 12 Sep 2026 00:41