

Patient Information

Patient ID	RTA-2410	Name	ANIII
Age / Sex	23 yrs / M	Diabetes	3 years duration
Previous DR	Moderate NPDR	HbA1c	6.3
Prev. Screening	—	Screening Date	12 Sep 2026

Image Quality Assessment

Eye	Status	Focus	Brightness	Contrast	FOV	Enhanced
Left	GOOD	669	90	100	88	No
Right	—	—	—	—	—	—

AI Screening Results

LEFT EYE	RIGHT EYE
Grade 2 Moderate NPDR	— Not analysed
REFERABLE	—
Confidence: 68% calibrated / 84% raw	Confidence: —
Image Quality: Good	Image Quality: N/A

Left Eye — Grade Probability Distribution

Grade 0 — No DR		1.5%
Grade 1 — Mild		1.2%
Grade 2 — Moderate		83.5%
Grade 3 — Severe		12.4%
Grade 4 — Proliferative		1.3%

Visual Evidence

Left Eye — Retinal Analysis



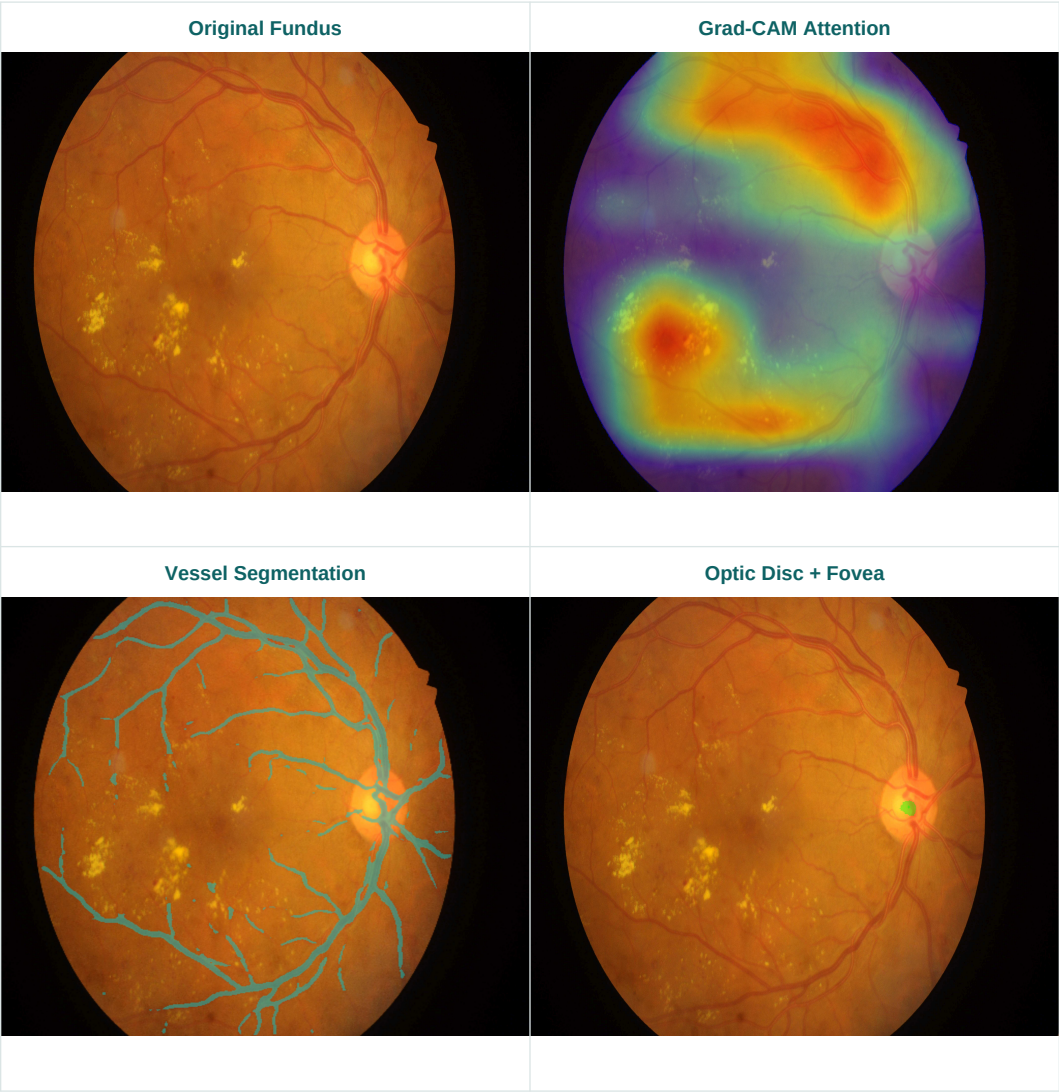

Lesion Analysis & Microvascular Pathology

Left Eye — Microvascular Lesion Breakdown

Left Eye · Lesion Overlay



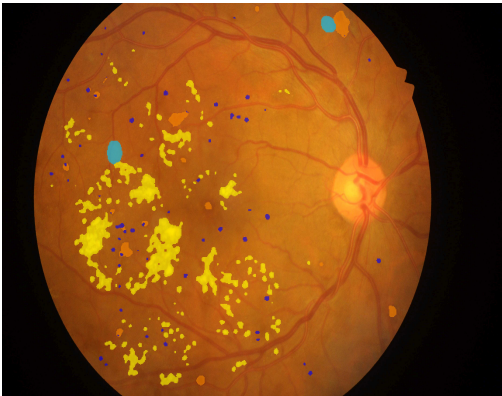

Lesion Type	Status	Confidence	Count
Microaneurysms	Detected	90%	60
Intraretinal Hemorrhages	Detected	90%	21
Hard Exudates	Detected	90%	121
Neovascularization	Not detected	—	0

● **High microvascular lesion load**

Total **202** focal lesions quantified via 5-fold ensemble.

• **Macular Advisory:** Hard exudates present — evaluate foveal proximity for DME risk.

Key: ■ Microaneurysms ■ Hemorrhages ■ Exudates

Referral Recommendation

■ PRIORITY REFERRAL

Patient requires immediate referral to an ophthalmologist for detailed clinical evaluation and management.

Ophthalmologist Review

Reviewer	Dr. Smith
Decision	✓ AI Result Confirmed
Final Grade (L/R)	Grade 2 / Grade None
Final Referral	Referable
Notes	—
Reviewed at	12 Sep 2026, 05:01

AI pipeline completed in 40.2 seconds.

DISCLAIMER: This report is generated by the RetinaAI AI-assisted screening system (SIH 26038) and is intended for use as a clinical decision-support tool only. AI outputs are not a substitute for professional medical examination. Final clinical decisions must be made by a qualified healthcare professional. Grad-CAM attention maps indicate model focus regions and are not equivalent to lesion segmentation masks.