

Patient Information

Patient ID	RTA-2411	Name	Rahul
Age / Sex	2 yrs / M	Diabetes	2 years duration
Previous DR	None	HbA1c	2
Prev. Screening	—	Screening Date	12 Sep 2026

Image Quality Assessment

Eye	Status	Focus	Brightness	Contrast	FOV	Enhanced
Left	GOOD	734	65	100	92	No
Right	GOOD	720	69	100	92	No

AI Screening Results

LEFT EYE	RIGHT EYE
Grade 4 Proliferative DR	Grade 2 Moderate NPDR
REFERABLE	REFERABLE
Image Quality: Good	Image Quality: Good

Left Eye — Grade Probability Distribution

Grade 0 — No DR		0.7%
Grade 1 — Mild		5.1%
Grade 2 — Moderate		3.6%
Grade 3 — Severe		35.7%
Grade 4 — Proliferative		54.9%

Right Eye — Grade Probability Distribution

Grade 0 — No DR		0.5%
Grade 1 — Mild		4.8%
Grade 2 — Moderate		92.1%
Grade 3 — Severe		1.4%
Grade 4 — Proliferative		1.2%

Visual Evidence

Left Eye — Retinal Analysis



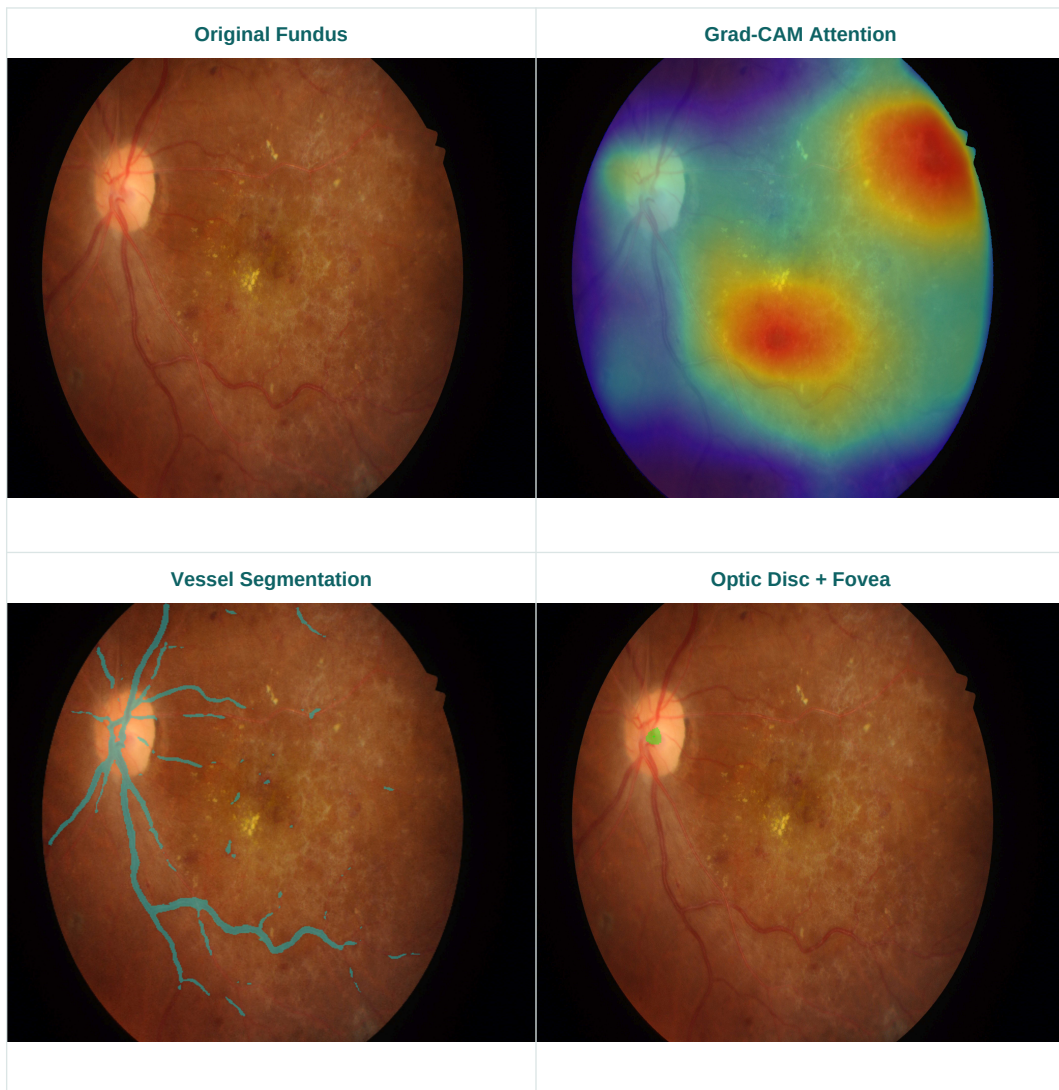

Right Eye — Retinal Analysis



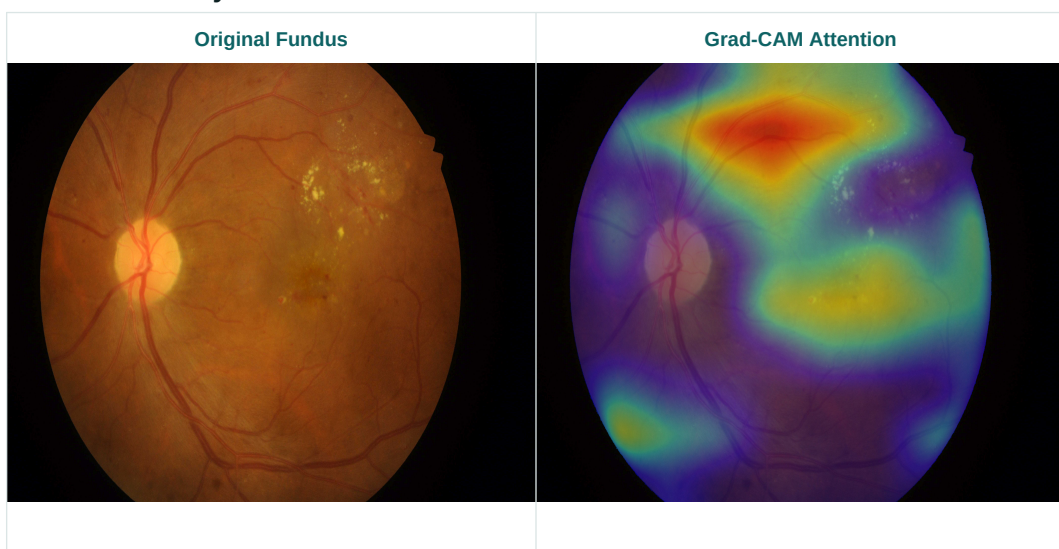

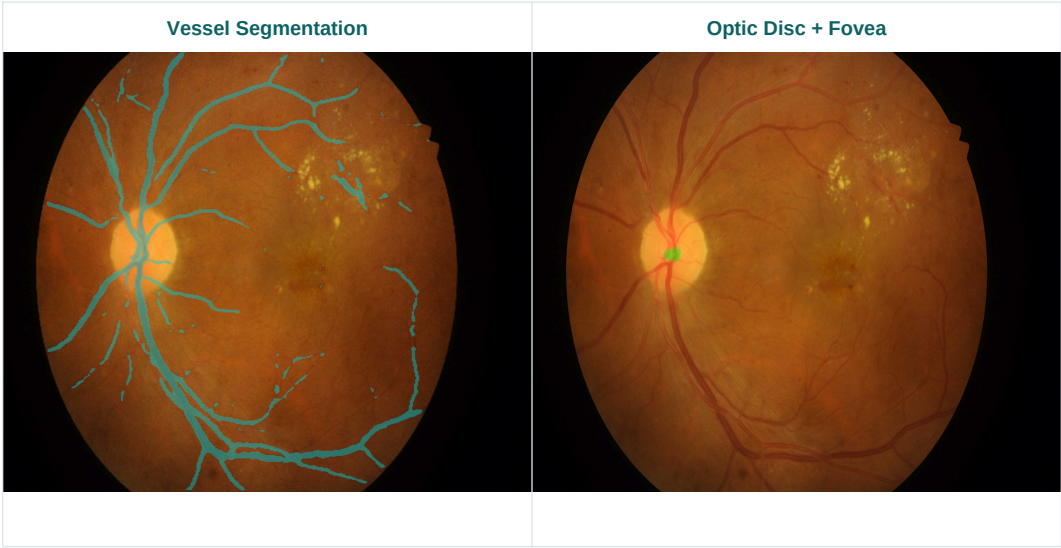

Lesion Analysis & Microvascular Pathology

Left Eye — Microvascular Lesion Breakdown



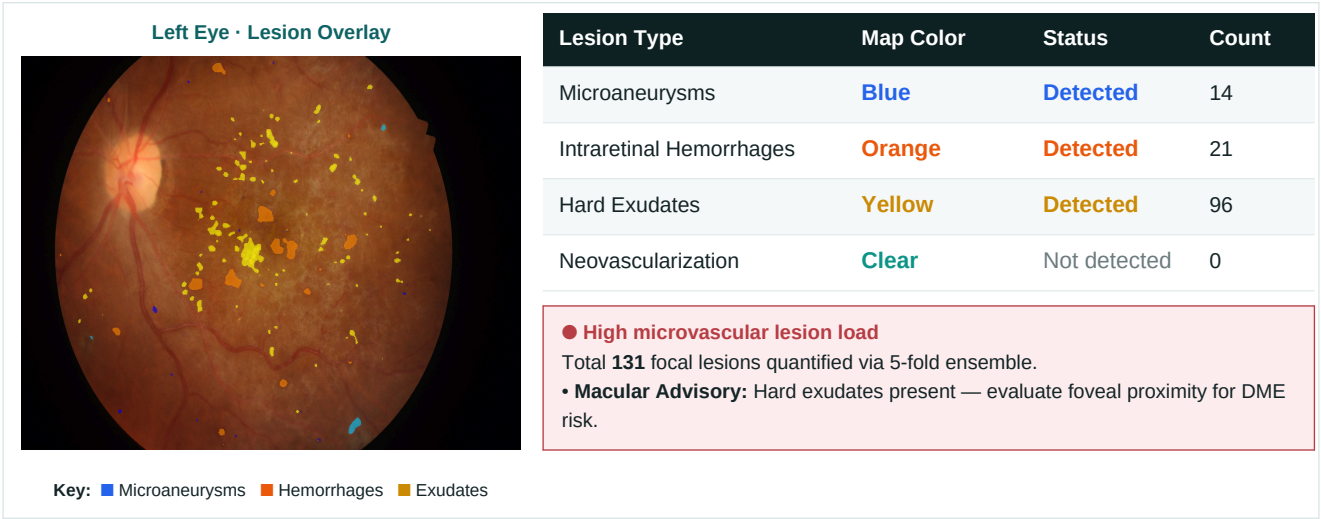

Right Eye — Microvascular Lesion Breakdown



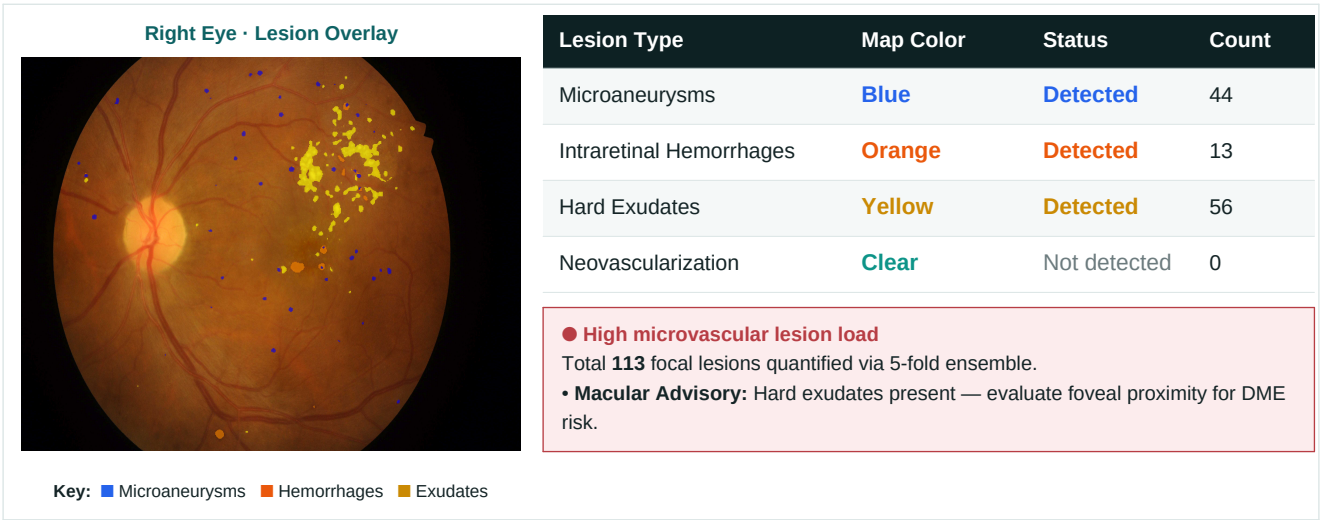

Referral Recommendation

PRIORITY REFERRAL

Patient requires immediate referral to an ophthalmologist for detailed clinical evaluation and management.

Ophthalmologist Review

Reviewer	Dr. Smith
Decision	✓ AI Result Confirmed
Final Grade (L/R)	Grade 4 / Grade 2
Final Referral	Referable
Notes	—
Reviewed at	12 Sep 2026, 05:26

AI pipeline completed in 62.1 seconds.

DISCLAIMER: This report is generated by the RetinaAI AI-assisted screening system (SIH 26038) and is intended for use as a clinical decision-support tool only. AI outputs are not a substitute for professional medical examination. Final clinical decisions must be made by a qualified healthcare professional. Grad-CAM attention maps indicate model focus regions and are not equivalent to lesion segmentation masks.