

Patient Information

|                 |            |                |                   |
|-----------------|------------|----------------|-------------------|
| Patient ID      | RTA-2413   | Name           | on k              |
| Age / Sex       | 18 yrs / M | Diabetes       | 21 years duration |
| Previous DR     | Unknown    | HbA1c          | 8.2               |
| Prev. Screening | —          | Screening Date | 12 Sep 2026       |

Image Quality Assessment

| Eye   | Status | Focus | Brightness | Contrast | FOV | Enhanced |
|-------|--------|-------|------------|----------|-----|----------|
| Left  | GOOD   | 678   | 44         | 100      | 92  | No       |
| Right | —      | —     | —          | —        | —   | —        |

AI Screening Results

| LEFT EYE                                       | RIGHT EYE                            |
|------------------------------------------------|--------------------------------------|
| <div>Grade 4</div> <div>Proliferative DR</div> | <div>—</div> <div>Not analysed</div> |
| <div>REFERABLE</div>                           | <div>—</div>                         |
| <div>Image Quality: Good</div>                 | <div>Image Quality: N/A</div>        |

Left Eye — Grade Probability Distribution

|                         |  |       |
|-------------------------|--|-------|
| Grade 0 — No DR         |  | 0.1%  |
| Grade 1 — Mild          |  | 0.1%  |
| Grade 2 — Moderate      |  | 0.5%  |
| Grade 3 — Severe        |  | 19.2% |
| Grade 4 — Proliferative |  | 80.1% |

Visual Evidence

Left Eye — Retinal Analysis



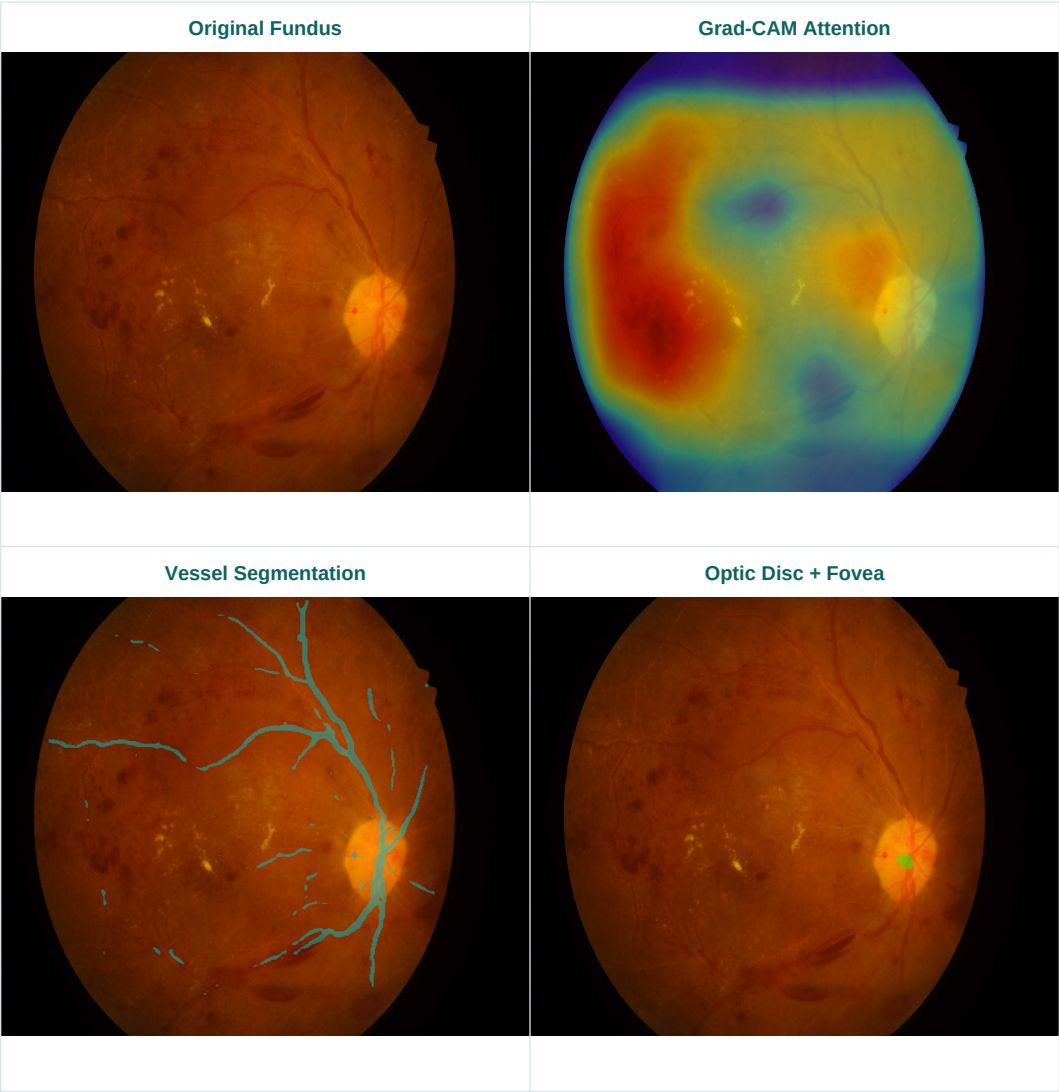

Lesion Analysis & Microvascular Pathology

Left Eye — Microvascular Lesion Breakdown

| Left Eye · Lesion Overlay                                                             |  | Lesion Type                                                                                                                                                                                                                        | Map Color | Status       | Count |
|---------------------------------------------------------------------------------------|--|------------------------------------------------------------------------------------------------------------------------------------------------------------------------------------------------------------------------------------|-----------|--------------|-------|
|    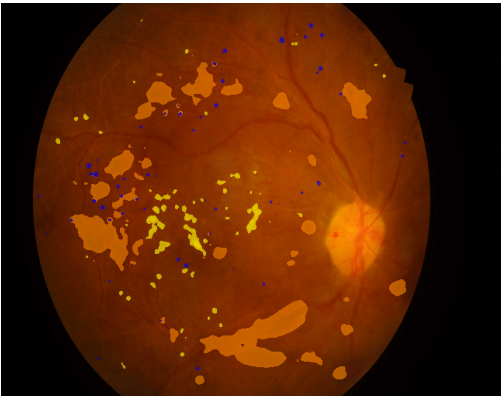 |  | Microaneurysms                                                                                                                                                                                                                     | Blue      | Detected     | 56    |
|                                                                                       |  | Intraretinal Hemorrhages                                                                                                                                                                                                           | Orange    | Detected     | 48    |
|                                                                                       |  | Hard Exudates                                                                                                                                                                                                                      | Yellow    | Detected     | 57    |
|                                                                                       |  | Neovascularization                                                                                                                                                                                                                 | Clear     | Not detected | 0     |
|                                                                                       |  | <div>● <b>High microvascular lesion load</b></div> <div>Total <b>161</b> focal lesions quantified via 5-fold ensemble.</div> <div>• <b>Macular Advisory:</b> Hard exudates present — evaluate foveal proximity for DME risk.</div> |           |              |       |
| Key: <span>■</span> Microaneurysms <span>■</span> Hemorrhages <span>■</span> Exudates |  |                                                                                                                                                                                                                                    |           |              |       |

Referral Recommendation

**■ PRIORITY REFERRAL**

Patient requires immediate referral to an ophthalmologist for detailed clinical evaluation and management.

**Ophthalmologist Review**

|                   |                       |
|-------------------|-----------------------|
| Reviewer          | Dr. Smith             |
| Decision          | ✓ AI Result Confirmed |
| Final Grade (L/R) | Grade 4 / Grade None  |
| Final Referral    | Referable             |
| Notes             | —                     |
| Reviewed at       | 12 Sep 2026, 05:48    |

AI pipeline completed in 38.7 seconds.

*DISCLAIMER: This report is generated by the RetinaAI AI-assisted screening system (SIH 26038) and is intended for use as a clinical decision-support tool only. AI outputs are not a substitute for professional medical examination. Final clinical decisions must be made by a qualified healthcare professional. Grad-CAM attention maps indicate model focus regions and are not equivalent to lesion segmentation masks.*