

Patient Information

Patient ID	RTA-2412	Name	Ajay
Age / Sex	4 yrs / M	Diabetes	3 years duration
Previous DR	Mild NPDR	HbA1c	5
Prev. Screening	—	Screening Date	12 Sep 2026

Image Quality Assessment

Eye	Status	Focus	Brightness	Contrast	FOV	Enhanced
Left	GOOD	692	77	100	91	No
Right	—	—	—	—	—	—

AI Screening Results

LEFT EYE	RIGHT EYE
Grade 4 Proliferative DR	— Not analysed
REFERABLE	—
Image Quality: Good	Image Quality: N/A

Left Eye — Grade Probability Distribution

Grade 0 — No DR		3.2%
Grade 1 — Mild		1.4%
Grade 2 — Moderate		17.0%
Grade 3 — Severe		11.9%
Grade 4 — Proliferative		66.5%

Visual Evidence

Left Eye — Retinal Analysis



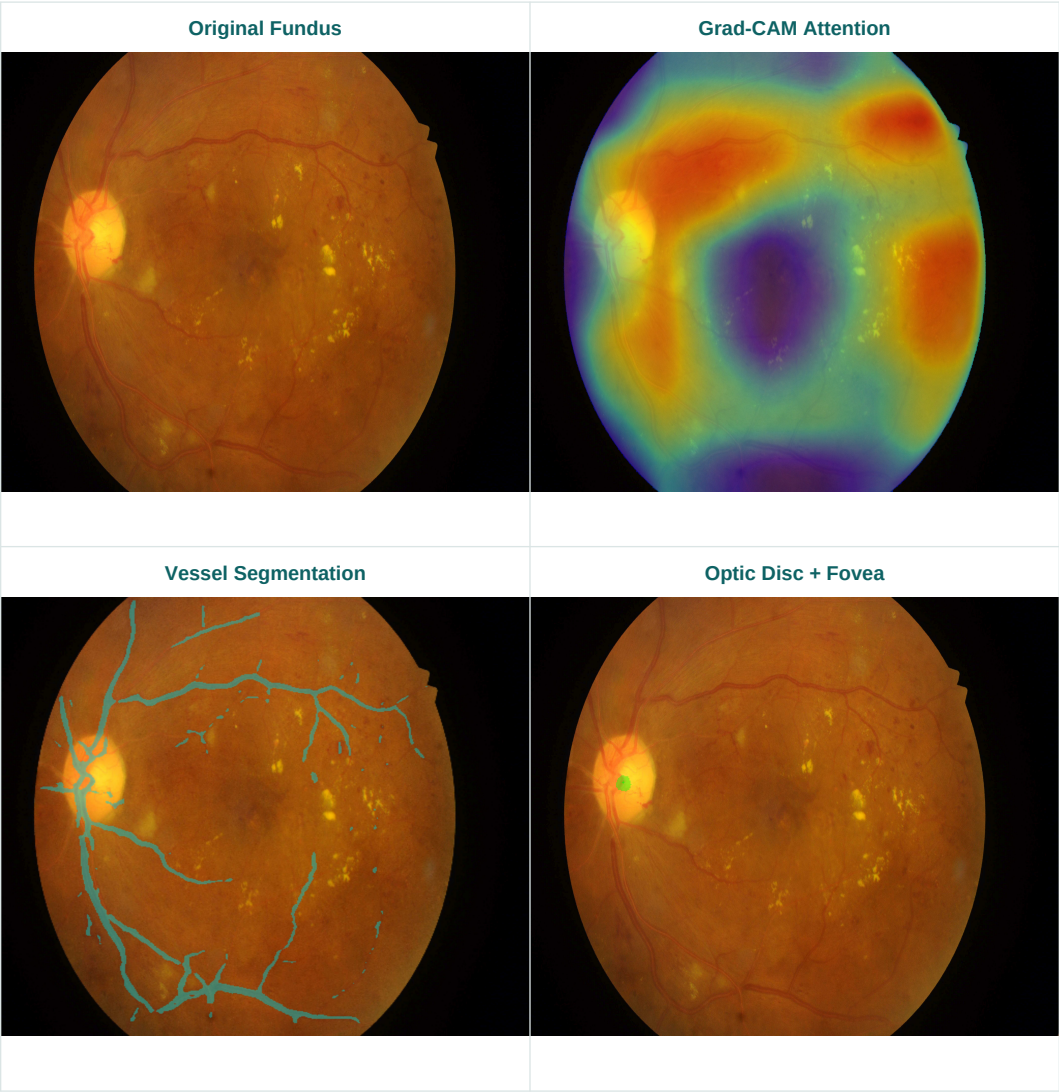

Lesion Analysis & Microvascular Pathology

Left Eye — Microvascular Lesion Breakdown

Left Eye · Lesion Overlay 	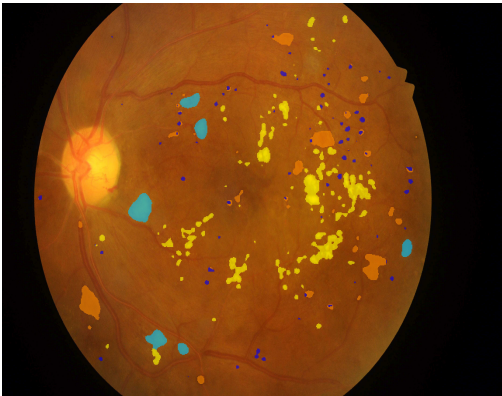 Lesion Type	Map Color	Status	Count
	Microaneurysms	Blue	Detected	74
	Intraretinal Hemorrhages	Orange	Detected	40
	Hard Exudates	Yellow	Detected	89
	Neovascularization	Clear	Not detected	0
● High microvascular lesion load Total 203 focal lesions quantified via 5-fold ensemble. • Macular Advisory: Hard exudates present — evaluate foveal proximity for DME risk.				
Key: ■ Microaneurysms ■ Hemorrhages ■ Exudates				

Referral Recommendation

■ **PRIORITY REFERRAL**

Patient requires immediate referral to an ophthalmologist for detailed clinical evaluation and management.

AI pipeline completed in 39.3 seconds.

DISCLAIMER: This report is generated by the RetinaAI AI-assisted screening system (SIH 26038) and is intended for use as a clinical decision-support tool only. AI outputs are not a substitute for professional medical examination. Final clinical decisions must be made by a qualified healthcare professional. Grad-CAM attention maps indicate model focus regions and are not equivalent to lesion segmentation masks.

Generated by RetinaAI · SIH 26038 · 12 Sep 2026 16:09