

Patient Information

|                 |            |                |                  |
|-----------------|------------|----------------|------------------|
| Patient ID      | RTA-2413   | Name           | Harshal More     |
| Age / Sex       | 21 yrs / M | Diabetes       | 8 years duration |
| Previous DR     | None       | HbA1c          | —                |
| Prev. Screening | —          | Screening Date | 12 Sep 2026      |

Image Quality Assessment

| Eye   | Status | Focus | Brightness | Contrast | FOV | Enhanced |
|-------|--------|-------|------------|----------|-----|----------|
| Left  | GOOD   | 673   | 95         | 100      | 86  | No       |
| Right | —      | —     | —          | —        | —   | —        |

AI Screening Results

| LEFT EYE                                | RIGHT EYE                            |
|-----------------------------------------|--------------------------------------|
| <div>Grade 1</div> <div>Mild NPDR</div> | <div>—</div> <div>Not analysed</div> |
| <div>NON-REFERABLE</div>                | <div>—</div>                         |
| <div>Image Quality: Good</div>          | <div>Image Quality: N/A</div>        |

Left Eye — Grade Probability Distribution

|                         |             |       |
|-------------------------|-------------|-------|
| Grade 0 — No DR         | <div></div> | 54.5% |
| Grade 1 — Mild          | <div></div> | 34.8% |
| Grade 2 — Moderate      | <div></div> | 2.5%  |
| Grade 3 — Severe        | <div></div> | 3.0%  |
| Grade 4 — Proliferative | <div></div> | 5.1%  |

Visual Evidence

Left Eye — Retinal Analysis



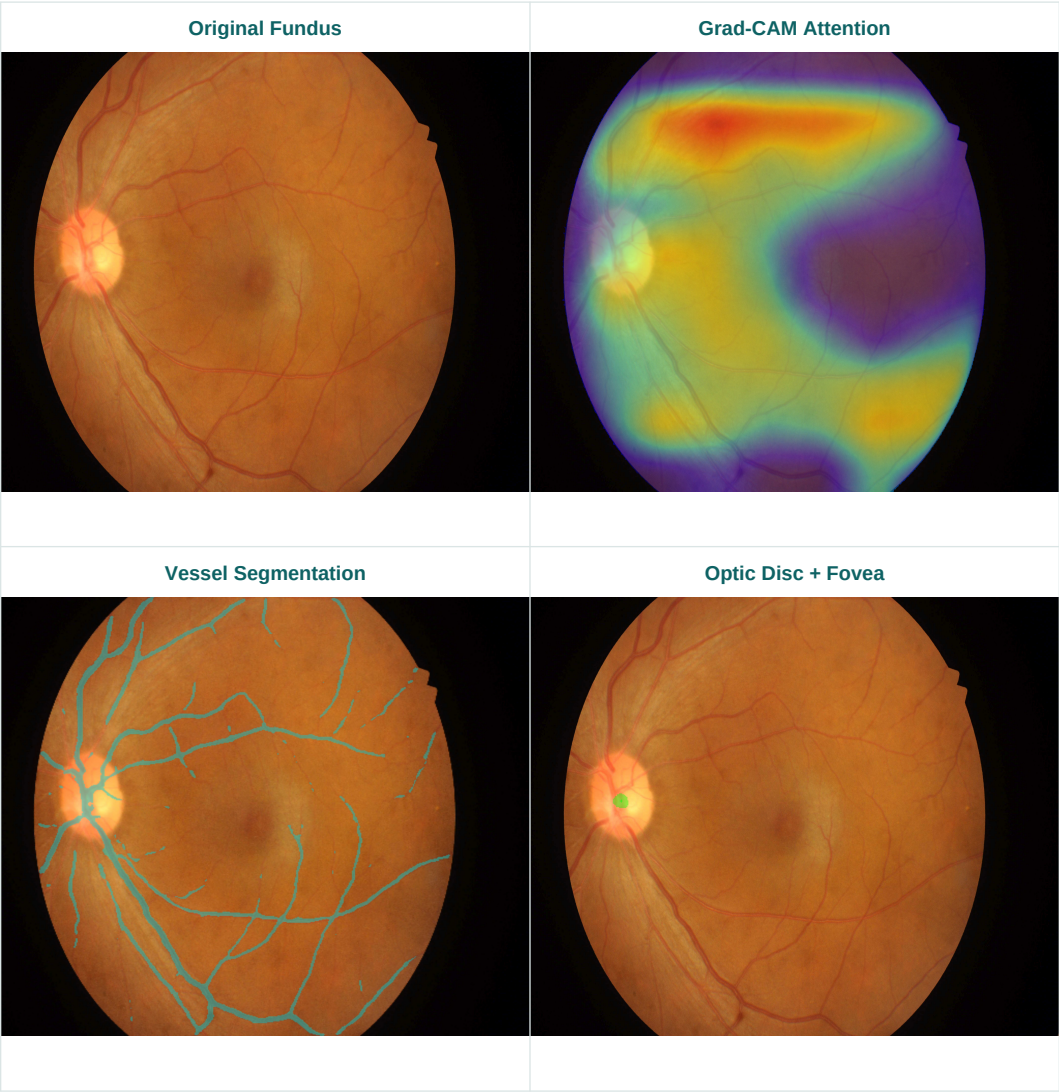

Lesion Analysis & Microvascular Pathology

Left Eye — Microvascular Lesion Breakdown

Left Eye · Lesion Overlay



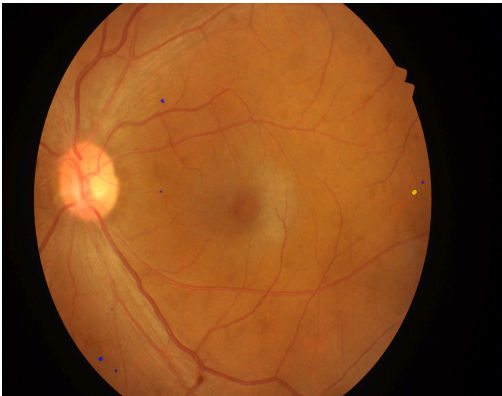

| Lesion Type              | Map Color | Status       | Count |
|--------------------------|-----------|--------------|-------|
| Microaneurysms           | Blue      | Detected     | 6     |
| Intraretinal Hemorrhages | Orange    | Not detected | 0     |
| Hard Exudates            | Yellow    | Detected     | 1     |
| Neovascularization       | Clear     | Not detected | 0     |

● **Moderate microvascular lesion load**

Total 7 focal lesions quantified via 5-fold ensemble.

• **Macular Advisory:** Hard exudates present — evaluate foveal proximity for DME risk.

Key: ■ Microaneurysms ■ Hemorrhages ■ Exudates

Referral Recommendation

✓ ROUTINE FOLLOW-UP

Routine annual screening recommended. No immediate referral indicated.

Ophthalmologist Review

|                   |                              |
|-------------------|------------------------------|
| Reviewer          | Dr. Smith                    |
| Decision          | ↘ Assessment Modified        |
| Final Grade (L/R) | Grade 1 / Grade None         |
| Final Referral    | Non-referable                |
| Notes             | Detected Grade 1 On left Eye |
| Reviewed at       | 12 Sep 2026, 10:58           |

AI pipeline completed in 35.4 seconds.

DISCLAIMER: This report is generated by the RetinaAI AI-assisted screening system (SIH 26038) and is intended for use as a clinical decision-support tool only. AI outputs are not a substitute for professional medical examination. Final clinical decisions must be made by a qualified healthcare professional. Grad-CAM attention maps indicate model focus regions and are not equivalent to lesion segmentation masks.

Generated by RetinaAI · SIH 26038 · 12 Sep 2026 16:28