

Patient Information

Patient ID	RTA-2413	Name	Harshal More
Age / Sex	21 yrs / M	Diabetes	8 years duration
Previous DR	None	HbA1c	—
Prev. Screening	—	Screening Date	12 Sep 2026

Image Quality Assessment

Eye	Status	Focus	Brightness	Contrast	FOV	Enhanced
Left	GOOD	663	89	100	92	No
Right	—	—	—	—	—	—

AI Screening Results

LEFT EYE	RIGHT EYE
Grade 2 Moderate NPDR	— Not analysed
REFERABLE	—
Image Quality: Good	Image Quality: N/A

Left Eye — Grade Probability Distribution

Grade 0 — No DR		5.5%
Grade 1 — Mild		6.7%
Grade 2 — Moderate		82.4%
Grade 3 — Severe		3.8%
Grade 4 — Proliferative		1.6%

Visual Evidence

Left Eye — Retinal Analysis



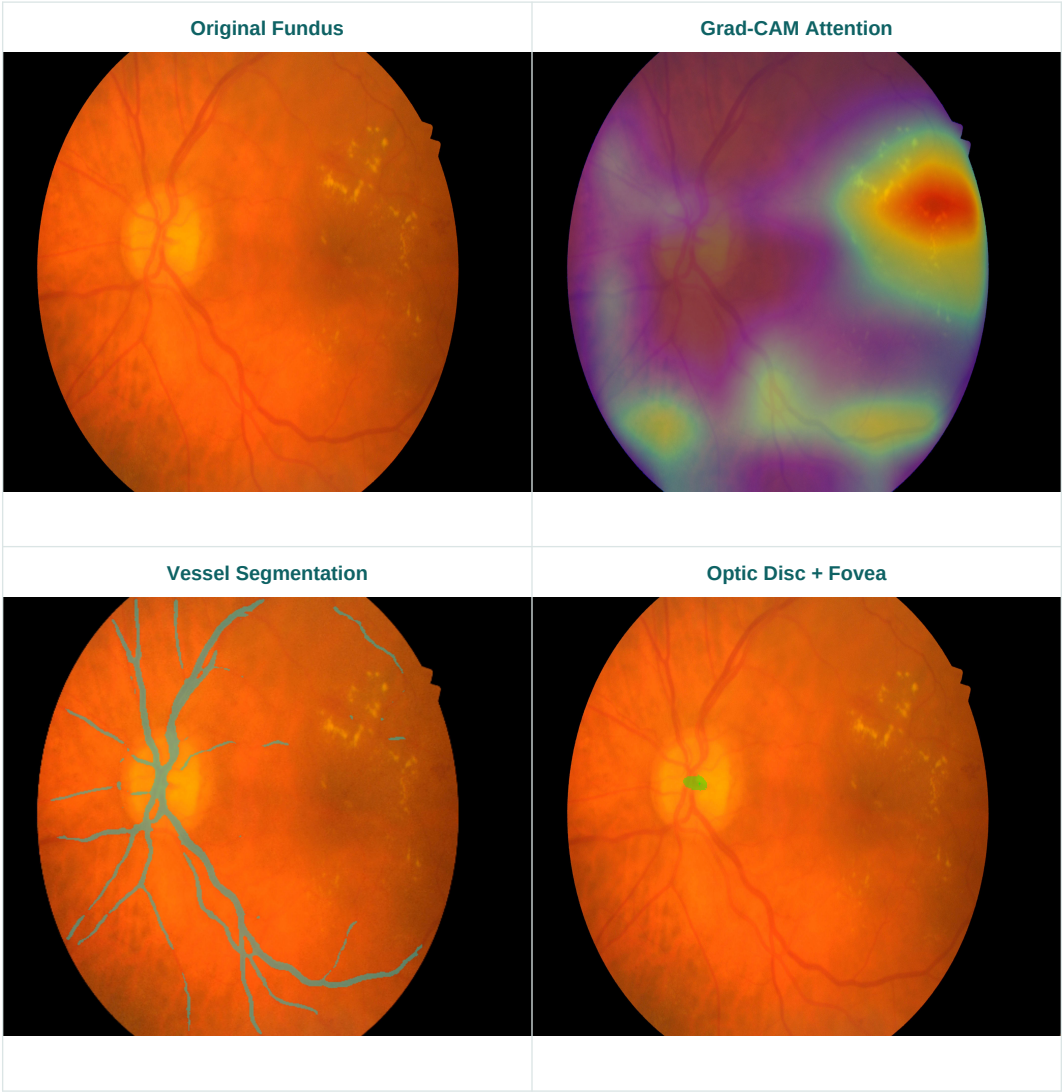

Lesion Analysis & Microvascular Pathology

Left Eye — Microvascular Lesion Breakdown

Left Eye · Lesion Overlay 	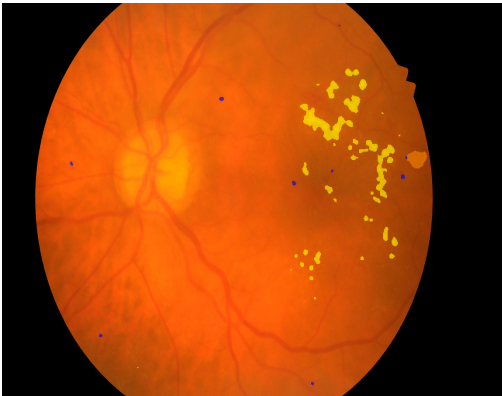 Lesion Type	Map Color	Status	Count
	Microaneurysms	Blue	Detected	9
	Intraretinal Hemorrhages	Orange	Detected	3
	Hard Exudates	Yellow	Detected	36
	Neovascularization	Clear	Not detected	0
● High microvascular lesion load Total 48 focal lesions quantified via 5-fold ensemble. • Macular Advisory: Hard exudates present — evaluate foveal proximity for DME risk.				
Key: ■ Microaneurysms ■ Hemorrhages ■ Exudates				

Referral Recommendation

PRIORITY REFERRAL

Patient requires immediate referral to an ophthalmologist for detailed clinical evaluation and management.

Ophthalmologist Review

Reviewer	Dr. Smith
Decision	✓ AI Result Confirmed
Final Grade (L/R)	Grade 2 / Grade None
Final Referral	Referable
Notes	—
Reviewed at	12 Sep 2026, 11:08

AI pipeline completed in 32.6 seconds.

DISCLAIMER: This report is generated by the RetinaAI AI-assisted screening system (SIH 26038) and is intended for use as a clinical decision-support tool only. AI outputs are not a substitute for professional medical examination. Final clinical decisions must be made by a qualified healthcare professional. Grad-CAM attention maps indicate model focus regions and are not equivalent to lesion segmentation masks.