

Patient Information

Patient ID	RTA-2413	Name	Harshal More
Age / Sex	21 yrs / M	Diabetes	8 years duration
Previous DR	None	HbA1c	—
Prev. Screening	—	Screening Date	12 Sep 2026

Image Quality Assessment

Eye	Status	Focus	Brightness	Contrast	FOV	Enhanced
Left	GOOD	655	96	100	88	No
Right	—	—	—	—	—	—

AI Screening Results

LEFT EYE	RIGHT EYE
Grade 3 Severe NPDR	— Not analysed
REFERABLE	—
Image Quality: Good	Image Quality: N/A

Left Eye — Grade Probability Distribution

Grade 0 — No DR		0.5%
Grade 1 — Mild		0.1%
Grade 2 — Moderate		5.3%
Grade 3 — Severe		71.8%
Grade 4 — Proliferative		22.2%

Visual Evidence

Left Eye — Retinal Analysis



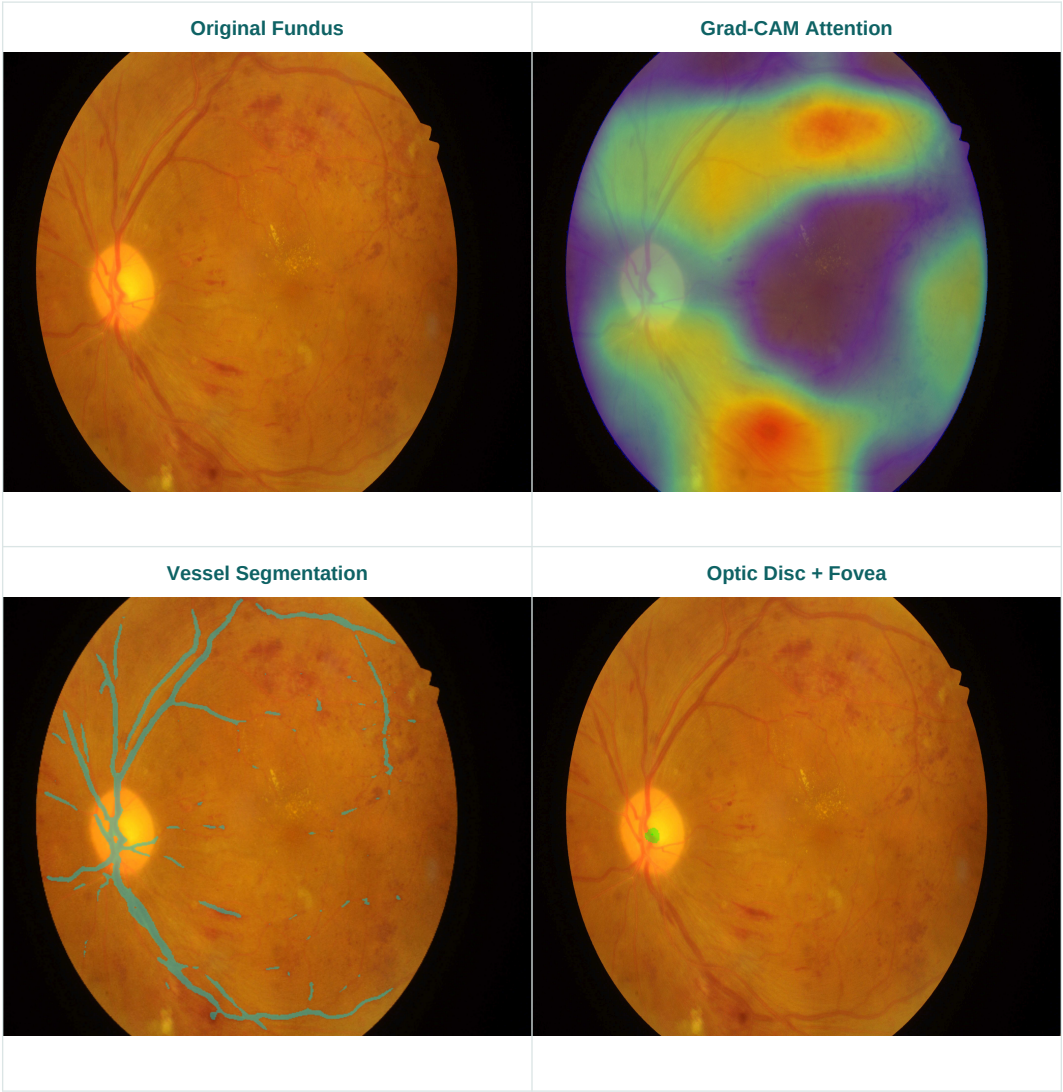

Lesion Analysis & Microvascular Pathology

Left Eye — Microvascular Lesion Breakdown

Left Eye · Lesion Overlay



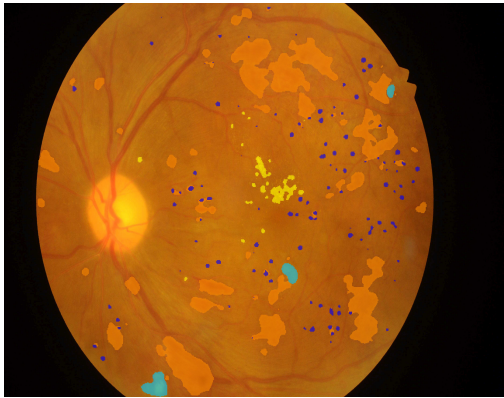

Lesion Type	Map Color	Status	Count
Microaneurysms	Blue	Detected	112
Intraretinal Hemorrhages	Orange	Detected	68
Hard Exudates	Yellow	Detected	22
Neovascularization	Clear	Not detected	0

● **High microvascular lesion load**

Total 202 focal lesions quantified via 5-fold ensemble.

• **Macular Advisory:** Hard exudates present — evaluate foveal proximity for DME risk.

Key: ■ Microaneurysms ■ Hemorrhages ■ Exudates

Referral Recommendation

■ **PRIORITY REFERRAL**

Patient requires immediate referral to an ophthalmologist for detailed clinical evaluation and management.

AI pipeline completed in 32.8 seconds.

DISCLAIMER: This report is generated by the RetinaAI AI-assisted screening system (SIH 26038) and is intended for use as a clinical decision-support tool only. AI outputs are not a substitute for professional medical examination. Final clinical decisions must be made by a qualified healthcare professional. Grad-CAM attention maps indicate model focus regions and are not equivalent to lesion segmentation masks.

Generated by RetinaAI · SIH 26038 · 15 Sep 2026 13:51