

Patient Information

|                 |            |                |                  |
|-----------------|------------|----------------|------------------|
| Patient ID      | RTA-2416   | Name           | Aniket Wahul     |
| Age / Sex       | 23 yrs / M | Diabetes       | 4 years duration |
| Previous DR     | Mild NPDR  | HbA1c          | —                |
| Prev. Screening | —          | Screening Date | 12 Sep 2026      |

Image Quality Assessment

| Eye   | Status | Focus | Brightness | Contrast | FOV | Enhanced |
|-------|--------|-------|------------|----------|-----|----------|
| Left  | GOOD   | 720   | 69         | 100      | 92  | No       |
| Right | GOOD   | 730   | 73         | 100      | 92  | No       |

AI Screening Results

| LEFT EYE                                    | RIGHT EYE                                 |
|---------------------------------------------|-------------------------------------------|
| <div>Grade 2</div> <div>Moderate NPDR</div> | <div>Grade 3</div> <div>Severe NPDR</div> |
| REFERABLE                                   | REFERABLE                                 |
| Image Quality: Good                         | Image Quality: Good                       |

Left Eye — Grade Probability Distribution

|                         |  |       |
|-------------------------|--|-------|
| Grade 0 — No DR         |  | 0.5%  |
| Grade 1 — Mild          |  | 4.8%  |
| Grade 2 — Moderate      |  | 92.1% |
| Grade 3 — Severe        |  | 1.4%  |
| Grade 4 — Proliferative |  | 1.2%  |

Right Eye — Grade Probability Distribution

|                         |  |       |
|-------------------------|--|-------|
| Grade 0 — No DR         |  | 0.1%  |
| Grade 1 — Mild          |  | 0.1%  |
| Grade 2 — Moderate      |  | 0.8%  |
| Grade 3 — Severe        |  | 86.2% |
| Grade 4 — Proliferative |  | 12.8% |

## Visual Evidence

### Left Eye — Retinal Analysis



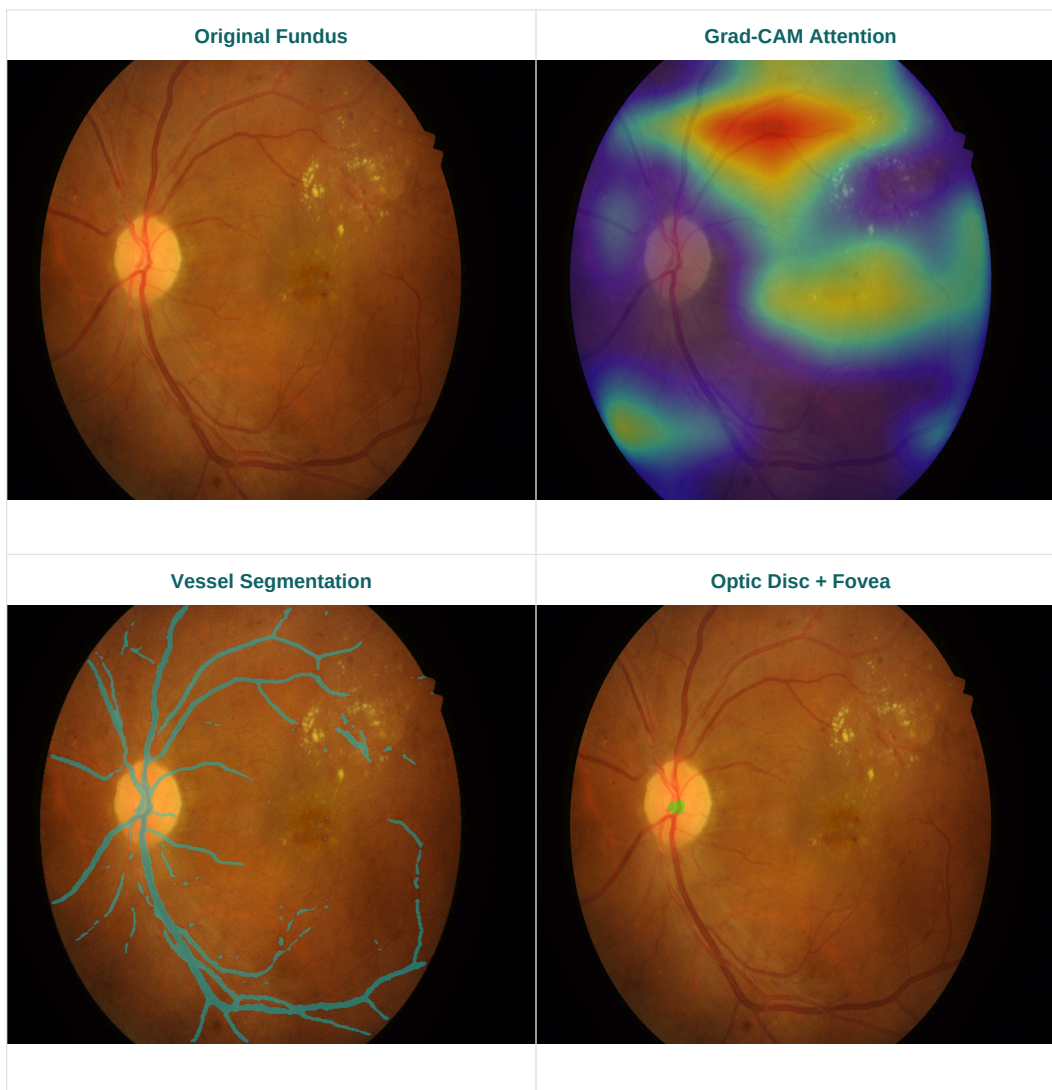

### Right Eye — Retinal Analysis



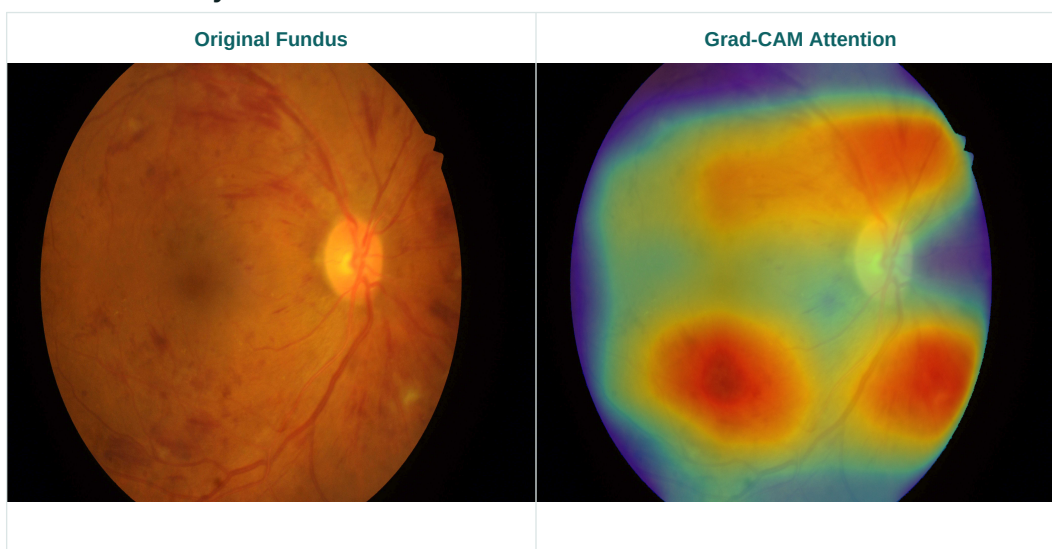

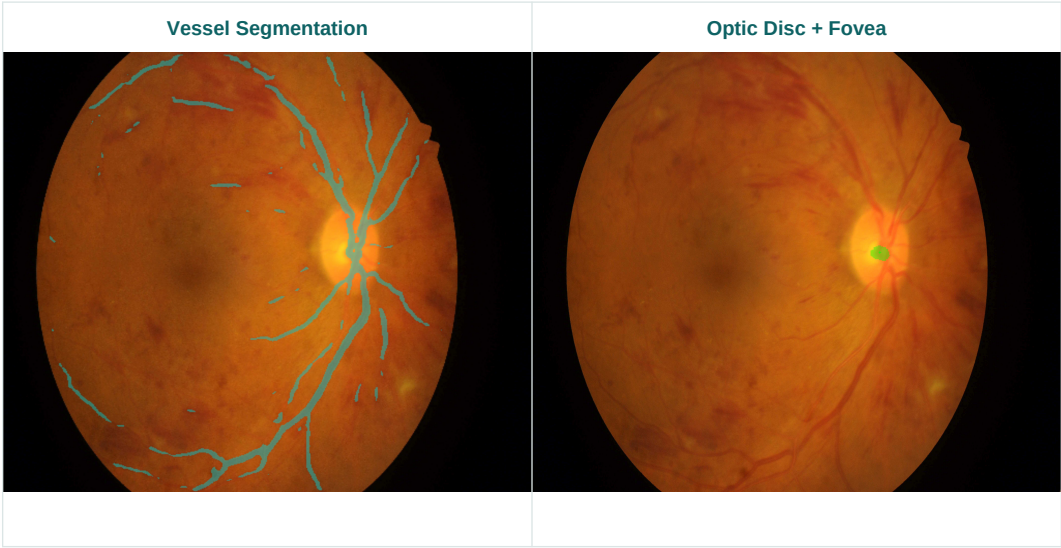

Lesion Analysis & Microvascular Pathology

Left Eye — Microvascular Lesion Breakdown



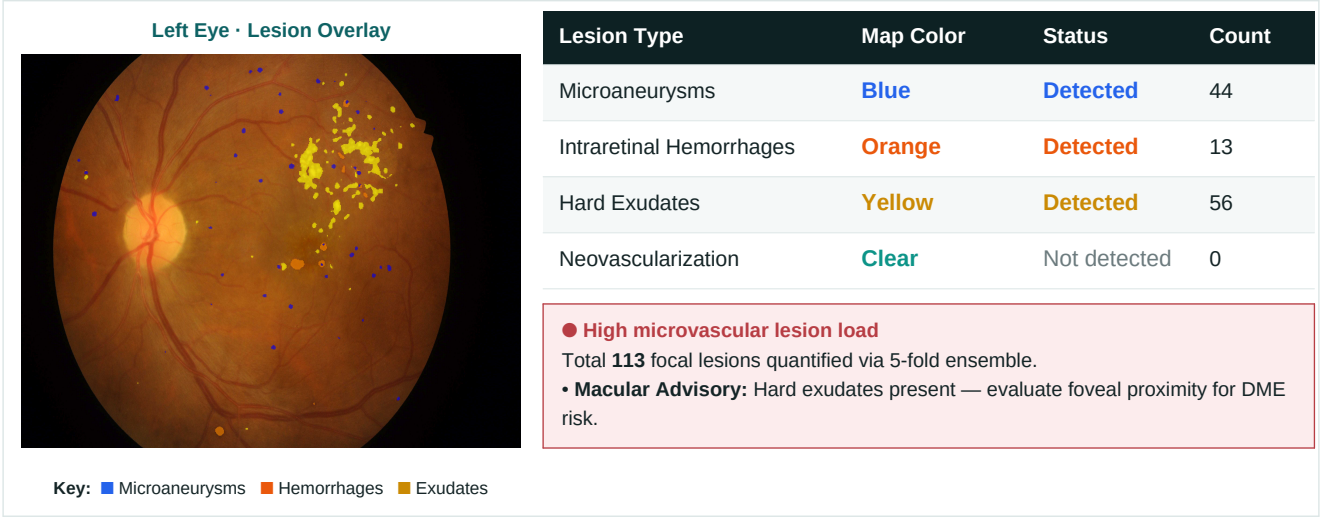

Right Eye — Microvascular Lesion Breakdown



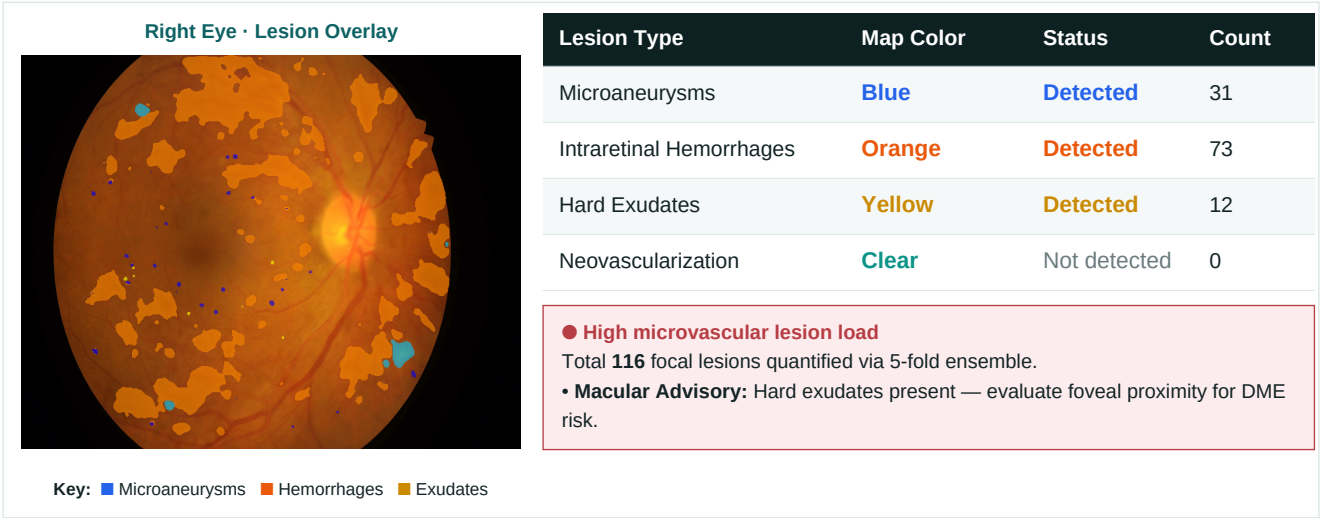

Referral Recommendation

PRIORITY REFERRAL

Patient requires immediate referral to an ophthalmologist for detailed clinical evaluation and management.

Ophthalmologist Review

|                   |                       |
|-------------------|-----------------------|
| Reviewer          | Dr. Smith             |
| Decision          | ✓ AI Result Confirmed |
| Final Grade (L/R) | Grade 2 / Grade 3     |
| Final Referral    | Referable             |
| Notes             | —                     |
| Reviewed at       | 12 Sep 2026, 15:42    |

AI pipeline completed in 91.4 seconds.

DISCLAIMER: This report is generated by the RetinaAI AI-assisted screening system (SIH 26038) and is intended for use as a clinical decision-support tool only. AI outputs are not a substitute for professional medical examination. Final clinical decisions must be made by a qualified healthcare professional. Grad-CAM attention maps indicate model focus regions and are not equivalent to lesion segmentation masks.