Referral packet D02: readable copy

Source: D02.pdf (fictional), 4 pages. Left side of each sheet is the original page, right side is a typed transcript. Black boxes are privacy redactions, not missing information.

Page map

Page	Document	Type	Legibility	Check by hand
1	IHH Referral Form	referral_form	good	
2	History and Physical	h_and_p	good	
3	Progress Note	progress_note	good	
4	Labs	labs	good	

IHH Referral Form

Housing: Currently unhoused [X]
Chief complaint: Pneumonia
Requires O2? No
Ambulatory: Yes Assistive device: walker
Wounds: No

Invented for the Claude Impact Lab demo. Names, facilities and numbers are fictional.

Page 1: IHH Referral Form

referral_form | orientation normal | legibility good

Housing: Currently unhoused **[X]**
Chief complaint: Pneumonia
Requires O2? No
Ambulatory: Yes Assistive device: walker
Wounds: No

History and Physical

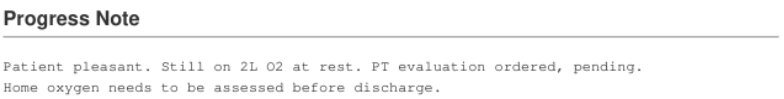
68 y.o. female, unhoused, admitted with community acquired pneumonia.
On IV ceftriaxone, plan to reassess for oral step-down.
Currently on 2L nasal cannula, weaning as tolerated.
Neuro: Alert and oriented x4.

Invented for the Claude Impact Lab demo. Names, facilities and numbers are fictional.

Page 2: History and Physical

h_and_p | orientation normal | legibility good

68 y.o. female, unhoused, admitted with community acquired pneumonia.
On IV ceftriaxone, plan to reassess for oral step-down.
Currently on 2L nasal cannula, weaning as tolerated.
Neuro: Alert and oriented x4.



Progress Note

Patient pleasant. Still on 2L O2 at rest. PT evaluation ordered, pending.
Home oxygen needs to be assessed before discharge.

Invented for the Claude Impact Lab demo. Names, facilities and numbers are fictional.

Page 3: Progress Note

progress_note | orientation normal | legibility good

Patient pleasant. Still on 2L O2 at rest. PT evaluation ordered, pending. Home oxygen needs to be assessed before discharge.

Labs

WBC 11.2
Chest X-ray: right lower lobe infiltrate
SARS-CoV-2 PCR: Negative

Invented for the Claude Impact Lab demo. Names, facilities and numbers are fictional.

Page 4: Labs

labs | orientation normal | legibility good

WBC 11.2
Chest X-ray: right lower lobe infiltrate
SARS-CoV-2 PCR: Negative