

Retrosplenial Cortex



Anterior Thalamus



Postsubiculum

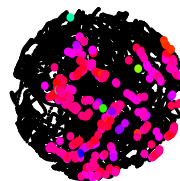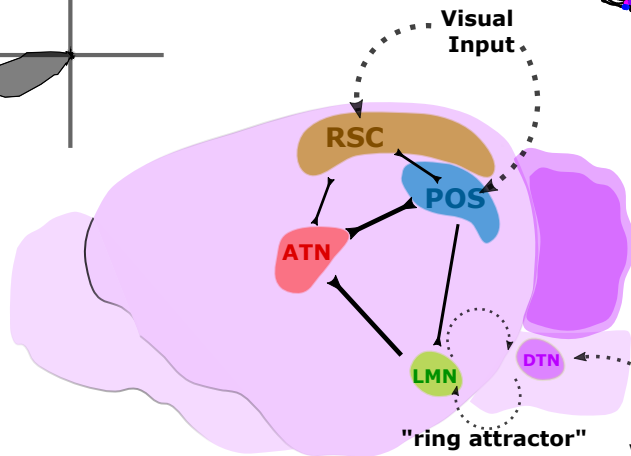

"ring attractor"

Vestibular
Self-motion