

Clinical Imaging Report

Patient Information

Patient Name sainath balasaheb zinjurde	Patient ID 10
Age N/A	Gender N/A

Scan Details

Detection Type	Brain Tumor
Study ID	20260502113618742801_83f5ccc1
Model Accuracy	97.5%
Status	Approved

AI Summary

Detection Status	Detected
Tumor Type	Glioma Tumor
Tumor Stage	Grade III
Tumor Confidence	100%
Alzheimer Stage	NonDemented
Alzheimer Confidence	0%

Segmentation Summary

Mask Quality	Clear
Contour Count	1
Tumor Area	4.74%
Tumor Area (mm2)	12422 mm2
Tumor Volume	12422 mm3
Bounding Box	234 x 244 px

Bounding Box (mm)	234 mm x 244 mm
Tumor Pixels	12422

Imaging Results

Input Image



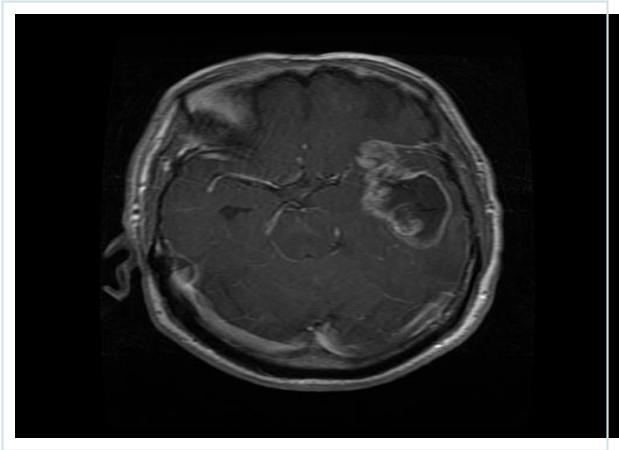

Enhanced Image



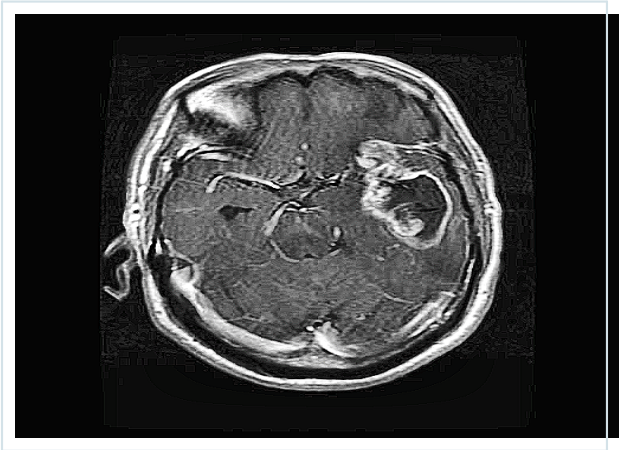

Segmentation Mask



Boundary Overlay



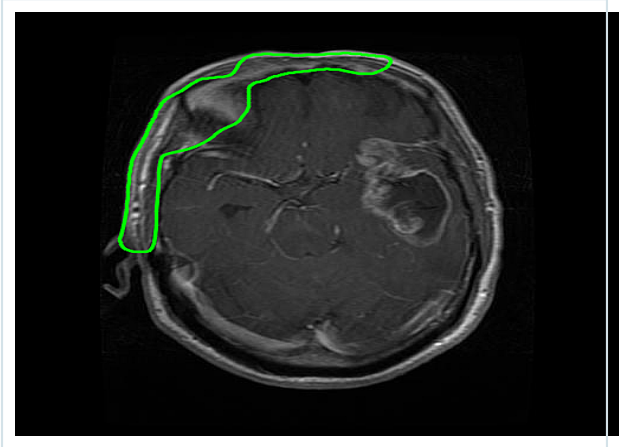

Clinical Interpretation

AI analysis identified a large focal lesion pattern consistent with glioma tumor. Estimated tumor occupancy is 4.74% of the image field. Findings should be correlated with the complete radiology study and clinical assessment.

Clinical Notes

Doctor Notes	Prescription	Follow-up Instructions
MRI analysis suggests presence of Glioma Tumor with confidence 100% and estimated stage Grade III. The image processing pipeline identified 1 red boundary contour outlined on the original MRI. Clinical correlation with symptoms and specialist review is recommended.	• Recommend corticosteroids to reduce edema if clinically indicated, together with symptom-guided supportive care and further contrast-enhanced neuroimaging review.	• Follow-up MRI in 4-6 weeks. Neurosurgery or neurology consultation is advised, with earlier review if symptoms worsen.

This AI-generated report is a decision-support artifact only. Final diagnosis, treatment, and patient management must be determined by a qualified clinician after full radiological and clinical review.