

NeuroDetect AI - Unified Neurodiagnostic Report

Report ID: 19

Date: 2026-04-10 19:47:21

Patient Information

Patient Name	satyam shamrao jondhale
Age	22
Gender	Male
Detection Type	Brain Tumor

AI Results

Type	Brain Tumor
Result	Detected
Tumor Type	pituitary tumor
Tumor Stage	Grade IV
Confidence	82%
Model Accuracy	66.67%

Model Accuracy: 66.67%

Imaging Outputs

Input Image



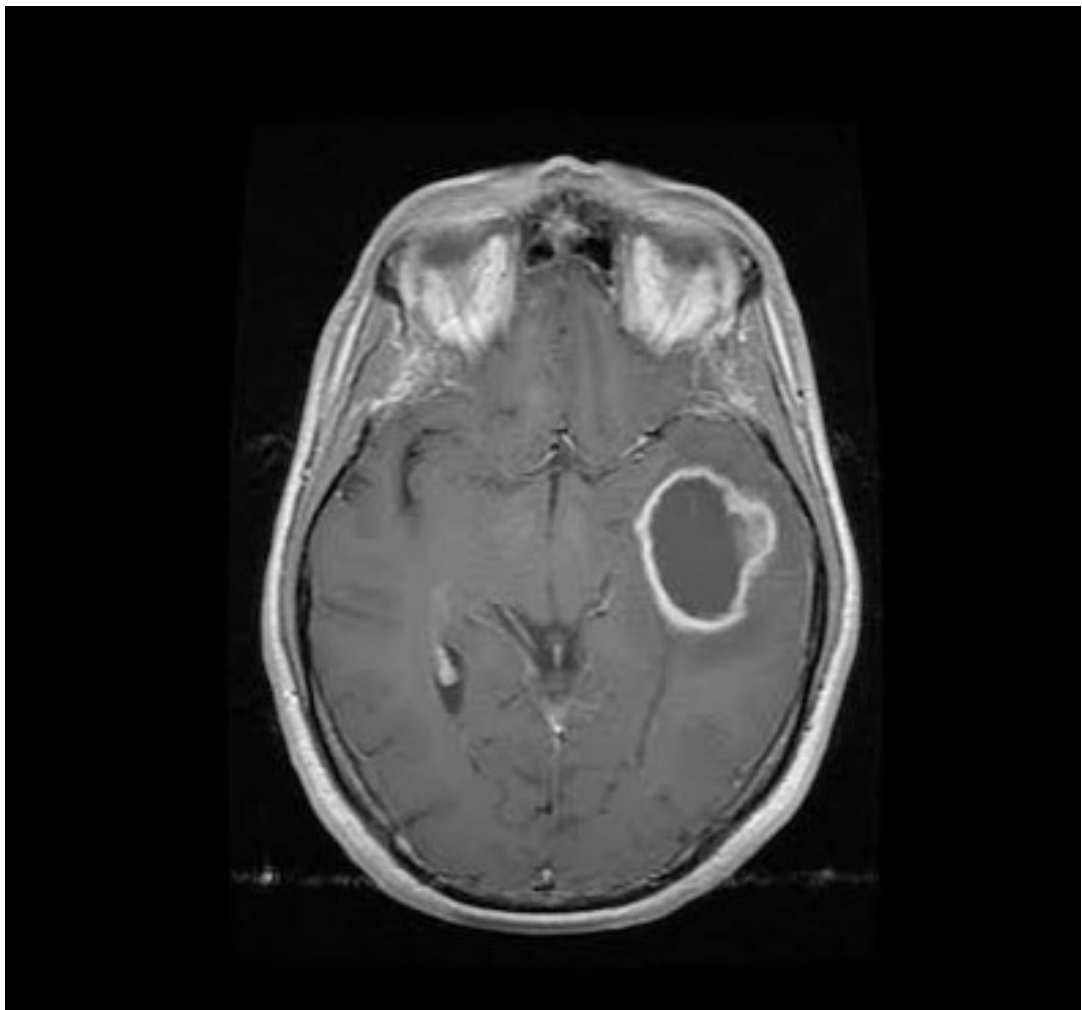

Enhanced Image



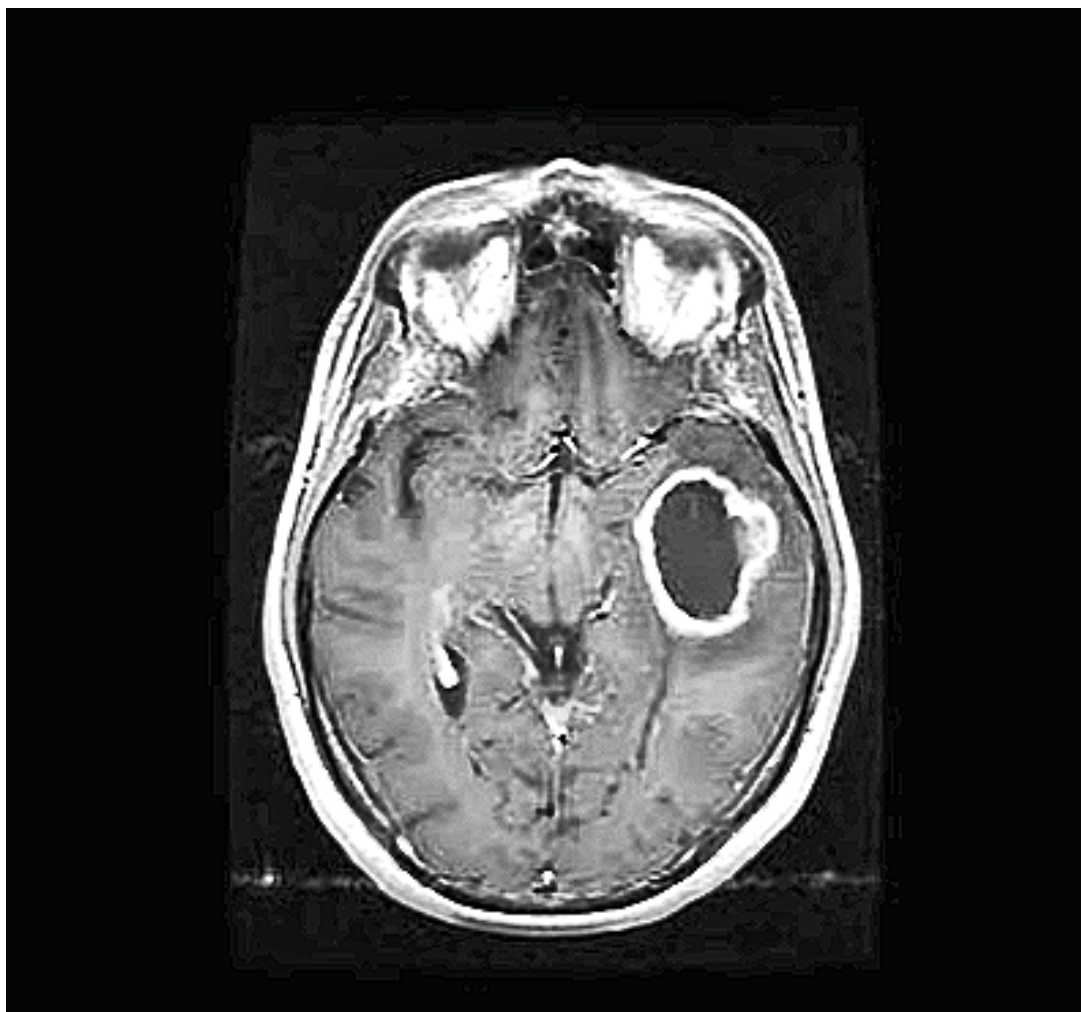

Boundary Image



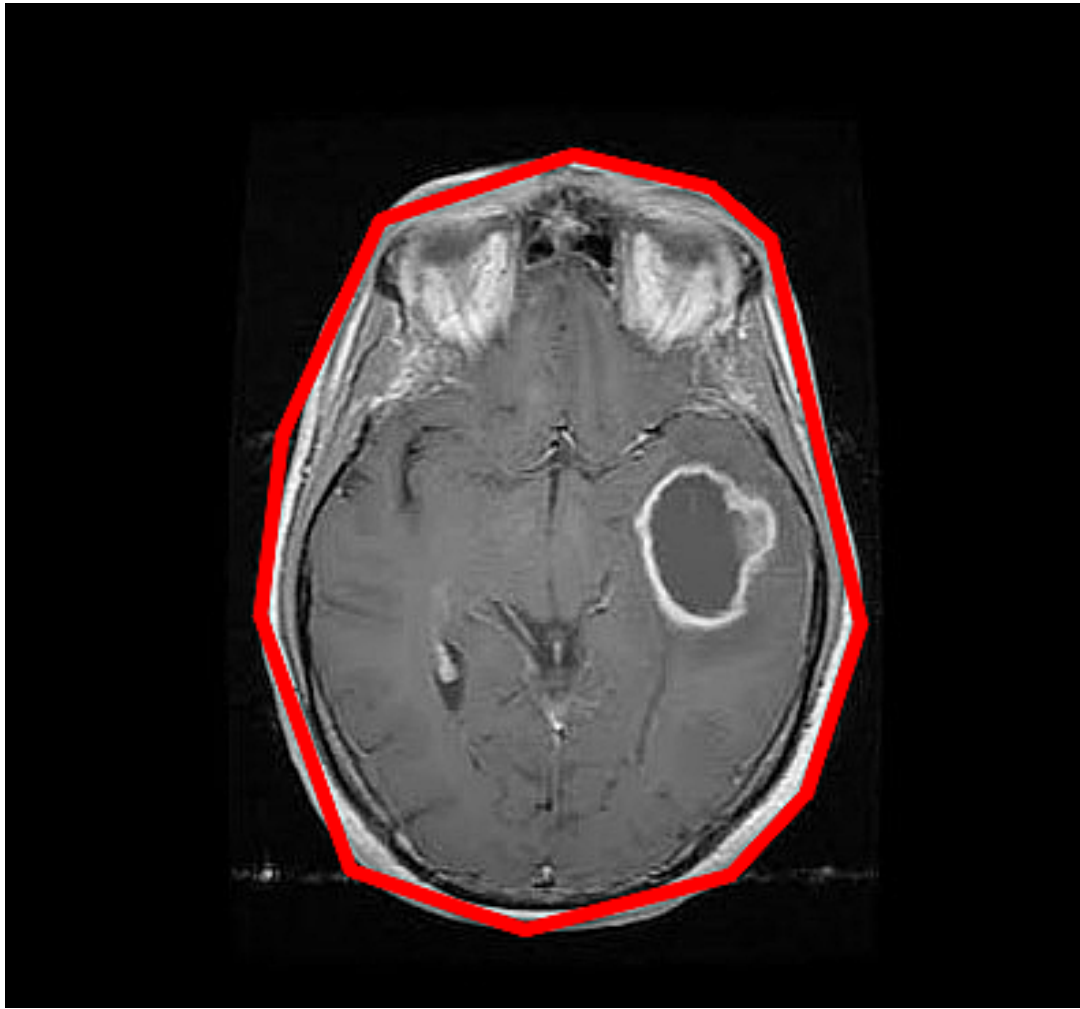

Doctor Notes

Notes: MRI analysis suggests presence of pituitary tumor with confidence 82% and estimated stage Grade IV. The image processing pipeline identified 1 red boundary contour outlined on the original MRI. Clinical correlation with symptoms and specialist review is recommended.

Prescription: Recommend corticosteroids to reduce edema if clinically indicated, together with symptom-guided supportive care and further contrast-enhanced neuroimaging review.

Follow-up: Follow-up MRI in 4-6 weeks. Neurosurgery or neurology consultation is advised, with earlier review if symptoms worsen.

Disclaimer: This AI-assisted report supports clinical review and is not a substitute for specialist diagnosis.