

Clinical Diagnostic Summary

Patient Information

Name	satyam shamrao jondhale	22
Gender	Male	Brain Tumor

Clinical Summary

Condition	pituitary tumor
Tumor Type	pituitary tumor
Stage	Grade IV
Confidence	82%

AI Results

Detection Type	Brain Tumor
Tumor Type	pituitary tumor
Stage	Grade IV
Confidence	82%
Model Accuracy	66.67%

Imaging Section

Input Image



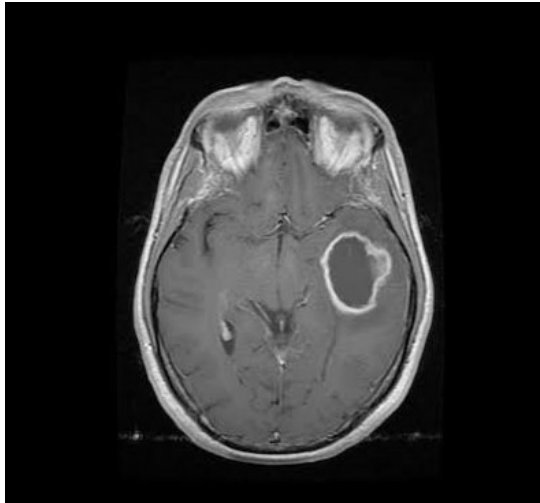

Enhanced Image



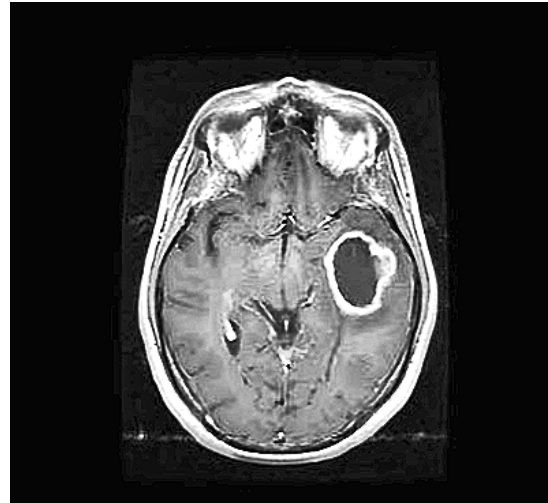

Boundary Image



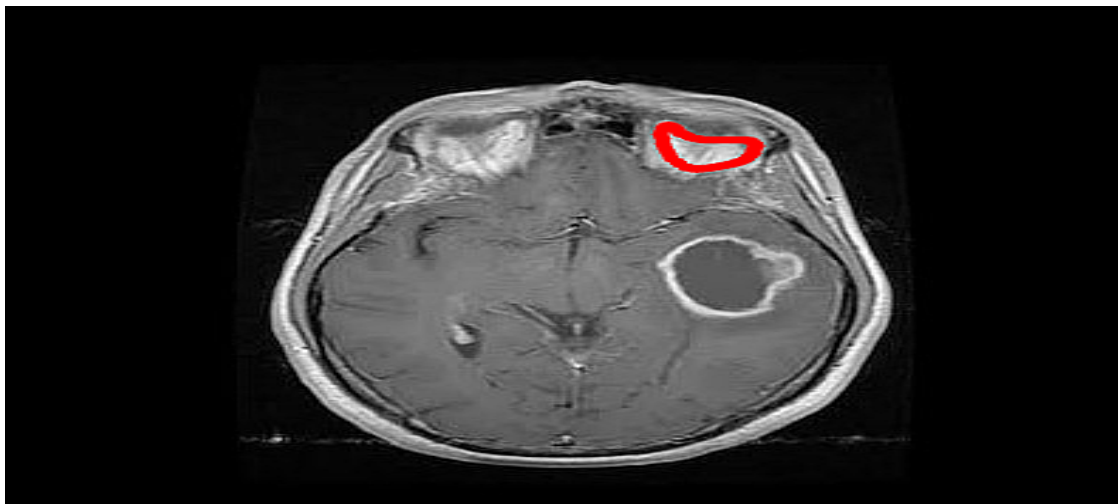

Doctor Section

Doctor Notes	Prescription	Follow-up Instructions
MRI analysis suggests presence of pituitary tumor with confidence 82% and estimated stage Grade IV. The image processing pipeline identified 1 red boundary contour outlined on the original MRI. Clinical correlation with symptoms and specialist review is recommended.	• Recommend corticosteroids to reduce edema if clinically indicated, together with symptom-guided supportive care and further contrast-enhanced neuroimaging review.	• Follow-up MRI in 4-6 weeks. Neurosurgery or neurology consultation is advised, with earlier review if symptoms worsen.

Doctor Signature

Neuro Specialist

Disclaimer: This AI-assisted report supports clinical review and does not replace independent medical judgment. Final diagnosis and treatment decisions must be confirmed by a qualified healthcare professional after full clinical correlation.