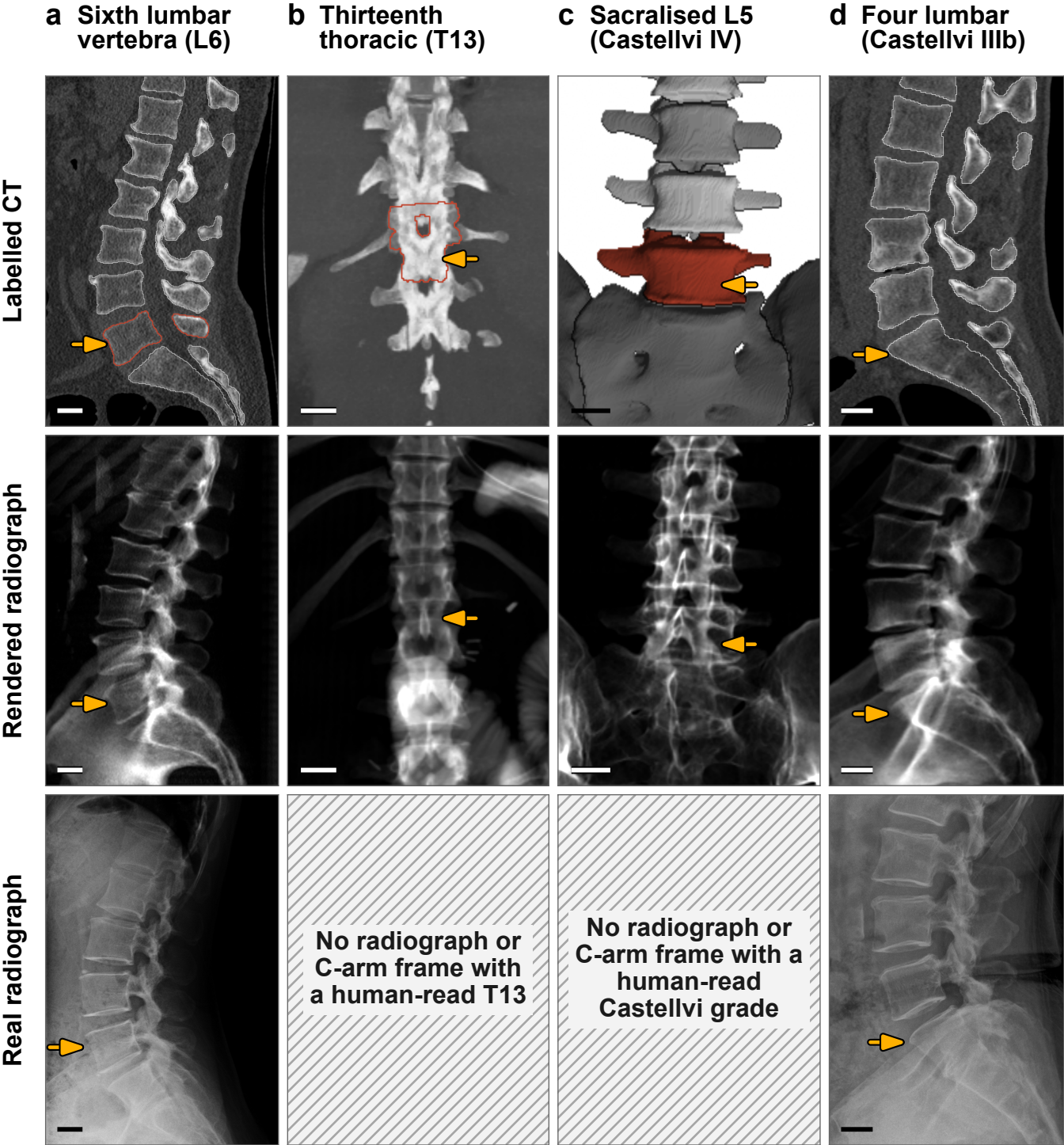

a Sixth lumbar vertebra (L6)
b Thirteenth thoracic (T13)
c Sacralised L5 (Castellvi IV)
d Four lumbar (Castellvi IIIb)
Labelled CT
Rendered radiograph
Real radiograph
No radiograph or C-arm frame with a human-read T13
No radiograph or C-arm frame with a human-read Castellvi grade