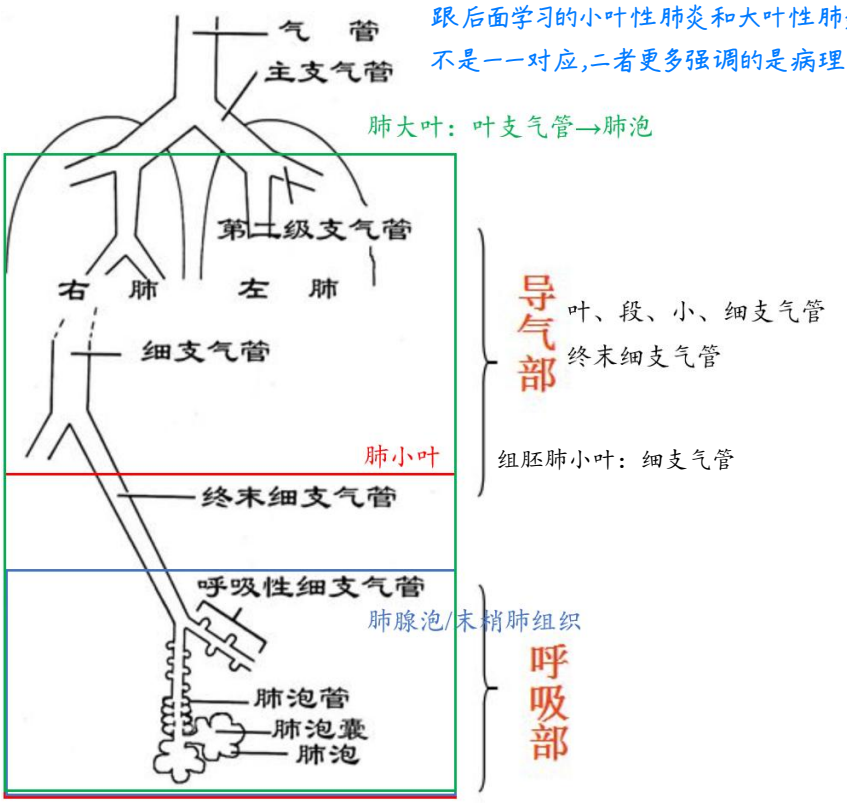
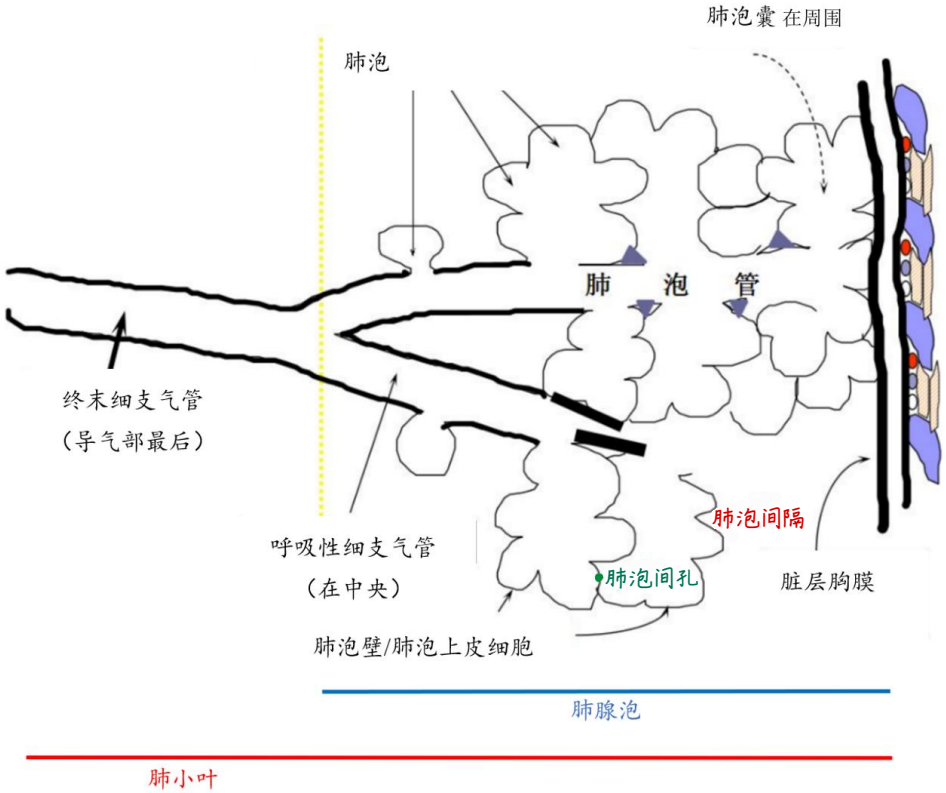
跟后面学习的小叶性肺炎和大叶性肺炎的解剖结构不是一一对应,二者更多强调的是病理改变的范围





腺泡中央型肺气肿:中央的呼吸性细支气管出现明显扩张,而周围的肺泡管肺泡囊扩张不明显
腺泡周围型肺气肿:周围的肺泡管肺泡囊出现明显扩张,而中央的呼吸性细支气管扩张不明显