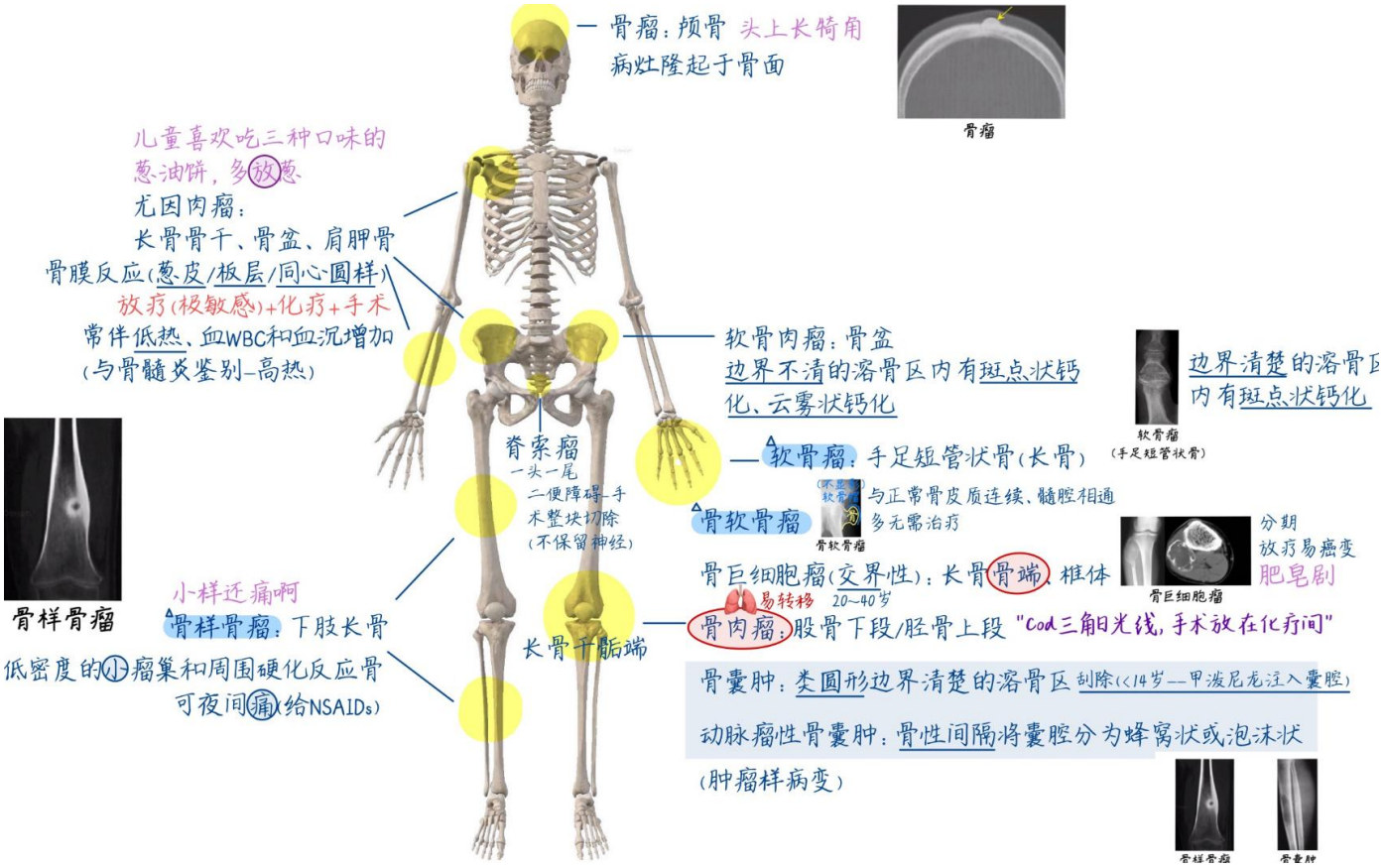
随课更新　配套anki　定期答疑　公众号小凯的医学之路　笔记为二次创作，版权为天天师兄所有



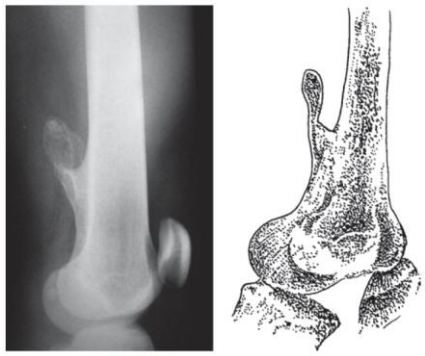


图 73-2　股骨下段骨软骨瘤

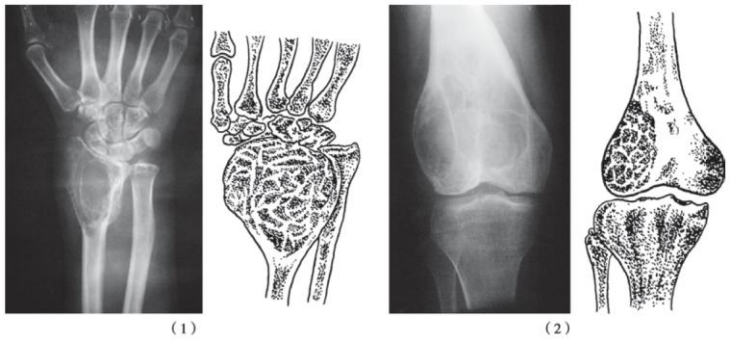


图 73-4　骨巨细胞瘤

(1)桡骨远端骨巨细胞瘤　(2)股骨下端骨巨细胞瘤

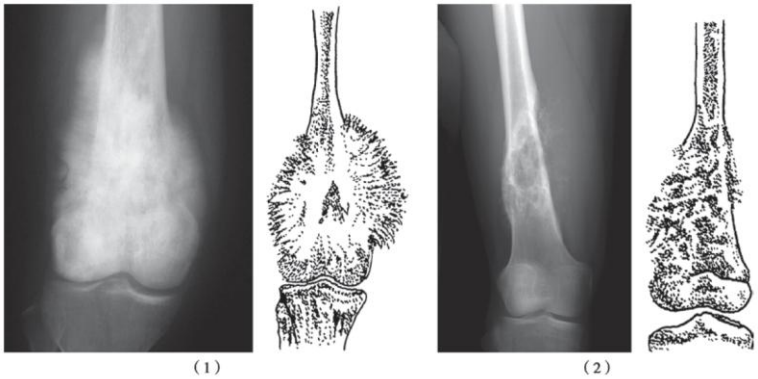


图 73-5　股骨骨肉瘤

(1)股骨远端骨肉瘤，可见“日光射线”形态　(2)股骨下段骨肉瘤，可见肿瘤成骨伴骨破坏

