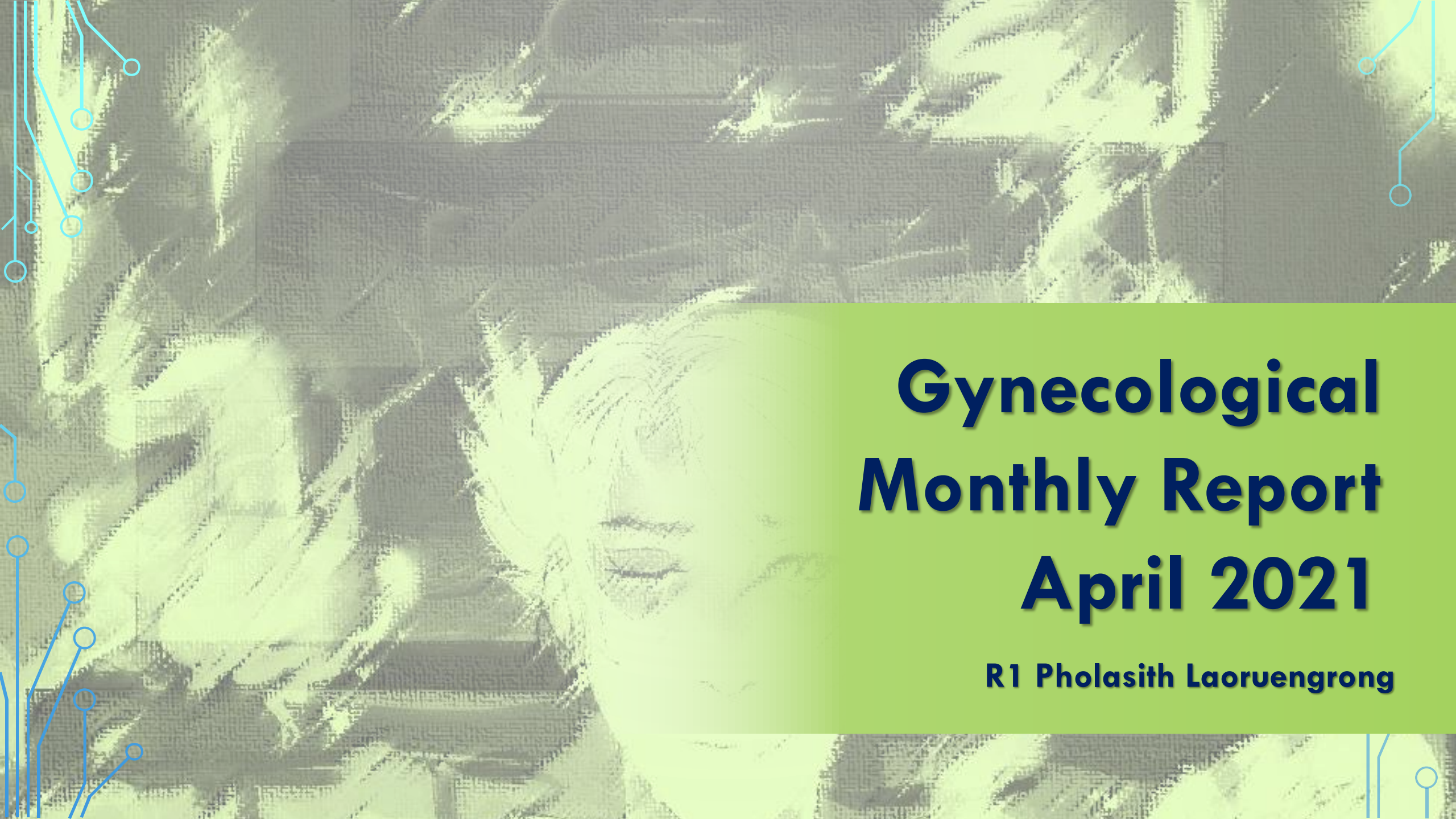




Gynecological Monthly Report April 2021

R1 Pholasith Laoruengrong

OPD

- คลินิกนรีเวชกรรม 884 ราย
- คลินิกตรวจหาเซลล์มะเร็งปากมดลูก 198 ราย
- คลินิกตรวจรักษาและผ่าตัดผ่านกล้อง 134 ราย

OPD

• คลินิกมะเร็งรังไข่	58	ราย
• คลินิกปรึกษาการมีบุตร	7	ราย
• คลินิกวัยทอง	1	ราย
• คลินิกรักษาปากมดลูกด้วยกล้อง	8	ราย

คลินิกนรีเวชกรรม



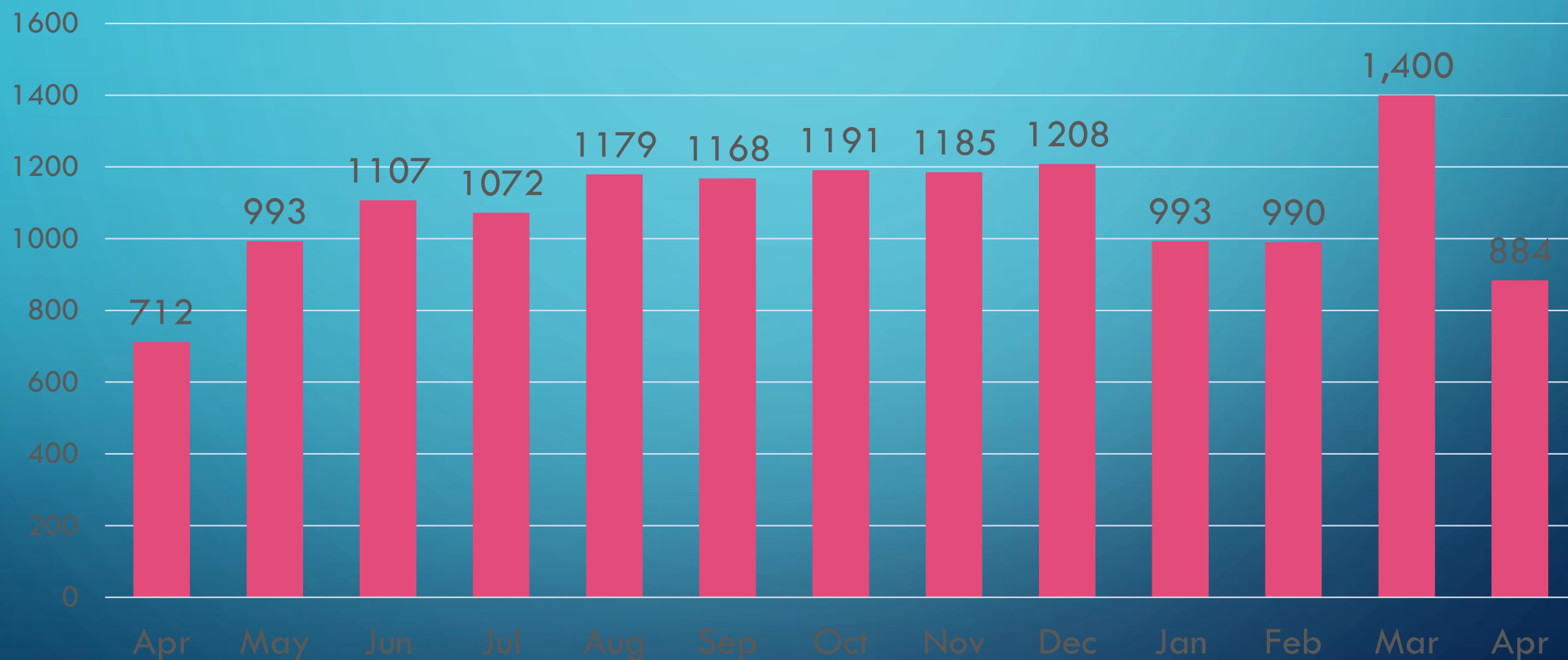

OPD

Colposcopy Menopause Oncology Laparoscopy



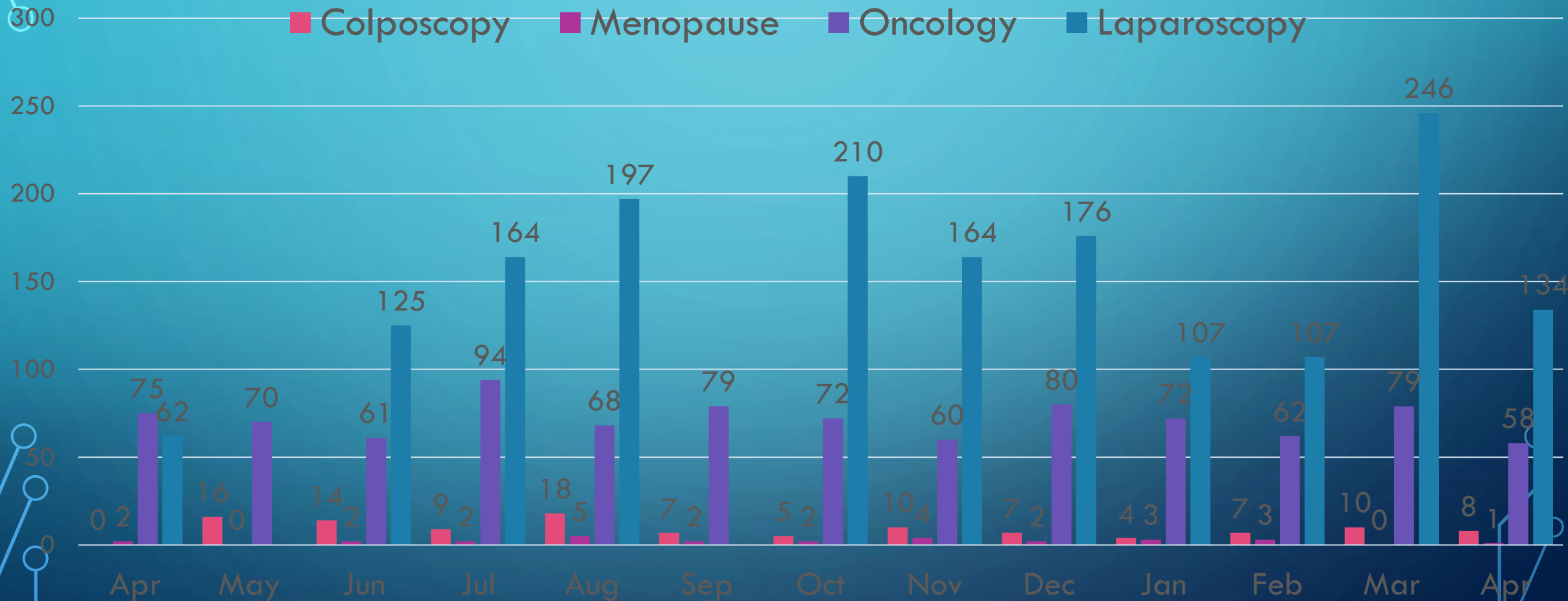

IPD

	14 th Floor	20 th Floor	Total
Total admission	24	13	37
Minor operation	2	3	5
Open surgery	4	1	5
Laparoscopic surgery	10	8	18
Non surgical treatment	8	1	8

IPD



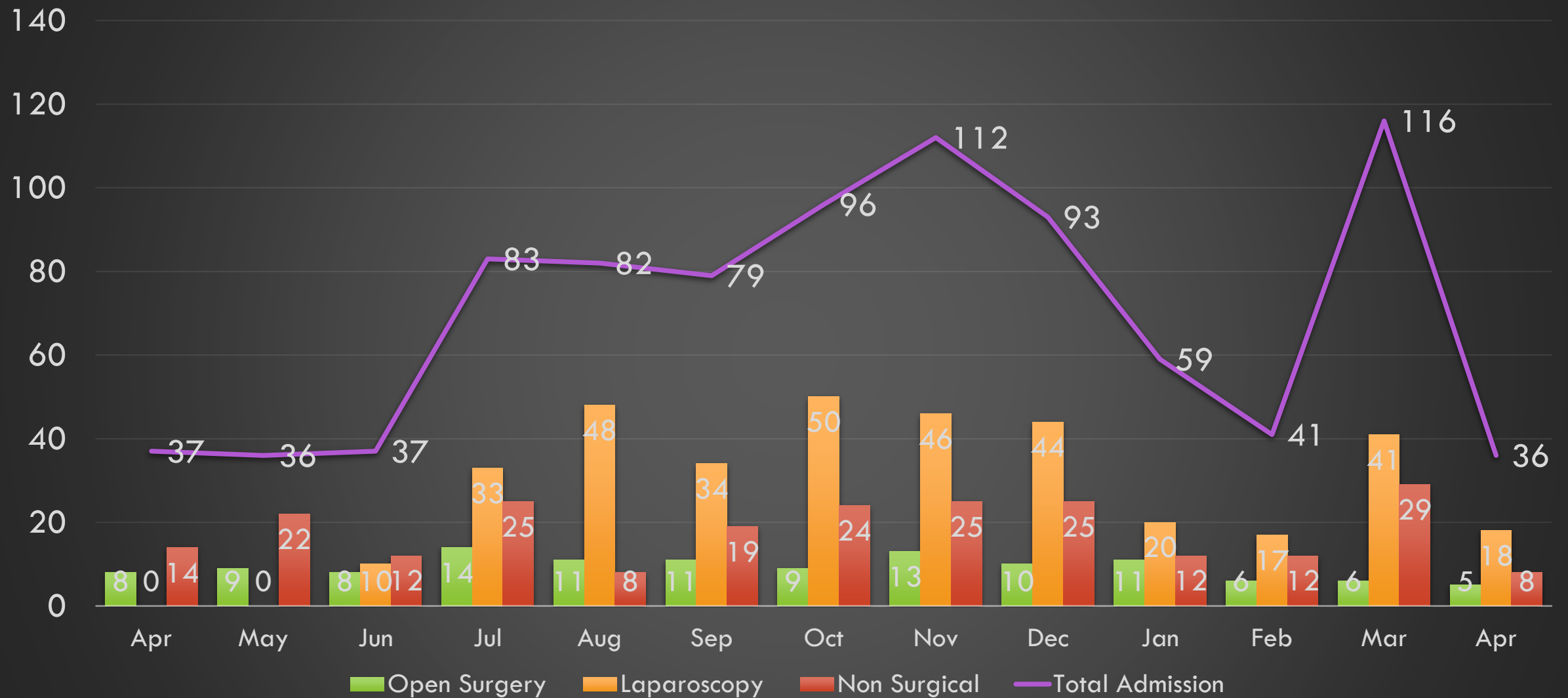

DISEASES

IUB

- BARTHOLIN ABSCESS / CYST 1

DISEASES

CERVIX

- | | |
|-------------|---|
| • CA CERVIX | 3 |
| • CIN | 1 |

DISEASES

UTERUS / ENDOMETRIUM

• ADENOMYOSIS	7
• MYOMA UTERI	4
• ENDOMETRIAL POLYP	1
• CA ENDOMETRIUM	3
• ENDOMETRIAL HYPERPLASIA	0

DISEASES

UTERUS / ENDOMETRIUM

• UTERINE PROLAPSE	1
• PID	1
• AUB	0
• EIN	1
• UTERINE CANCER	1

DISEASES

TUBES AND ADNEXA

- ECTOPIC PREGNANCY 3
- SECONDARY INFERTILE 0

DISEASES

OVARIES

• CA OVARIES	1
• ENDOMETRIOTIC CYST	2
• DERMOID CYST	1
• CORPUS LUTEAL CYST	0
• TOA	1
• PCOS	1
• OVARIAN TUMOR	3
• OVARIAN CYST	1

DISEASES

OTHER

- INFECTED SURGICAL WOUND 0

MAJOR OPERATION

Diagnosis

Ruptured left tubal pregnancy

Operation

Exploratory laparotomy with left salpingectomy

Pathology result

- **Fallopian tube: tubal pregnancy**

MAJOR OPERATION

Diagnosis

Benign fibrous left ovarian cyst with pelvic adhesion

Operation

Exploratory laparotomy with total abdominal hysterectomy with bilateral salpingo-oophorectomy with bilateral pelvic node sampling with omentectomy with peritoneal washing

Pathology result

- **Left ovary: benign fibrous cyst wall with old hemorrhage, size 17x15x5 cm**
- **Endometrium: atrophic endometrium, endometrial polyp 3x0.1x0.1 cm**
- **Myometrium and serosa: unremarkable**
- **Cervix: follicular cervicitis**
- **Right ovary: benign serous cysts, corpus albicans**
- **Right fallopian tube: paratubal cysts, serous type**
- **Left fallopian tube: hydrosalpinx, endosalpingiosis**
- **Right pelvic lymph node: reactive lymphoid hyperplasia (3/3)**
- **Left pelvic lymph node: reactive lymphoid hyperplasia (5/5)**
- **Peritoneal fluid: negative for malignancy**

MAJOR OPERATION

Diagnosis

Left tubal pregnancy

Operation

Exploratory laparotomy with left salpingectomy

Pathology result

- Left fallopian tube: ruptured tubal pregnancy

MAJOR OPERATION

Diagnosis

Multiple myoma uteri with adenomyosis

Operation

Total abdominal hysterectomy with bilateral salpingectomy

Pathology result

- Endometrium: weakly proliferative endometrium
- **Myometrium: intramural, submucous and subserous myoma (size 1-7 cm), adenomyosis**
- Serosa: unremarkable
- Cervix: Nabothian cysts
- Right fallopian tube: unremarkable
- Left fallopian tube: partubal cysts, serous type

MAJOR OPERATION

Diagnosis

Mucinous left ovarian cancer IC1

Operation

Exploratory laparotomy with left salpingo-oophorectomy with bilateral pelvic node sampling with omentectomy with lysis adhesion

Pathology result

- **Left ovary: moderately differentiated mucinous adenocarcinoma with expansile invasive pattern and infiltrative invasive pattern size 17x15x15 cm, rupted capsule and serosa present, no lymph-vascular invasion present, no perineural invasive present**
- **Left fallopian tube: unremarkable**
- **Omentum: organizing inflammation**
- **Right pelvic lymph node: no metastasis (0/1)**
- **Left pelvic lymph node: no metastasis (0/7)**
- **Abdominal fluid: acute and chronic inflammatory cell, no atypical cell detected**

MINOR OPERATION

Operation	Times
Marsupialization	1
Incision and drainage	-
Fraction and curettage	1
Loop electrosurgical excision procedure	2
Curettage	8
Debridement	-
MVA	2
Evacuate	1
Drainge	-

LAPAROSCOPIC SURGERY

Operation	Times
Total laparoscopic hysterectomy with Bilateral salpingo-oophorectomy Bilateral salpingectomy	8
Laparoscopically assisted vagina hysterectomy with Bilateral salpingectomy Bilateral salpingo-oophorectomy	1

LAPAROSCOPIC SURGERY

Operation	Times
Laparoscopic salpingo-oophorectomy	2
Vaginal hysterectomy with AP repair	1
NOTES	-

LAPAROSCOPIC SURGERY

Operation	Times
Laparoscopic tubal re-anastomosis	0
Laparoscopic salpingectomy	2
Laparoscopic diagnosis	0
Laparoscopic cystectomy	2

LAPAROSCOPIC SURGERY

Operation	Times
Hysteroscopic Resection Curettage Polypectomy Myomectomy	1
Vaginal myomectomy	0

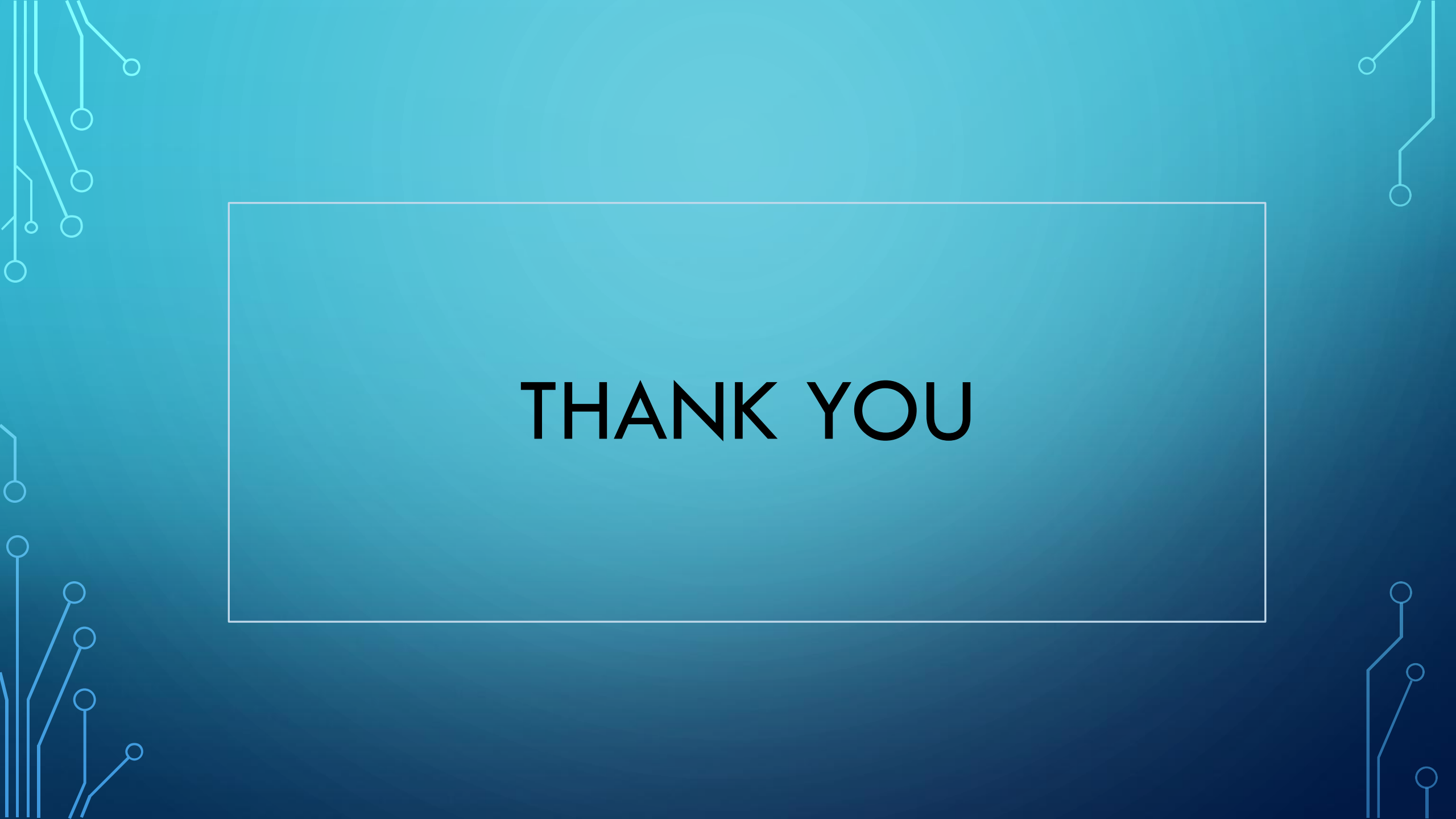

The background is a blue gradient. In the corners, there are white line-art illustrations of circuit boards or neural networks, with lines and small circles representing nodes.

THANK YOU