

The background of the slide is white and decorated with numerous realistic water droplets of various sizes. Some droplets are at the top left, some are scattered in the middle, and a larger cluster is at the bottom right. The droplets have highlights and shadows, giving them a 3D appearance.

GYNECOLOGICAL MONTHLY REPORT AUGUST 2020

R1 Pholasith Laoruengrong

OPD

• คลินิกนรีเวชกรรม	1179	ราย
• คลินิกตรวจหาเซลล์มะเร็งปากมดลูก	345	ราย
• คลินิกตรวจรักษาและผ่าตัดผ่านกล้อง	197	ราย

OPD

- | | | |
|--------------------------------|----|-----|
| • คลินิกมะเร็งรังไข่ | 68 | ราย |
| • คลินิกการรักษาการมีบุตร | 52 | ราย |
| • คลินิกวัยทอง | 5 | ราย |
| • คลินิกรักษาปากมดลูกด้วยกล้อง | 18 | ราย |

คลินิกนรีเวชกรรม



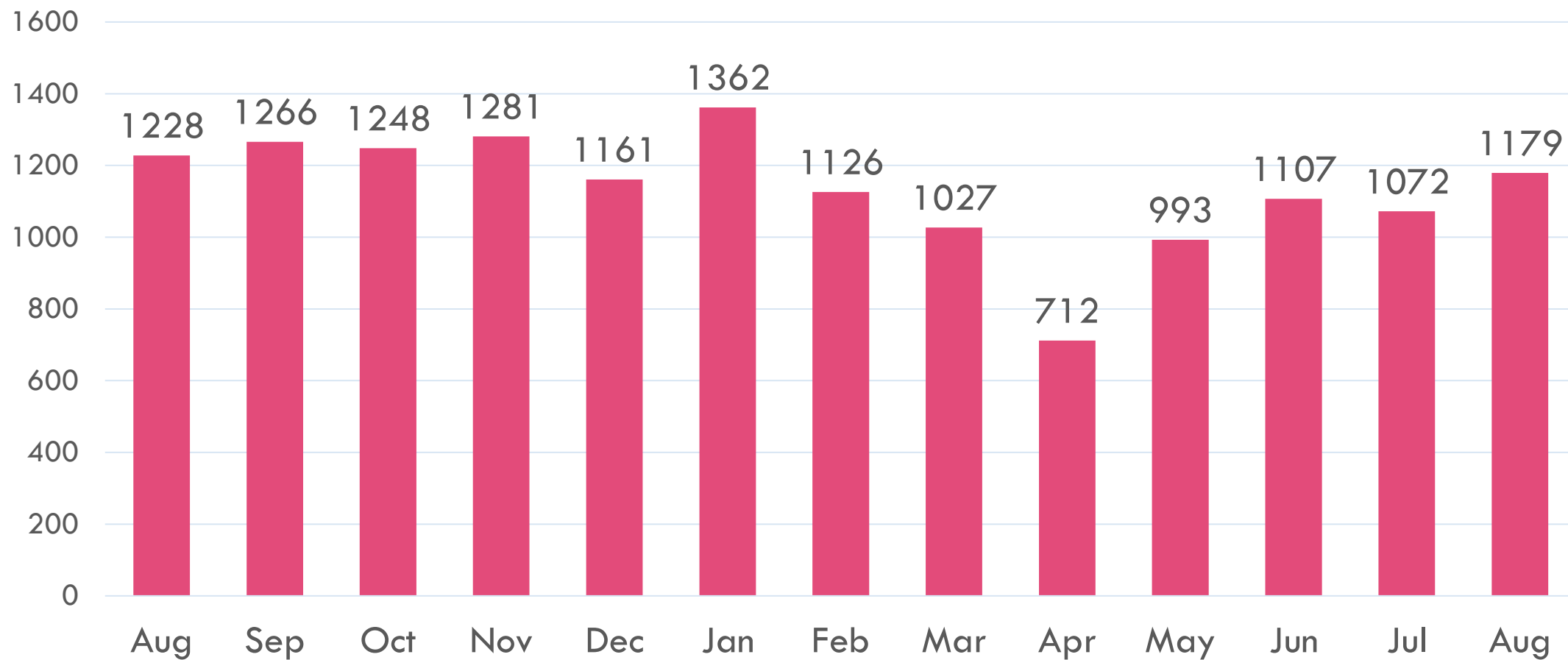

OPD



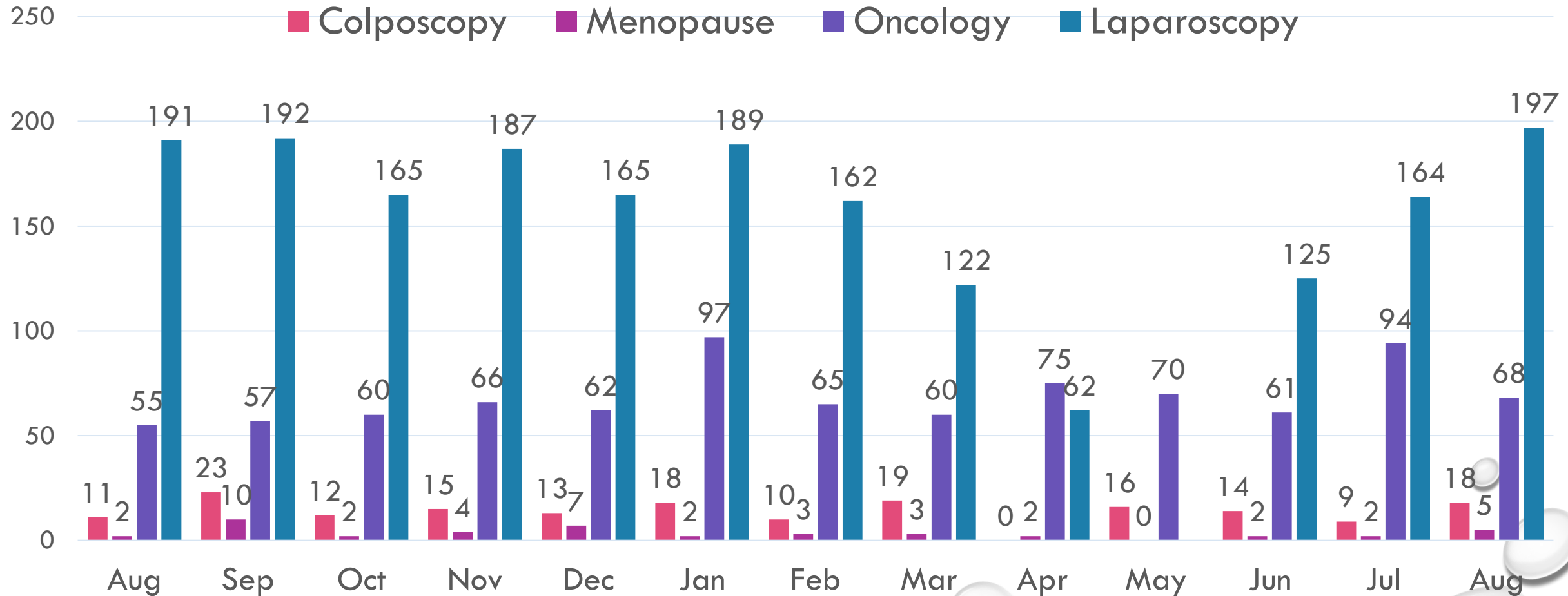

IPD

	14 th Floor	20 th Floor	17 th Floor	Total
Total admission	63	18	1	82
Minor operation	10	4	1	15
Open surgery	11	0	0	11
Laparoscopic surgery	35	13	0	48
Non surgical treatment	7	1	0	8

IPD



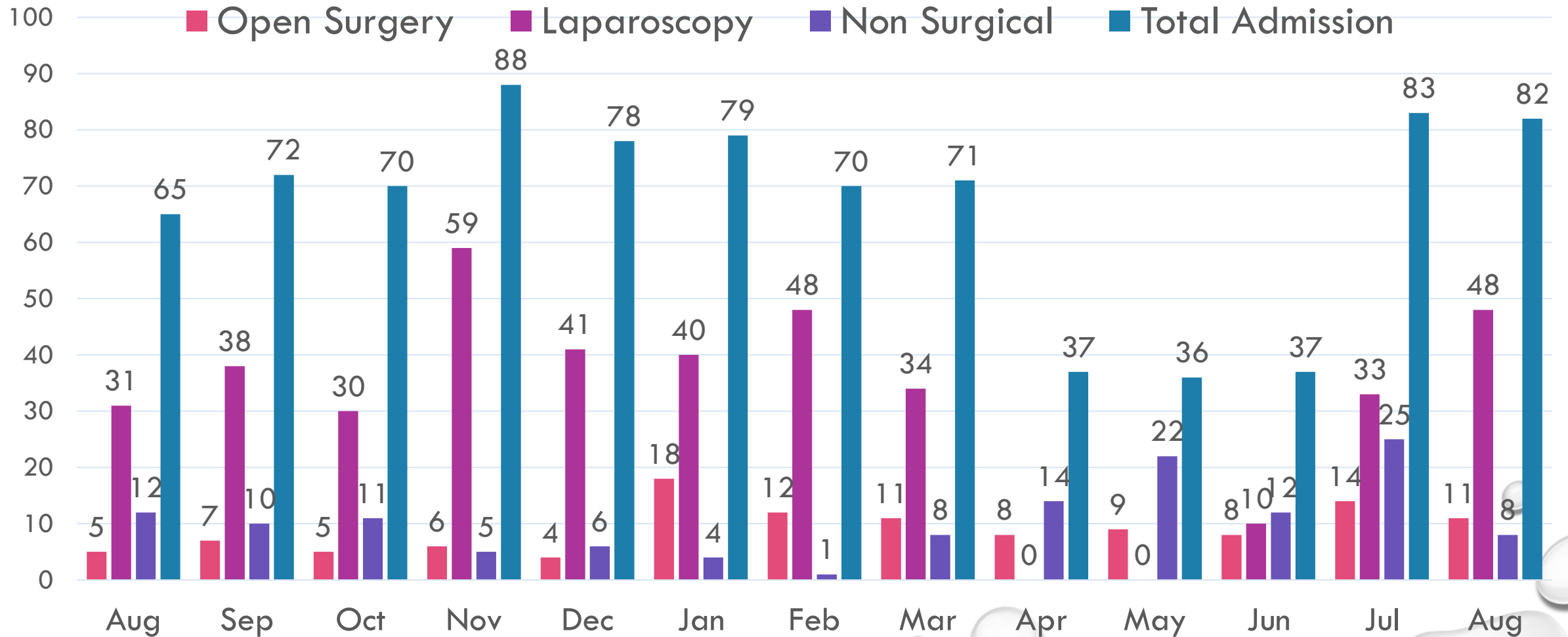

DISEASES

IUB

- | | |
|--|---|
| • BARTHOLIN ABSCESS / CYST | 7 |
| • HIGH-GRADE VULVA SQUAMOUS INTRAEPITHELIAL LESION | 1 |
| • ABSCESS AT MON PUBIS | 1 |
| • KELOID AT MON PUBIS | 1 |

DISEASES

CERVIX

- | | |
|----------------------|---|
| • CIN III | 2 |
| • ENDOCERVICAL POLYP | 1 |

DISEASES

UTERUS / ENDOMETRIUM

• ADENOMYOSIS	13
• MYOMA UTERI	21
• ENDOMETRIAL POLYP	7
• ENDOMETRIAL HYPERPLASIA	5
• CA ENDOMETRIUM	2
• UTERINE PROLAPSE	2

DISEASES

UTERUS / ENDOMETRIUM

- | | |
|------------|---|
| • PYOMETRA | 1 |
| • PID | 1 |
| • AUB | 1 |

DISEASES

TUBES AND ADNEXA

- | | |
|---------------------|---|
| • PARTUBAL CYST | 4 |
| • ECTOPIC PREGNANCY | 3 |

DISEASES

OVARIES

• CA OVARIES	6
• ENDOMETRIOTIC CYST	9
• DERMOID CYST	1
• IMMATURE TERATOMA	1
• OVARIAN TUMOR	4

DISEASES

OTHER

- ENTERITIS 1
- DOWN'S SYNDROME 1

MAJOR OPERATION

Operation	Diagnosis
Total abdominal hysterectomy with left salpingo-oophorectomy with bilateral peritoneal node dissection with paraaortic node sampling with omentectomy with peritoneal washing with lysis adhesion	Papillary serous carcinoma of left ovary stage IC3
Total abdominal hysterectomy with bilateral salpingo-oophorectomy with lysis adhesion	Complex endometrial glandular hyperplasia without cytologic atypia with endometrial polyp with intramural leiomyomata with adenomyosis with left benign serous cystadenofibroma with left ovarian leiomyoma

MAJOR OPERATION

Operation	Diagnosis
Total abdominal hysterectomy with bilateral salpingo-oophorectomy with ascites collection with omentectomy with repair right ureter with double J stent replacement with lysis adhesion	Clear cell carcinoma of right ovary with omental metastasis with left ovarian endometriotic cyst with right ureteric thermal injury
Total abdominal hysterectomy with bilateral salpingo-oophorectomy	Adenomyosis with endometrial polyp with left partubal cyst

MAJOR OPERATION

Operation	Diagnosis
Total abdominal hysterectomy with bilateral salpingectomy with lysis adhesion	Multiple myoma uteri with right partubal cyst
Right tubal pregnancy	Exploratory laparotomy with right salpingectomy

MAJOR OPERATION

Operation	Diagnosis
Exploratory laparotomy tumor biopsy at peritoneal bowel serosa and omental biopsy	Primary peritoneal high-grade serous adenocarcinoma with breast cancer
Total abdominal hysterectomy with bilateral salpingectomy	Myoma uteri with adenomyosis with right partubal cyst

MAJOR OPERATION

Operation	Diagnosis
Exploratory laparotomy left salpingo-oophorectomy with right ovarian biopsy with bilateral perineal node dissection with omentectomy with peritoneal washing	Left ovarian immature teratoma
Total abdominal hysterectomy with bilateral salpingo-oophorectomy with repair left ureter with double J stent insertion	Multiple myoma uteri with adenomyosis with left partubal cyst with benign bilateral ovarian cysts

MAJOR OPERATION

Operation	Diagnosis
Explore laparotomy with right salpingo-oophorectomy with bilateral pelvic nodes sampling with omentectomy with peritoneal washing	Right ovarian tumor

MINOR OPERATION

Operation	Times
Excision	1
Incision and drainage	1
Excisional biopsy	1
Loop electrosurgical excision procedure	2
Office hysteroscopy	1
Marsupialization	6
Hysteroscopic resection	1
Resuture	1
Debridement	1

LAPAROSCOPIC SURGERY

Operation	Times
Total laparoscopic hysterectomy with Bilateral salpingo-oophorectomy Bilateral salpingectomy	12
Laparoscopically assisted vagina hysterectomy with Bilateral salpingectomy Bilateral salpingo-oophorectomy	7

LAPAROSCOPIC SURGERY

Operation	Times
Laparoscopic bilateral salpingo-oophorectomy	1
Vaginal hysterectomy with AP repair	2

LAPAROSCOPIC SURGERY

Operation	Times
Laparoscopic tubal re-anastomosis	10
Laparoscopic myomectomy	3
Vaginal myomectomy	1
Laparoscopic cystectomy	7

LAPAROSCOPIC SURGERY

Operation	Times
Laparoscopic excision	3
Hysteroscopic resection	2

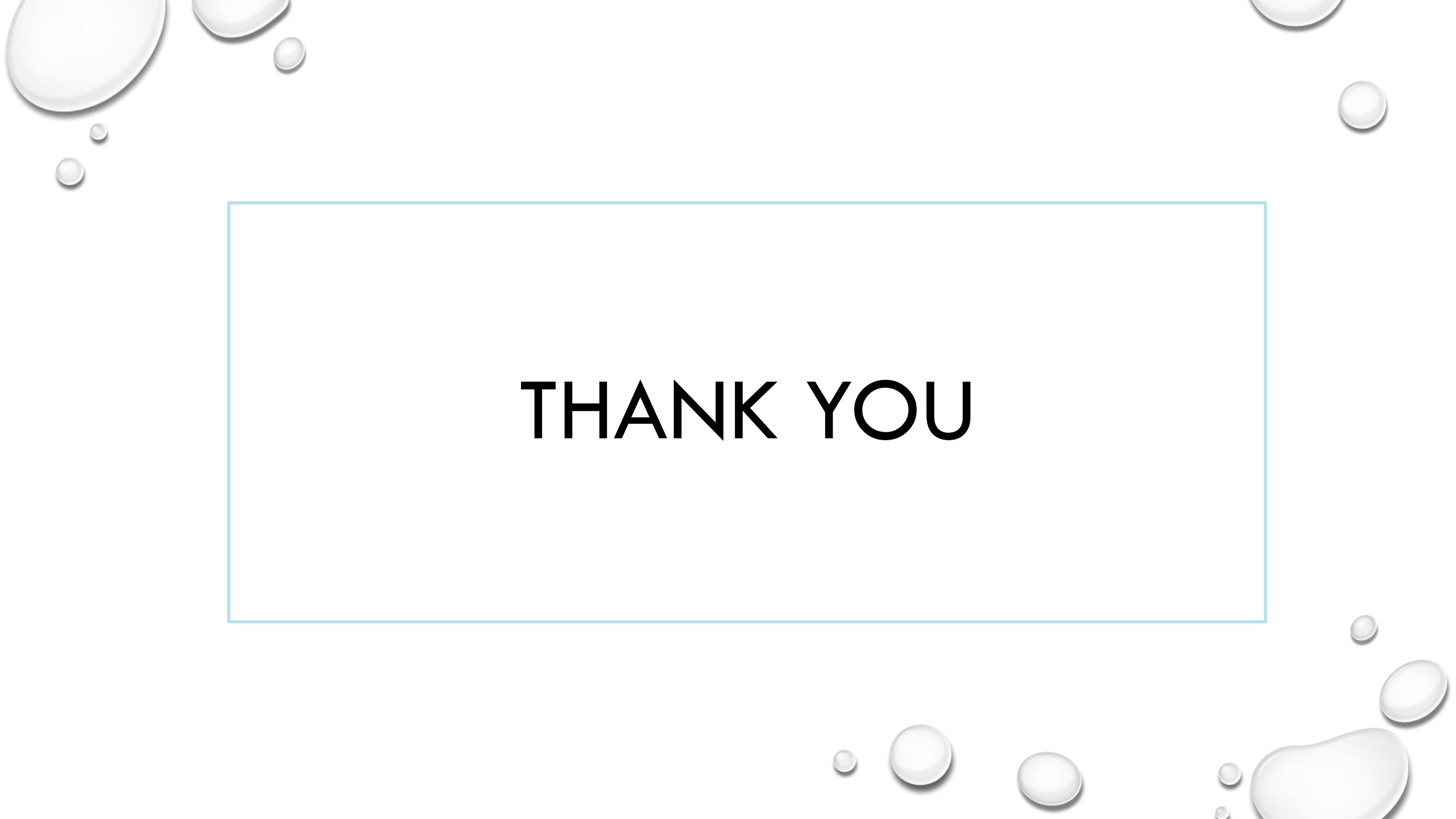

The image features a white background with several realistic water droplets of varying sizes in the corners. A large, thin blue rectangular border is centered on the page, enclosing the text.

THANK YOU