



GYNECOLOGICAL MONTHLY REPORT OCTOBER 2020

IN COLLABORATION BETWEEN

R1 Pholasith Laoruengrong

R1 Chalit Vongyuttakrai



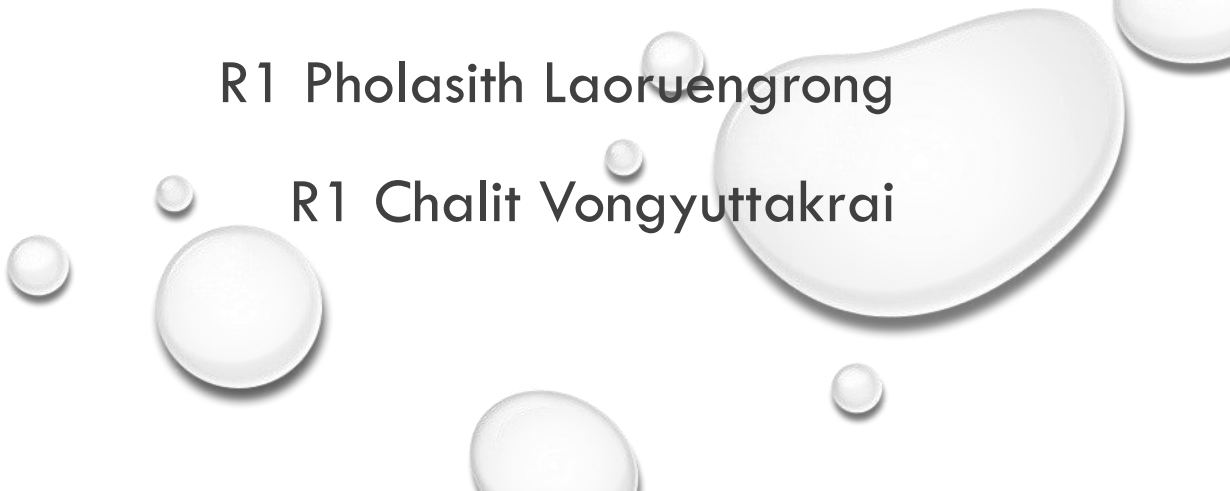

OPD

- คลินิกนรีเวชกรรม 1191 ราย
- คลินิกตรวจหาเซลล์มะเร็งปากมดลูก 336 ราย
- คลินิกตรวจรักษาและผ่าตัดผ่านกล้อง 210 ราย

OPD

- คลินิกมะเร็งนรีเวช 72 ราย
- คลินิกปรึกษาการมีบุตร 26 ราย
- คลินิกวัยทอง 2 ราย
- คลินิกรักษาปากมดลูกด้วยกล้อง 5 ราย

คลินิกนรีเวชกรรม



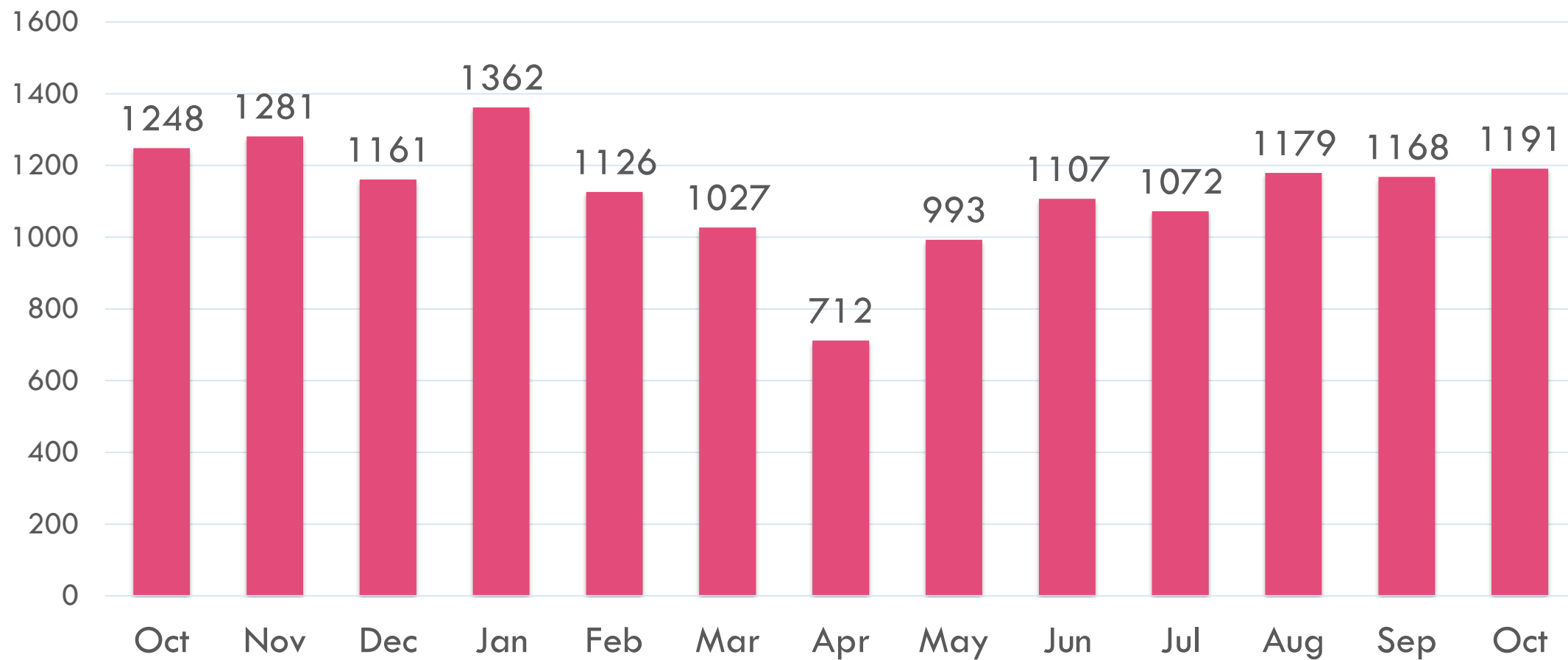

OPD



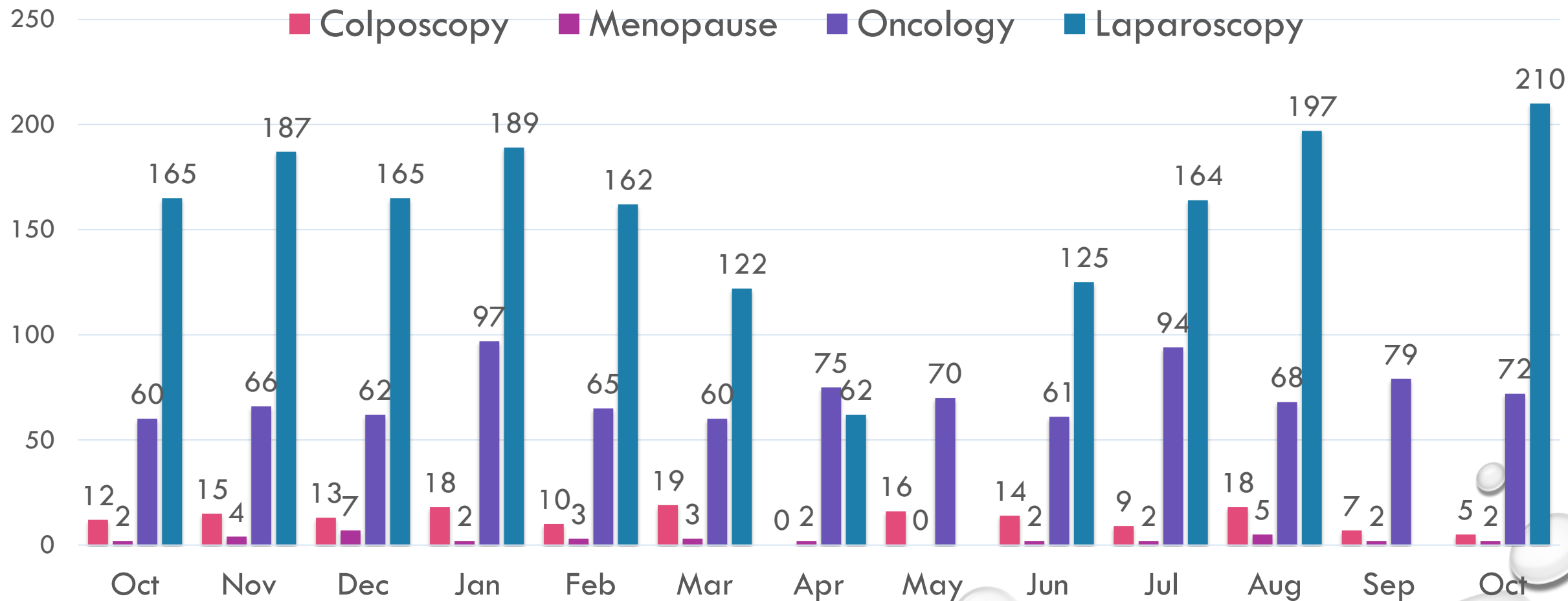

IPD

	14 th Floor	20 th Floor	21 th Floor	Total
Total admission	63	32	1	96
Minor operation	10	2	1	13
Open surgery	7	2	0	9
Laparoscopic surgery	24	26	0	50
Non surgical treatment	22	2	0	24

IPD



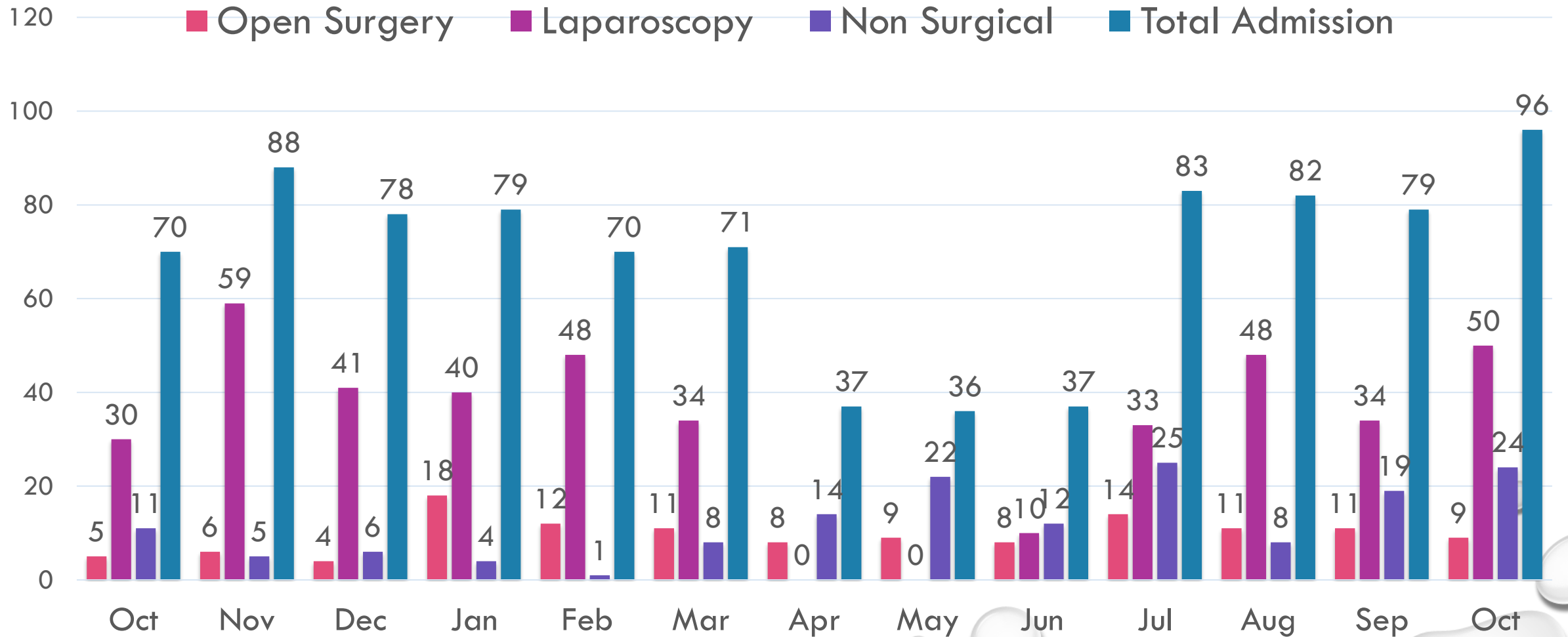

DISEASES

IUB

- BARTHOLIN ABSCESS / CYST 4
- CELLULITIS AT LABIA 1

DISEASES

VAGINA

- VAGINISMUS

1

DISEASES

CERVIX

- CIN III 1
- HSIL 1
- CA CERVIX 3
- ENDOCERVICAL POLYP 1

DISEASES

UTERUS / ENDOMETRIUM

• ADENOMYOSIS	7	
• MYOMA UTERI	18	
• ENDOMETRIAL POLYP	7	
• ENDOMETRIAL HYPERPLASIA	2	
• CA ENDOMETRIUM	6	
• UTERINE PROLAPSE	1	

DISEASES

UTERUS / ENDOMETRIUM

• HEMATOMETRA	3
• METRITIS	1
• AUB	3
• UTERINE MASS	1

DISEASES

TUBES AND ADNEXA

- | | |
|-----------------------|---|
| • PARTUBAL CYST | 1 |
| • ECTOPIC PREGNANCY | 5 |
| • SECONDARY INFERTILE | 8 |

DISEASES

OVARIES

- | | |
|----------------------|---|
| • CA OVARIES | 4 |
| • ENDOMETRIOTIC CYST | 4 |
| • DERMOID CYST | 6 |
| • OVARIAN CYST | 6 |

DISEASES

OTHER

- INFECTED SURGICAL WOUND 1
- PRIMARY PERITONEAL CANCER 1

MAJOR OPERATION

Operation	Diagnosis
Total abdominal hysterectomy with bilateral salpingo-oophorectomy with bilateral pelvic nodes dissection with ascites collaction with peritoneum biopsy with omentectomy with right hemicolectomy with end-to-end anastomosis with Jackson-Pratt Drainage placement	Signet-ring cell adenocarcinoma of appendix stage IVB grade 3 with Krukenberg tumor
Total abdominal hysterectomy with right salpingo-oophorectomy with lysis adhesion	Huge Myoma uteri

MAJOR OPERATION

Operation	Diagnosis
Diagnostic laparoscopy converted to Total abdominal hysterectomy with bilateral salpingectomy with repair large bowel with lysis adhesion	Submucous myoma uteri with adenomyosis with tear sigmoid colon to rectum with omental adhesion to umbilicus

MAJOR OPERATION

Operation	Diagnosis
Total abdominal hysterectomy with bilateral salpingo-oophorectomy with bilateral pelvic nodes sampling with omentectomy with peritoneal biopsy with lysis adhesion	Advanced stage PPC
Total abdominal hysterectomy with bilateral salpingo-oophorectomy with peritoneal washing with omentectomy	Endometrial cancer stage IA

MAJOR OPERATION

Operation	Diagnosis
Exploratory laparotomy with total abdominal hysterectomy with peritoneal washing with lysis adhesion with cystoscope with ureteric catheter insertion	Endometrial cancer stage IAG1 with Leiomyosarcoma stage II B
Exploratory laparotomy with bilateral salpingectomy	Ruptured ectopic pregnancy

MINOR OPERATION

Operation	Times
Excision	1
Incision and drainage	2
Loop electrosurgical excision procedure	1
Curettage	3
Marsupialization	4

LAPAROSCOPIC SURGERY

Operation	Times
Total laparoscopic hysterectomy with Bilateral salpingo-oophorectomy Bilateral salpingectomy	10
Laparoscopically assisted vagina hysterectomy with Bilateral salpingectomy Bilateral salpingo-oophorectomy	4

LAPAROSCOPIC SURGERY

Operation	Times
Laparoscopic bilateral salpingo-oophorectomy	8
Vaginal hysterectomy with AP repair	2
Laparoscopic fimbrioplasty	1

LAPAROSCOPIC SURGERY

Operation	Times
Laparoscopic tubal re-anastomosis	7
Laparoscopic myomectomy	6
Laparoscopic deroofing lymphocyst	1
Laparoscopic cystectomy	5

LAPAROSCOPIC SURGERY

Operation	Times
Hysteroscopic Resection Curettage Polypectomy	10
Vaginal myomectomy	1

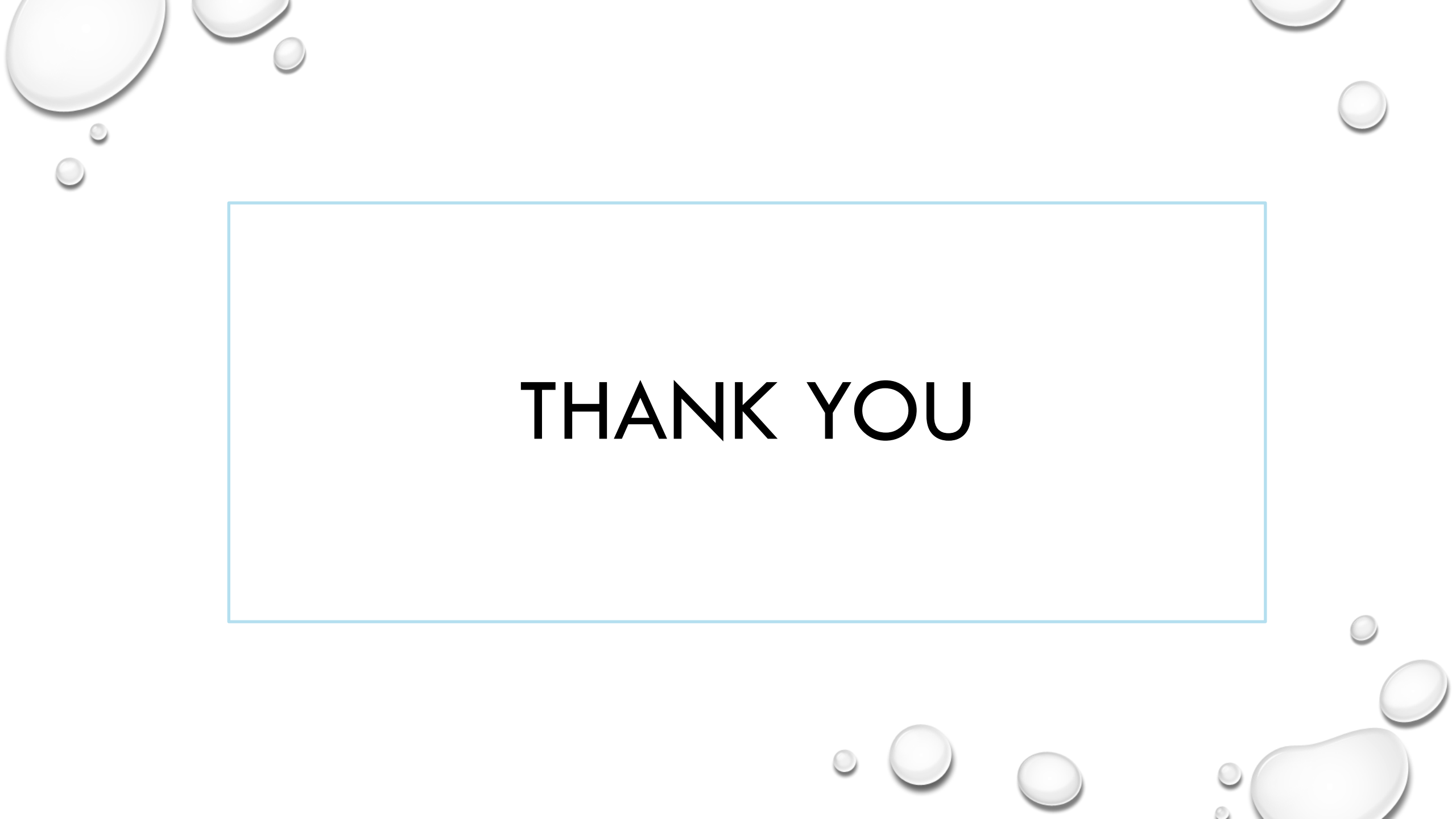

The image features a white background with several realistic water droplets of varying sizes in the corners. A large, thin blue rectangular border is centered on the page, enclosing the text.

THANK YOU