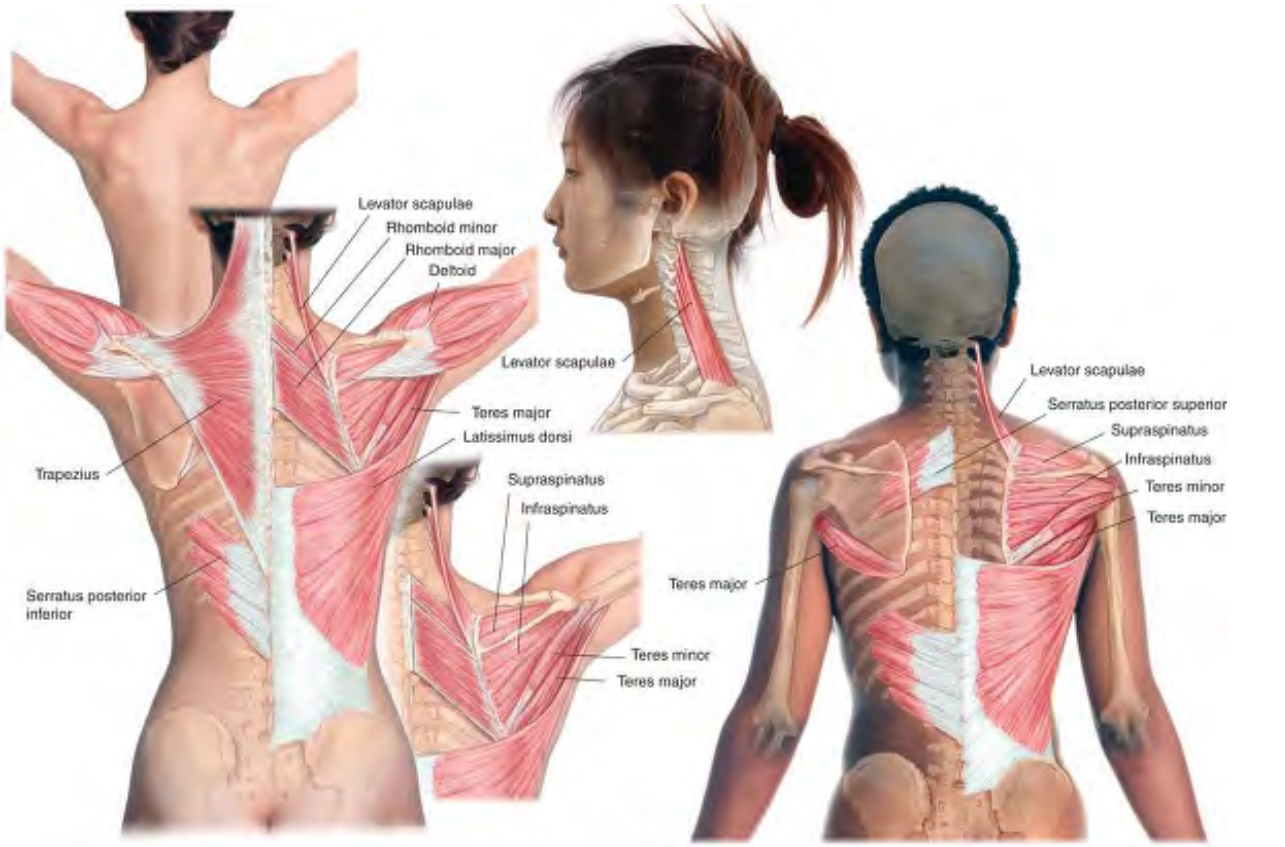
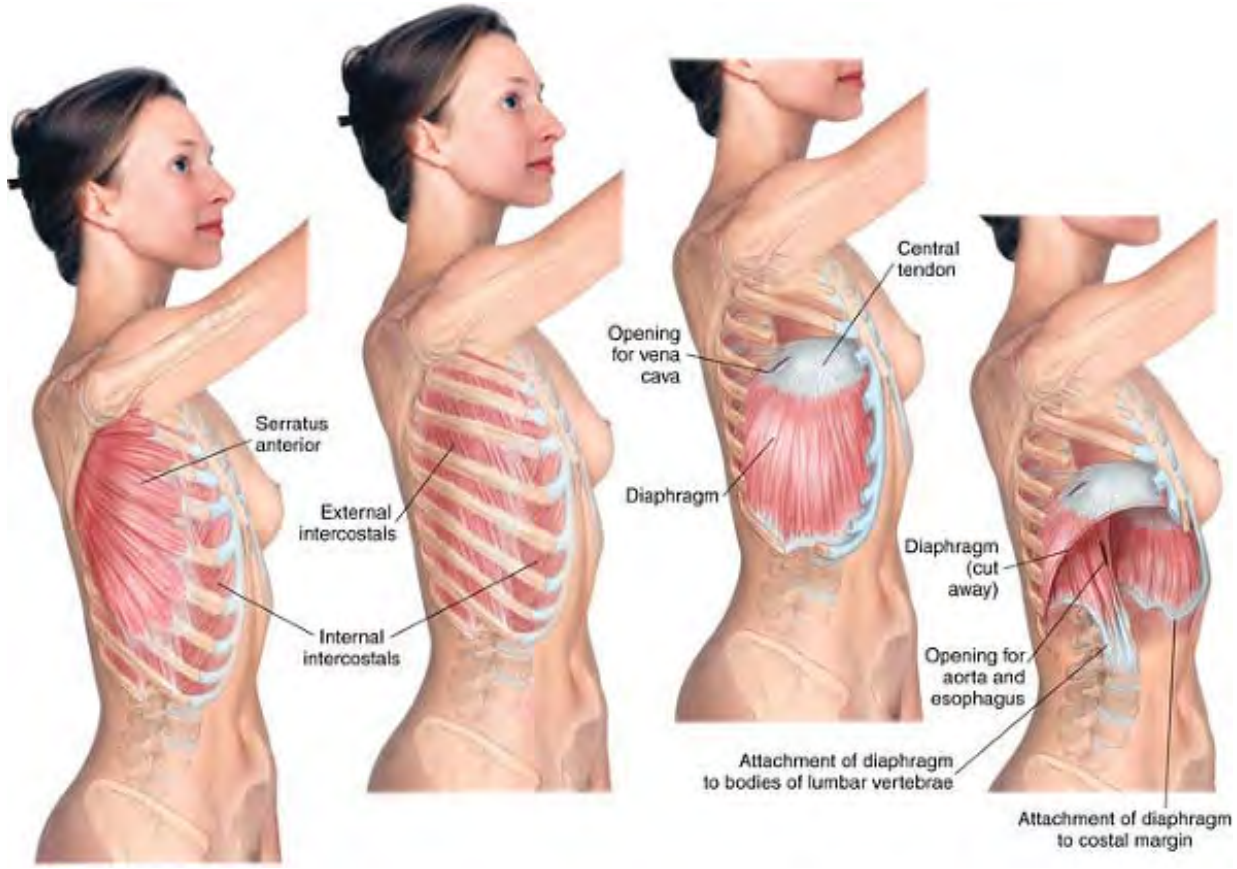
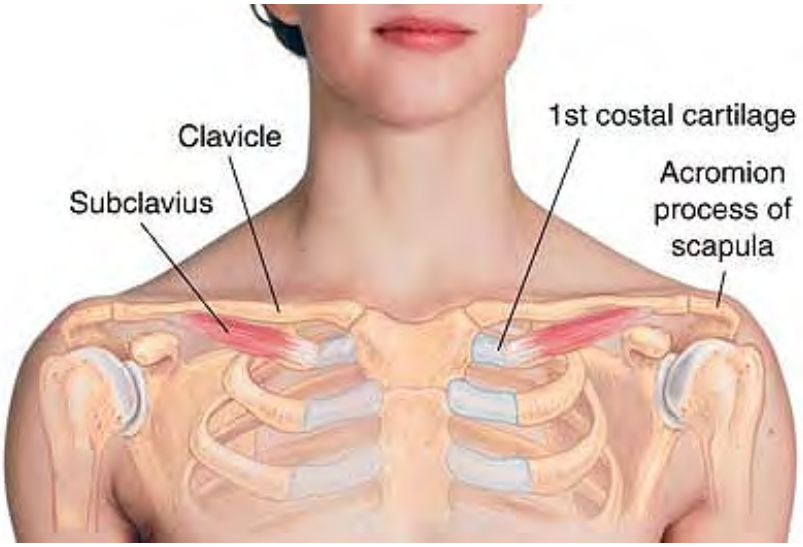
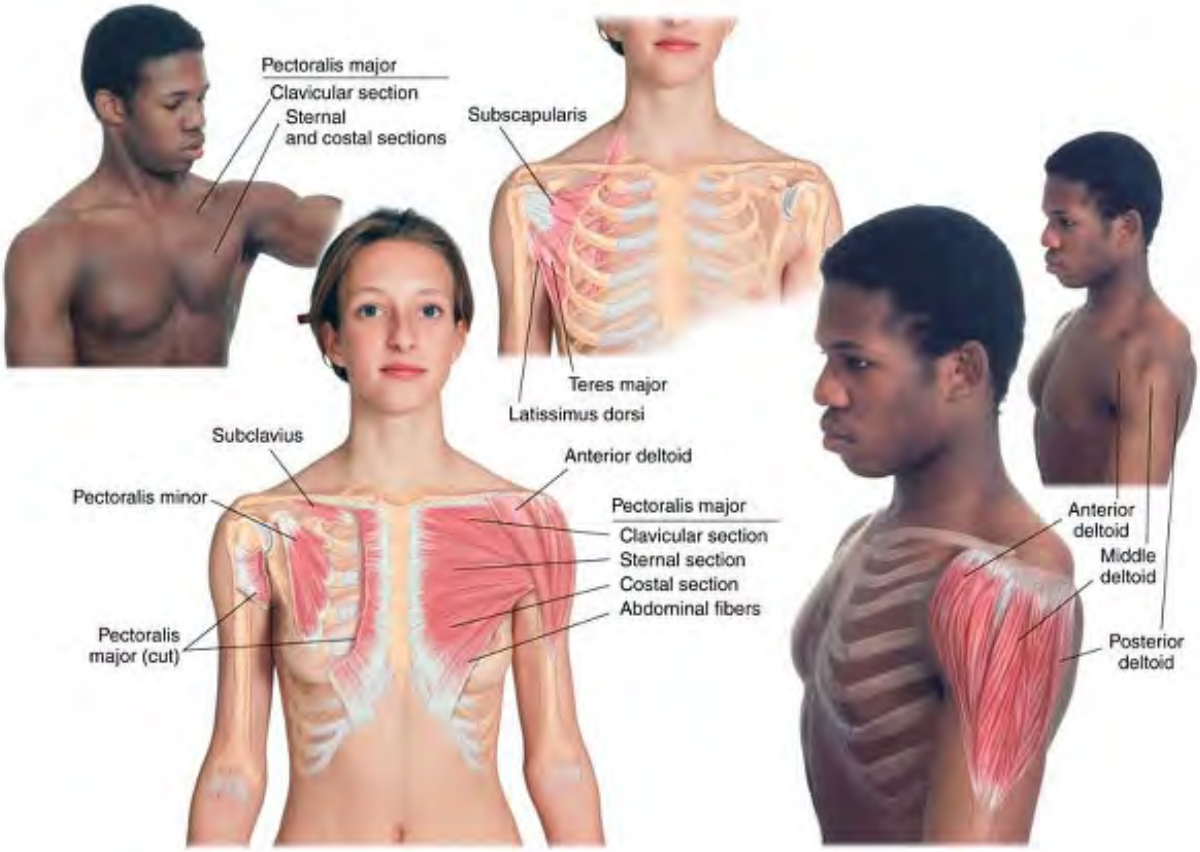
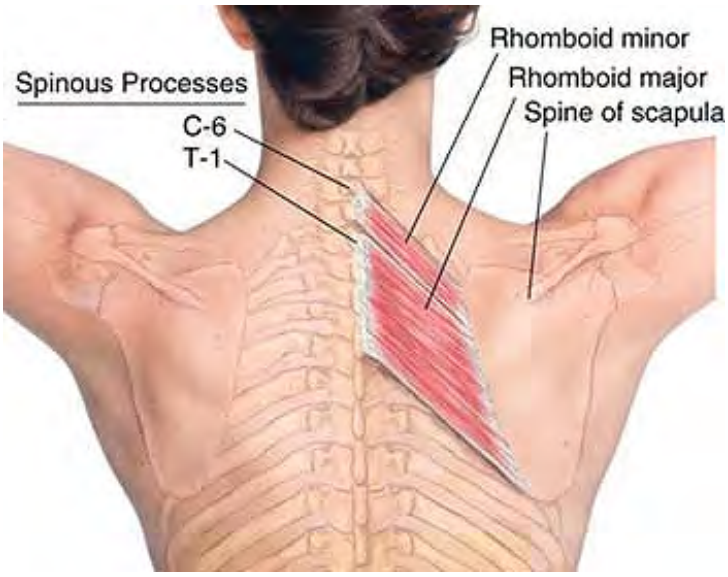

Levator scapulae
Rhomboid minor
Rhomboid major
Deltoid
Teres major
Latissimus dorsi
Trapezius
Serratus posterior inferior
Supraspinatus
Infraspinatus
Teres minor
Teres major
Levator scapulae
Levator scapulae
Serratus posterior superior
Supraspinatus
Infraspinatus
Teres minor
Teres major
Teres major


Serratus anterior
External intercostals
Internal intercostals
Central tendon
Opening for vena cava
Diaphragm
Diaphragm (cut away)
Opening for aorta and esophagus
Attachment of diaphragm to bodies of lumbar vertebrae
Attachment of diaphragm to costal margin


Clavicle
Subclavius
1st costal cartilage
Acromion process of scapula




Pectoralis major
Clavicular section
Sternal and costal sections
Subscapularis
Teres major
Latissimus dorsi
Subclavius
Anterior deltoid
Pectoralis minor
Pectoralis major
Clavicular section
Sternal section
Costal section
Abdominal fibers
Pectoralis major (cut)
Anterior deltoid
Middle deltoid
Posterior deltoid


Spinous Processes
C-6
T-1
Rhomboid minor
Rhomboid major
Spine of scapula



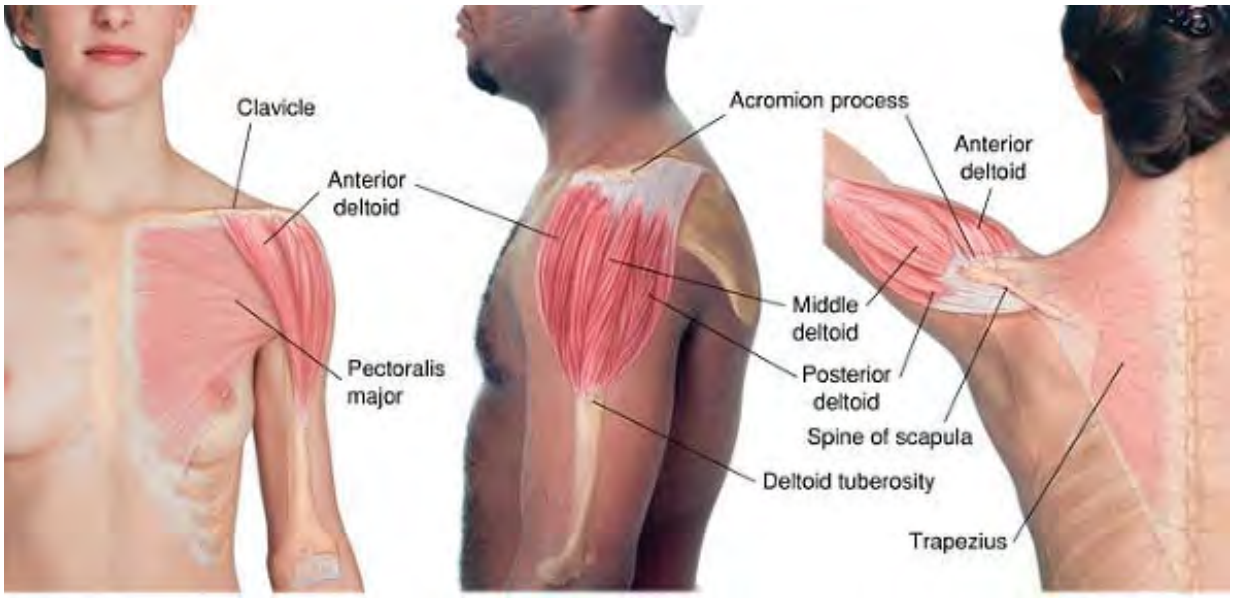

A

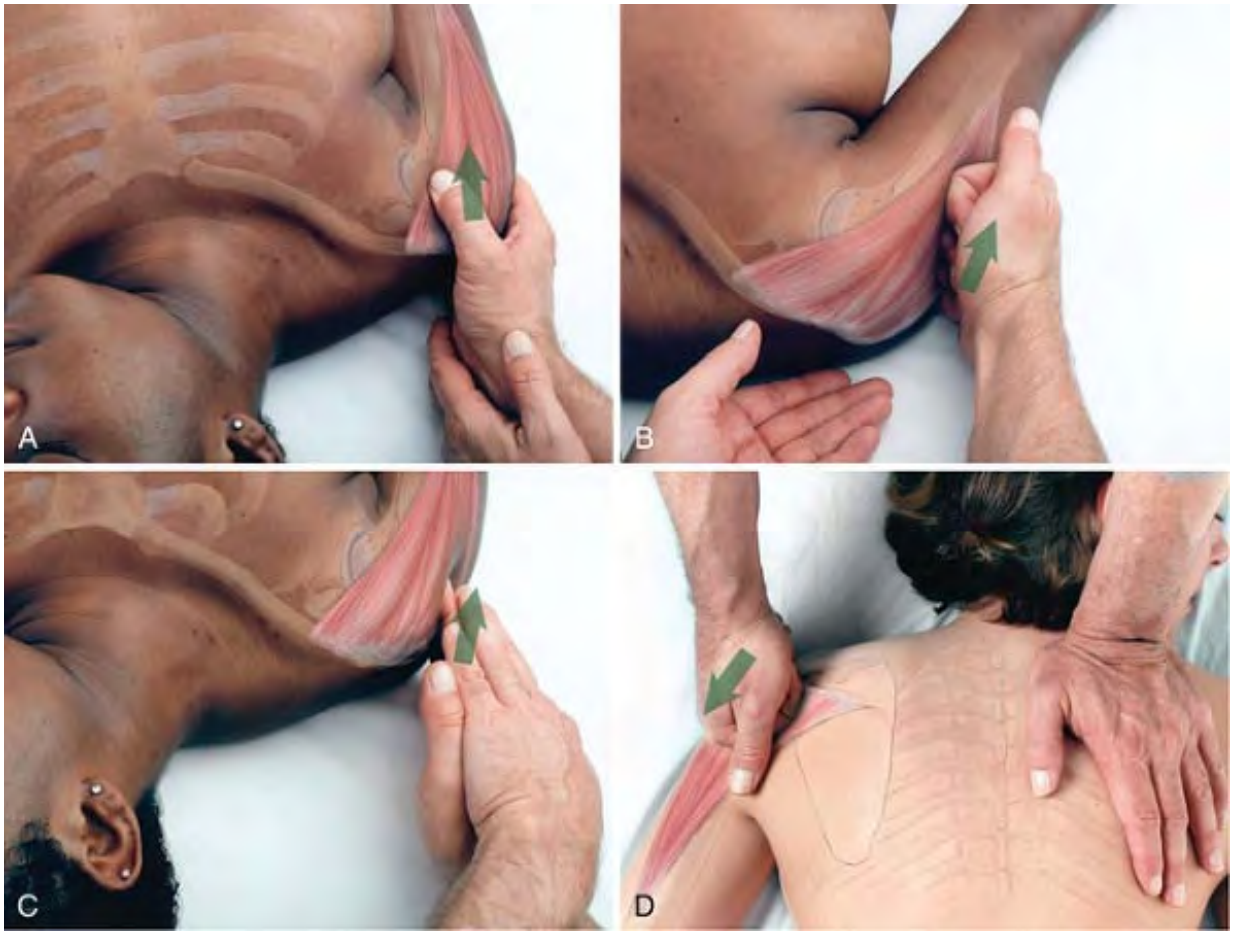

B

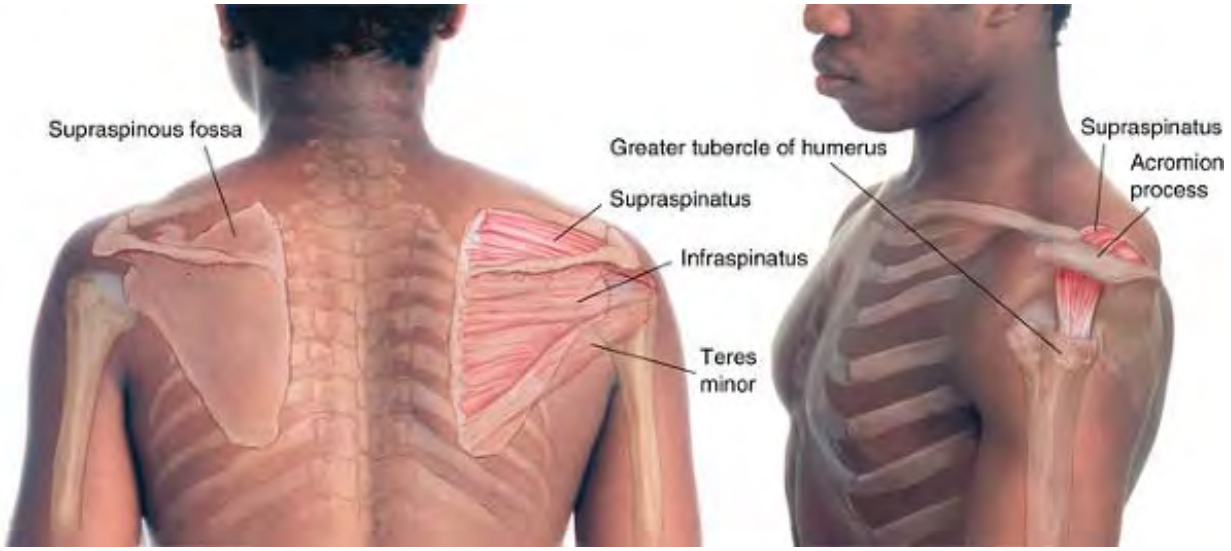







Clavicle
Anterior deltoid
Pectoralis major
Acromion process
Anterior deltoid
Middle deltoid
Posterior deltoid
Spine of scapula
Deltoid tuberosity
Trapezius


A
B
C
D


Supraspinous fossa
Supraspinatus
Infraspinatus
Teres minor
Greater tubercle of humerus
Supraspinatus
Acromion process

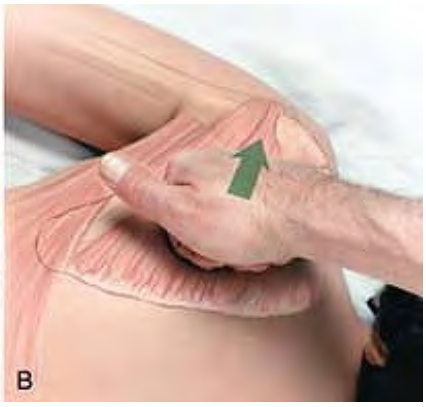





A


B

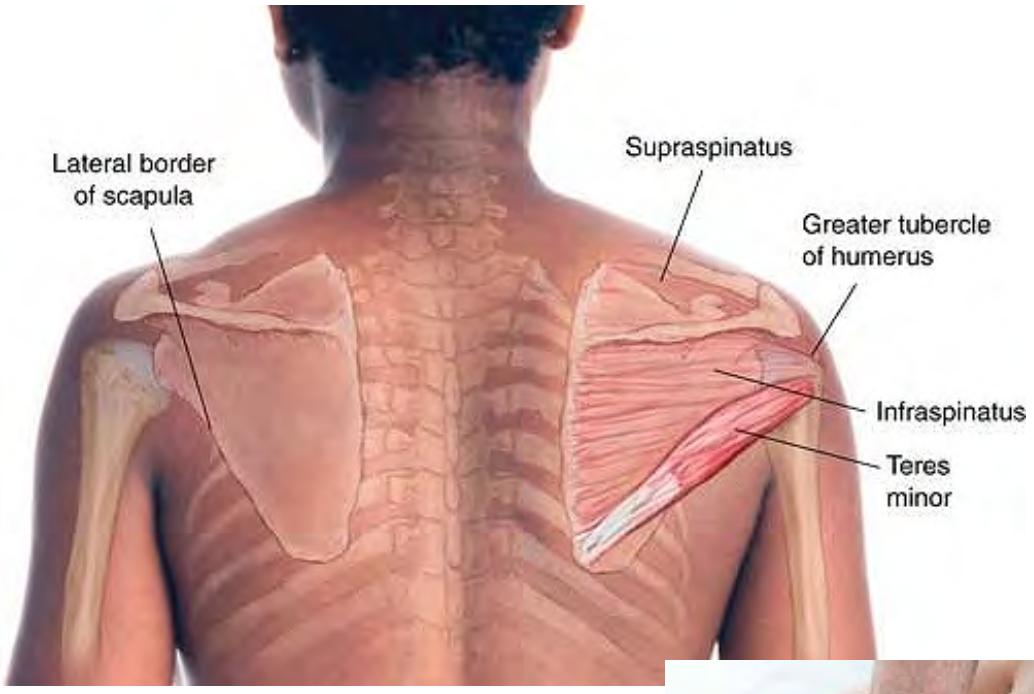

A


B

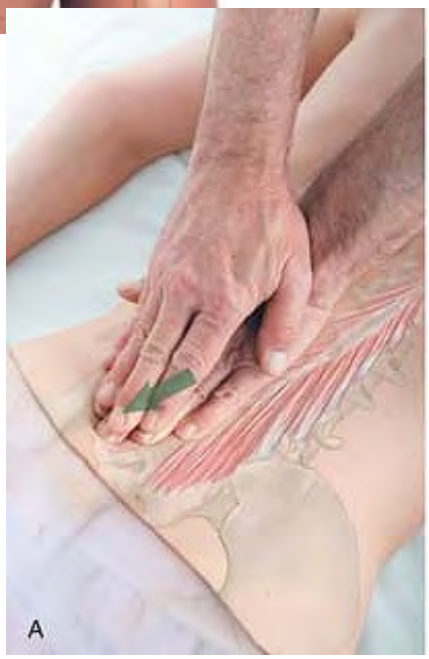


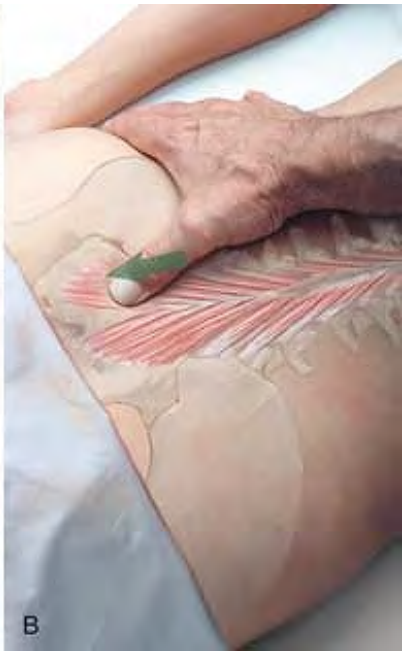





Lateral border of scapula
Supraspinatus
Greater tubercle of humerus
Infraspinatus
Teres minor



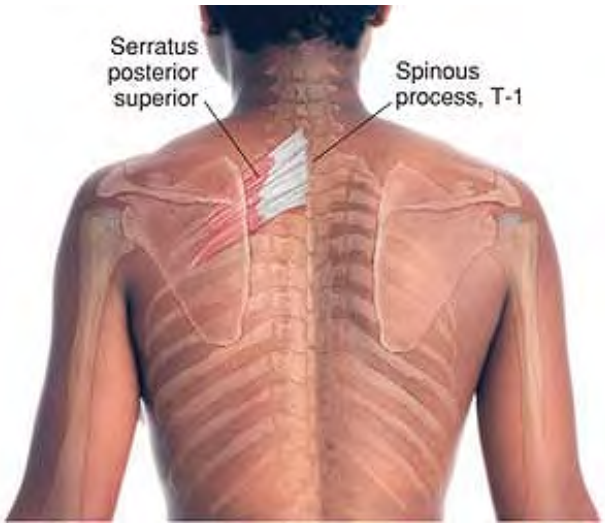

A


B

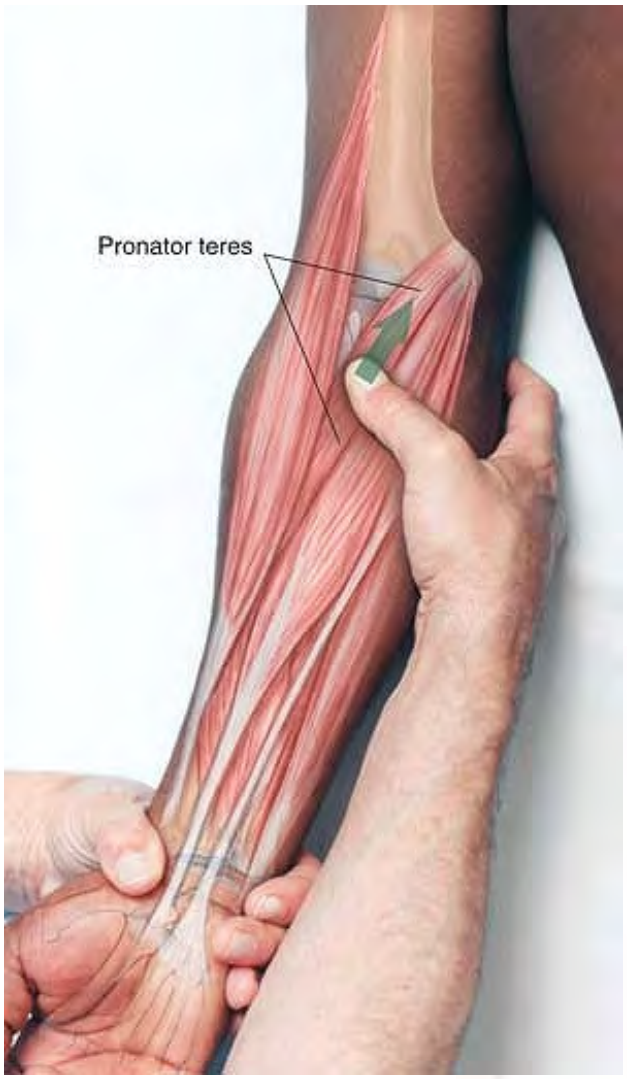







Serratus posterior superior
Spinous process, T-1

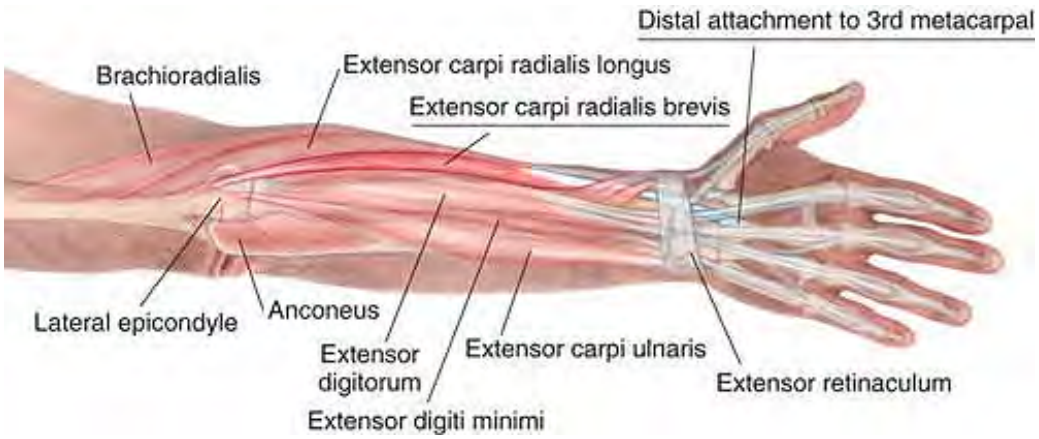


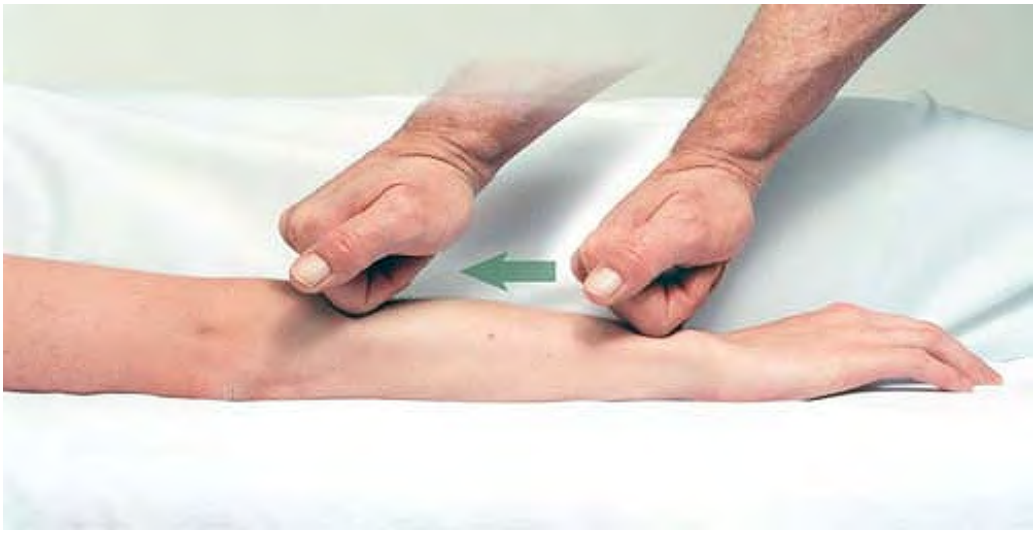

Pronator teres



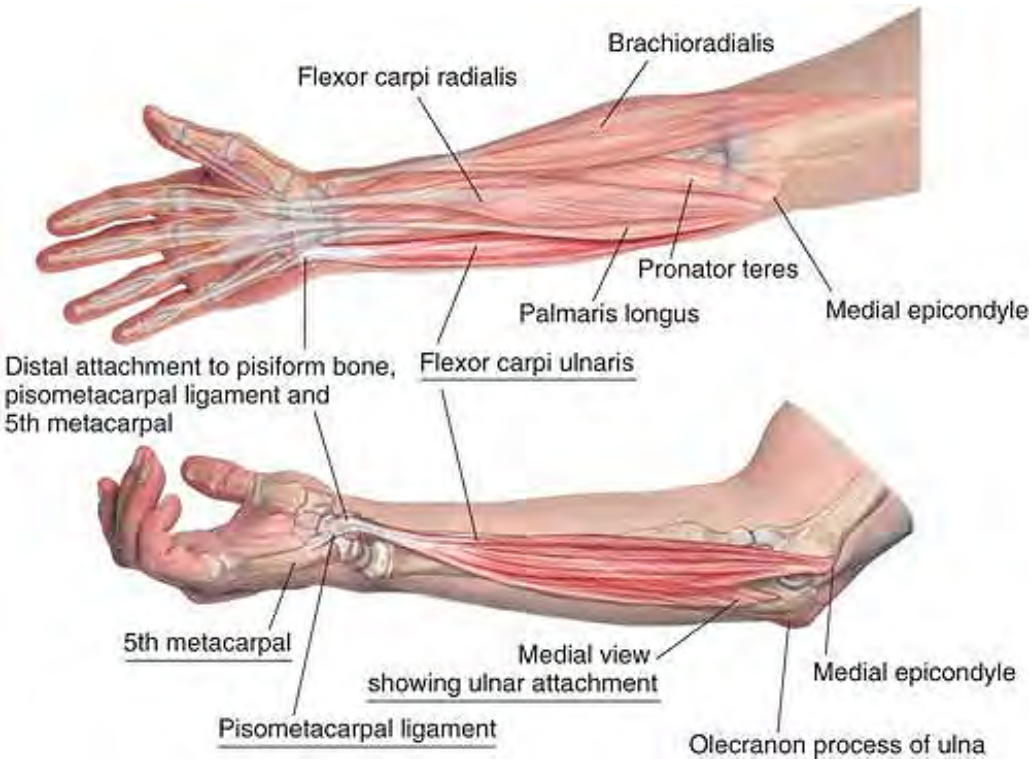


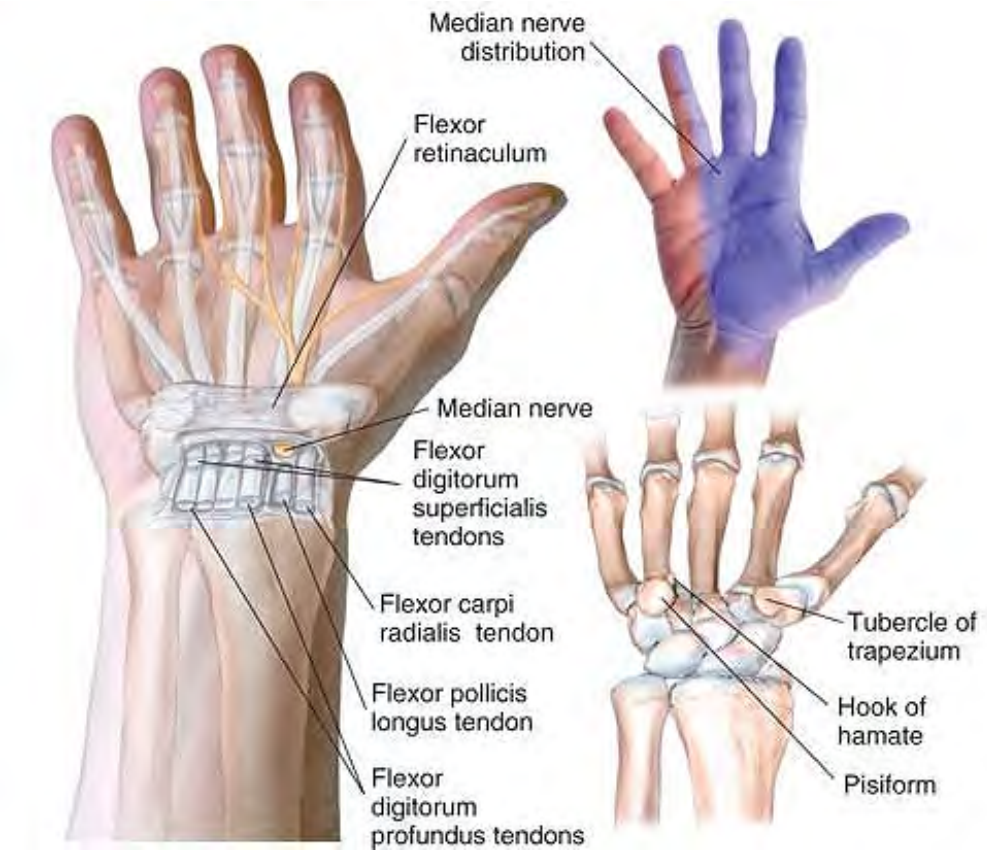



Distal attachment to 3rd metacarpal
Brachioradialis
Extensor carpi radialis longus
Extensor carpi radialis brevis
Lateral epicondyle
Anconeus
Extensor digitorum
Extensor digiti minimi
Extensor carpi ulnaris
Extensor retinaculum





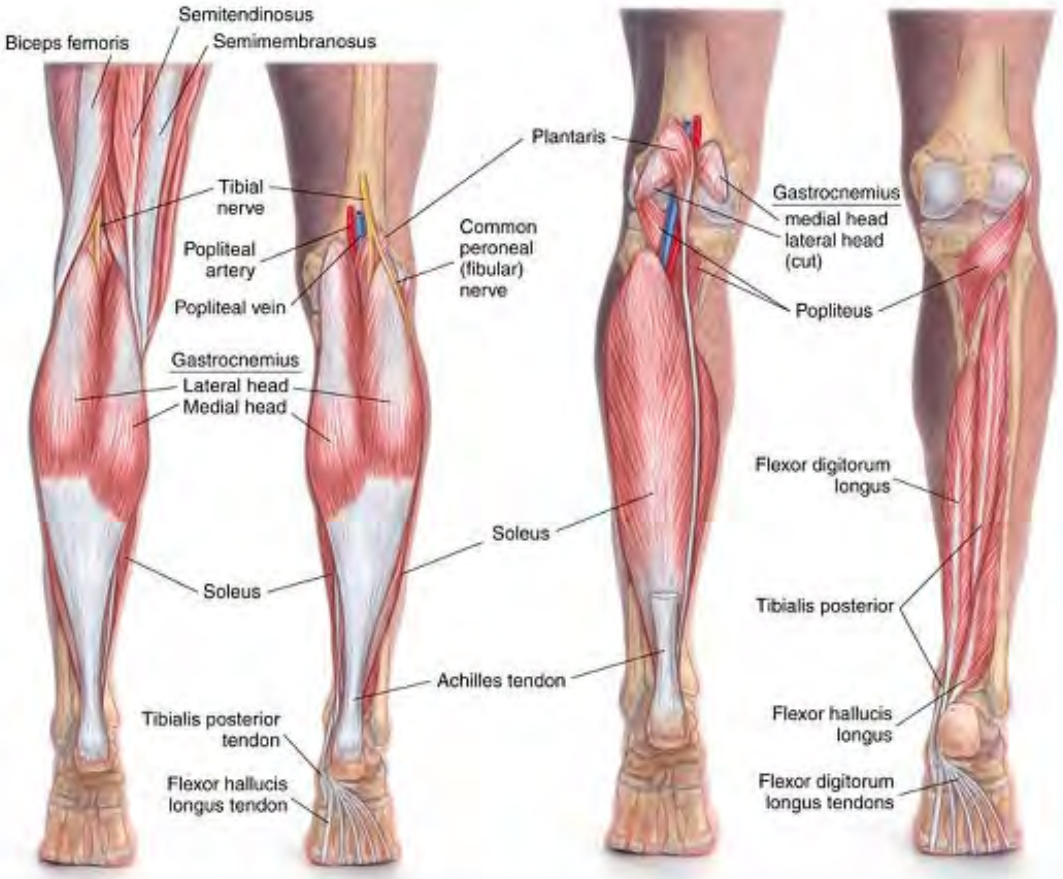

Brachioradialis
Flexor carpi radialis
Pronator teres
Palmaris longus
Medial epicondyle
Distal attachment to pisiform bone, pisometacarpal ligament and 5th metacarpal
Flexor carpi ulnaris
5th metacarpal
Medial view showing ulnar attachment
Medial epicondyle
Pisometacarpal ligament
Olecranon process of ulna

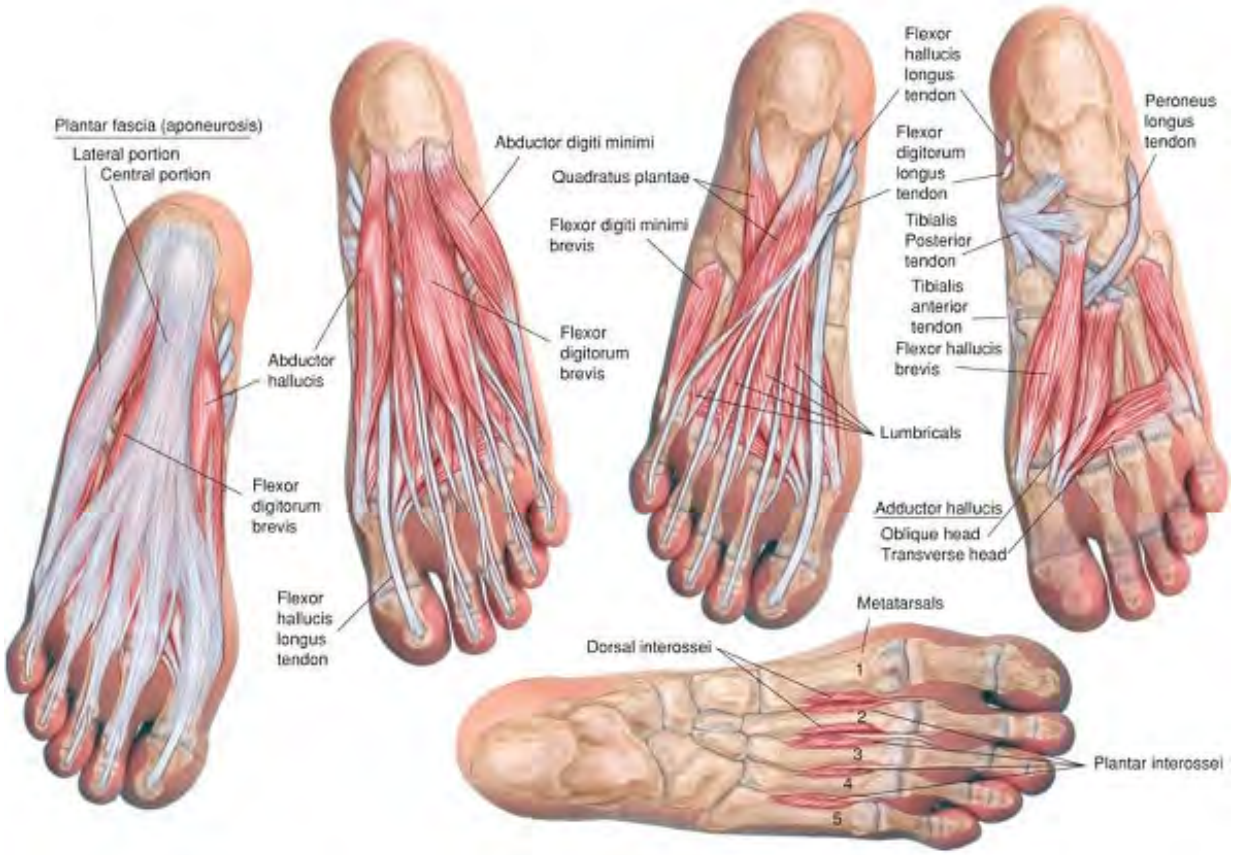

Median nerve distribution
Flexor retinaculum
Median nerve
Flexor digitorum superficialis tendons
Flexor carpi radialis tendon
Flexor pollicis longus tendon
Flexor digitorum profundus tendons
Tubercle of trapezium
Hook of hamate
Pisiform



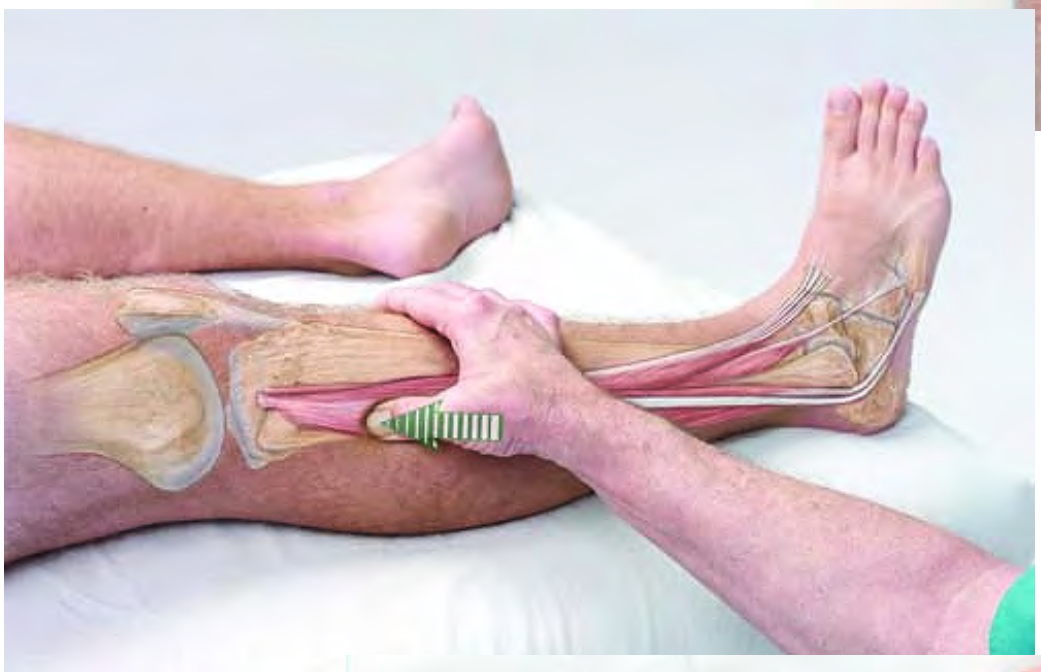


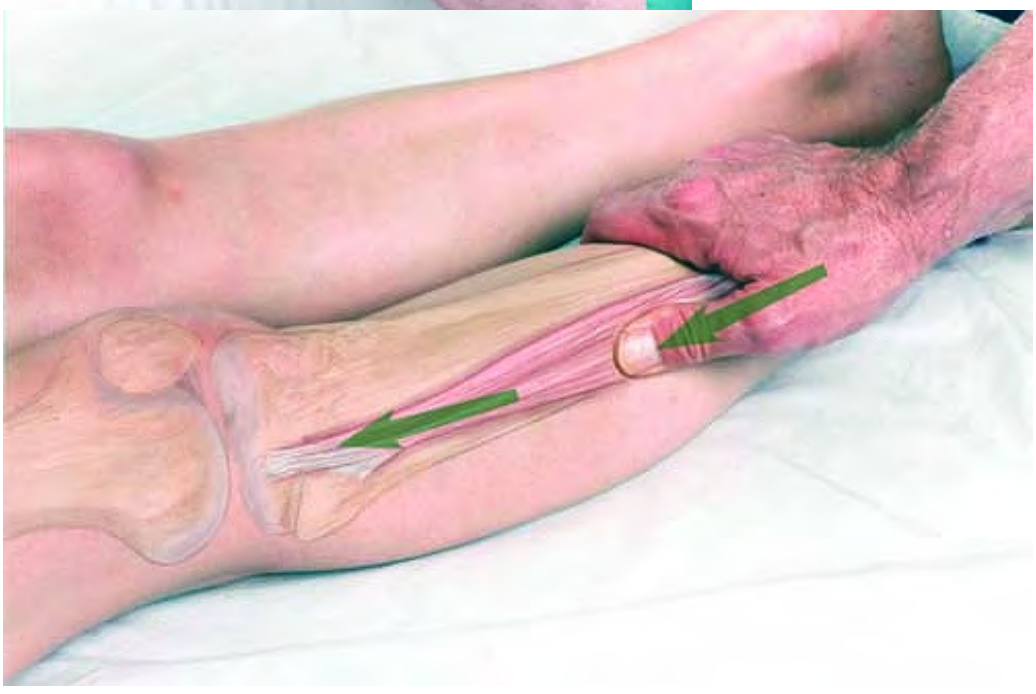

Fascia lata
Patellar ligament
Medial collateral ligament
Gastrocnemius
Soleus
Crural fascia
Extensor retinaculum
Peroneus longus
Extensor digitorum longus
Tibialis anterior
Peroneus brevis
Attachments:
Tibialis anterior
Extensor digitorum longus
Gastrocnemius
Peroneus longus
Soleus
Peroneus brevis
Extensor hallucis longus
Peroneus tertius
Tibialis anterior tendon (cut)
Extensor digitorum longus tendons (cut)
Common peroneal (fibular) nerve
Biceps femoris
Peroneus longus
Tibialis anterior
Gastrocnemius
lateral head
medial head
Soleus
Peroneus brevis
Extensor retinaculum
Superior
Inferior
Achilles tendon
Inferior peroneal retinaculum
Superior peroneal retinaculum
Flexor retinaculum
Peroneus longus (cut)
Peroneus brevis
Extensor digitorum longus
Peroneus tertius
Peroneus longus tendon (cut)
Tibialis anterior tendon
Tibialis posterior
Flexor digitorum longus
Flexor hallucis longus


Semitendinosus
Biceps femoris
Semimembranosus
Tibial nerve
Popliteal artery
Popliteal vein
Gastrocnemius
Lateral head
Medial head
Soleus
Tibialis posterior tendon
Flexor hallucis longus tendon
Plantaris
Common peroneal (fibular) nerve
Soleus
Achilles tendon
Gastrocnemius
medial head
lateral head
(cut)
Popliteus
Flexor digitorum longus
Tibialis posterior
Flexor hallucis longus
Flexor digitorum longus tendons


Plantar fascia (aponeurosis)
Lateral portion
Central portion
Abductor hallucis
Flexor digitorum brevis
Flexor hallucis longus tendon
Abductor digiti minimi
Quadratus plantae
Flexor digiti minimi brevis
Flexor digitorum brevis
Flexor hallucis longus tendon
Flexor digitorum longus tendon
Tibialis Posterior tendon
Tibialis anterior tendon
Flexor hallucis brevis
Lumbricals
Adductor hallucis
Oblique head
Transverse head
Peroneus longus tendon
Metatarsals
Dorsal interossei
1
2
3
4
5
Plantar interossei








Gastrocnemius:
medial head
lateral head
Soleus
Achilles tendon
Calcaneus
Soleus
Achilles tendon

