Примеры ЭКГ



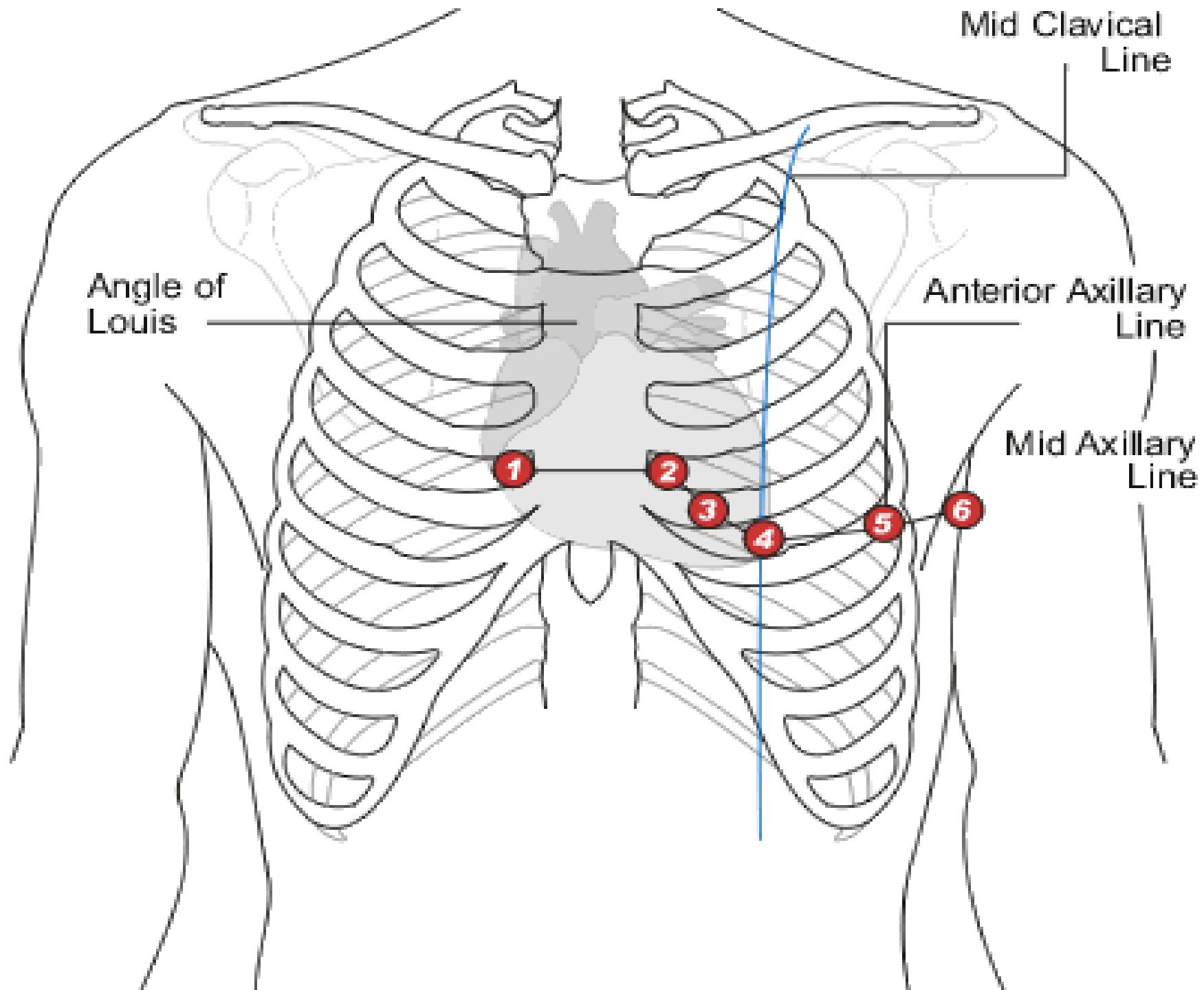

Основные варианты изменений на ЭКГ

1. Синусовый ритм

- 1. Нормальный синусовый ритм**
- 2. Синусовая тахикардия**
- 3. Синусовая брадикардия**
- 4. Синусовая аритмия**

Основные варианты изменений на ЭКГ

2. Аритмии

1. Экстрасистолия

1. Предсердная
2. Желудочковая
 1. Одиночная
 2. Парная
 3. Групповая
 4. Аллоритмия
 5. Мономорфная и полиморфная

2. Пароксизмальная тахикардия

1. Предсердная
2. Желудочковая

3. Фибрилляция предсердий

4. Фибрилляция желудочков

Основные варианты изменений на ЭКГ

3. Блокады

1. AV-блокада

1. I степени

2. AV-блокада II степени

1. Мобитц-1

2. Мобитц-2

3. AV-блокада III степени

2. Блокады ножек пучка Гиса

1. Правой

2. Левой

Основные варианты изменений на ЭКГ

4. Гипертрофия

- 1. Правого предсердия**
- 2. Левого предсердия**
- 3. Правого желудочка**
- 4. Левого желудочка**

Основные варианты изменений на ЭКГ

5. Ишемические изменения

1. Ишемия

1. Субэндокардиальная
2. Субэпикардиальная

2. Повреждение

1. Субэндокардиальное
2. Субэпикардиальное

3. Некроз



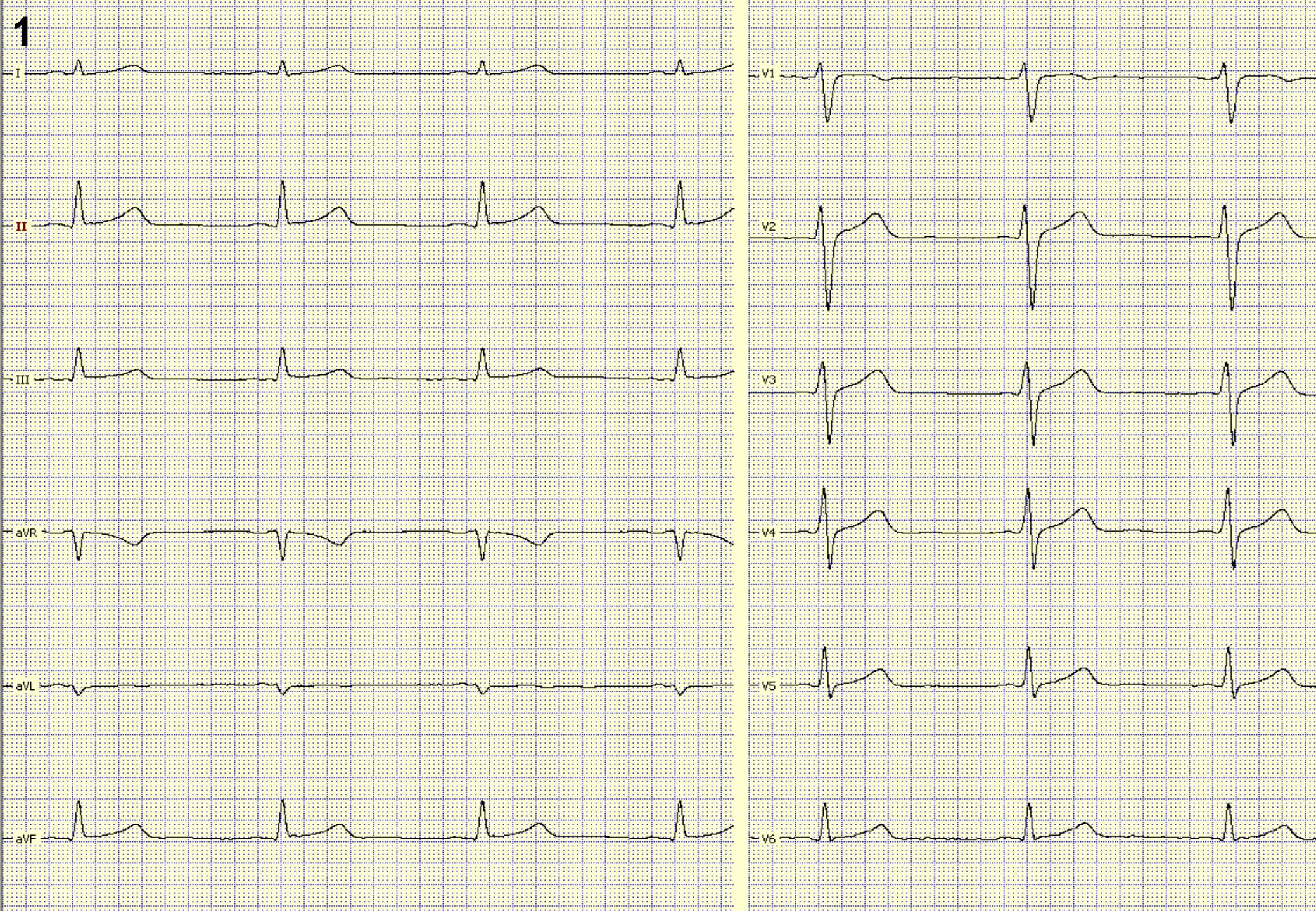

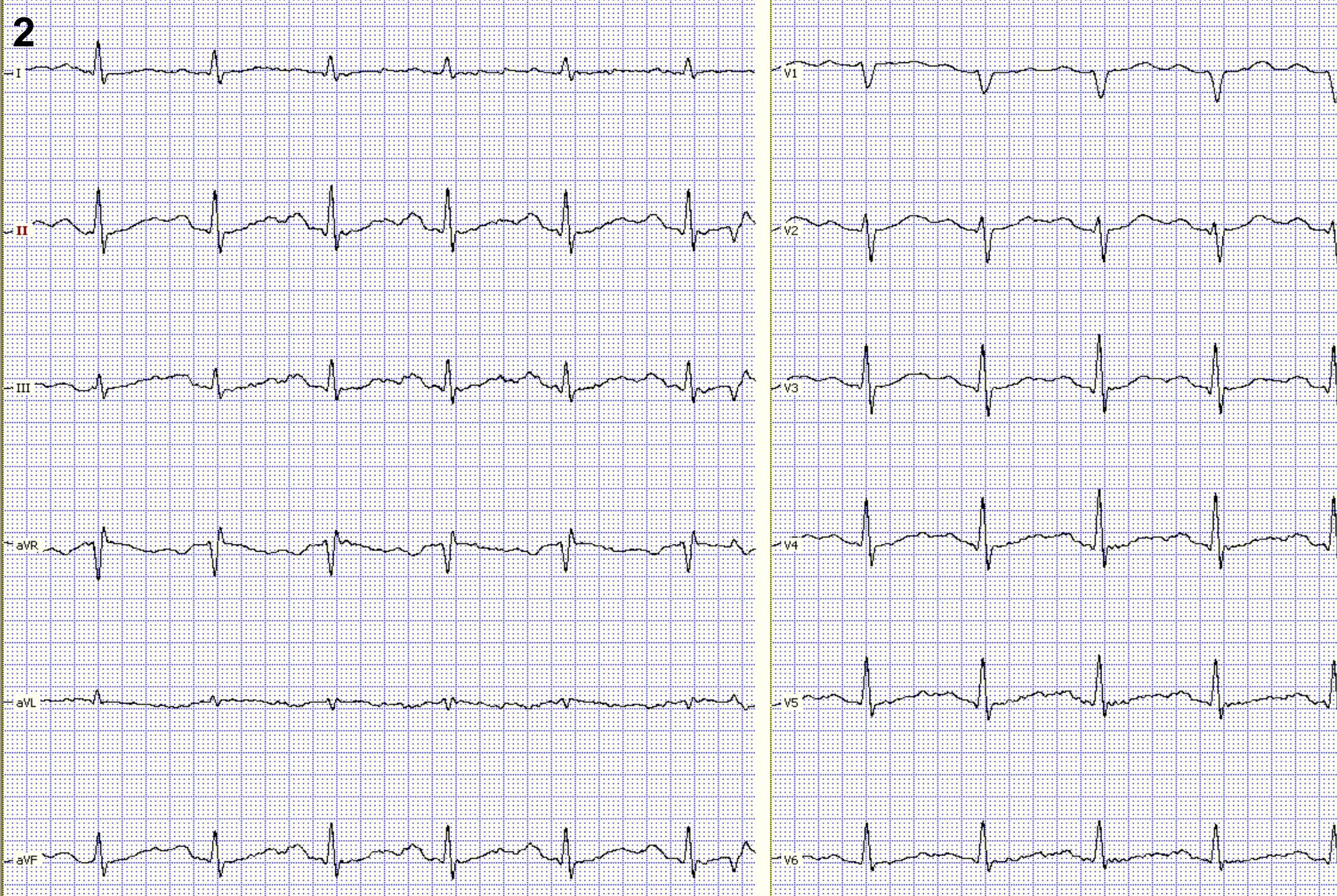

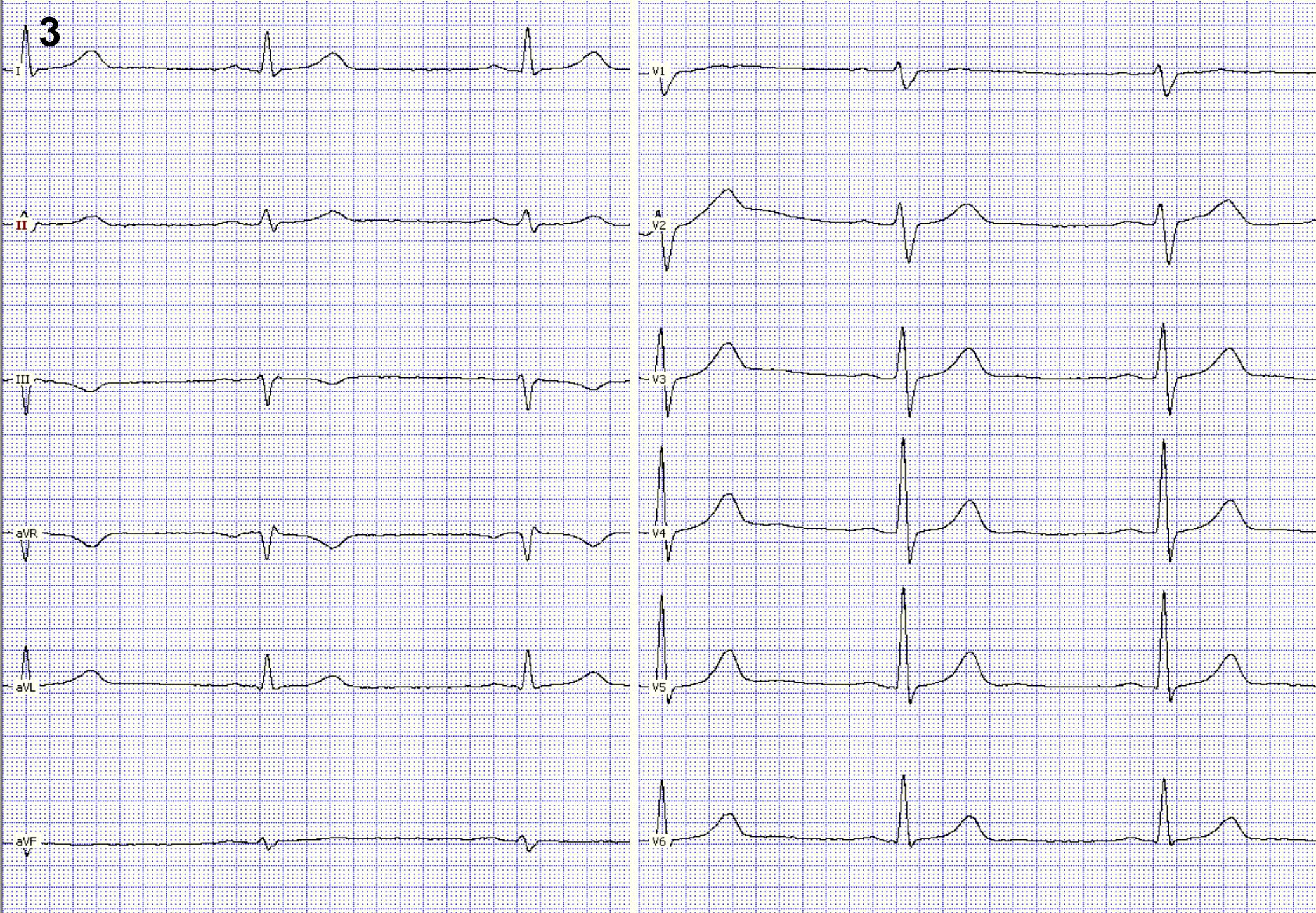

4



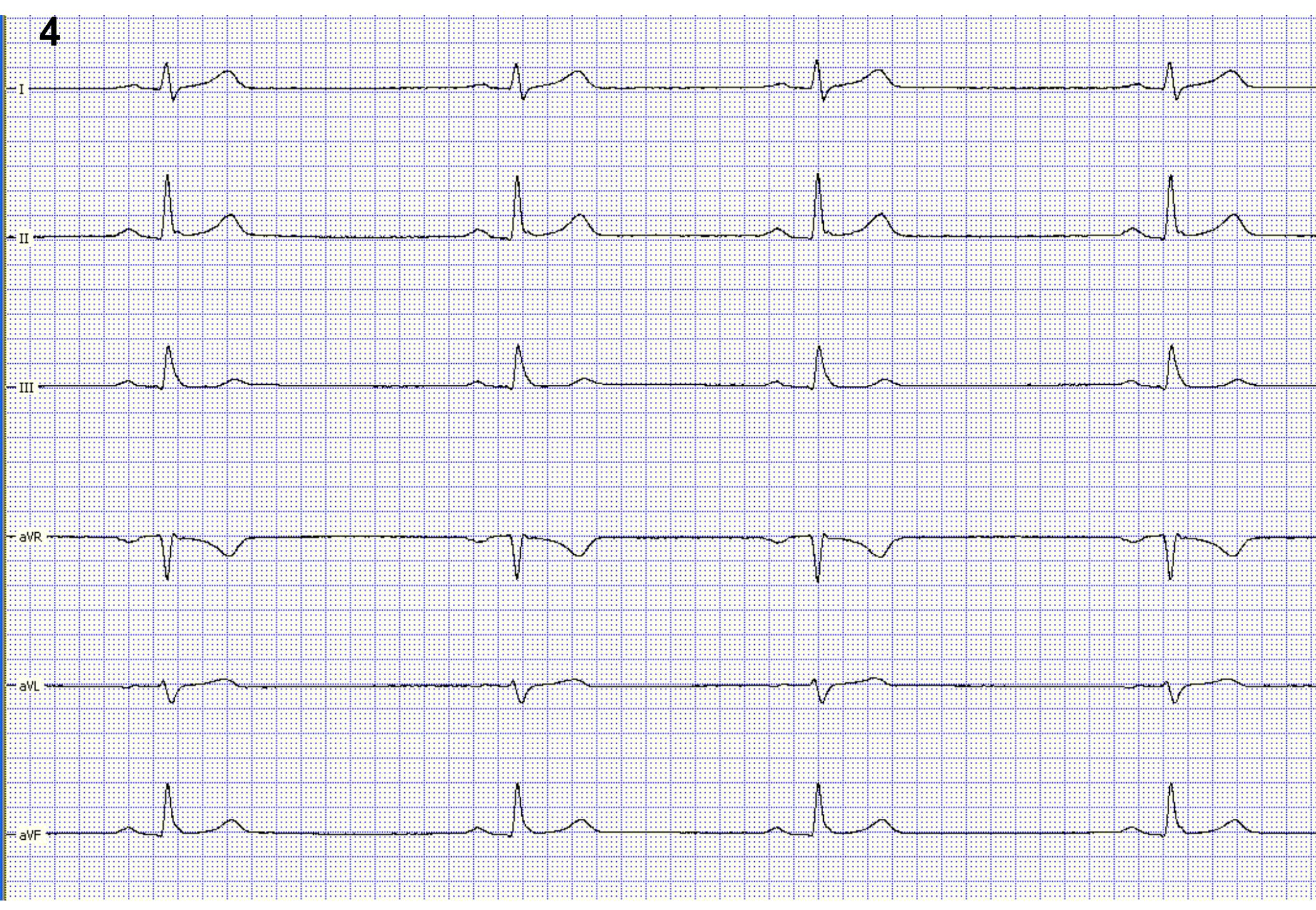

5

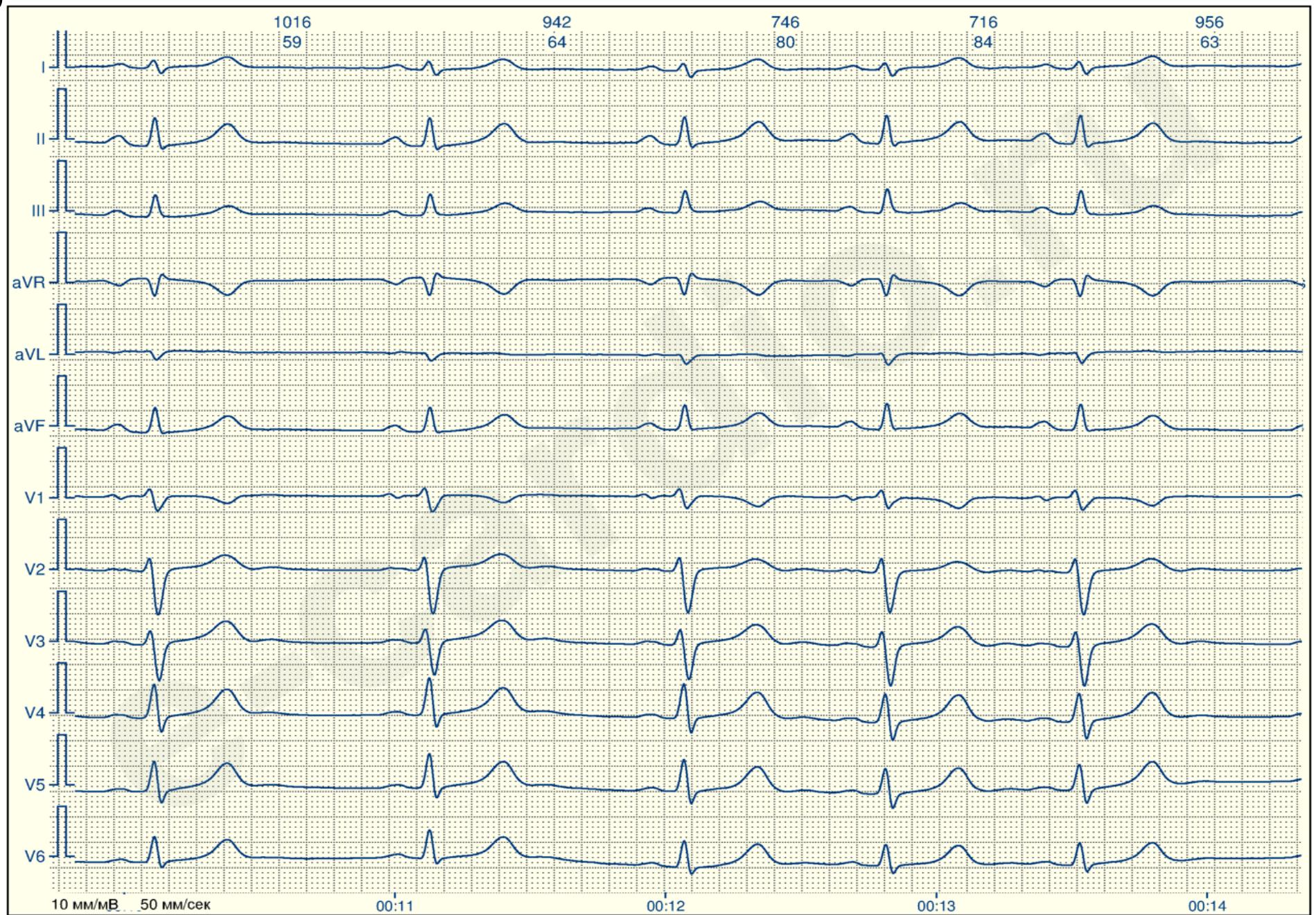

6

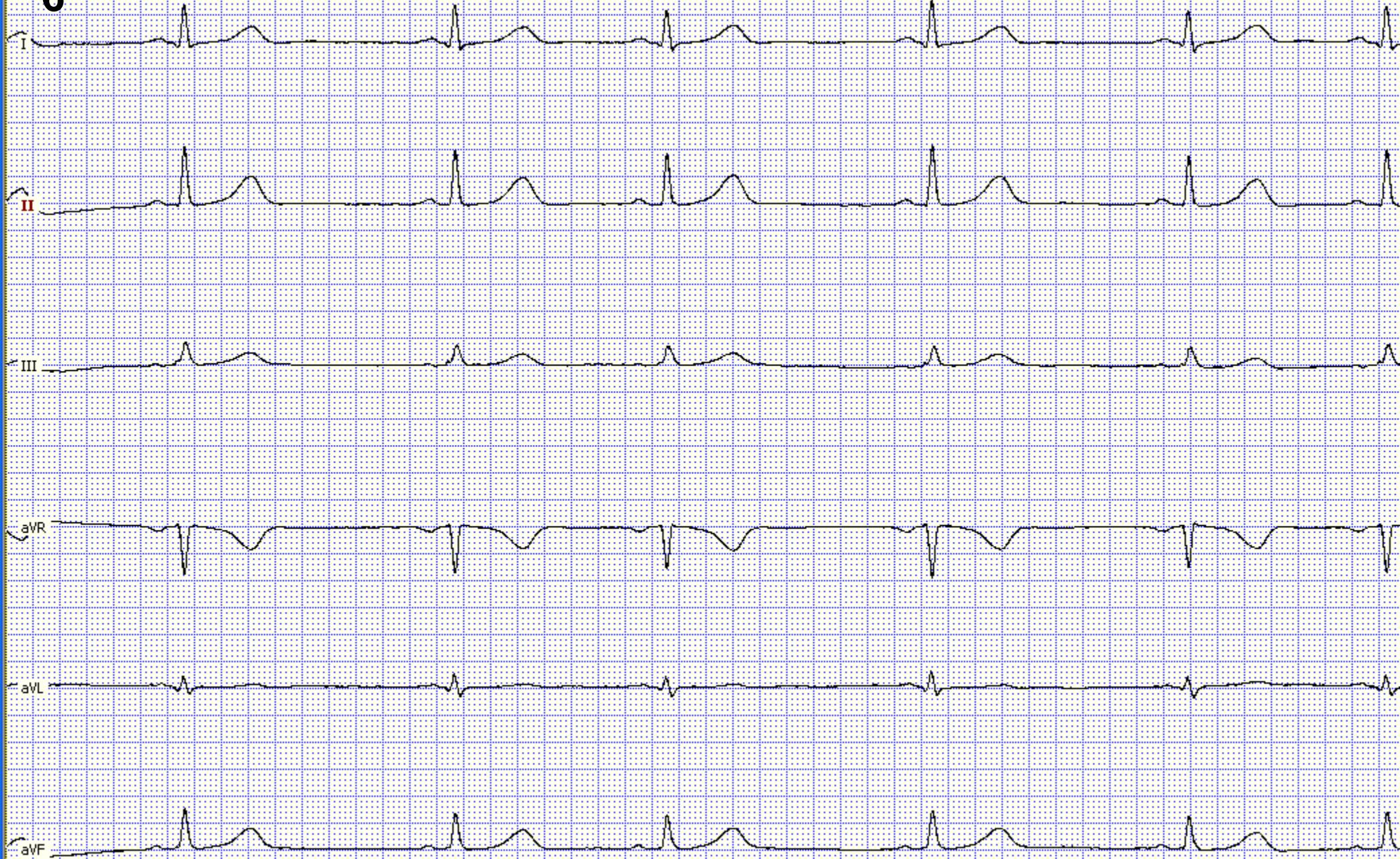

7





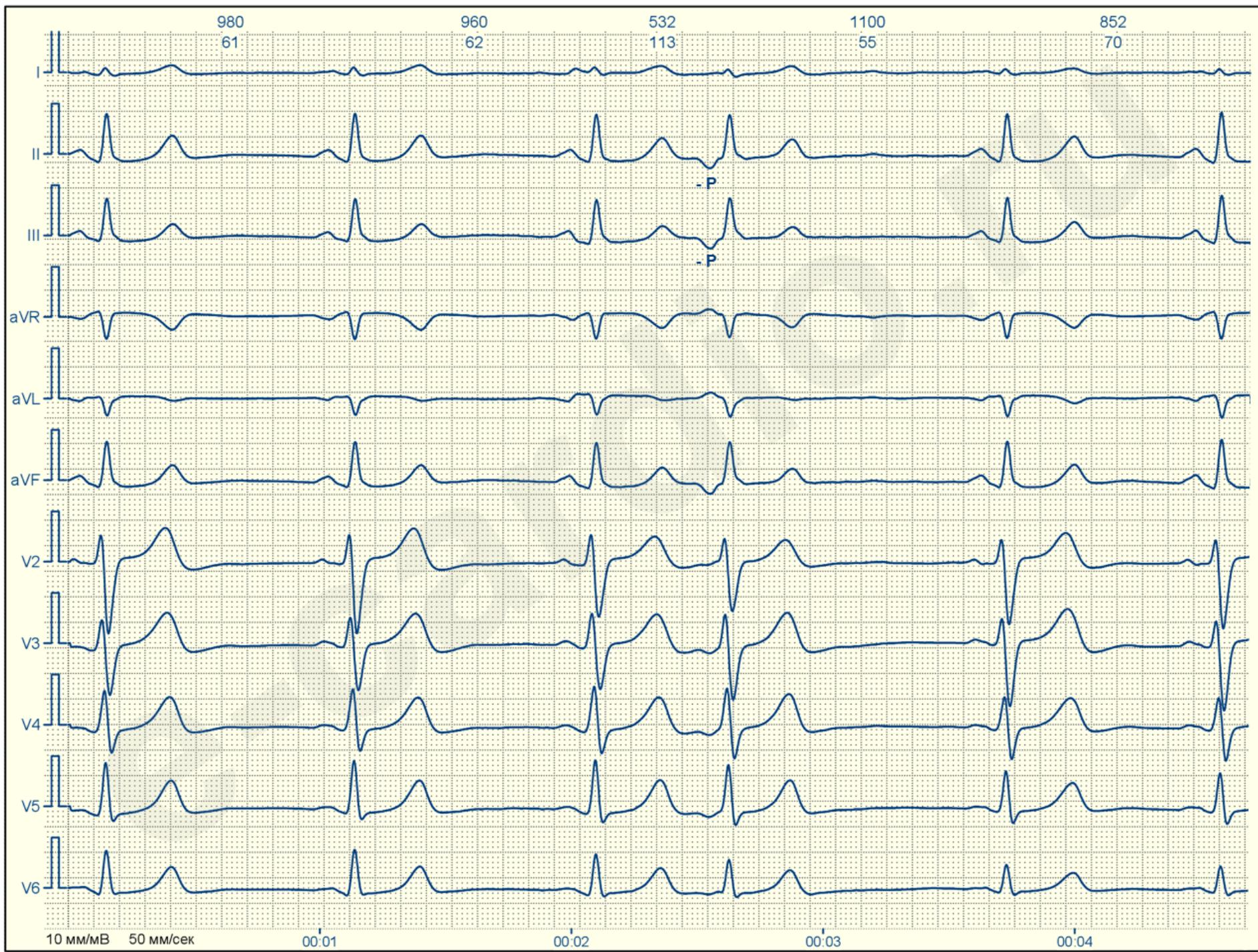

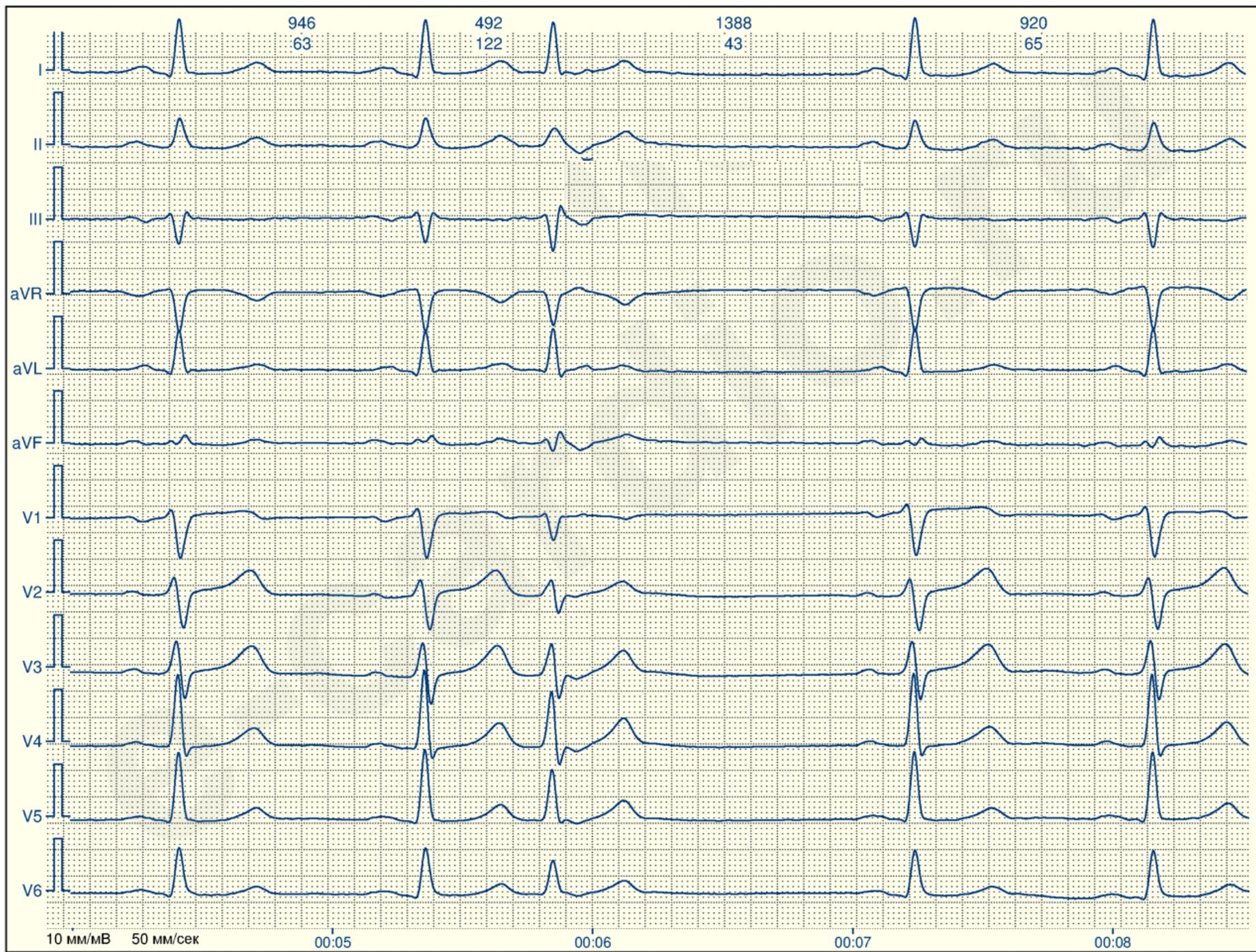

9



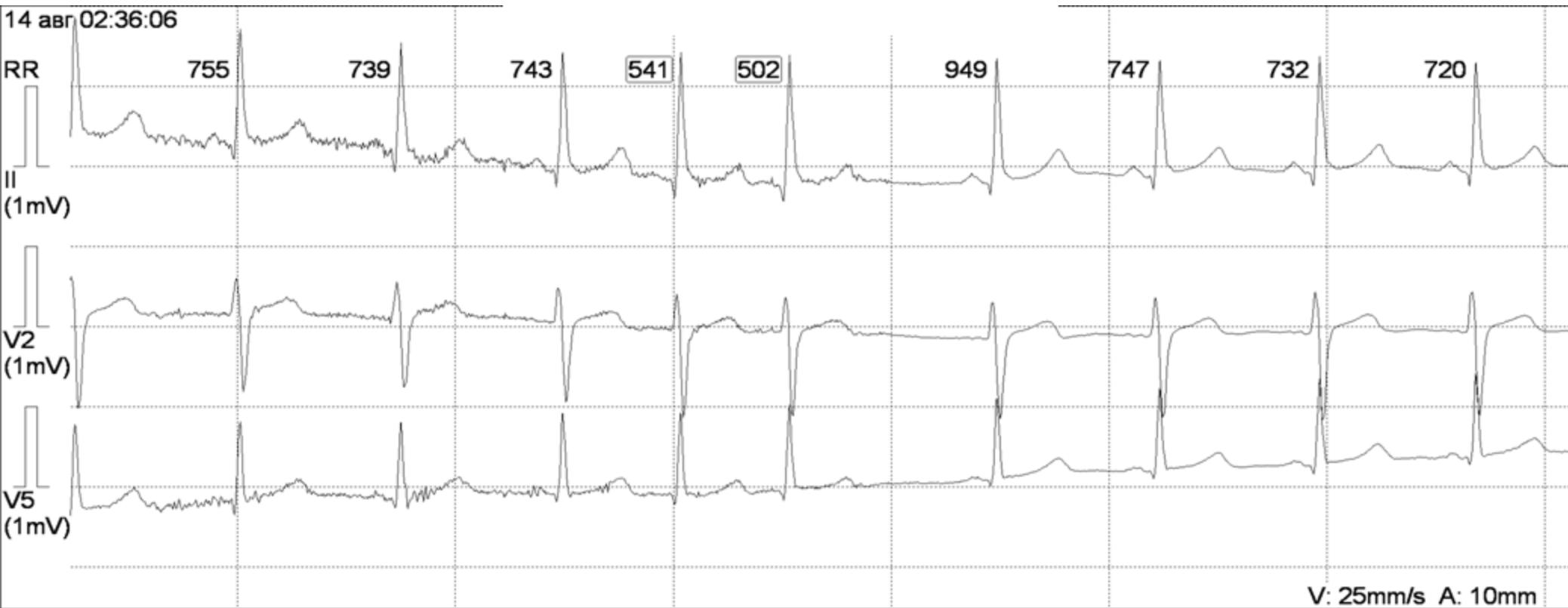

10

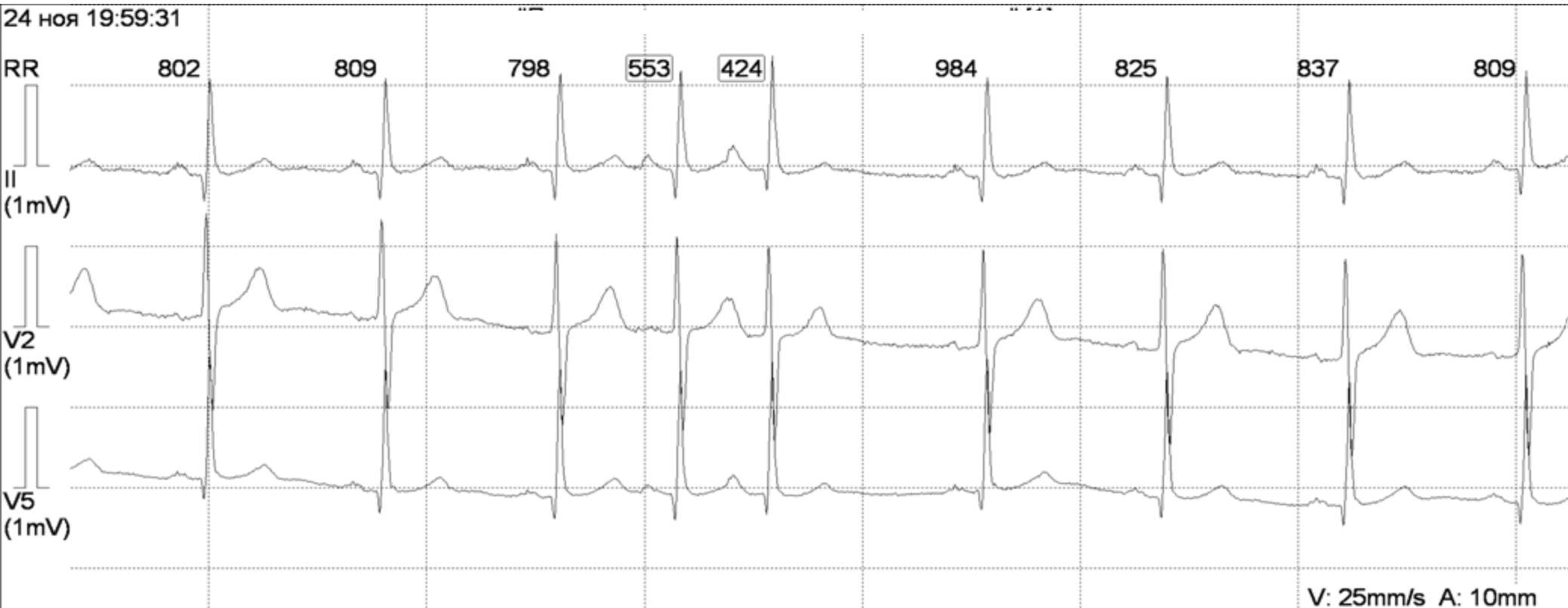

11





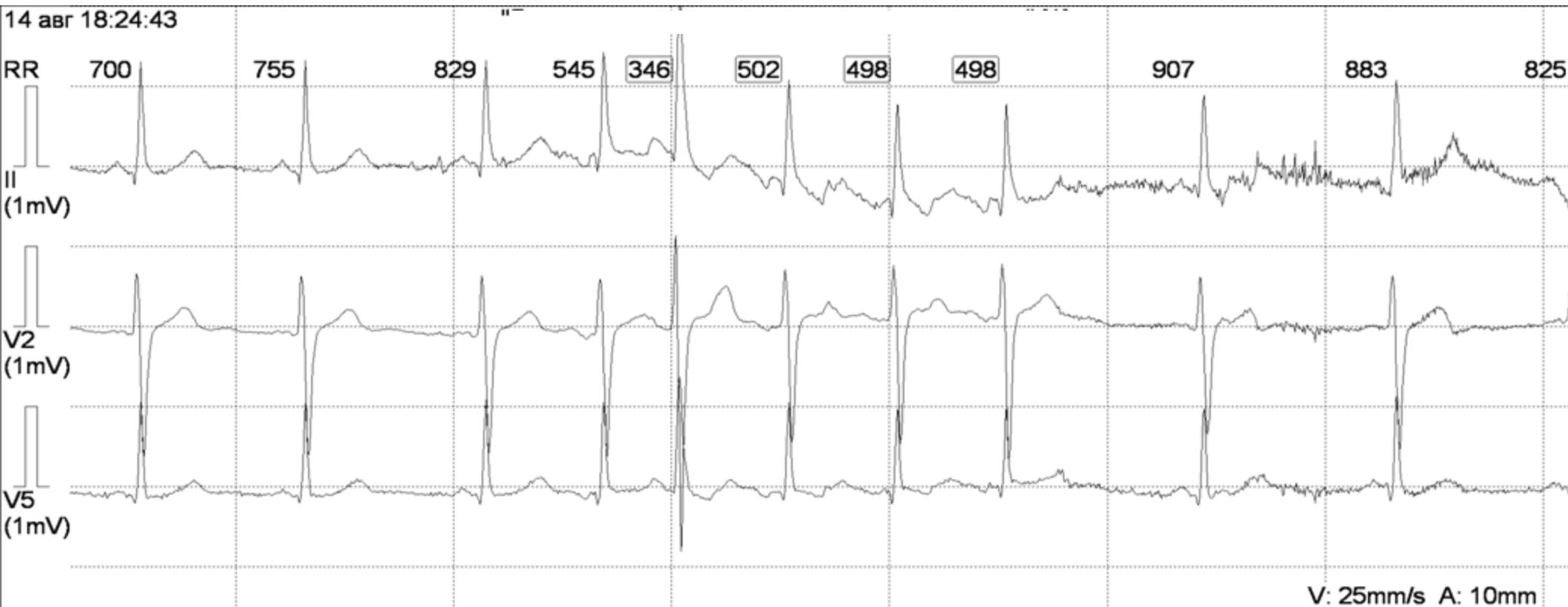

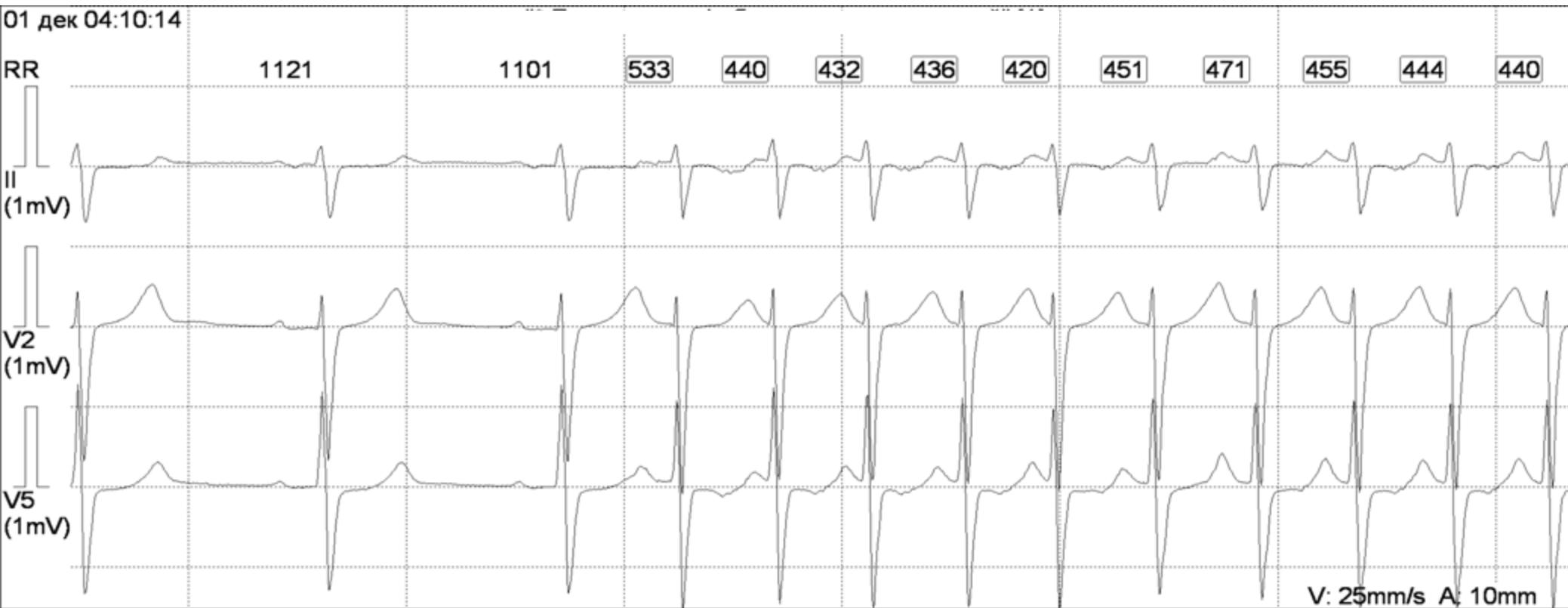

13

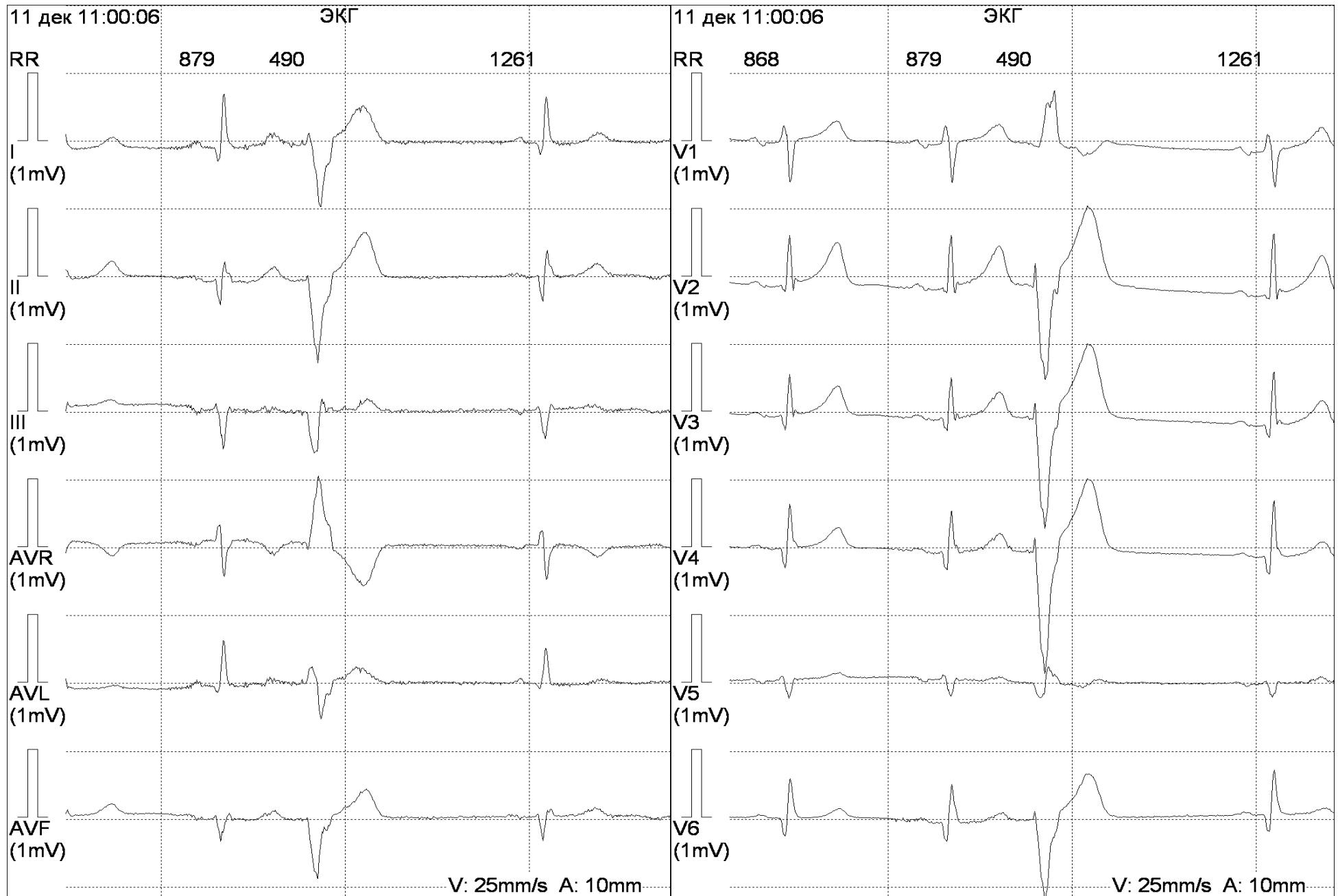

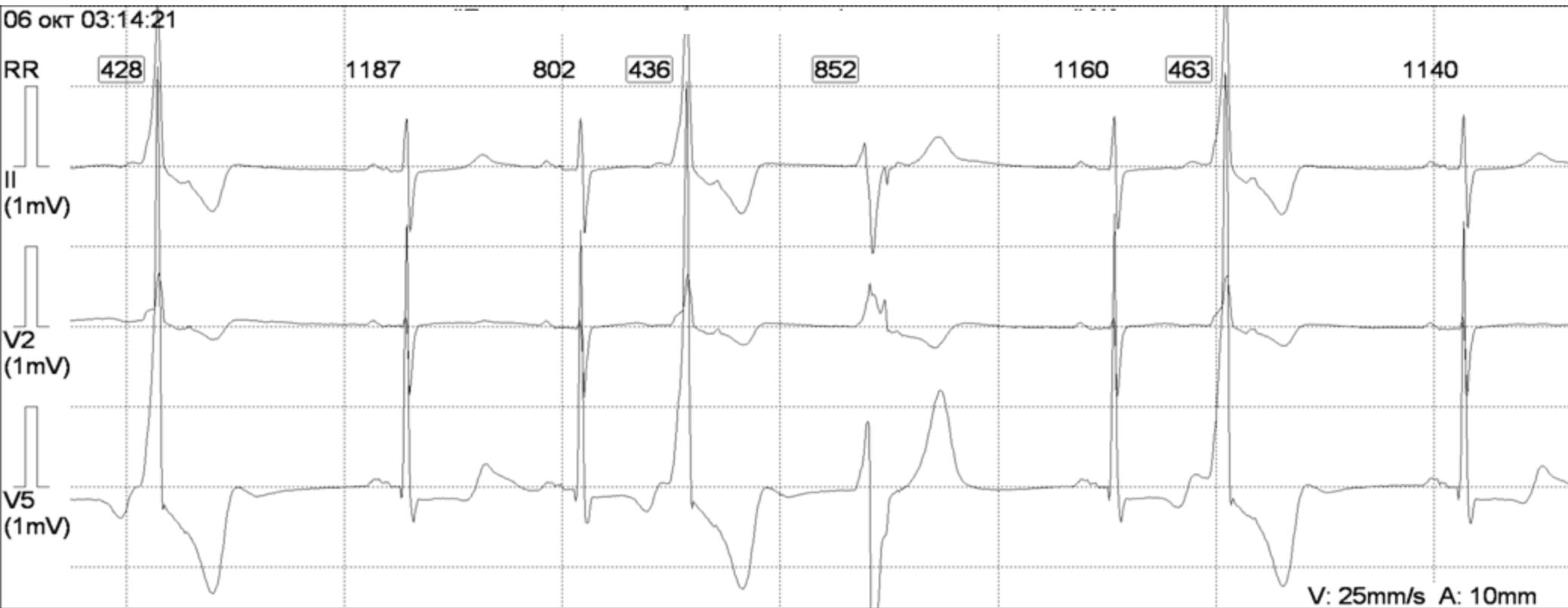

15

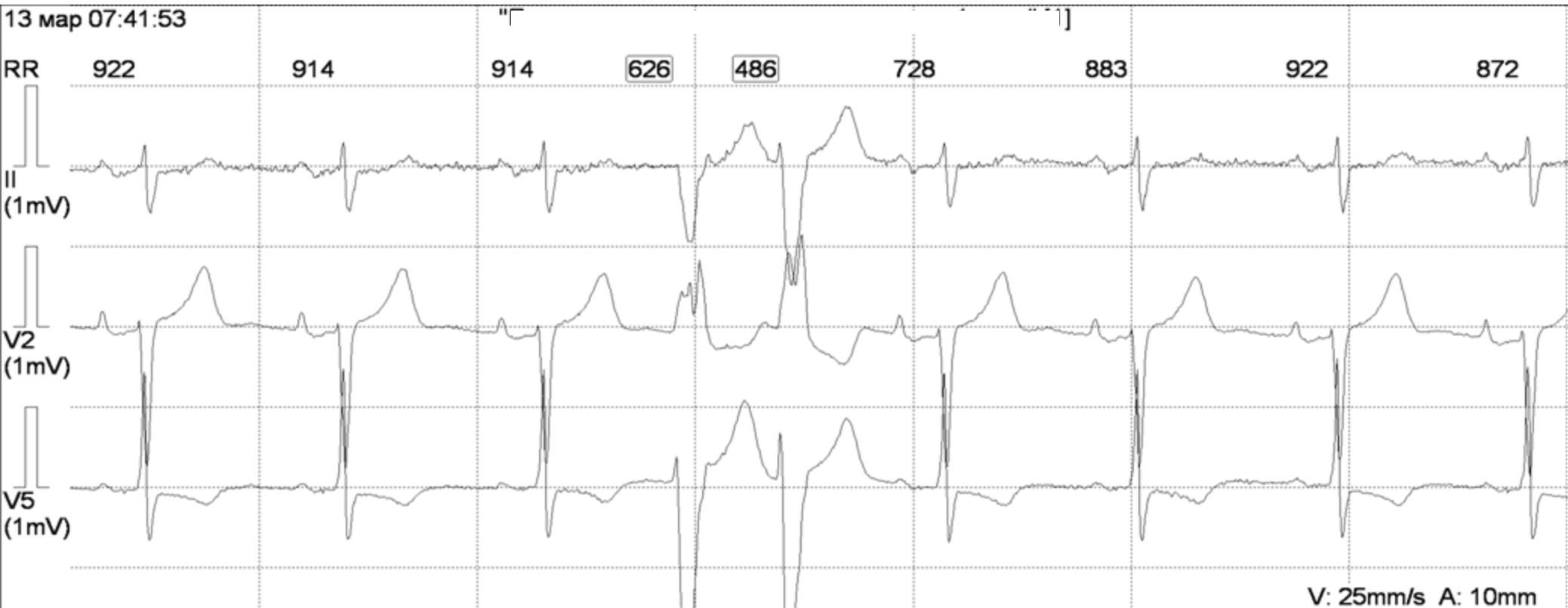

16



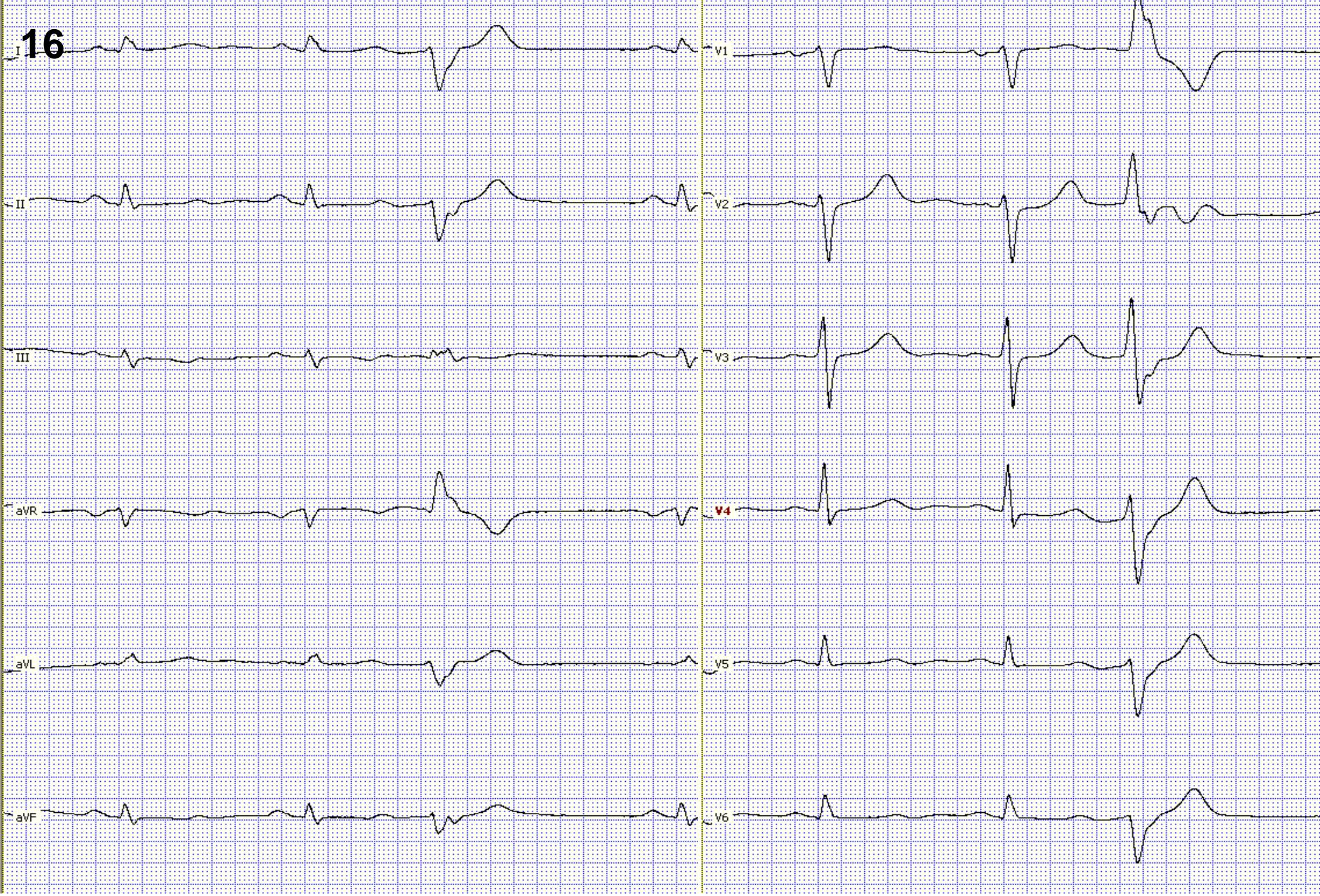

17

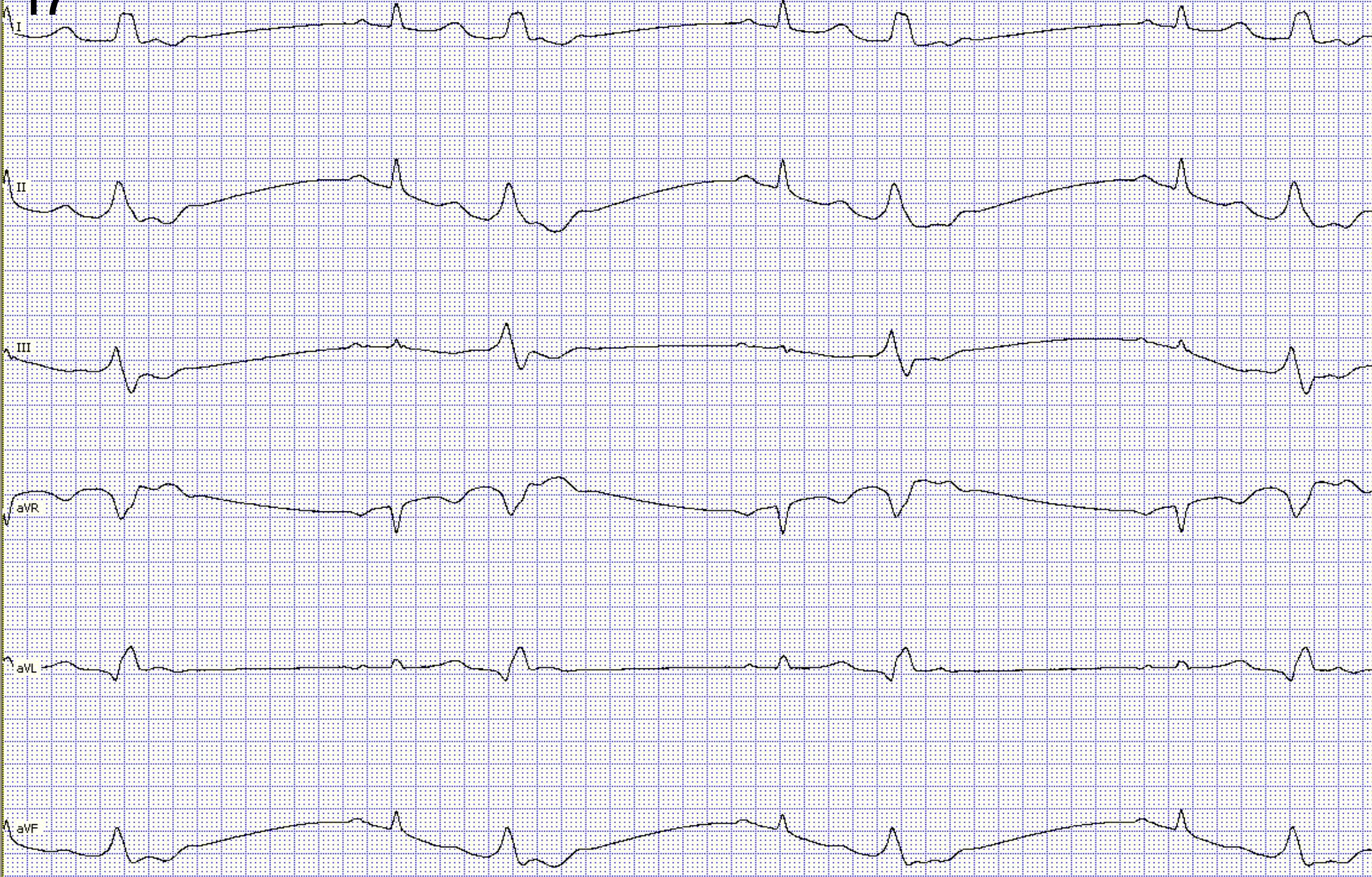

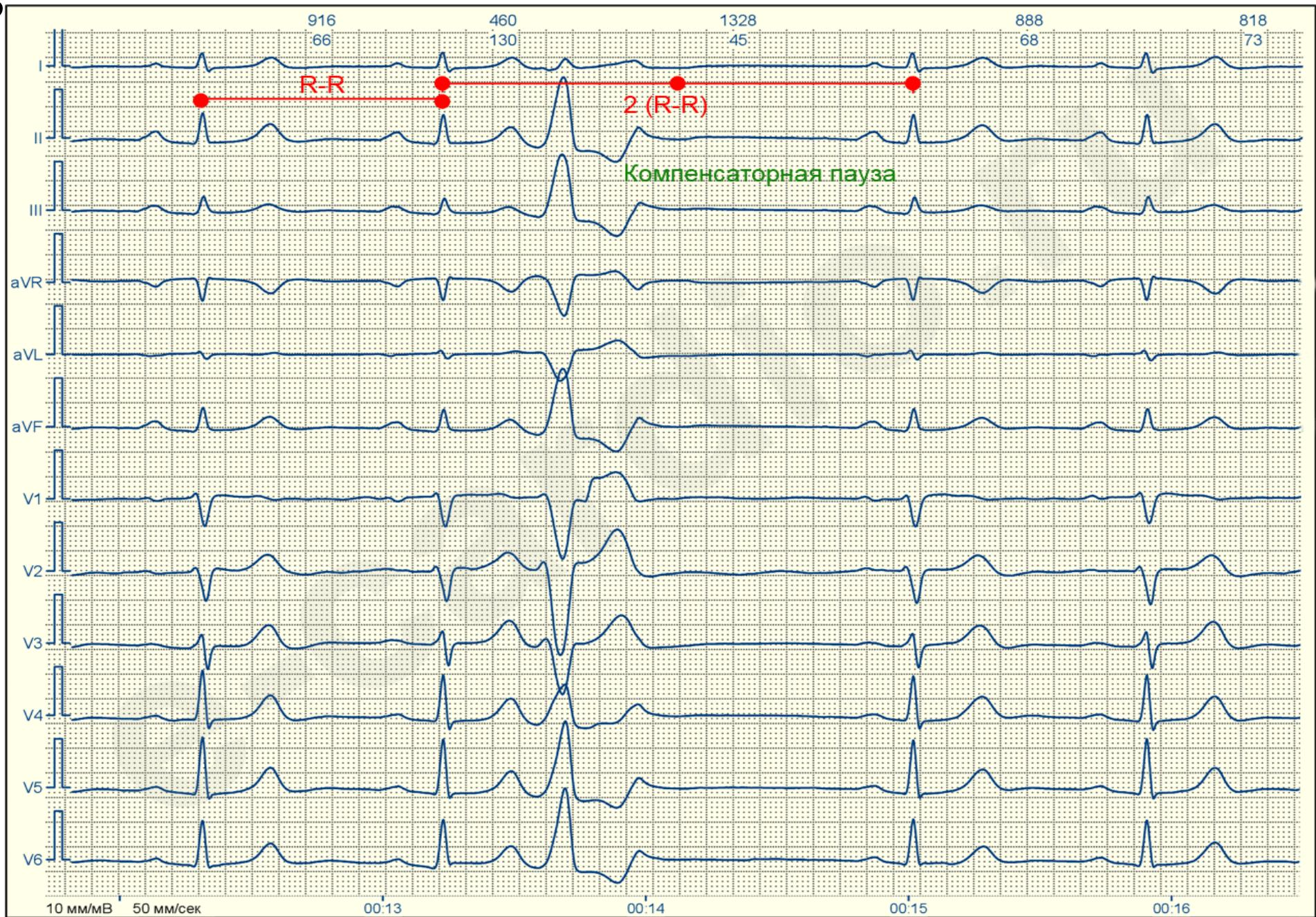

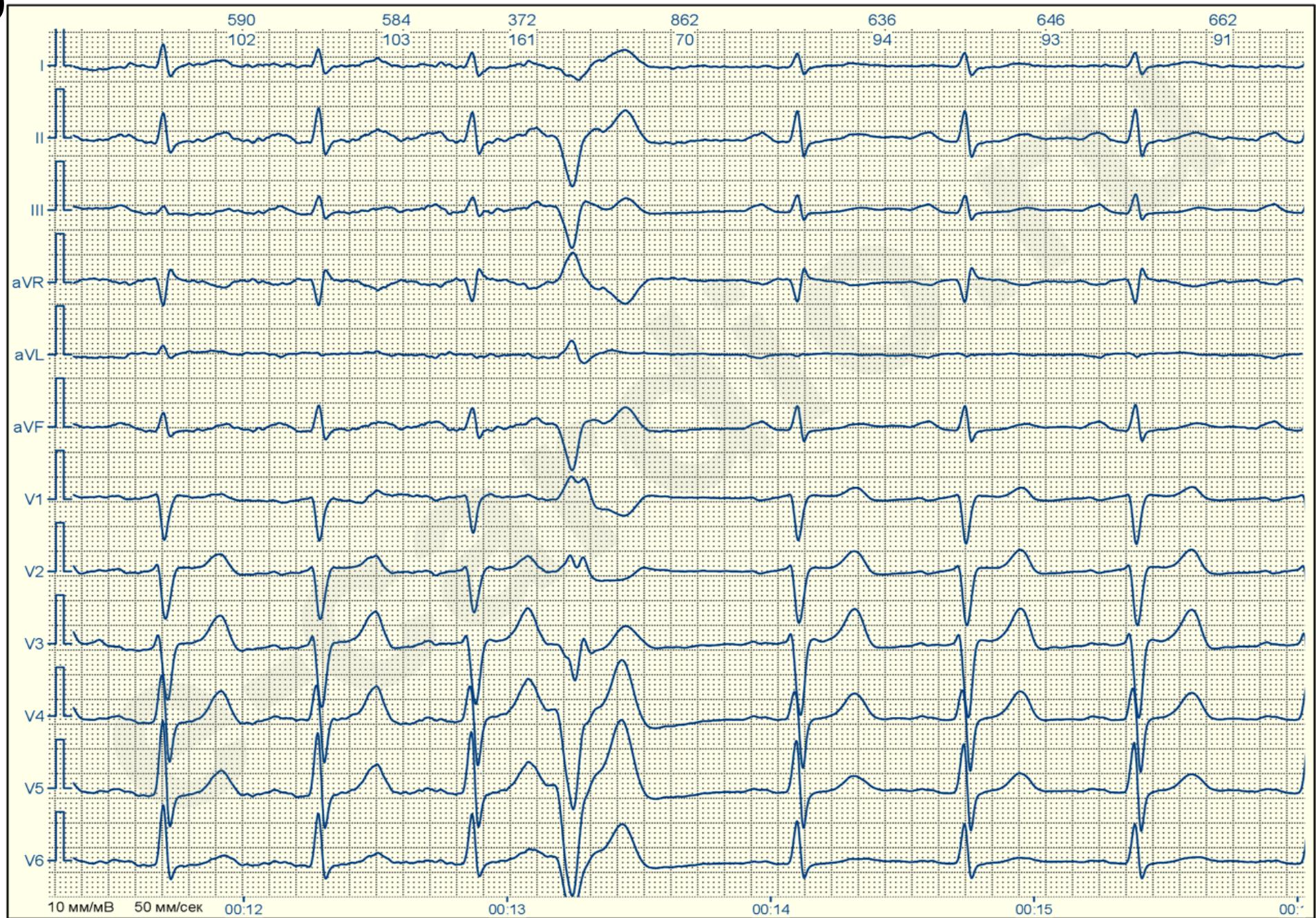

20







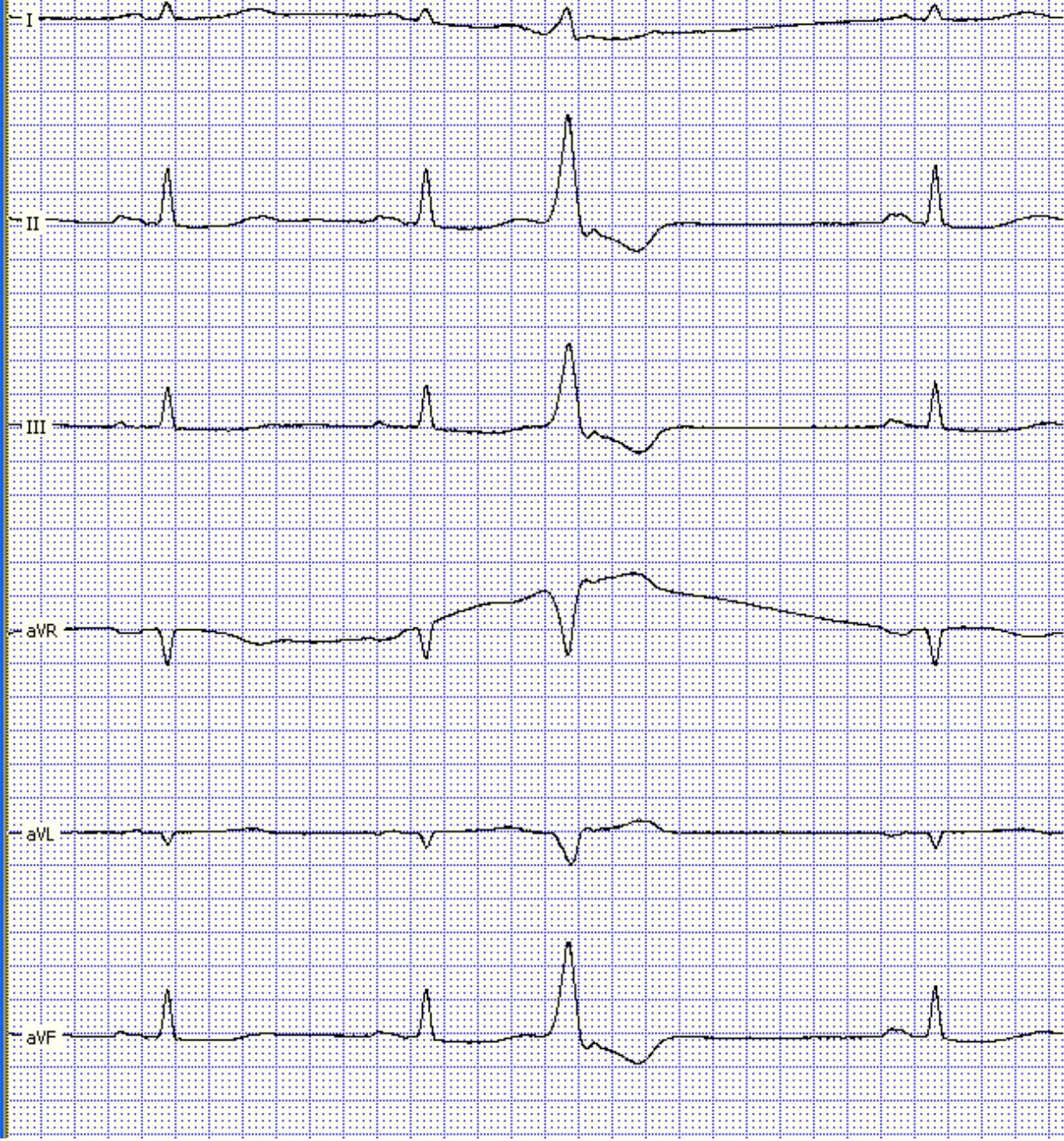

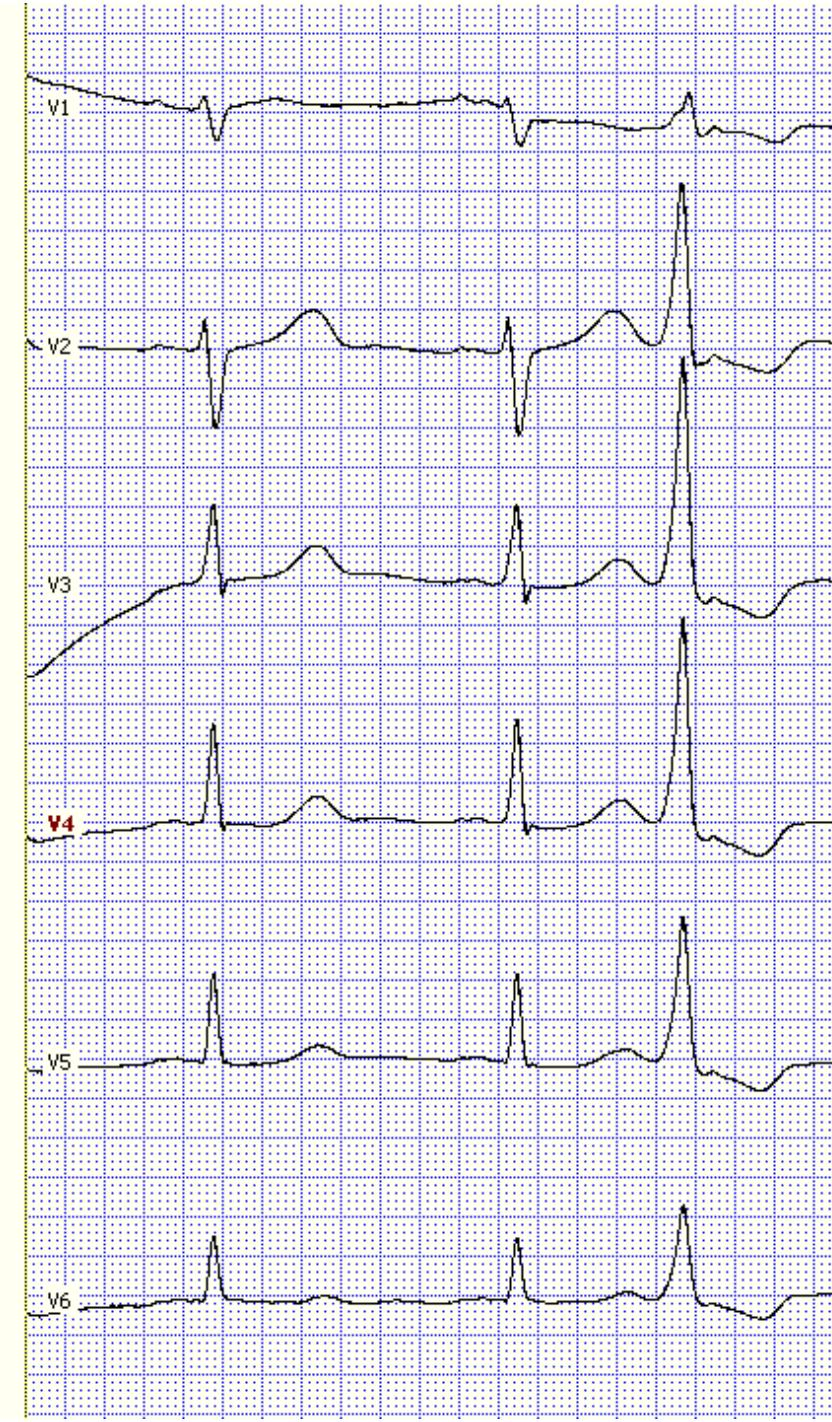

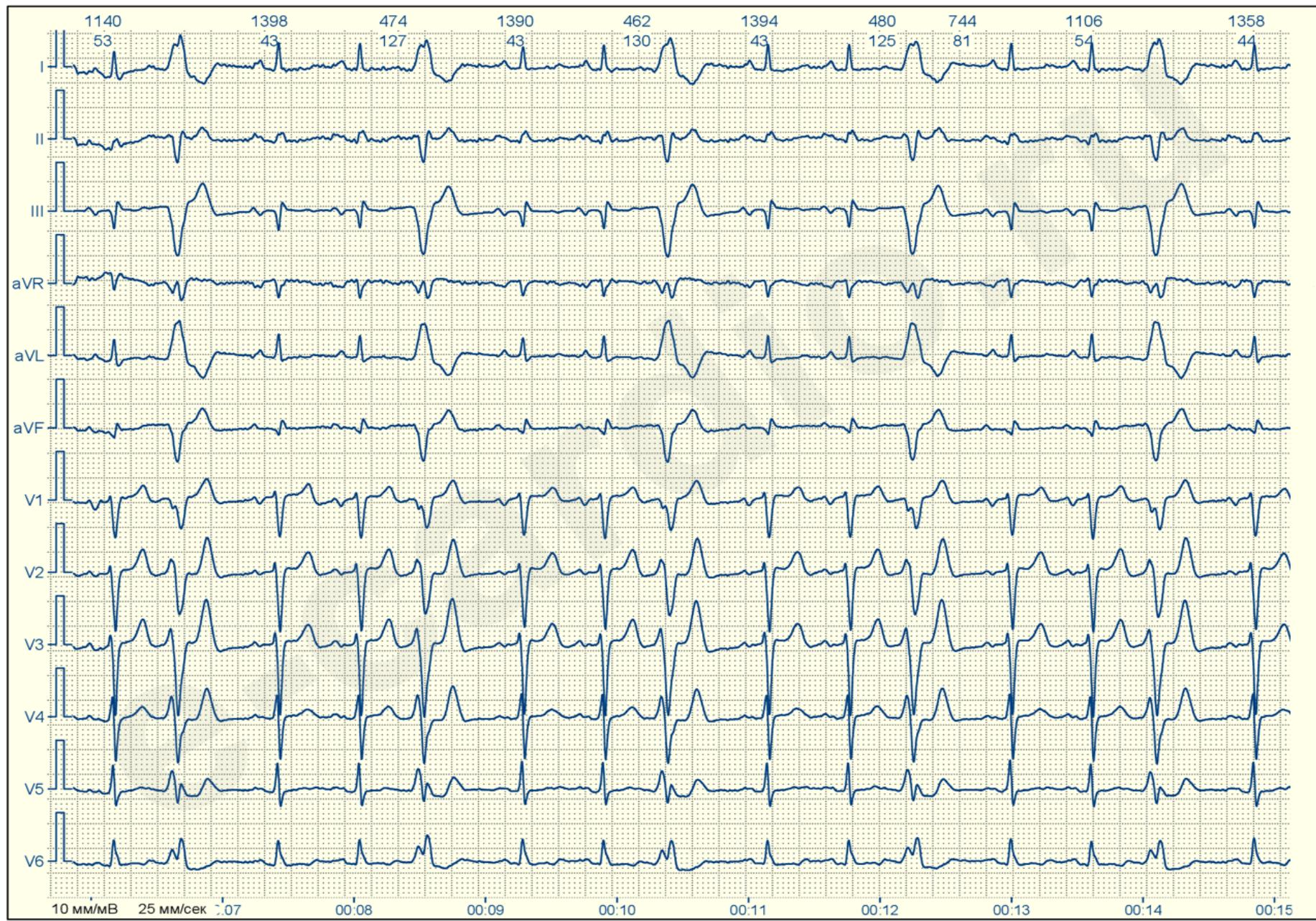

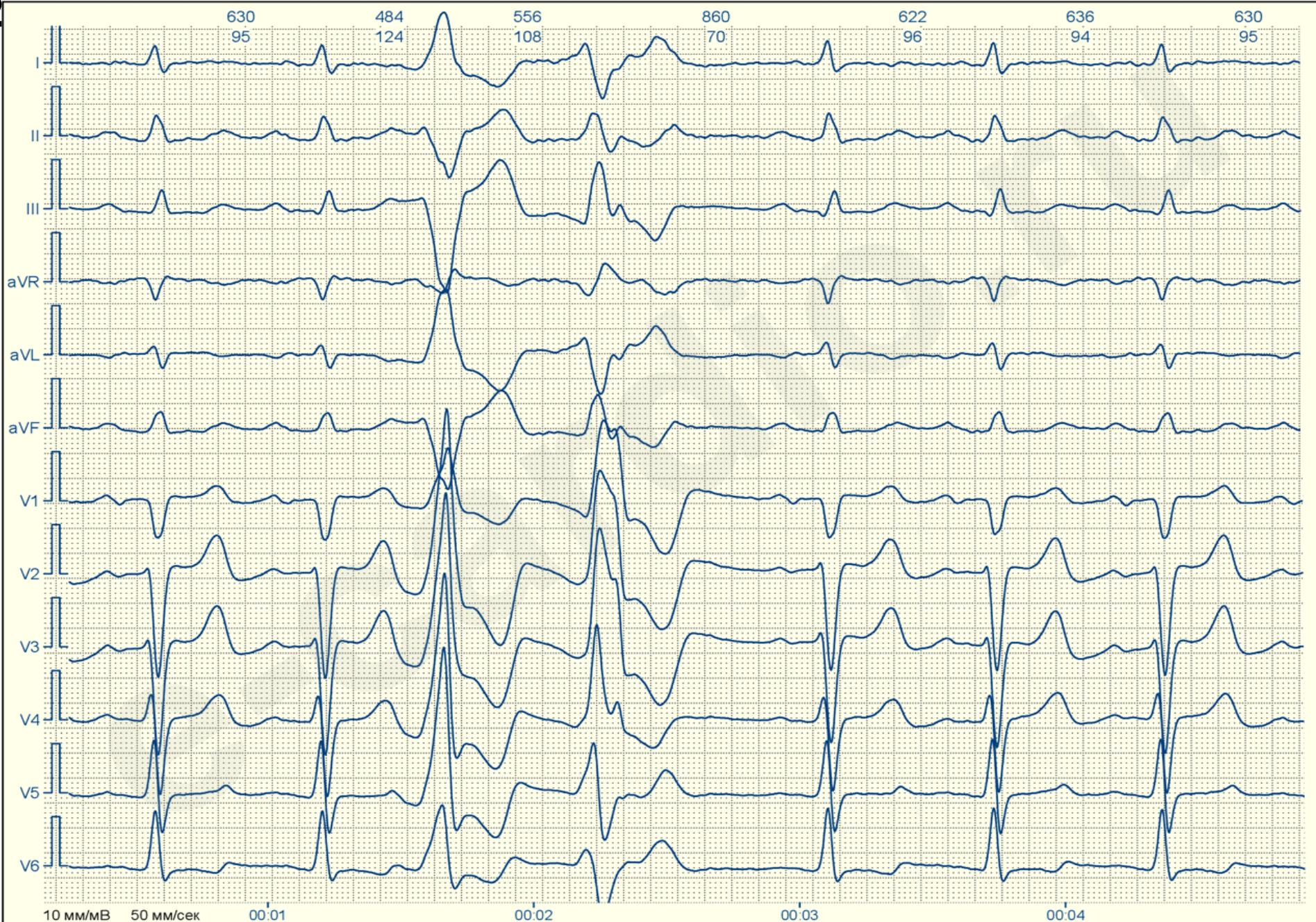

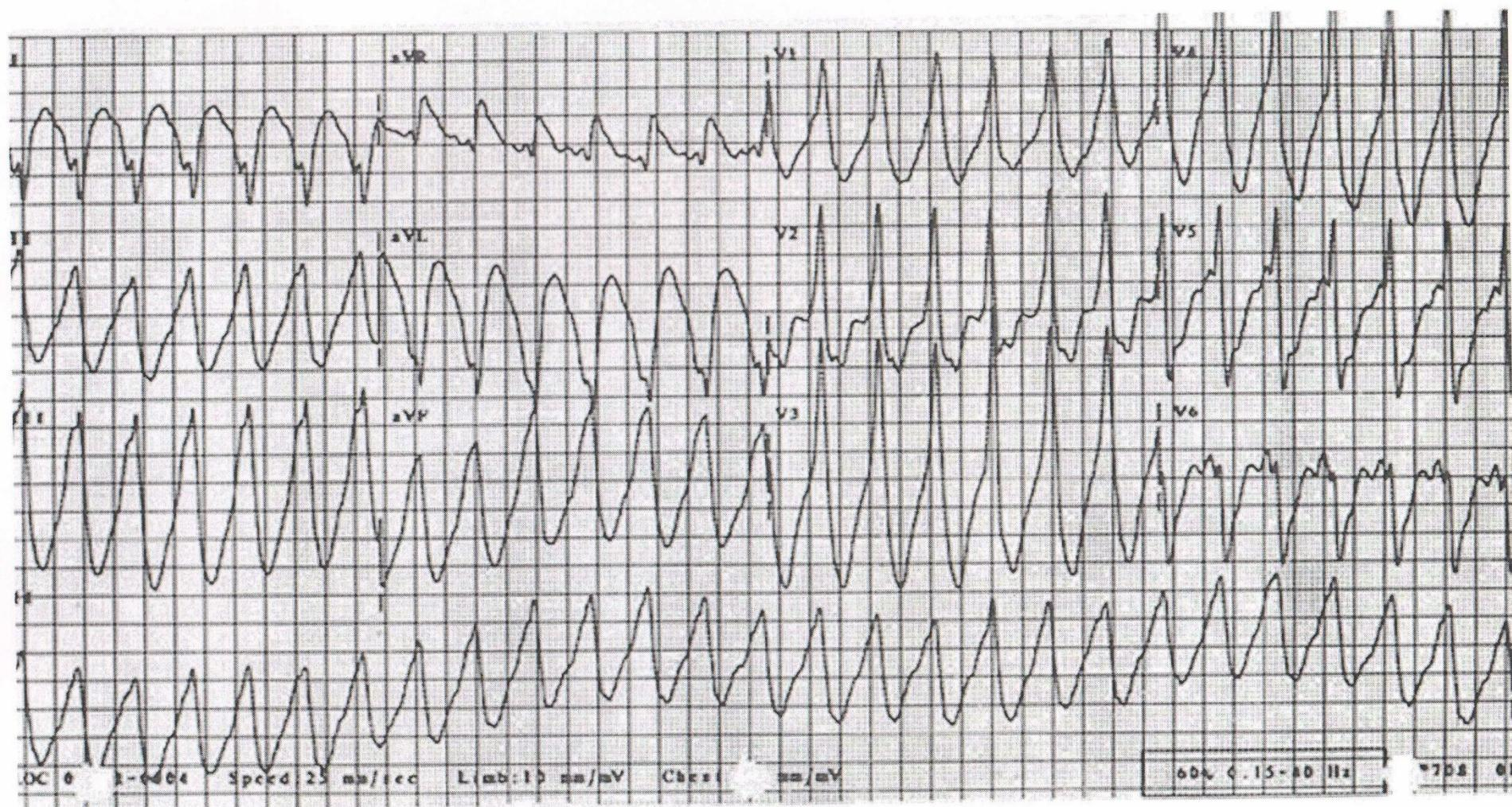

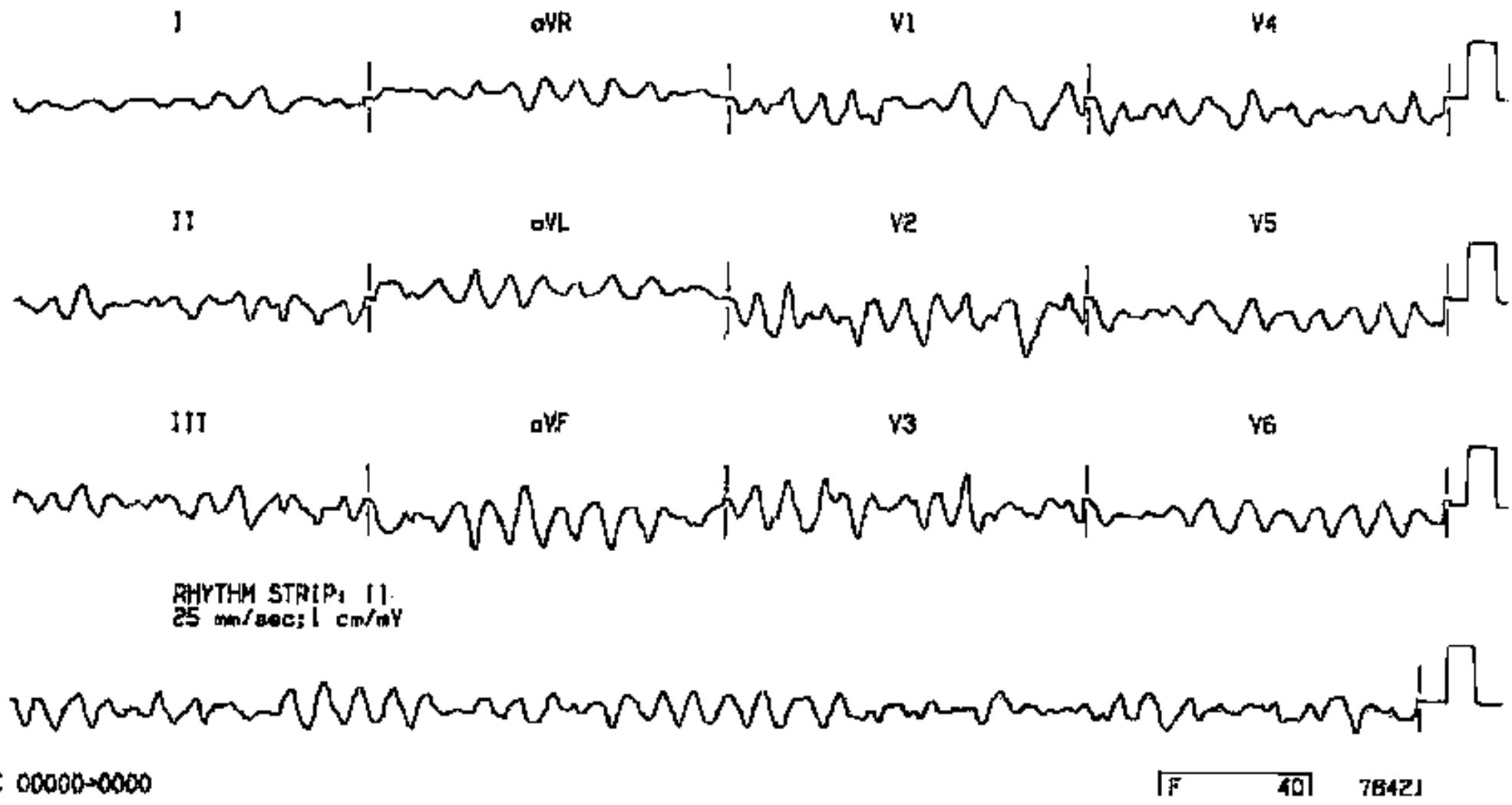

Courtesy of Jason E. Roediger, CCT, CRAT



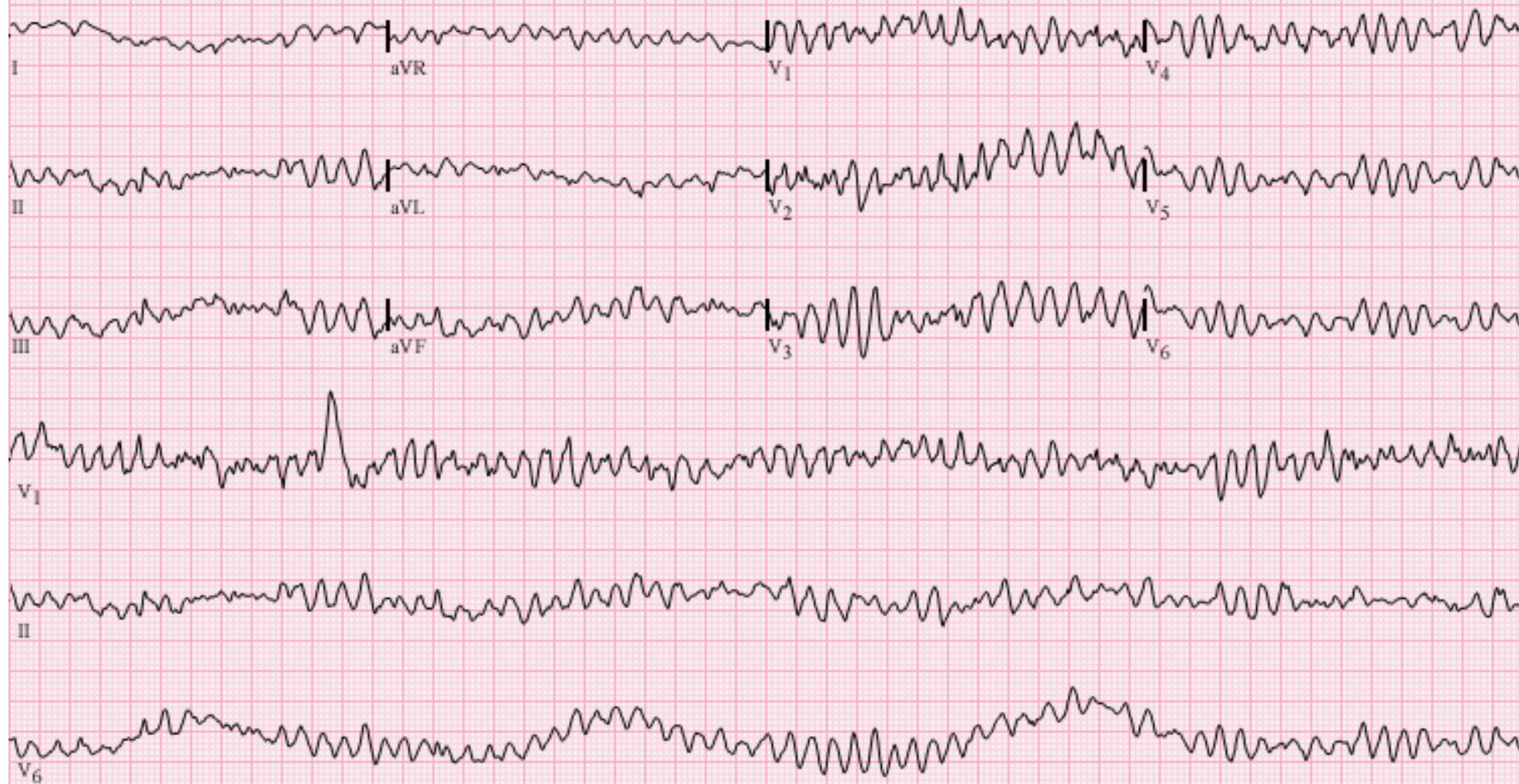

26



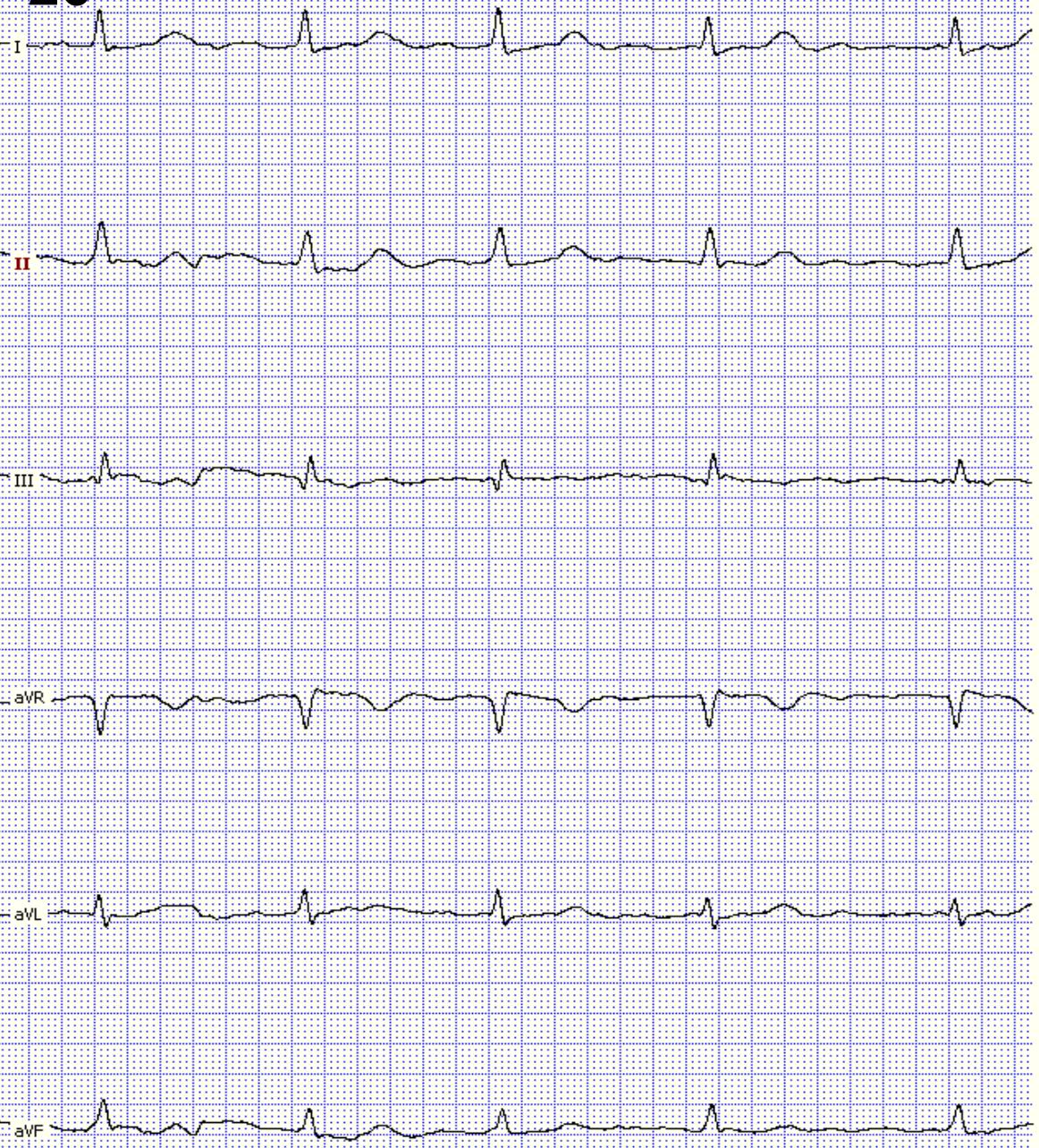

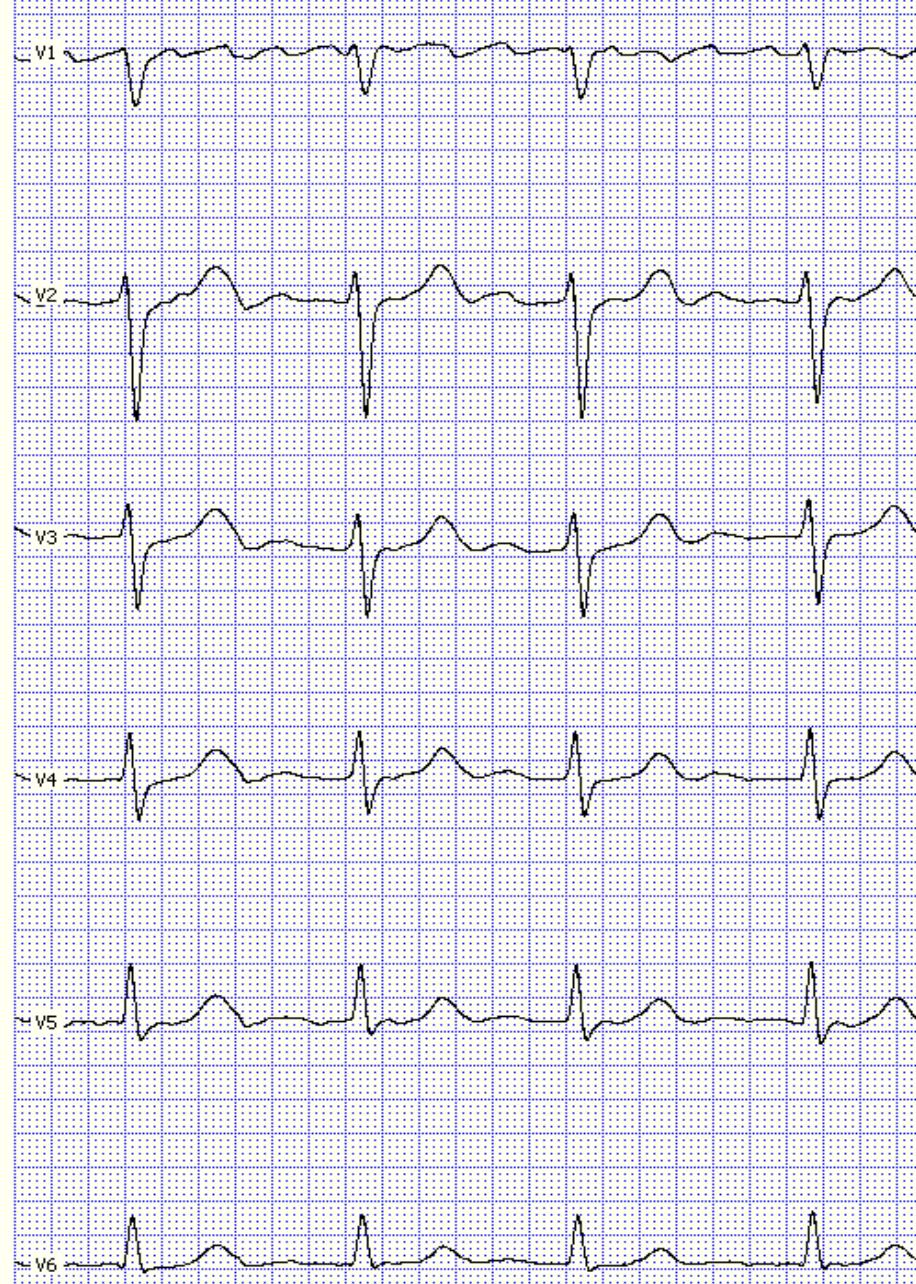

27





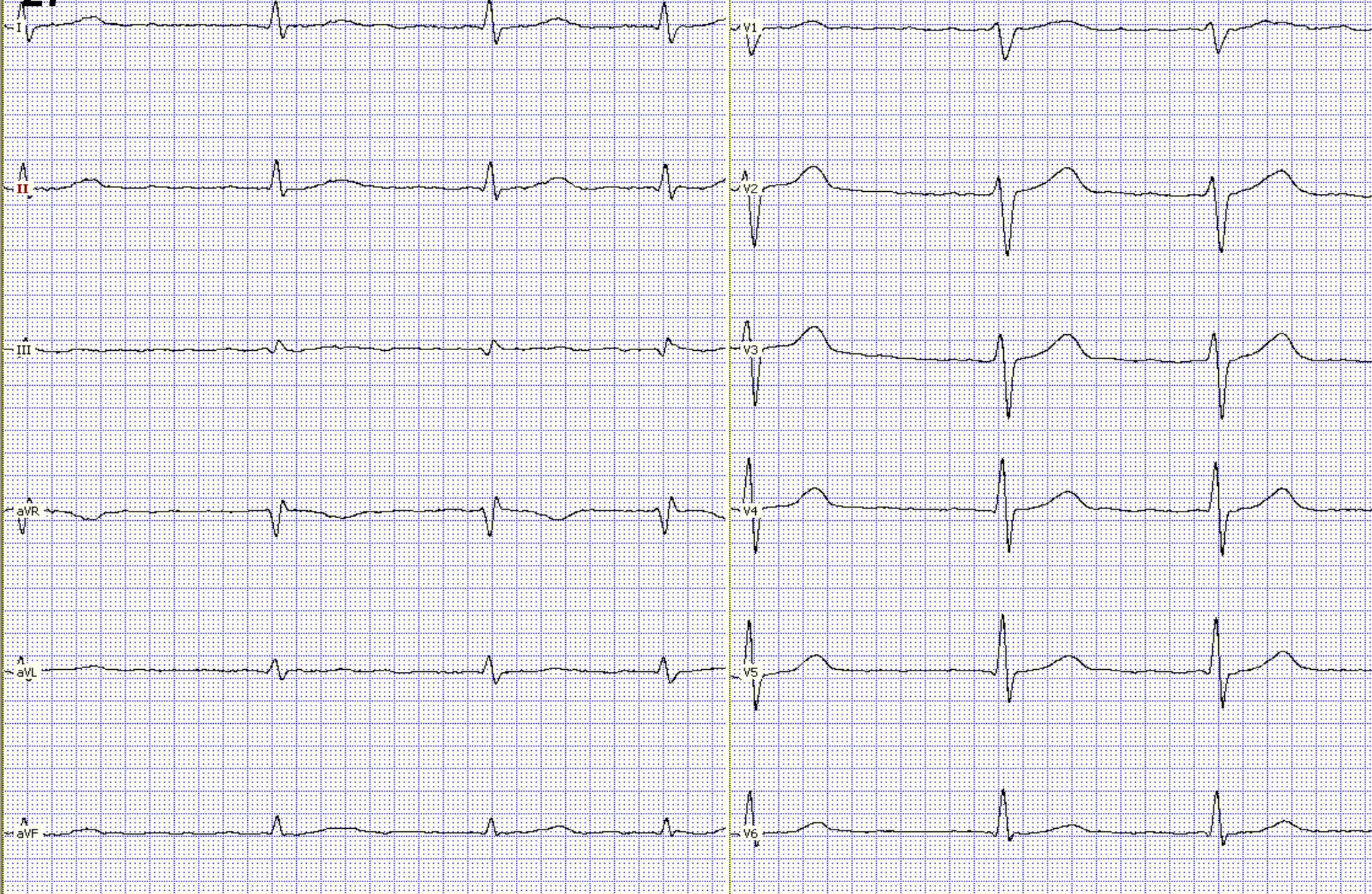

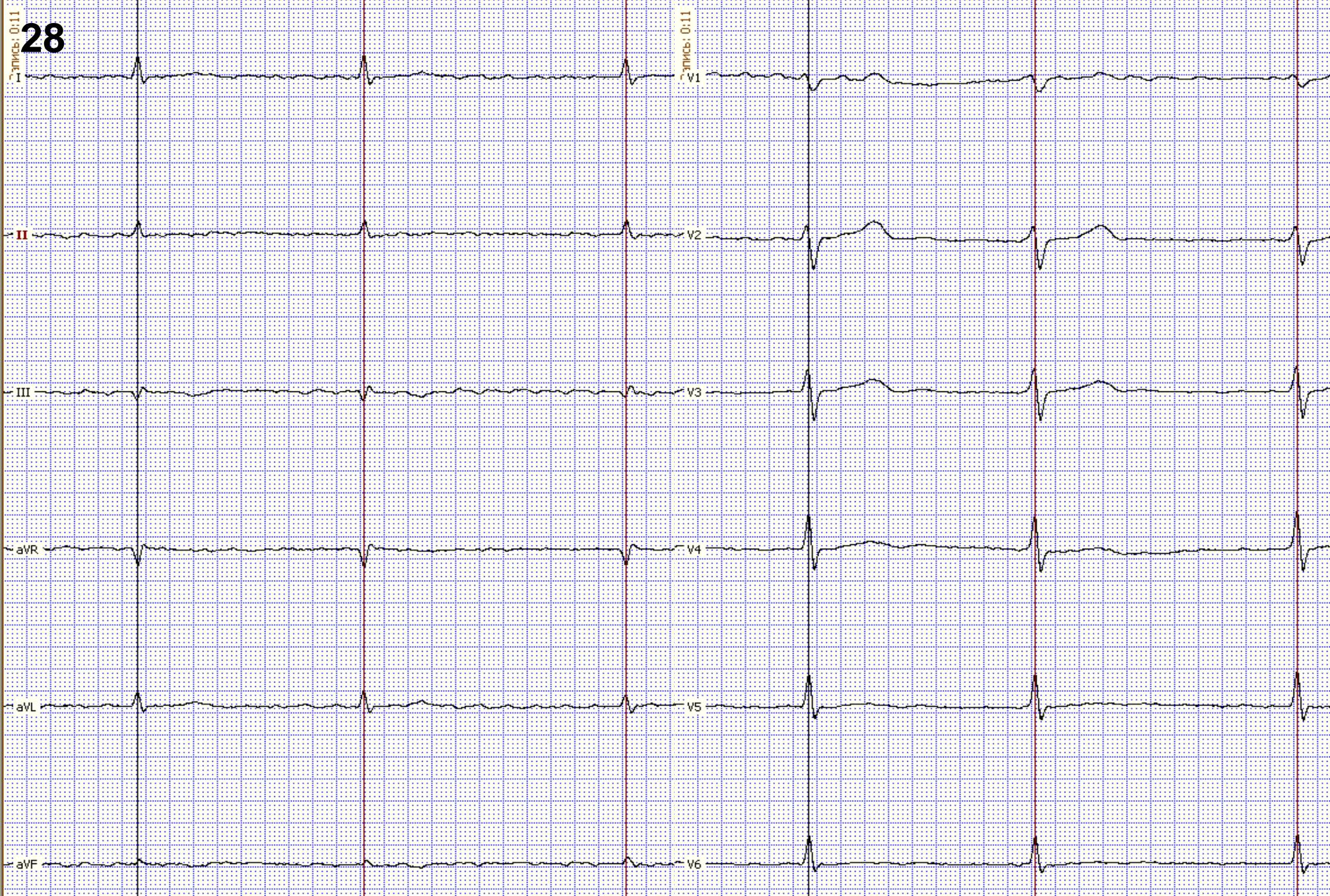

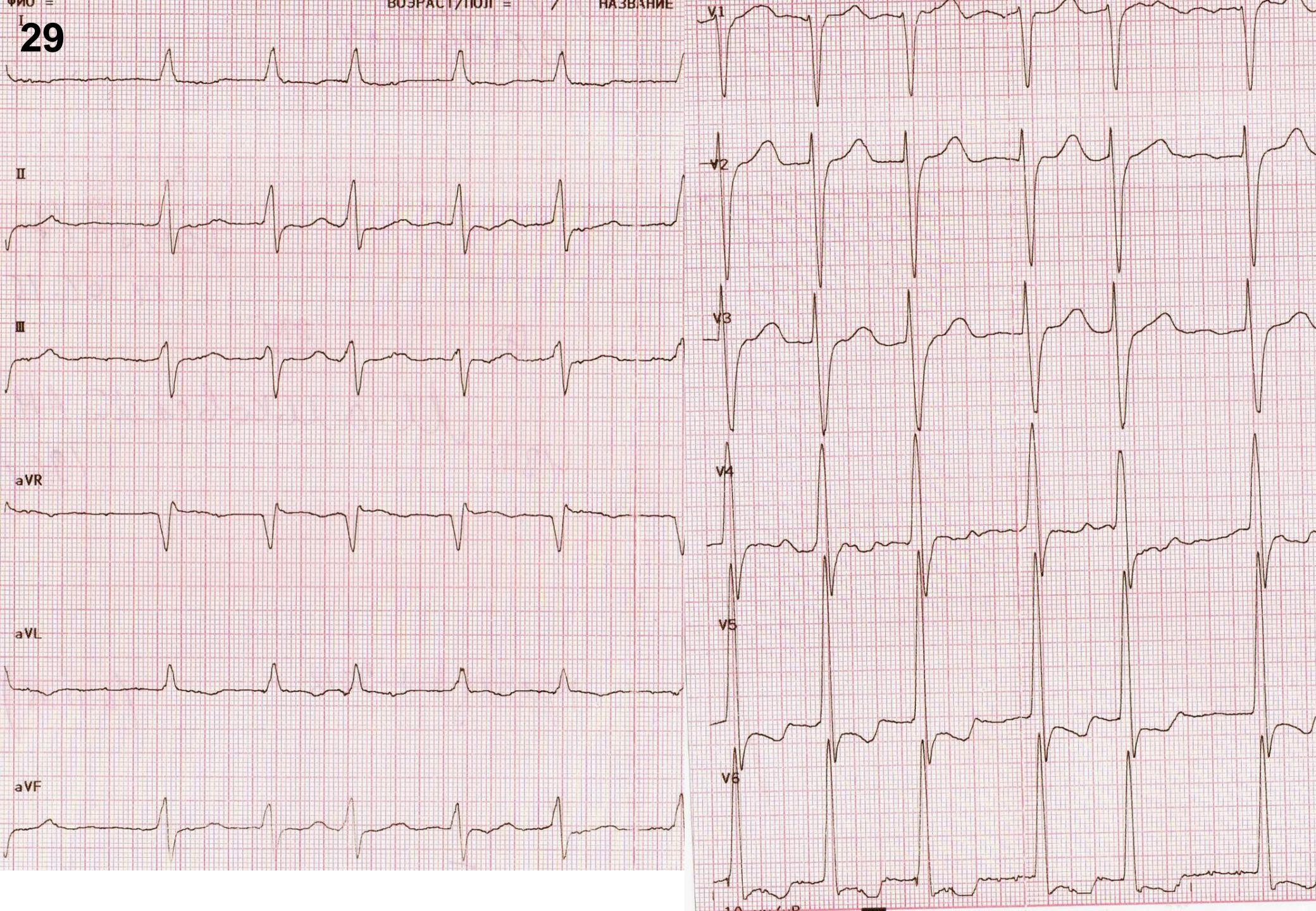

30



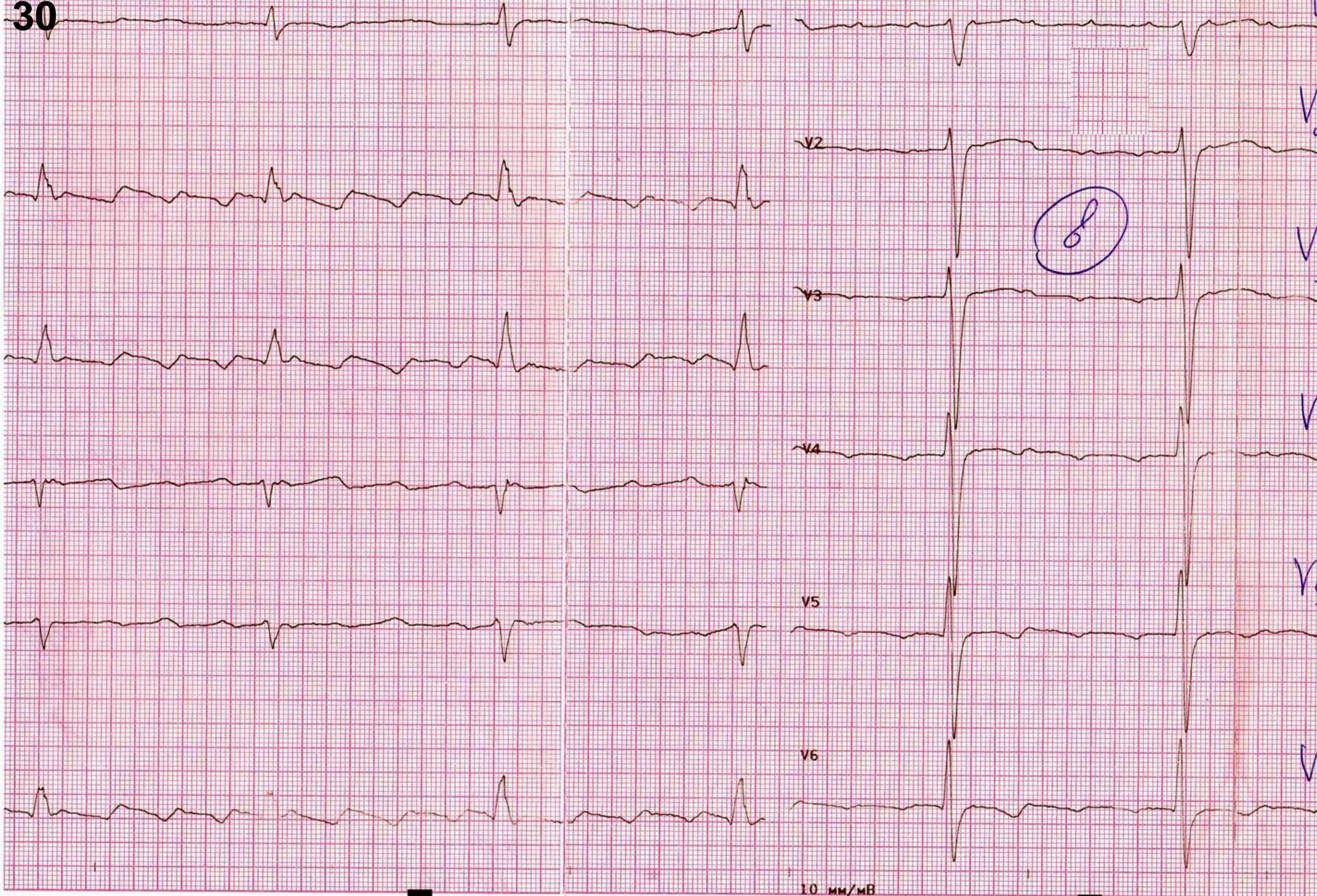

10 MM/MB

31

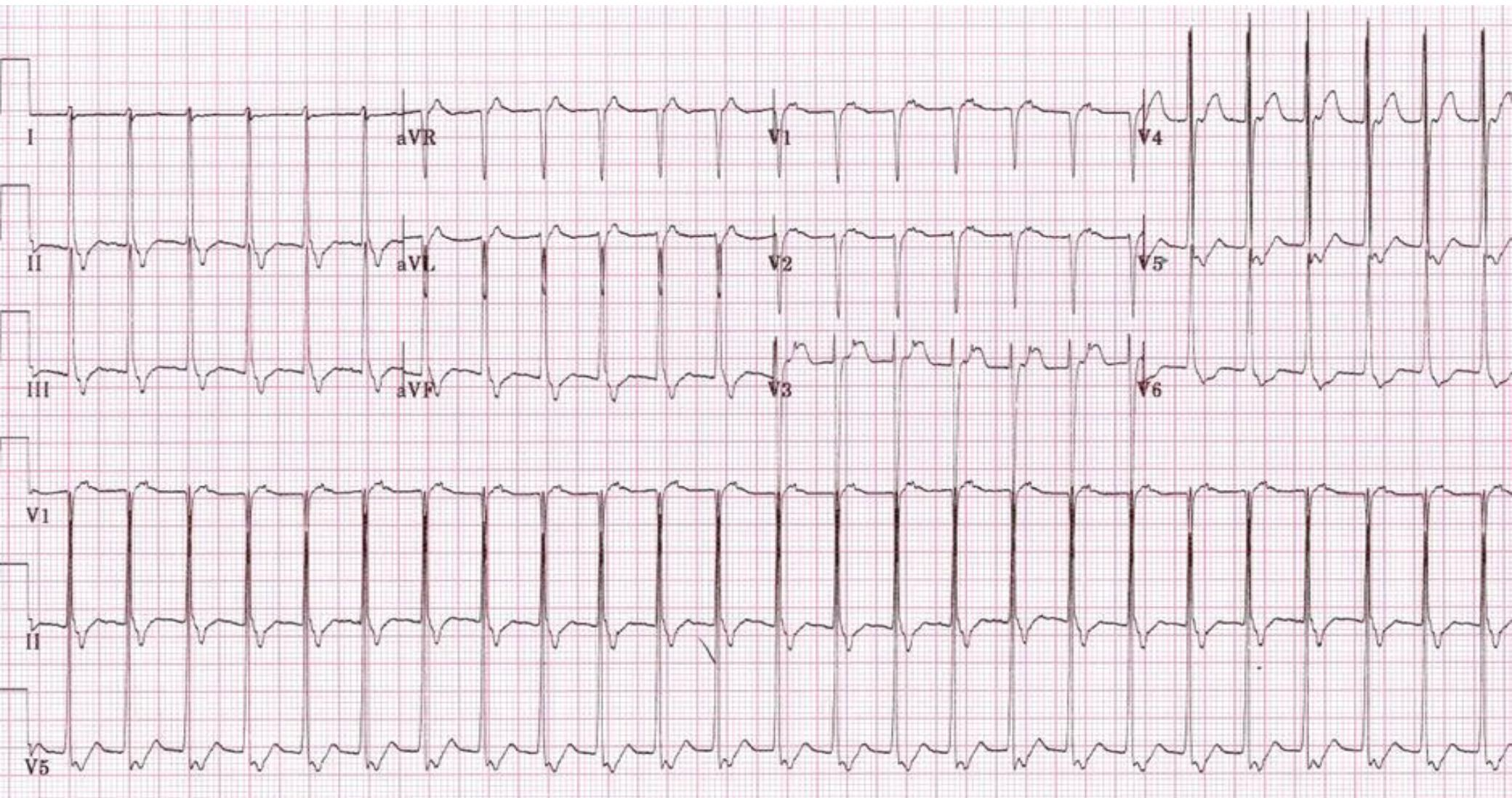

25 MM/C

32

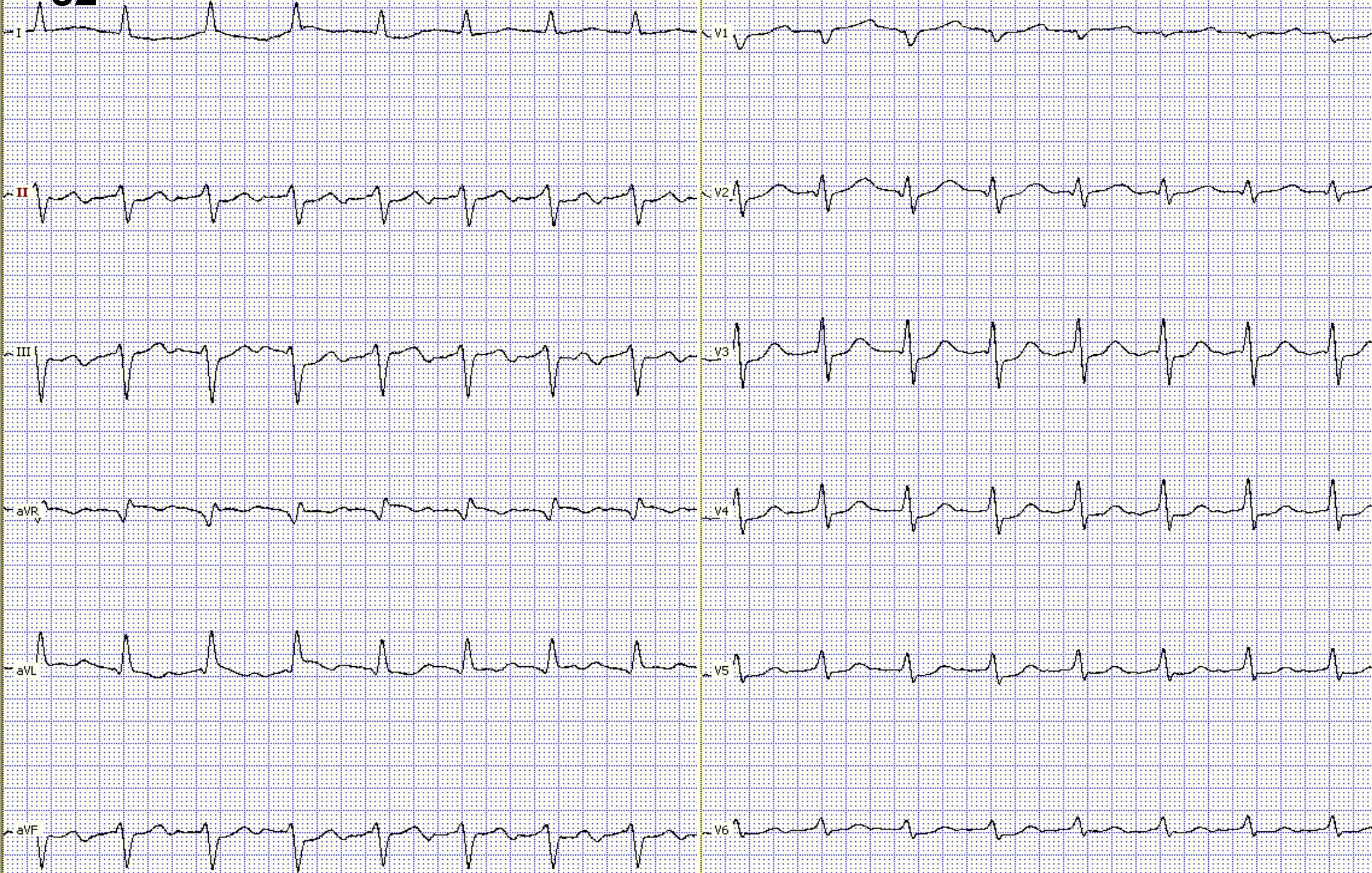

33

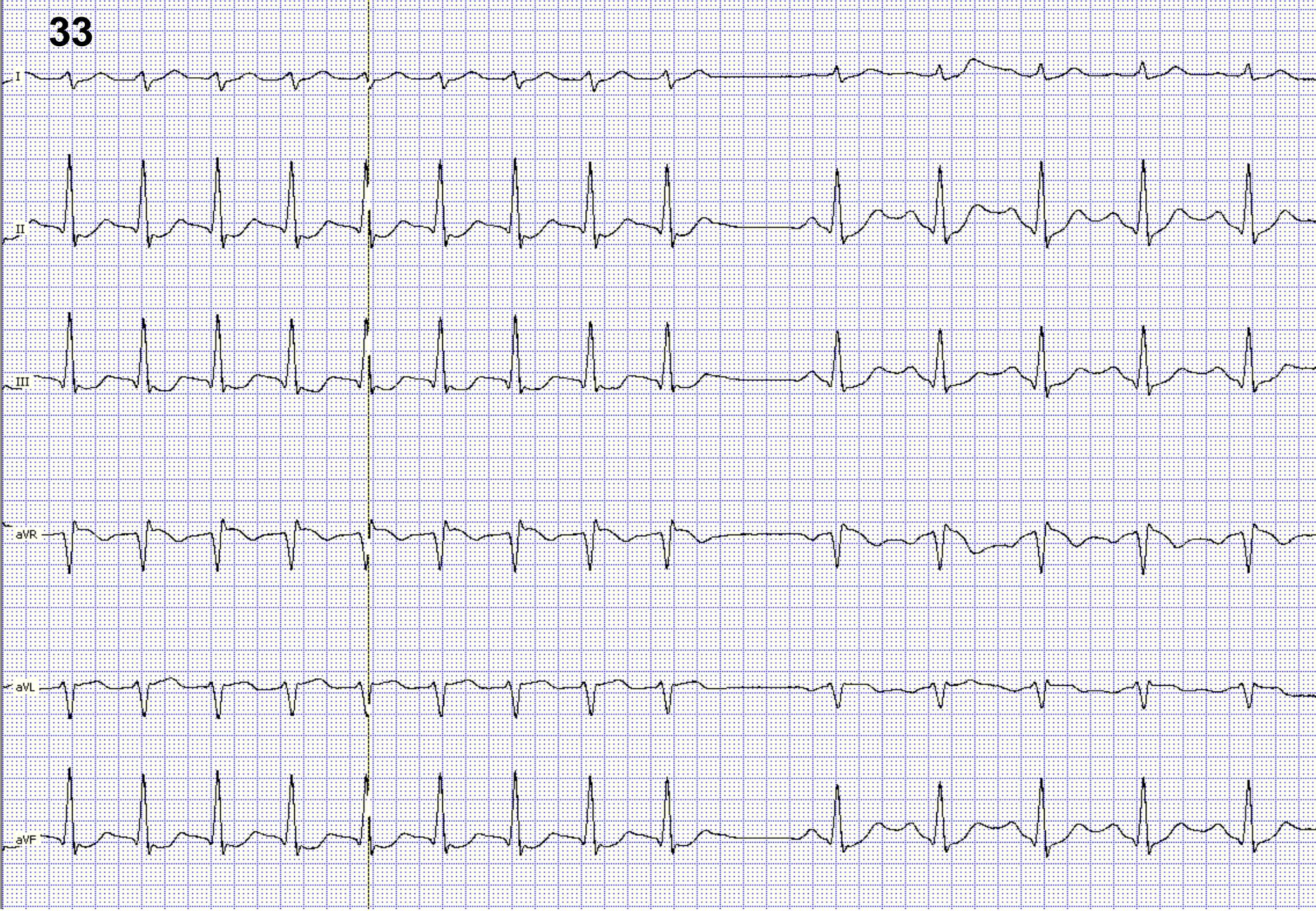

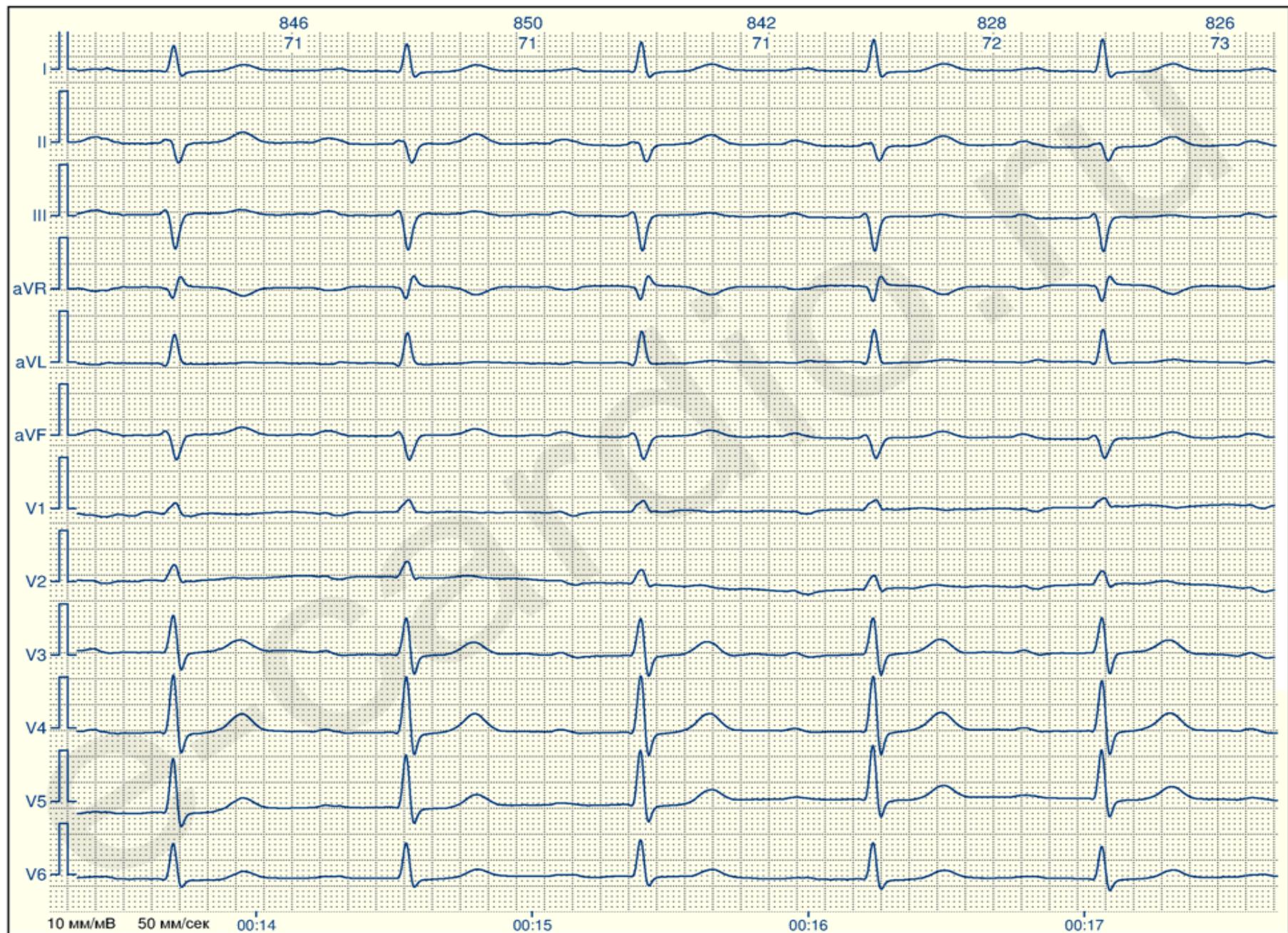

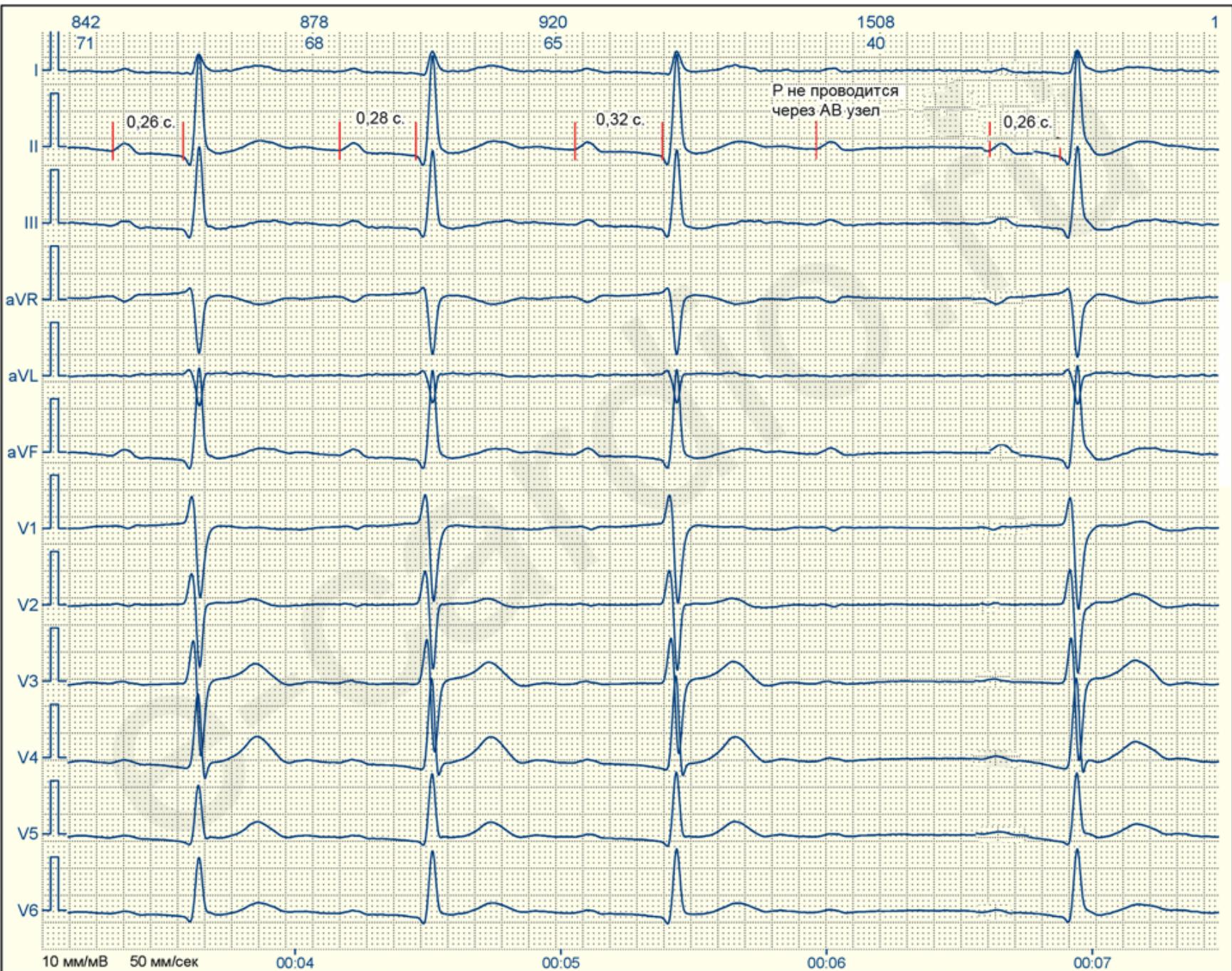

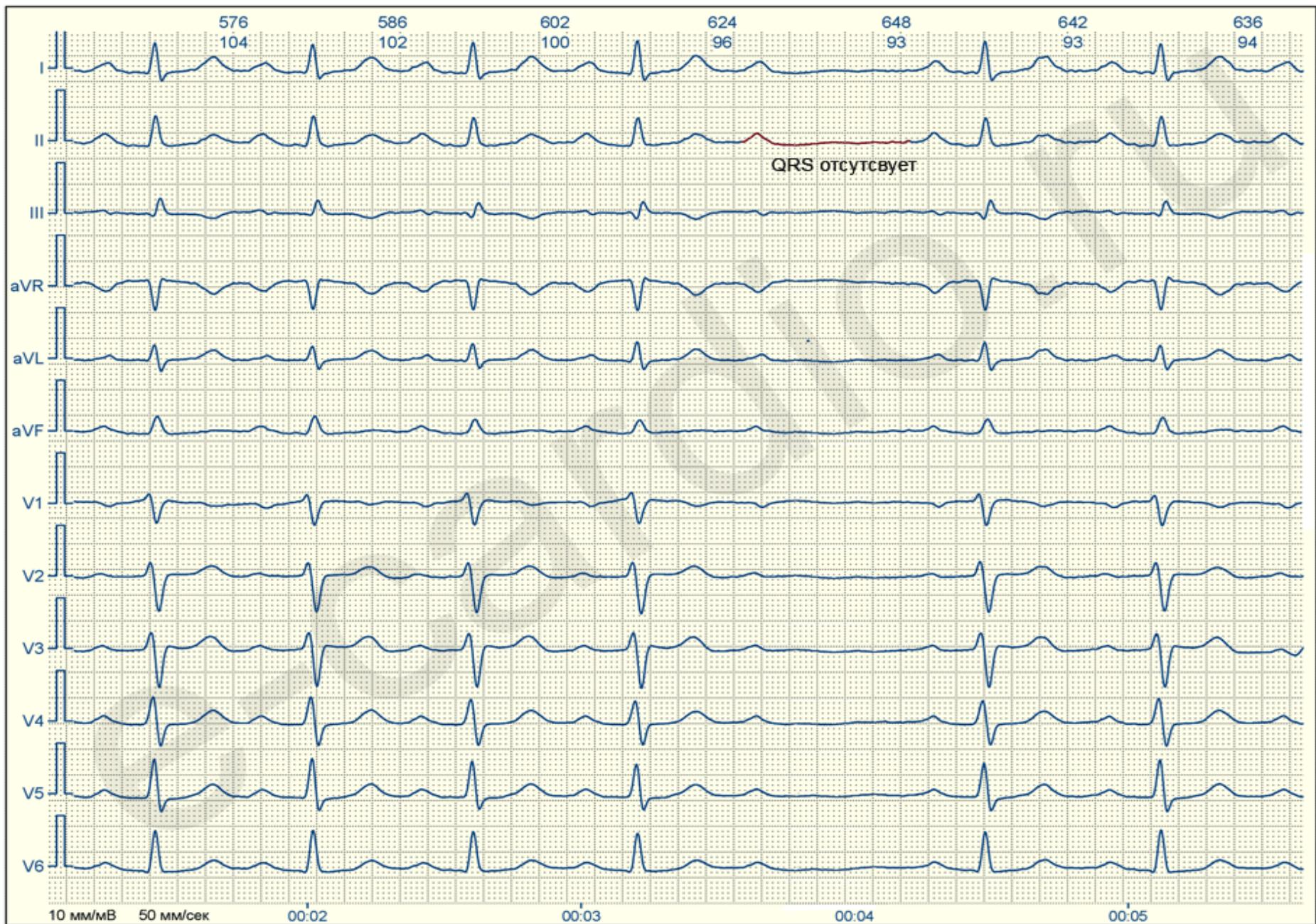

37

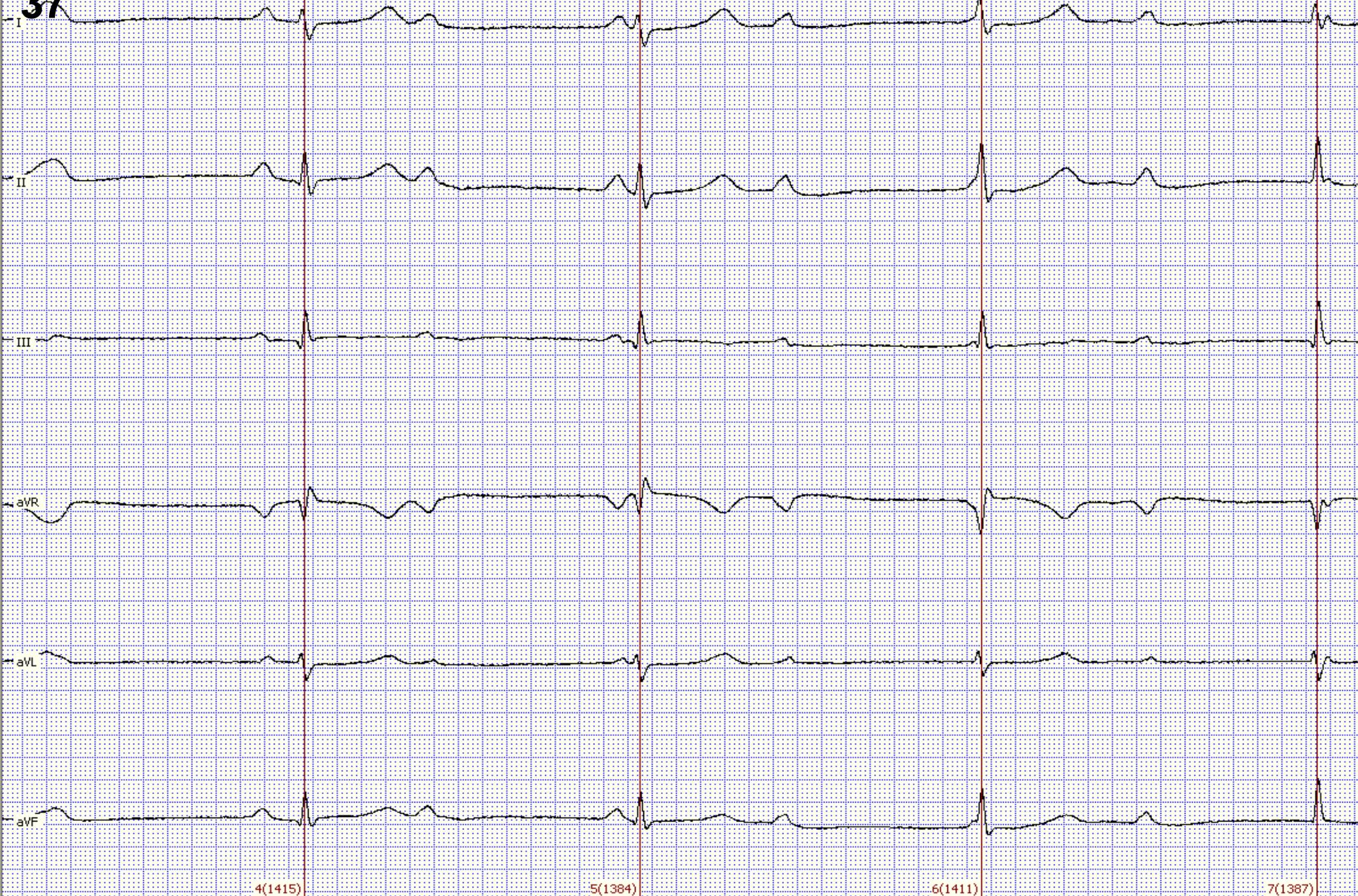

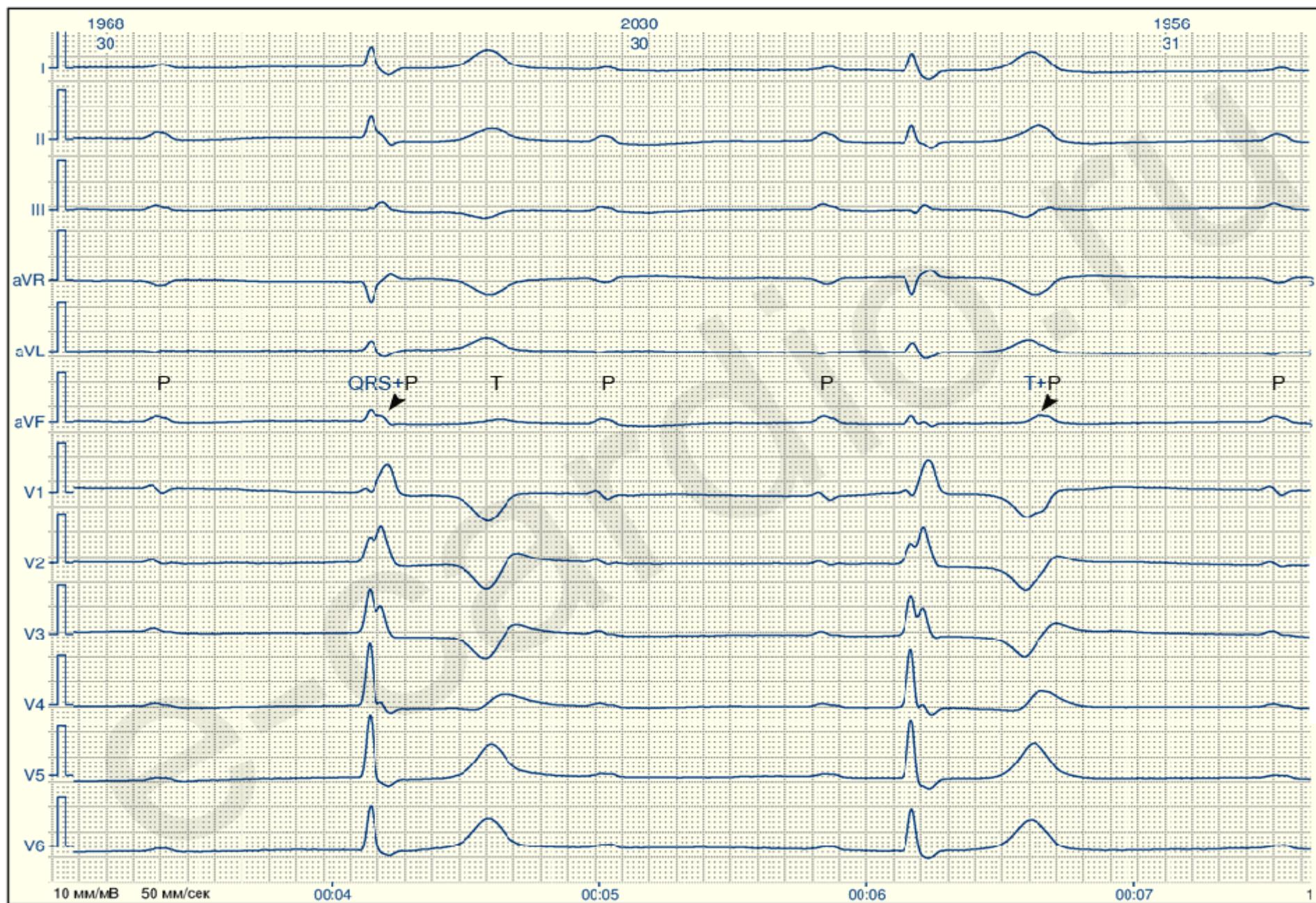

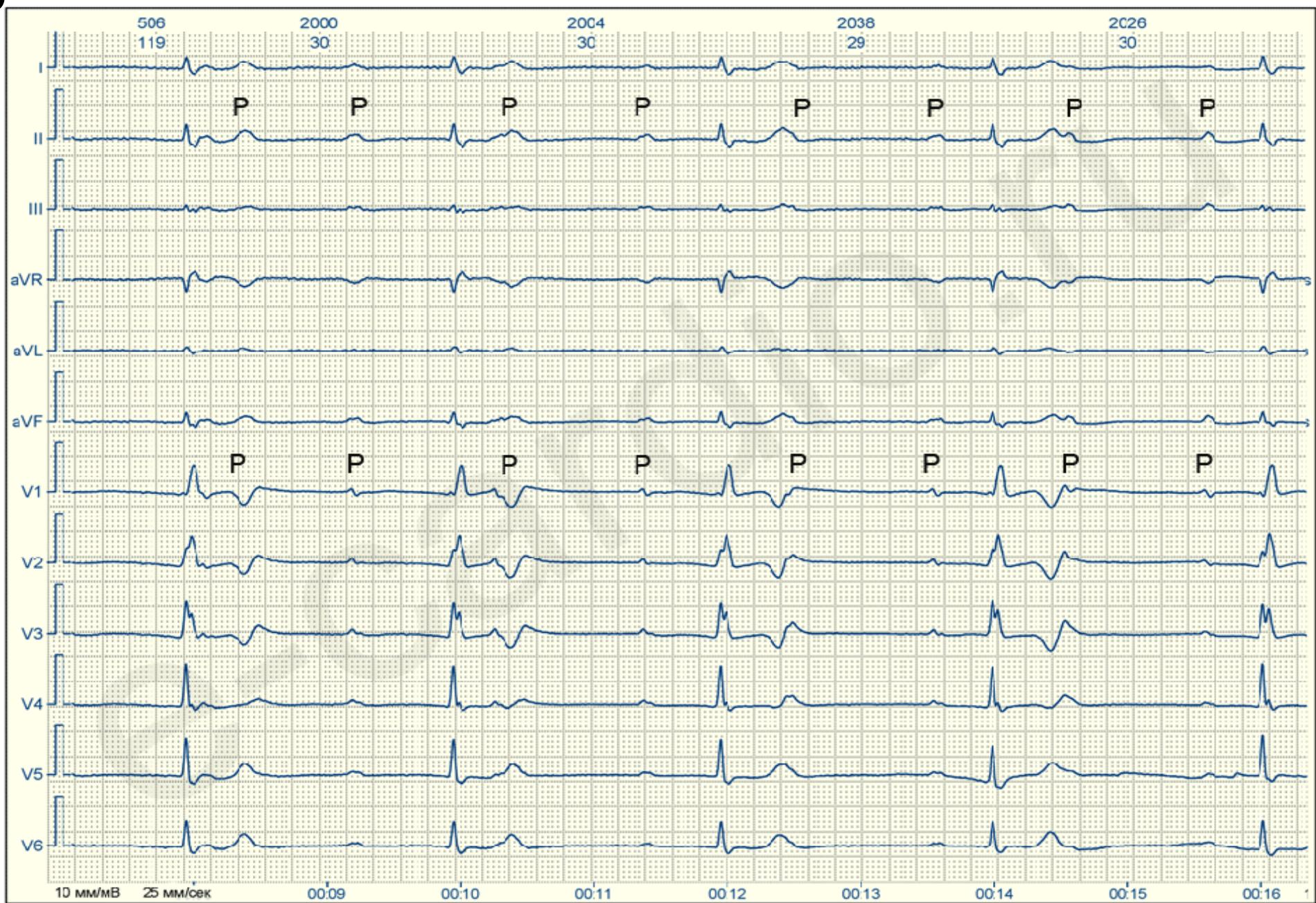

40



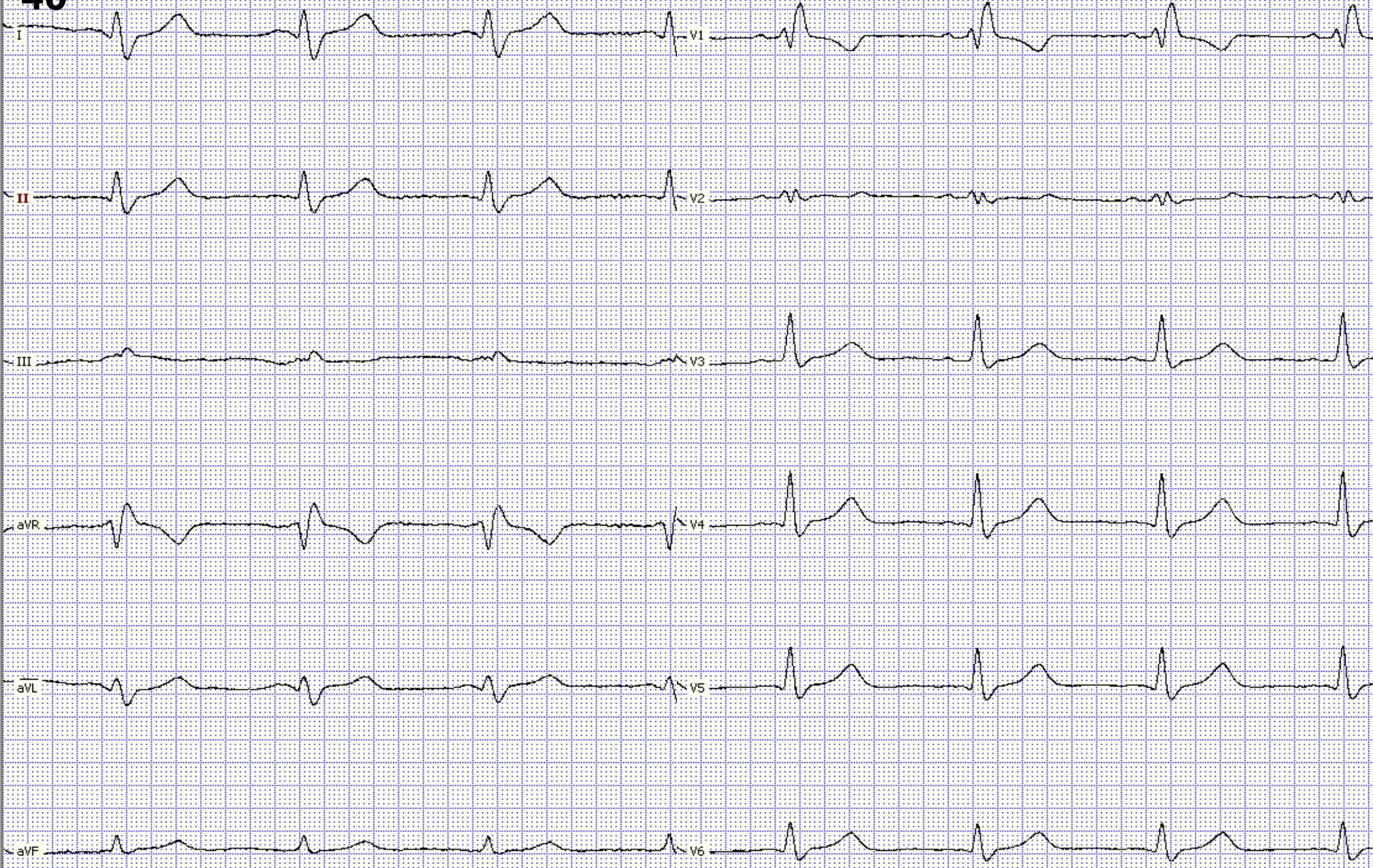

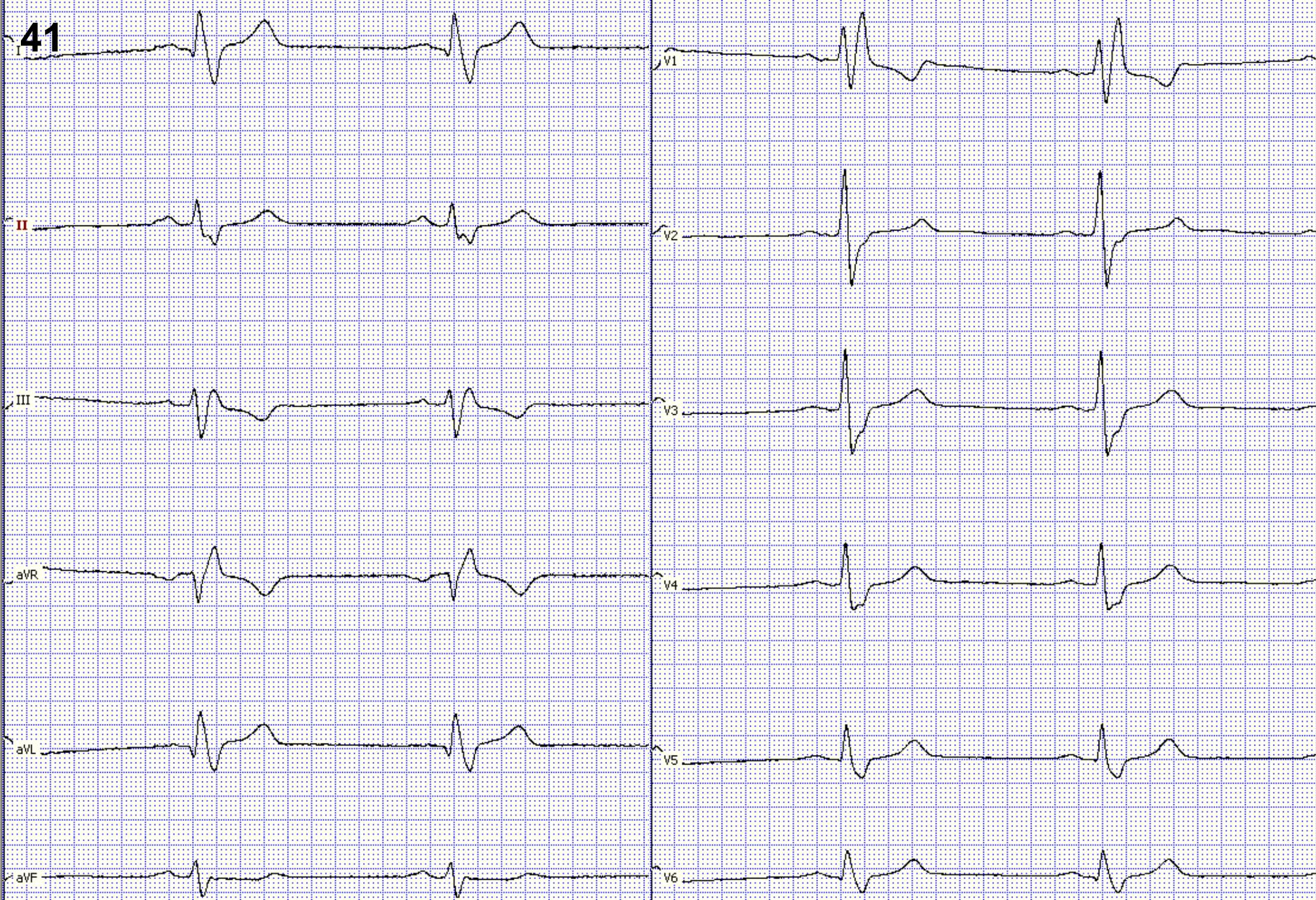

42

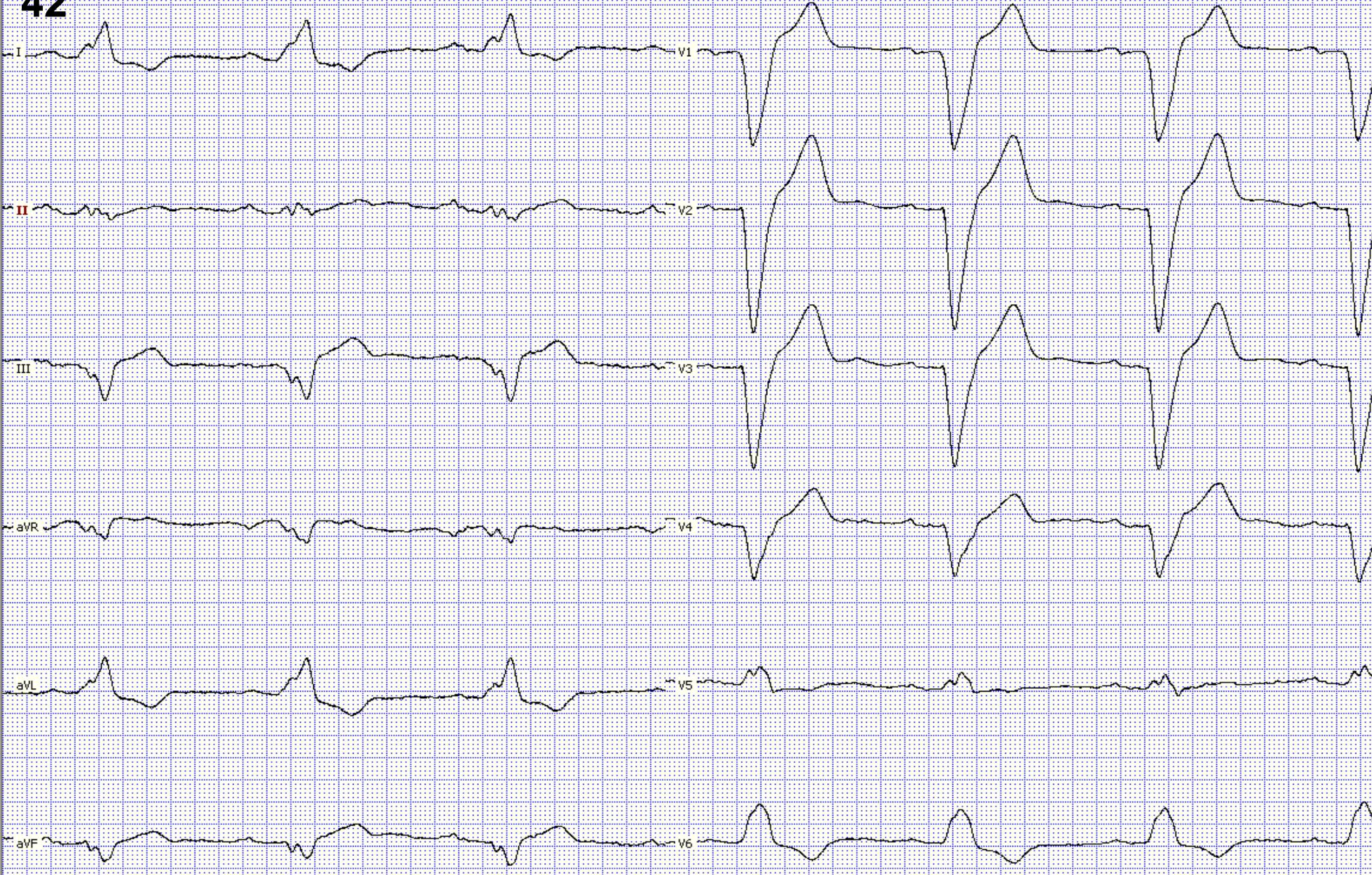

43



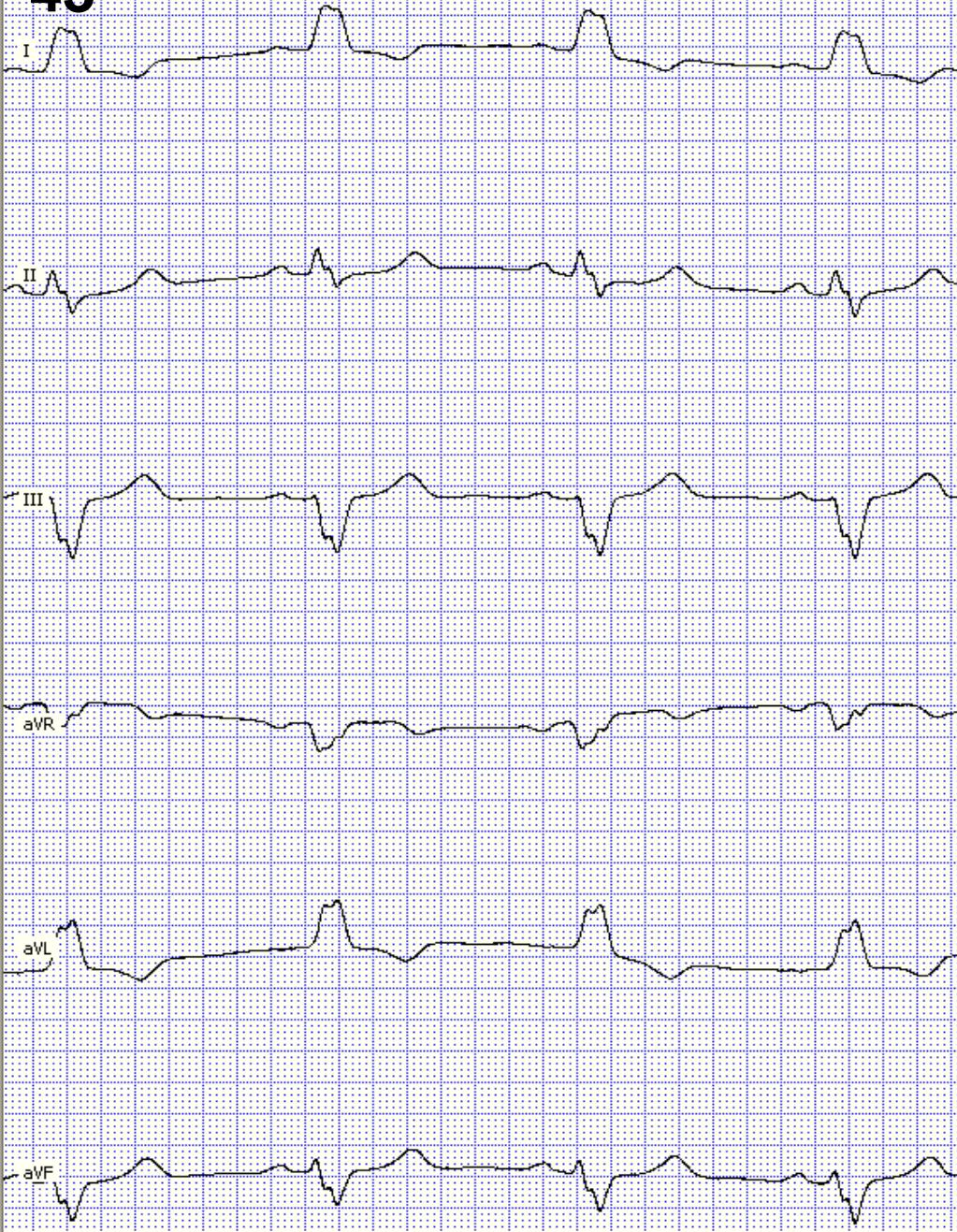

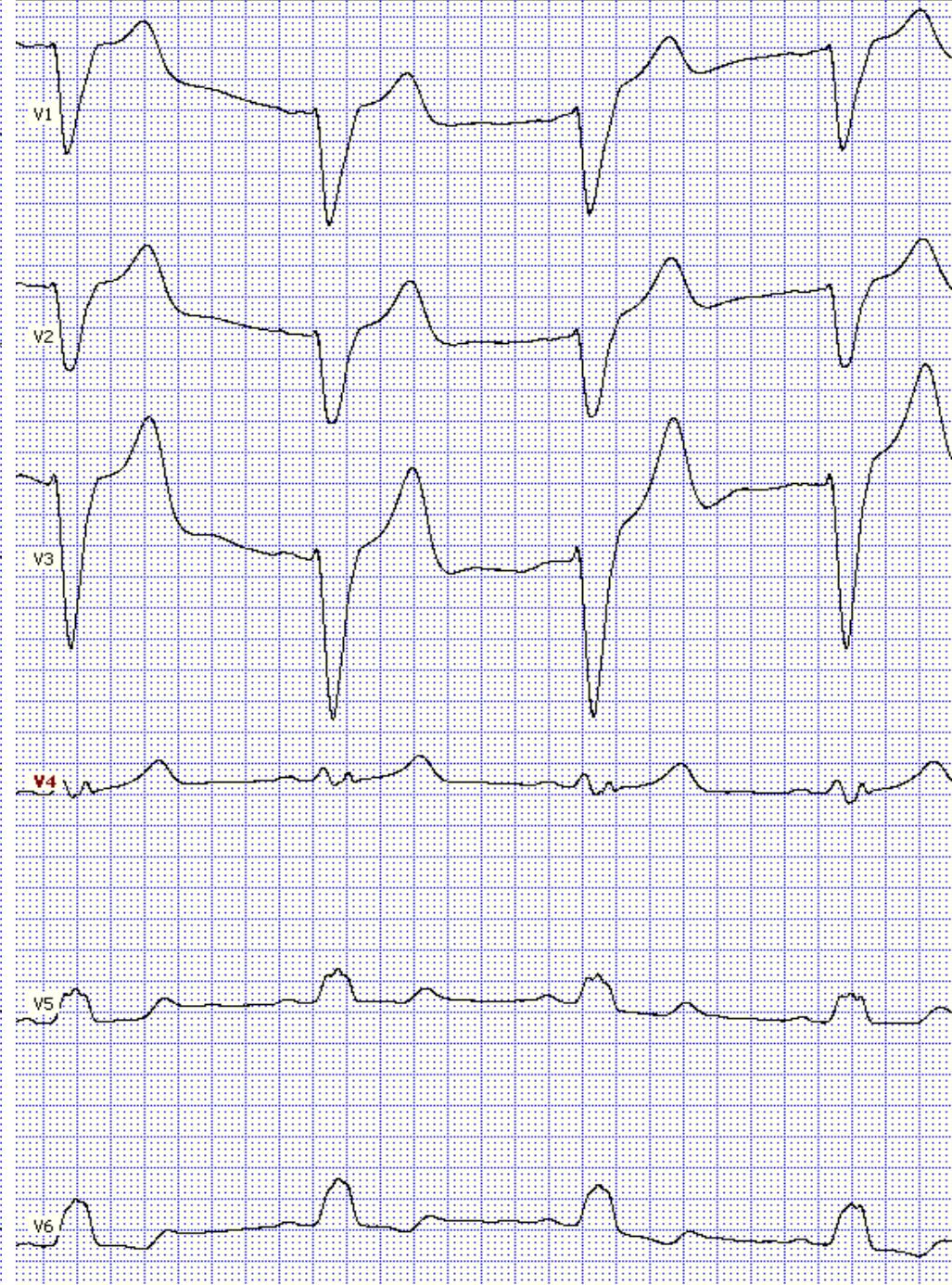

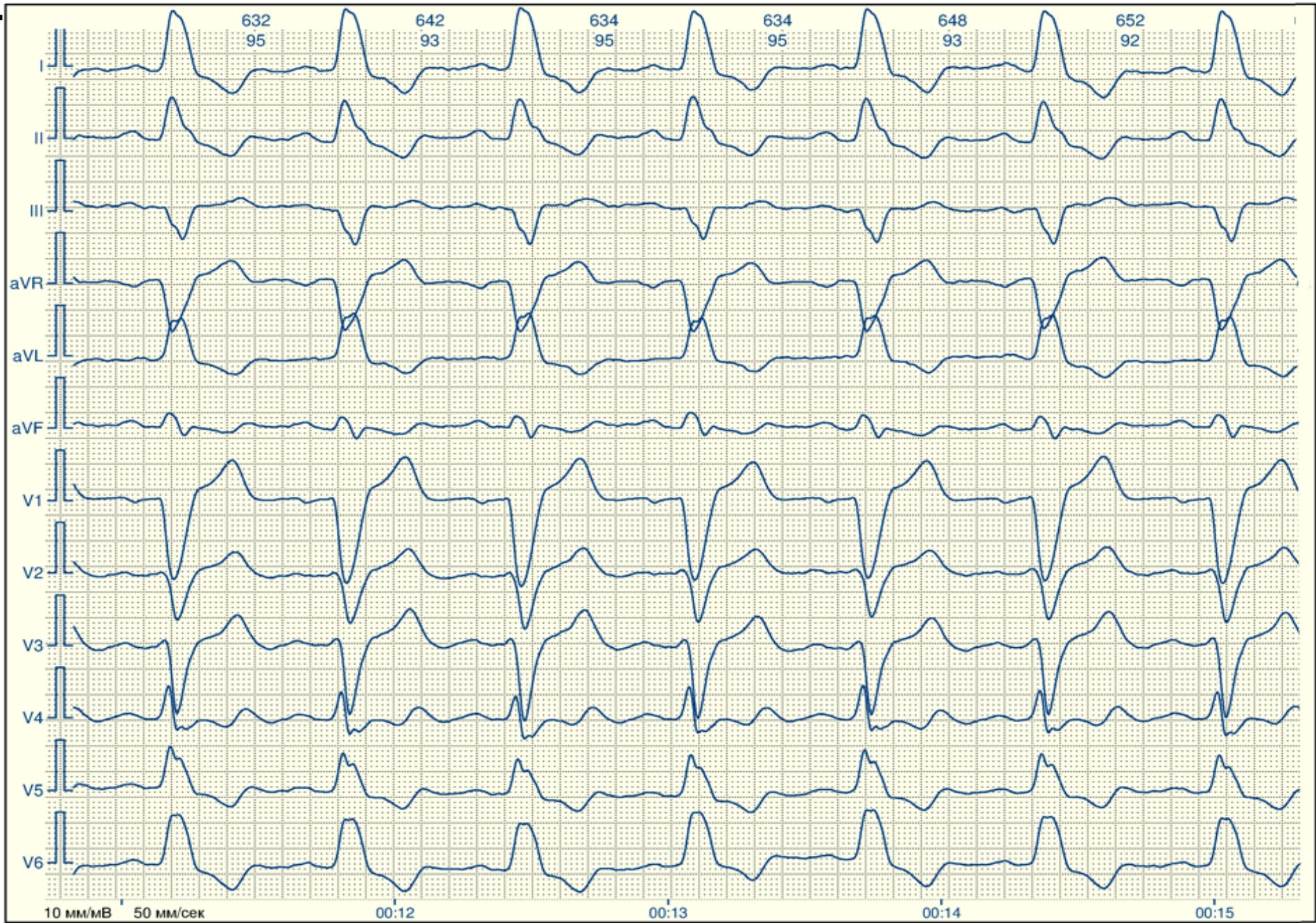

45



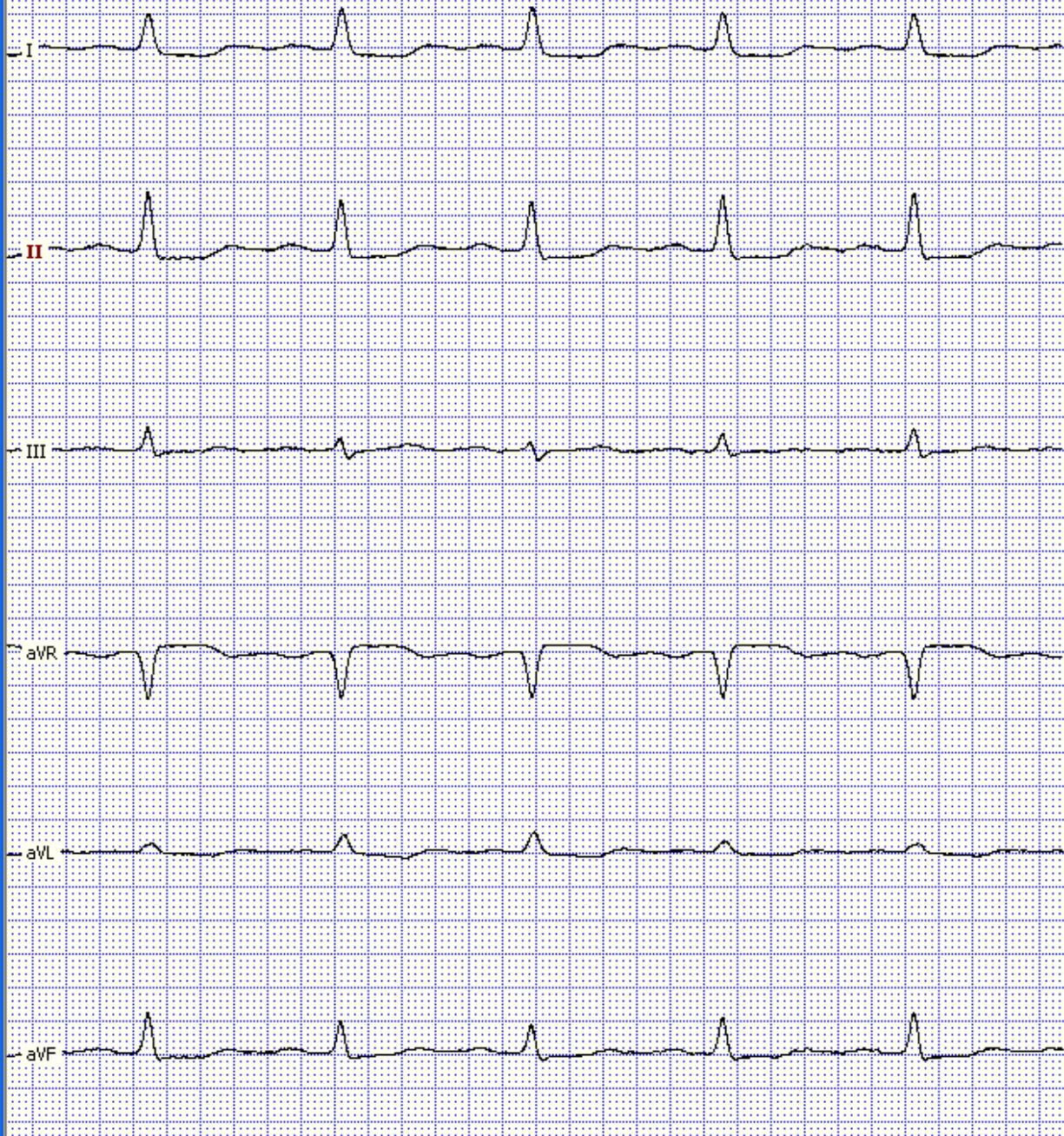

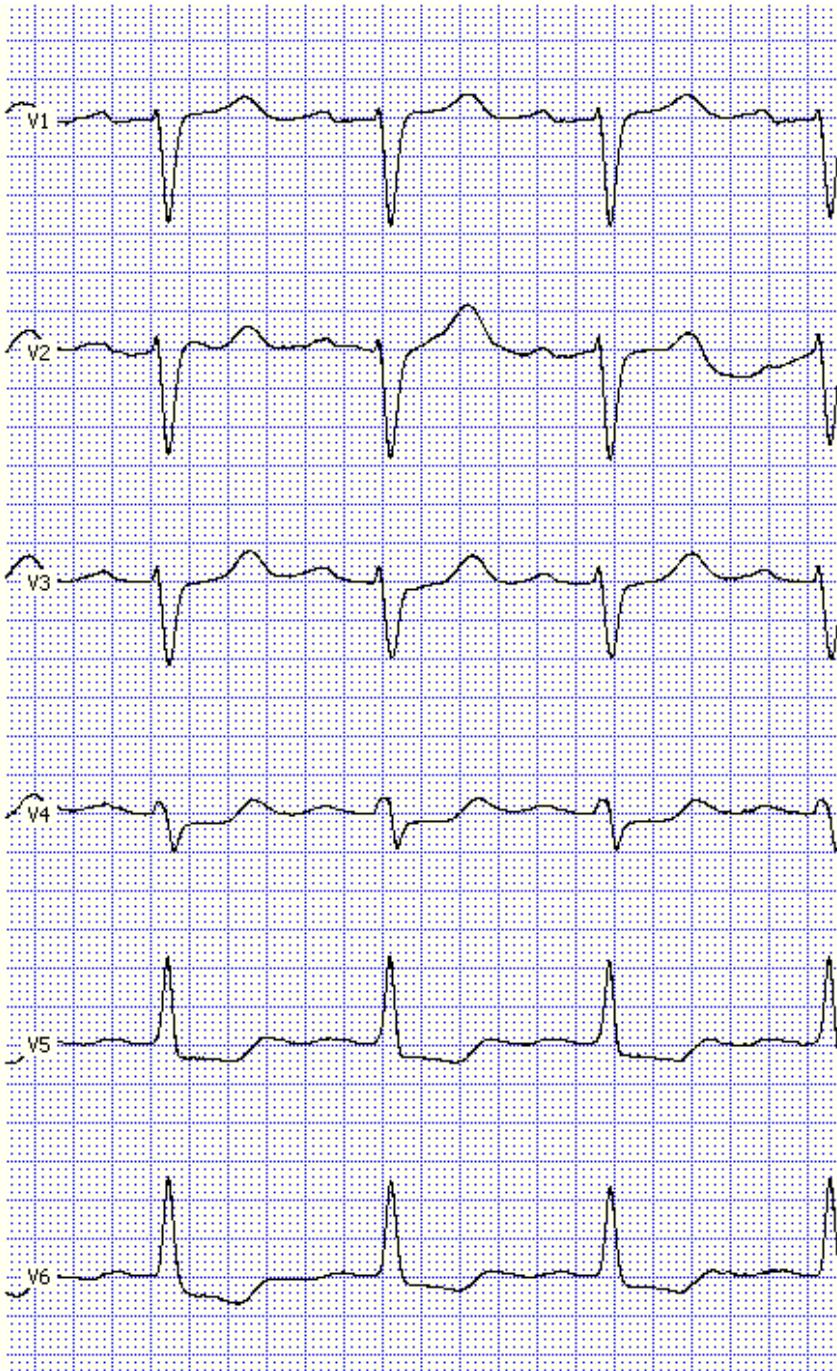

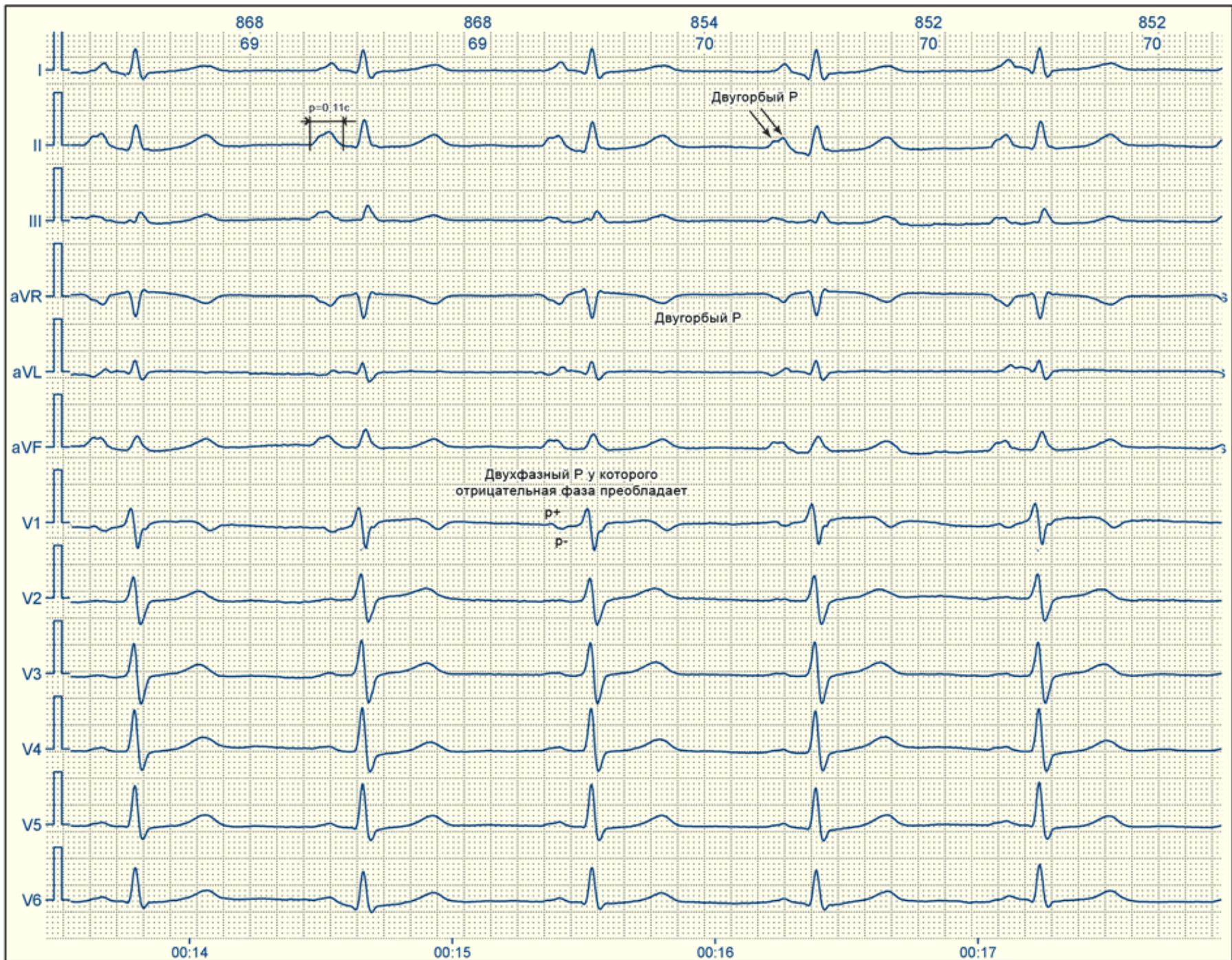

47

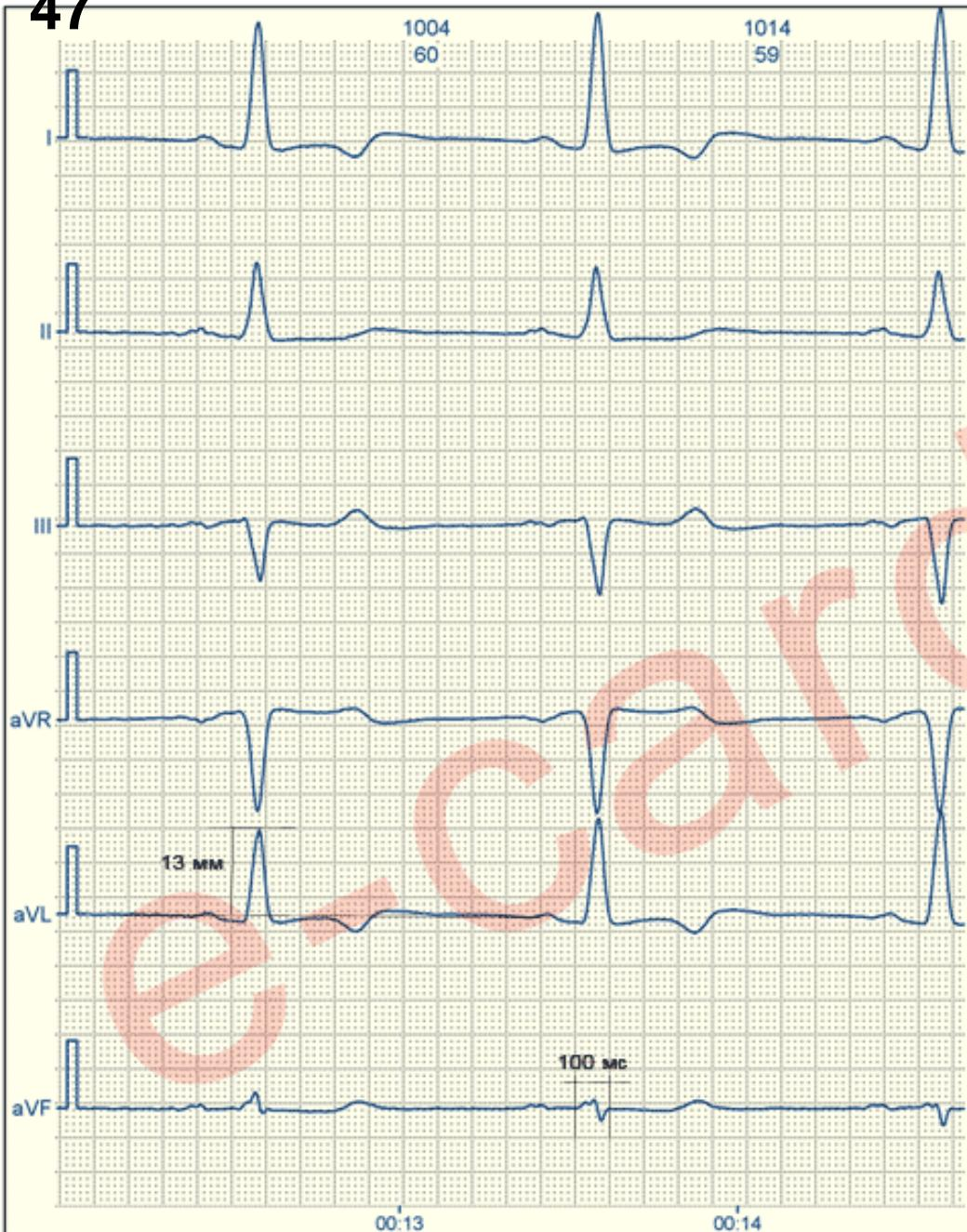

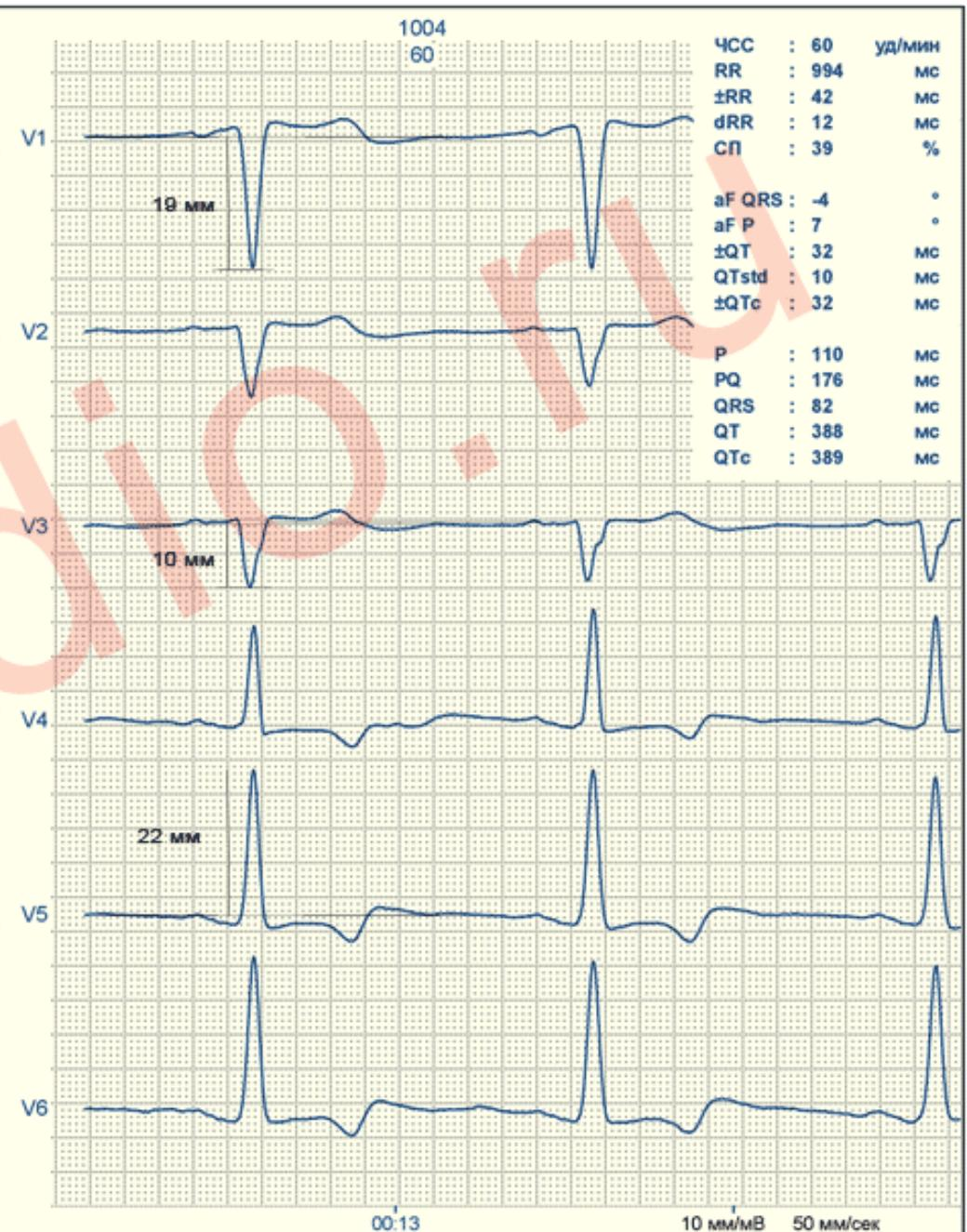

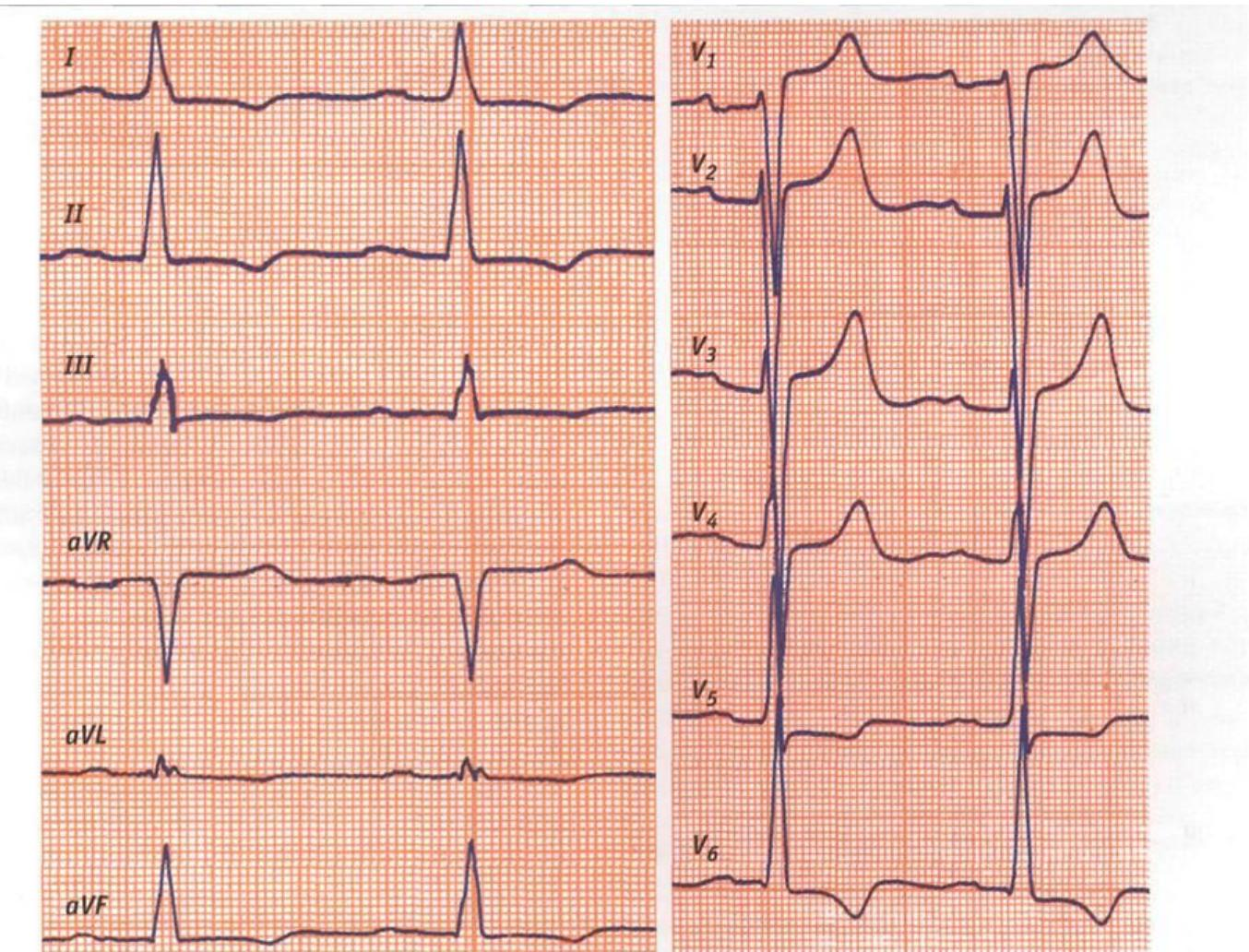

49

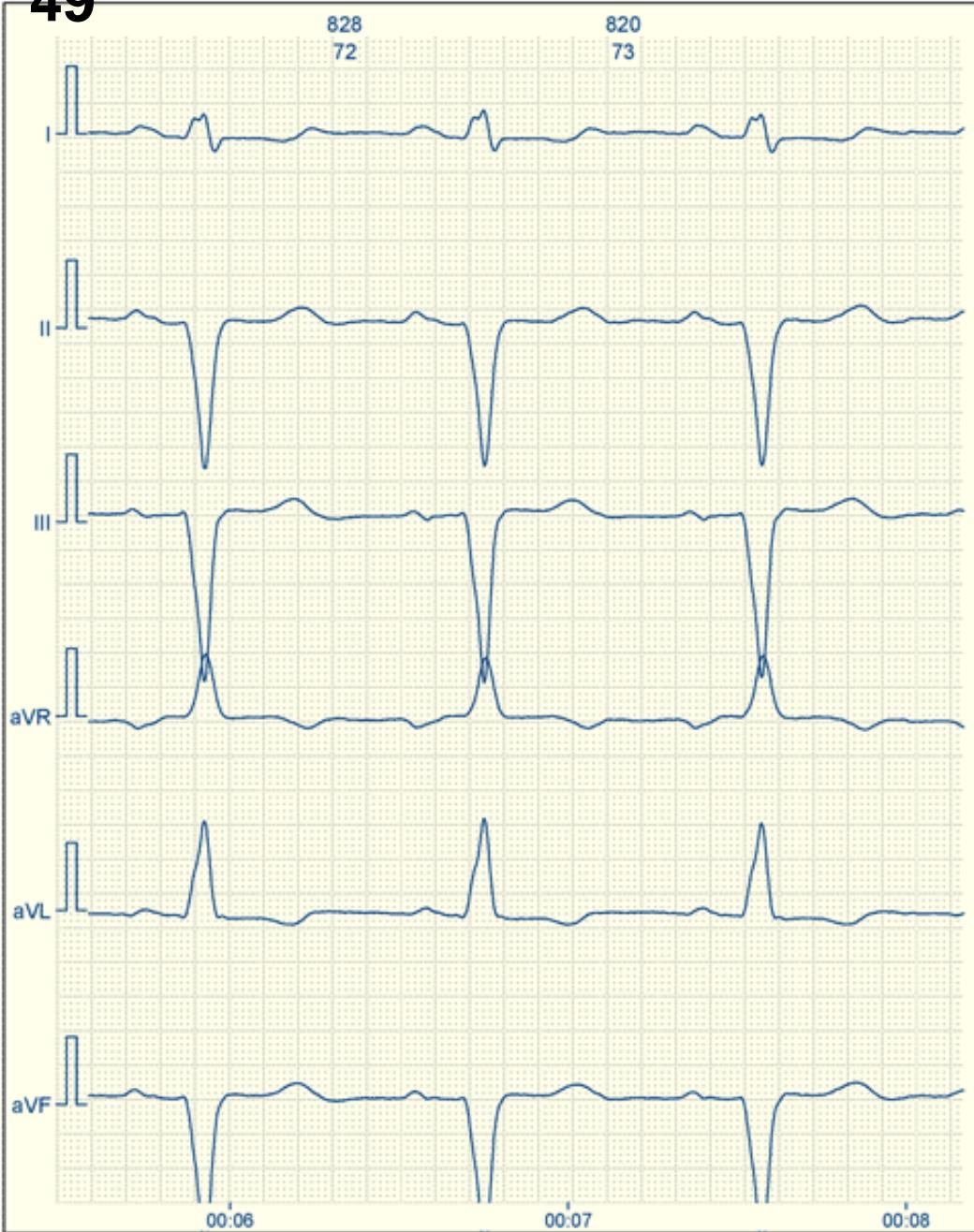

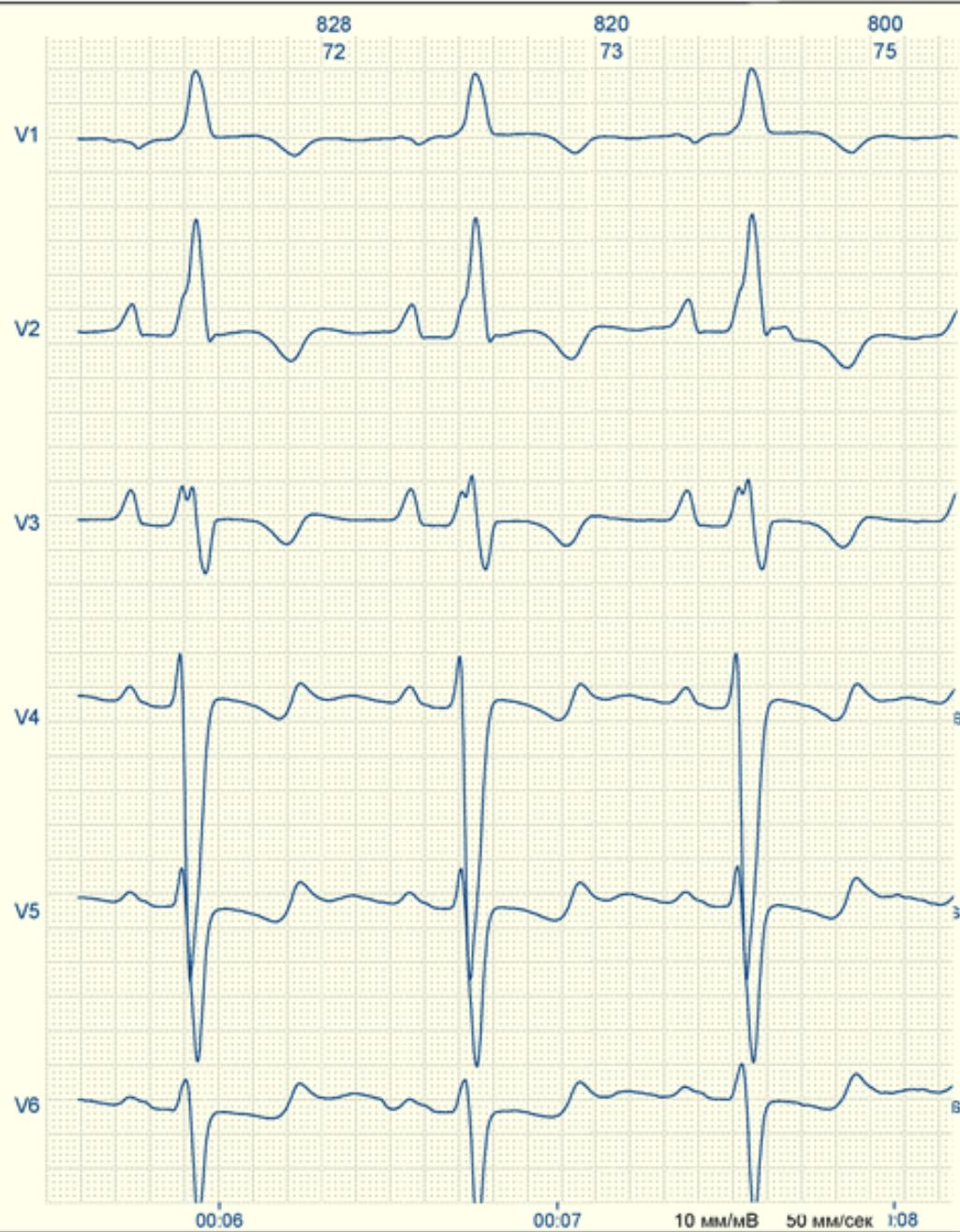

50

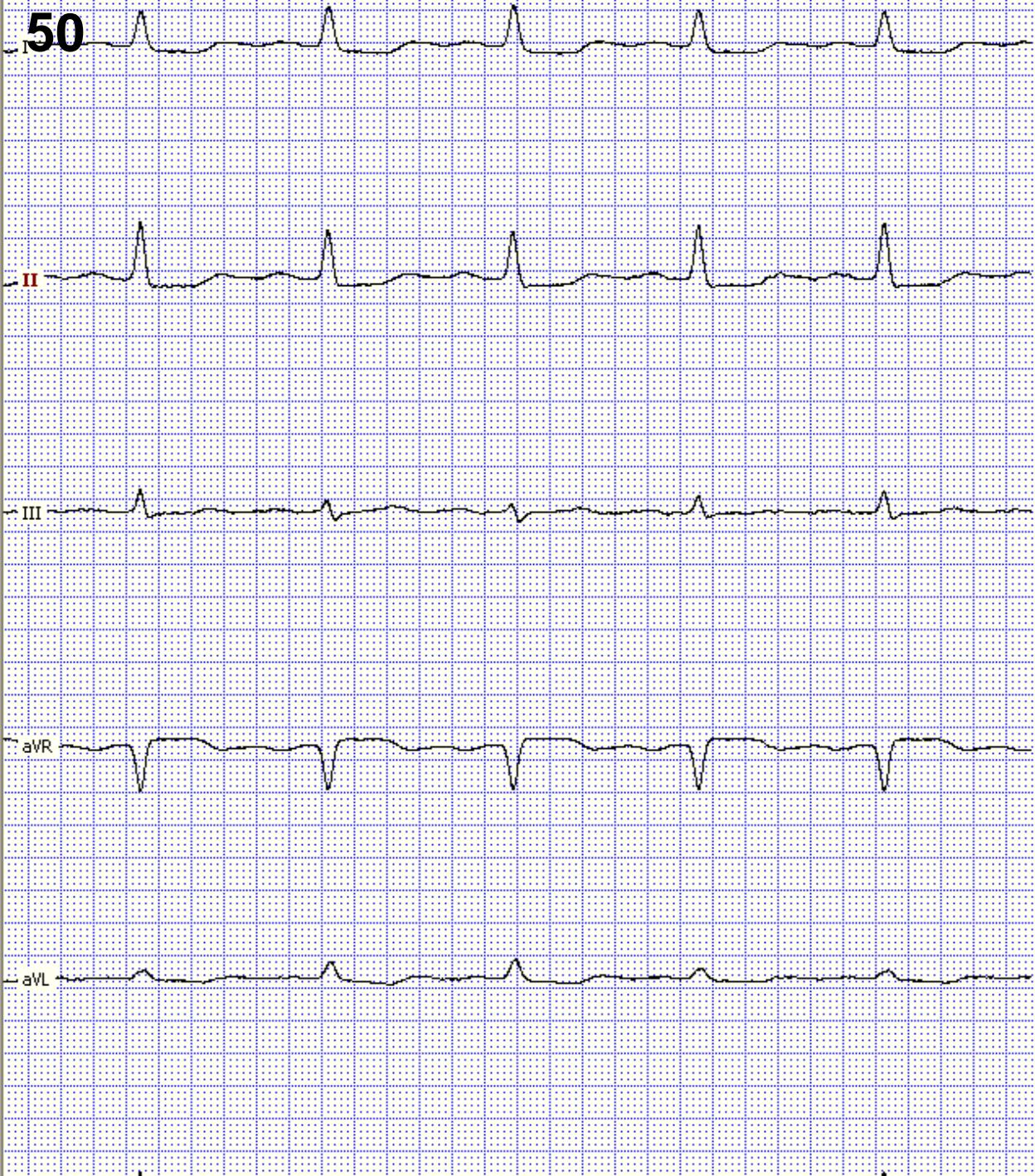

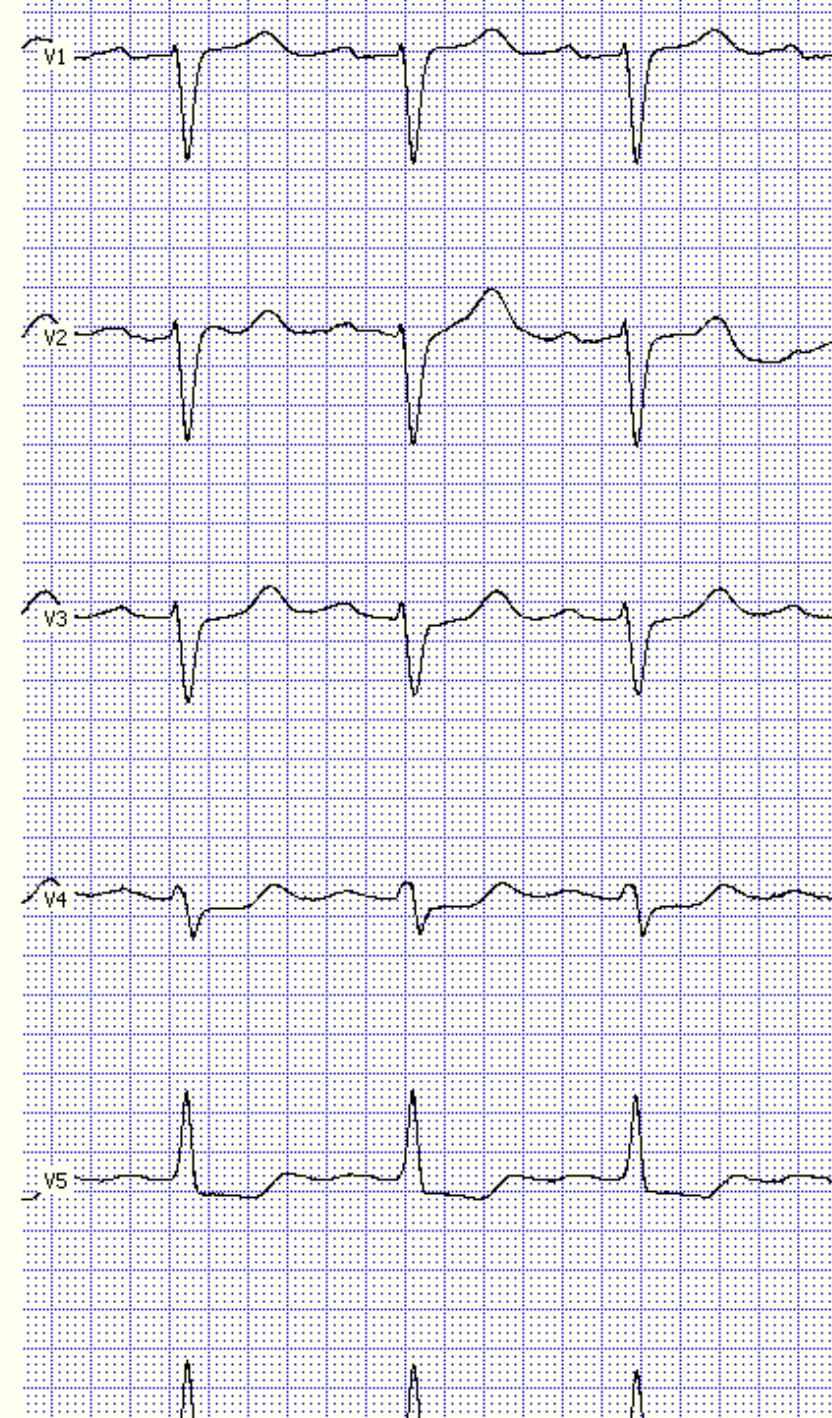

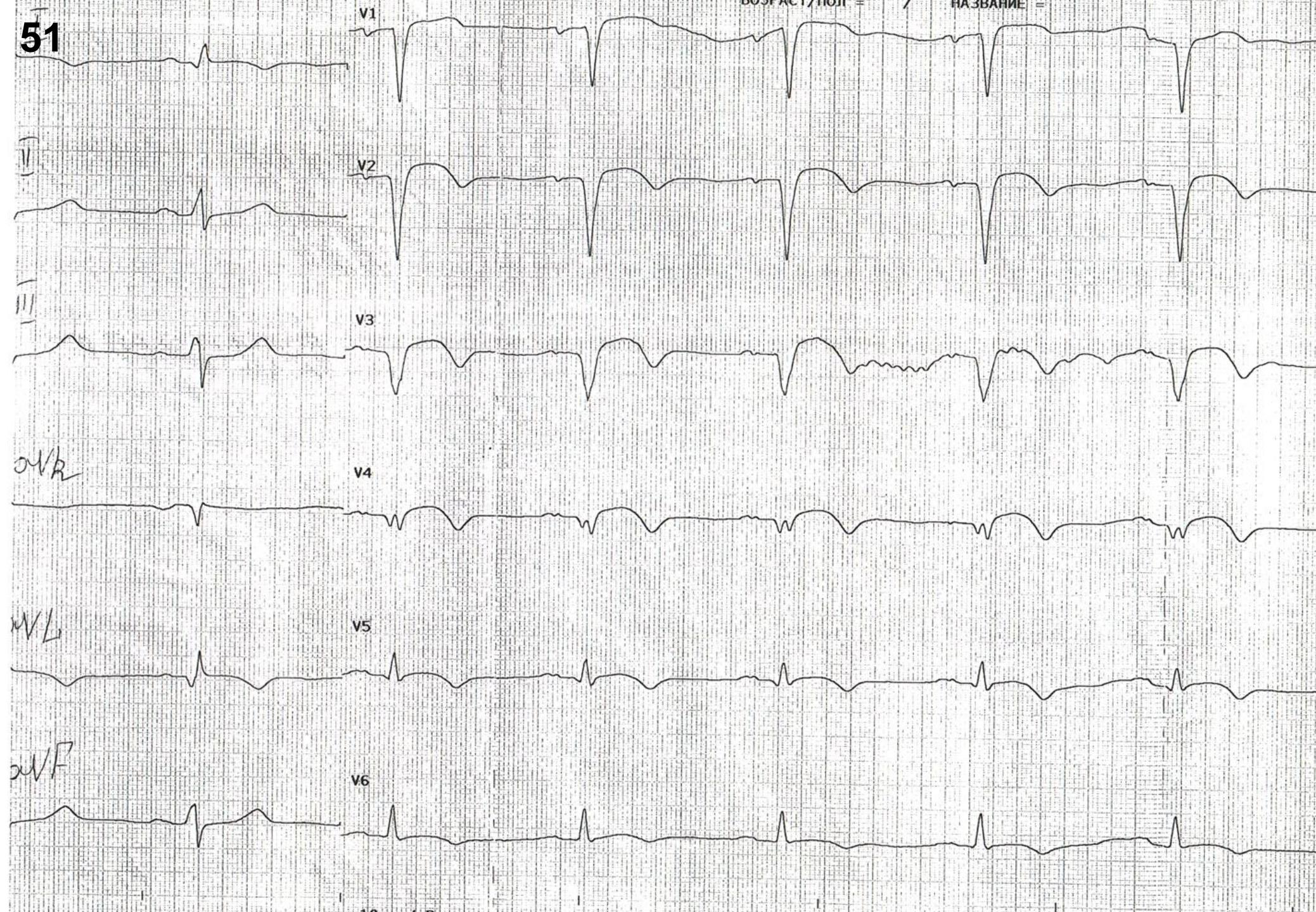

52

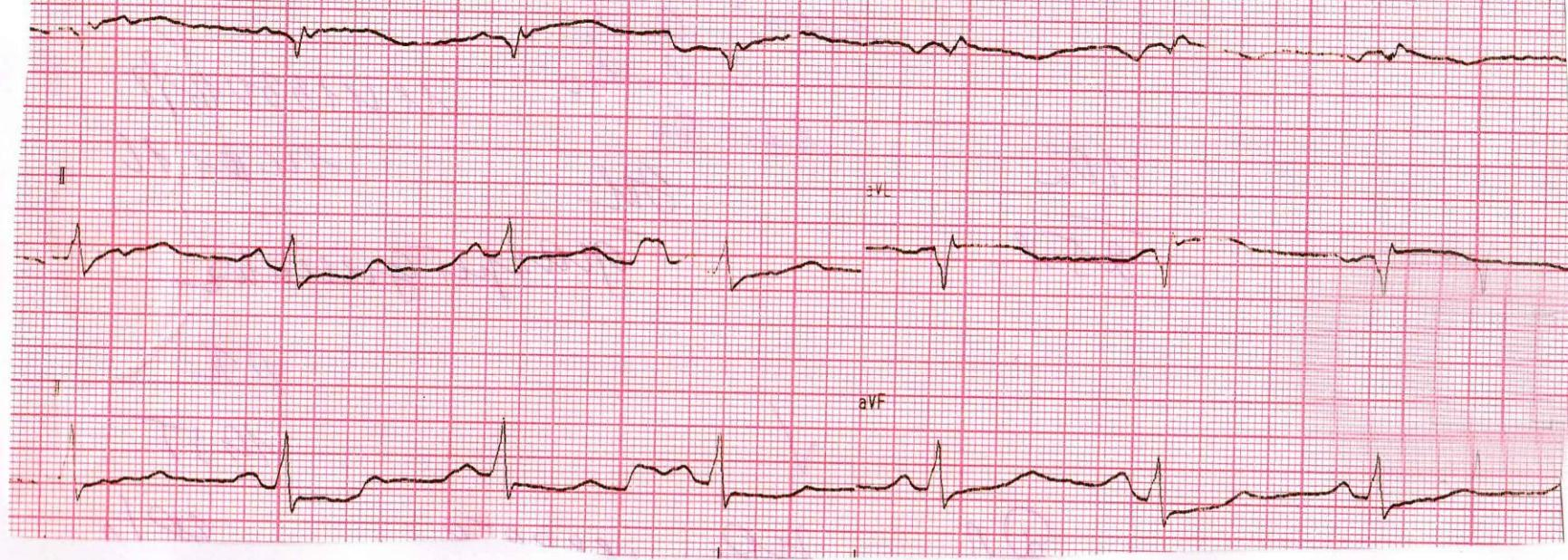

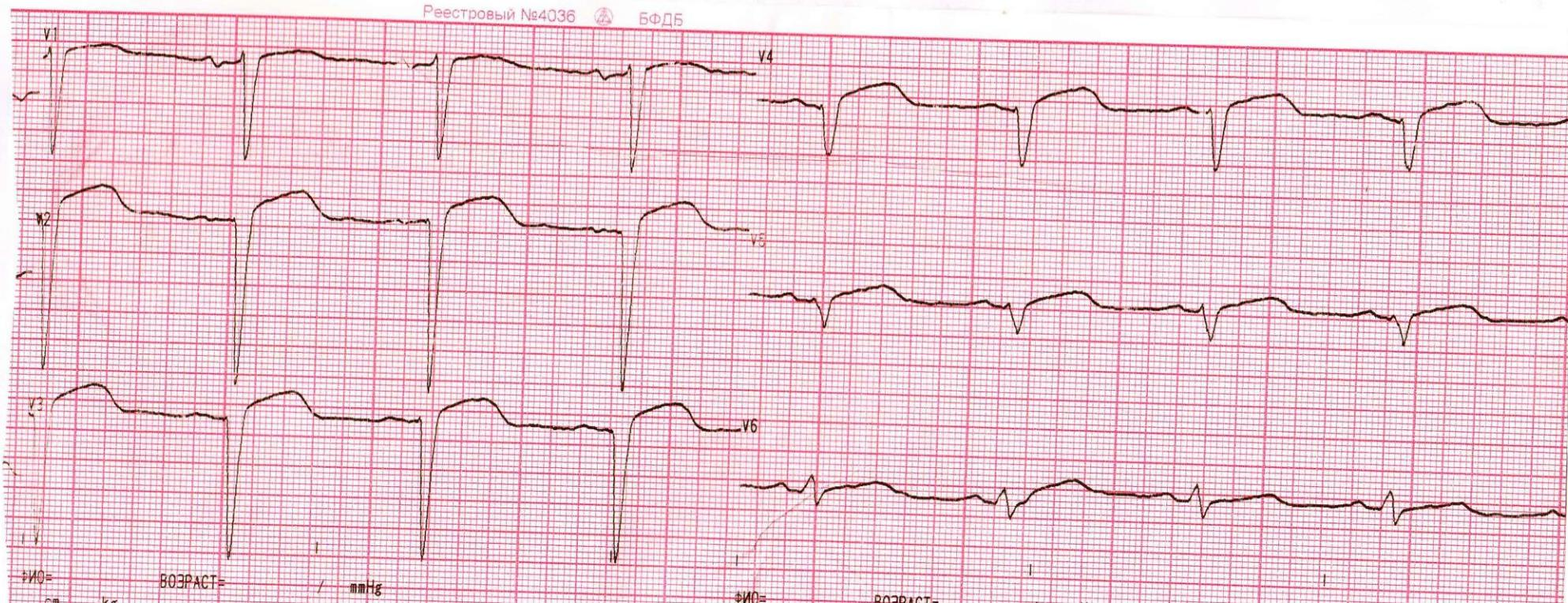

53

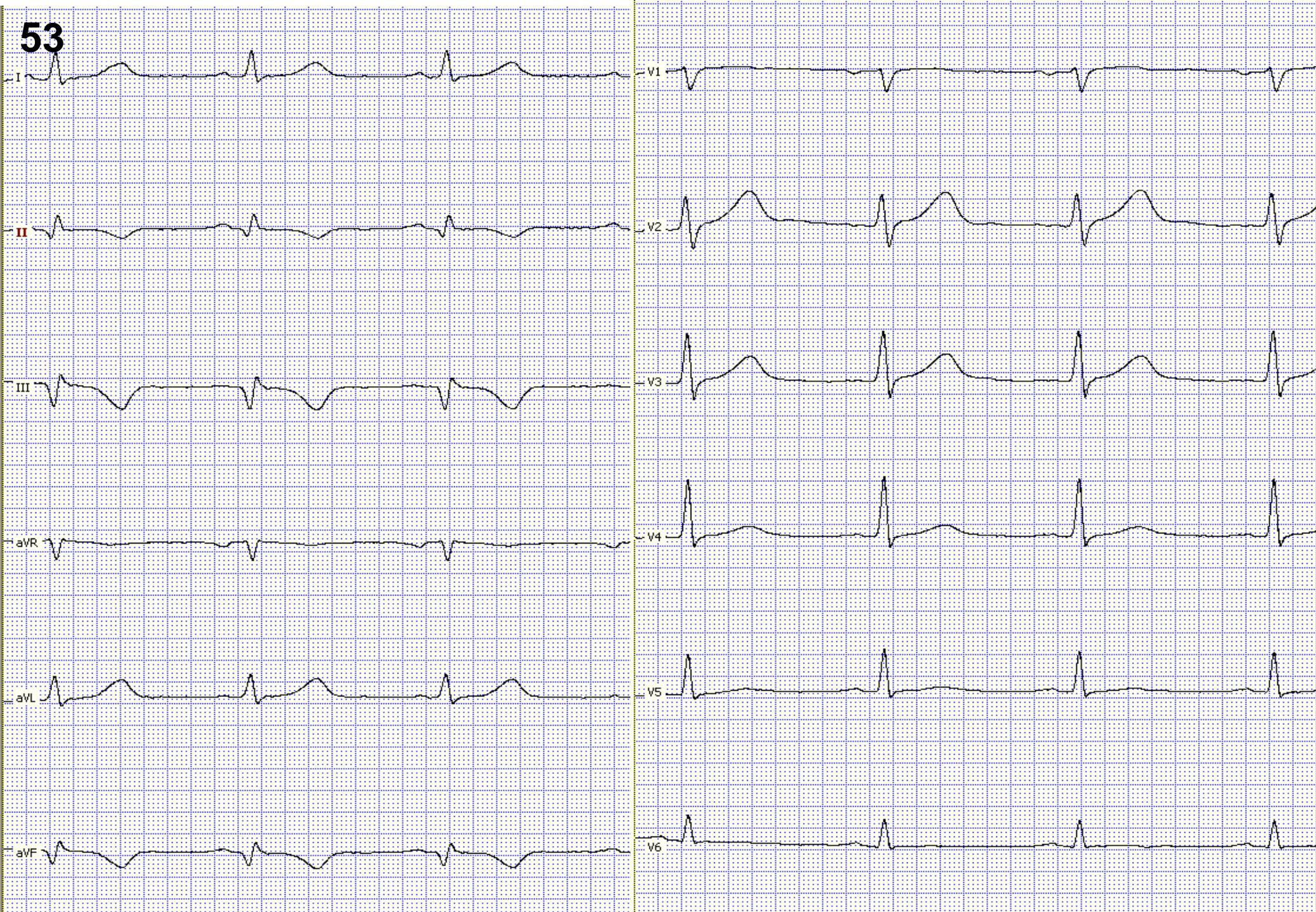

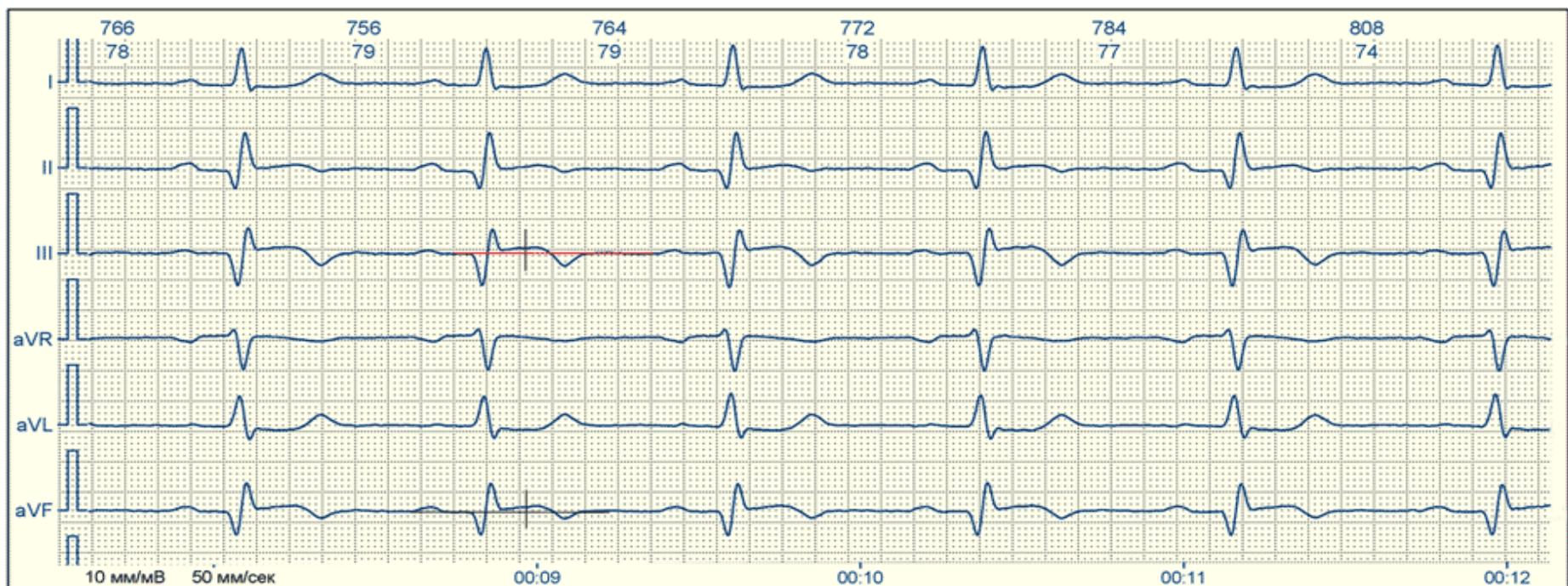

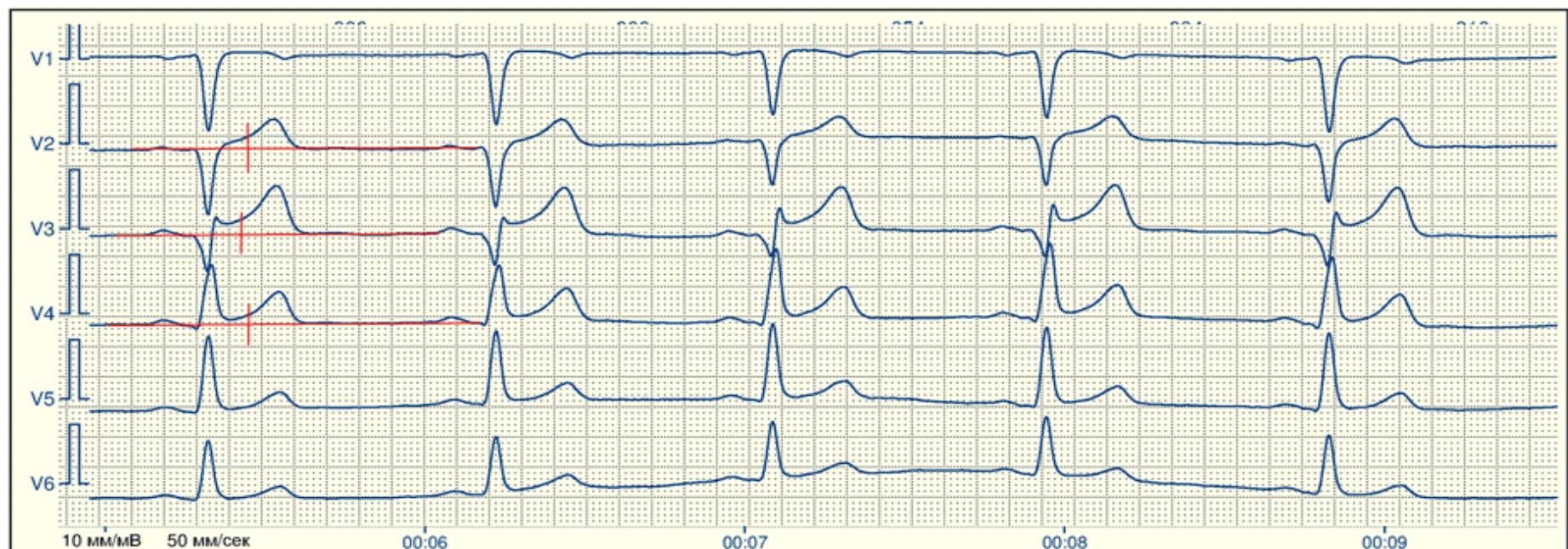

55



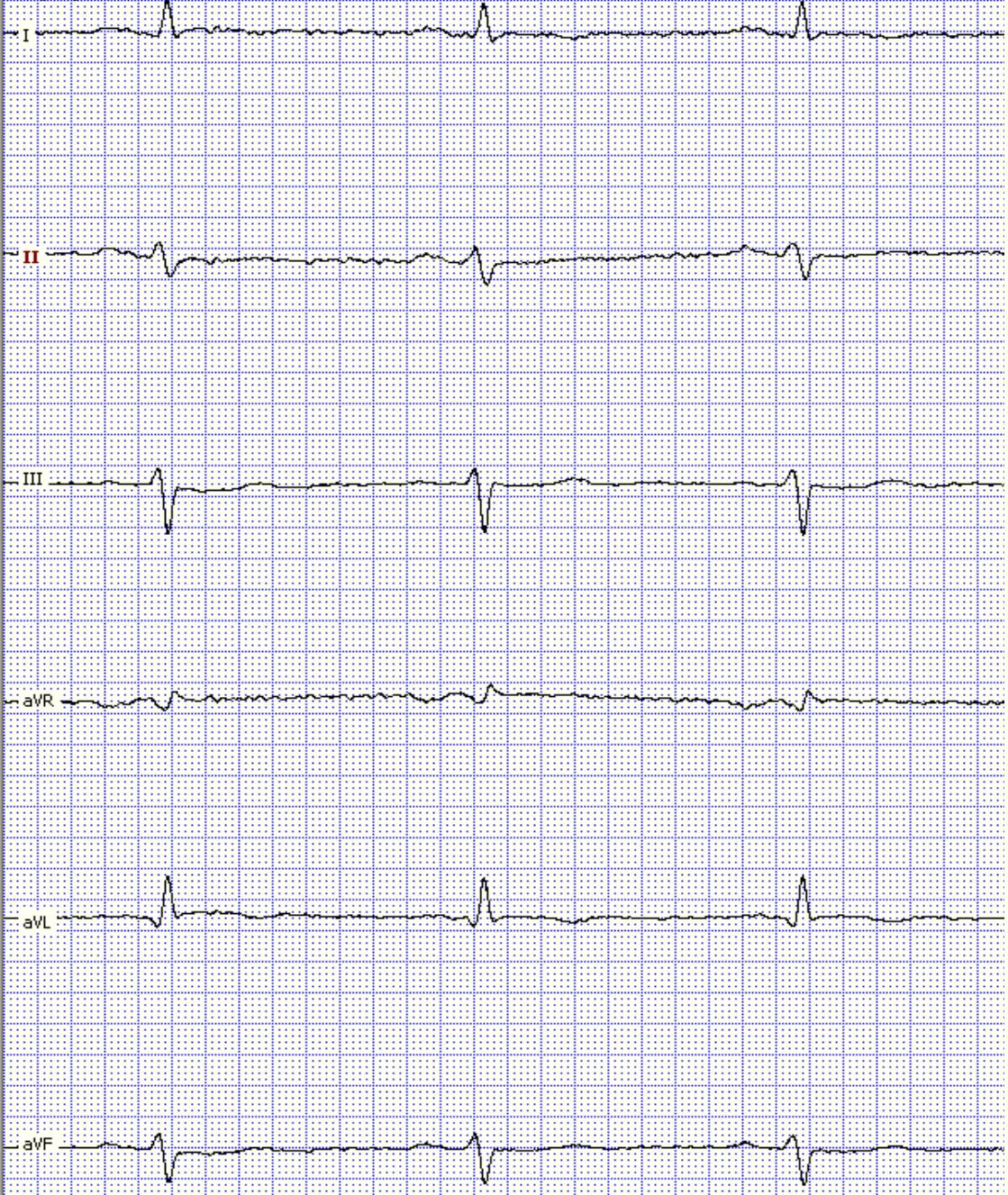

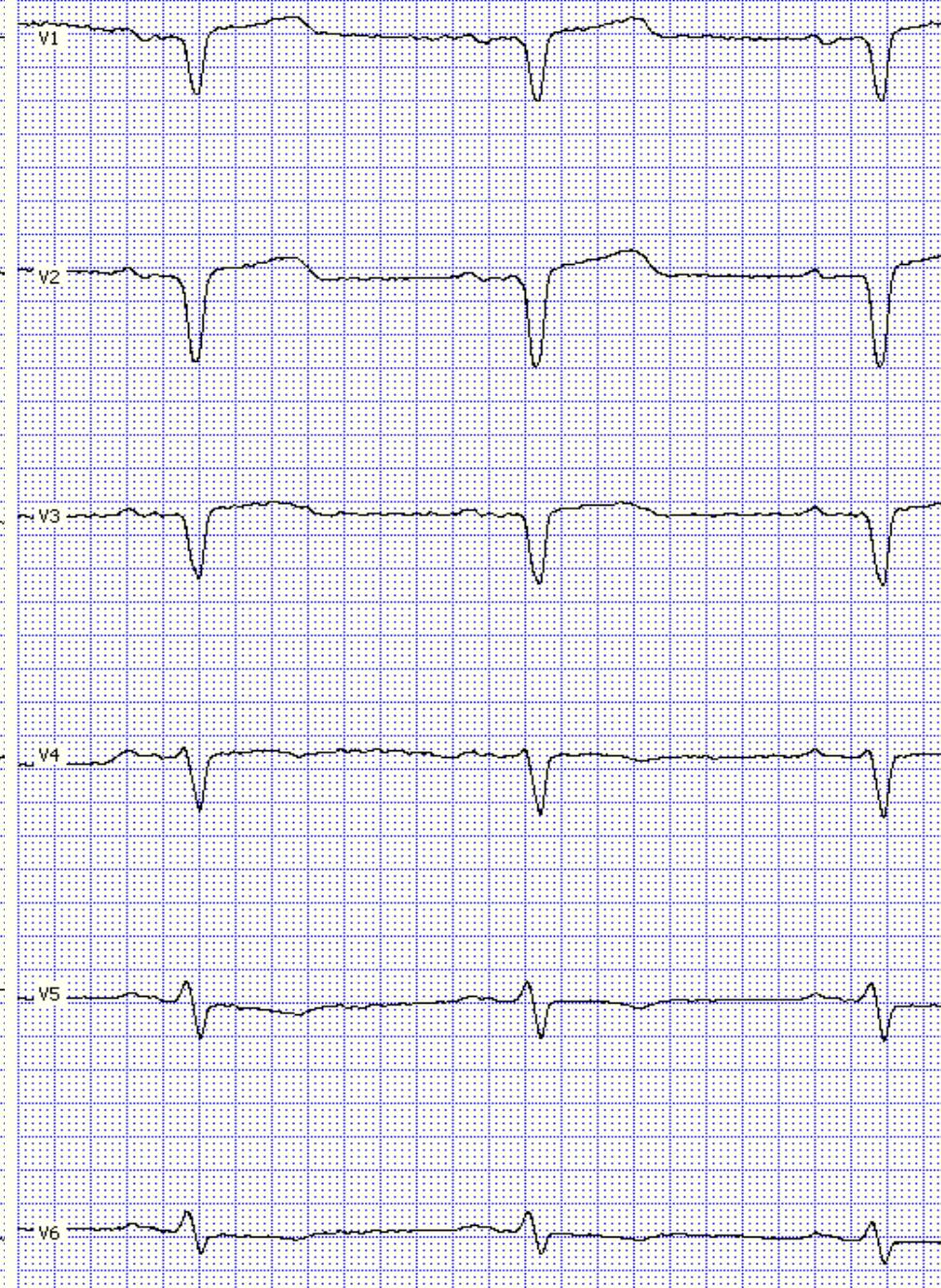

56

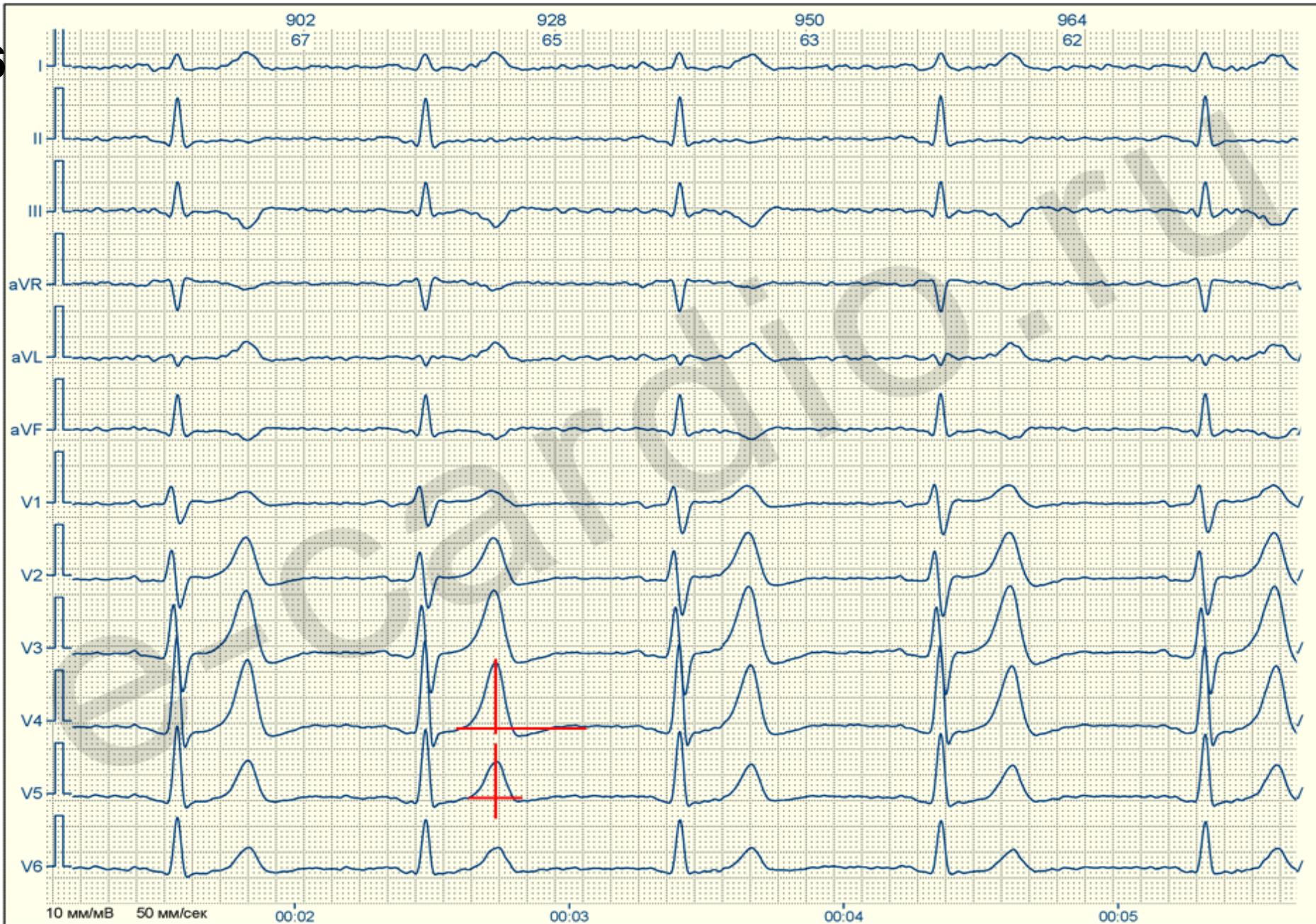

57

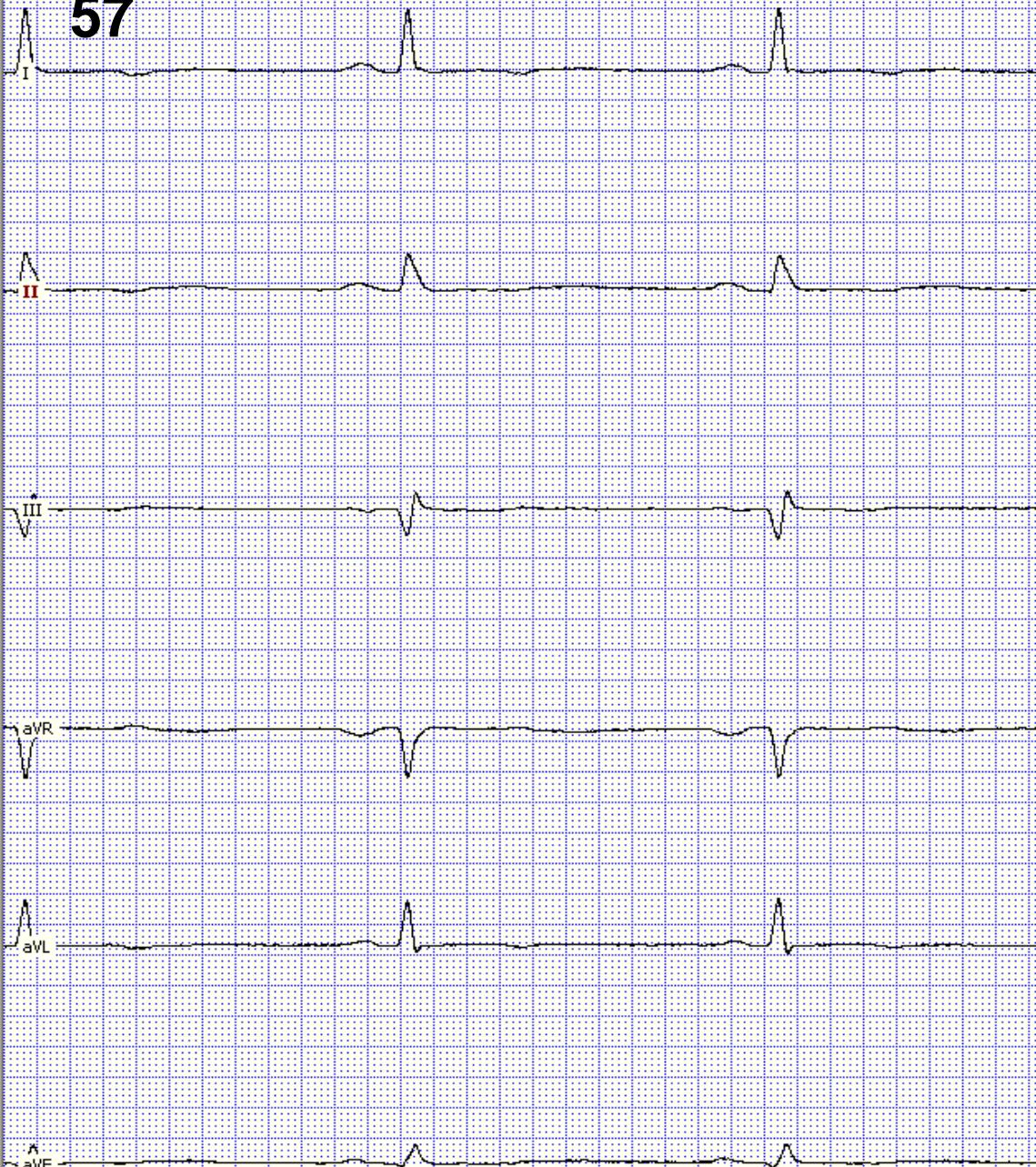

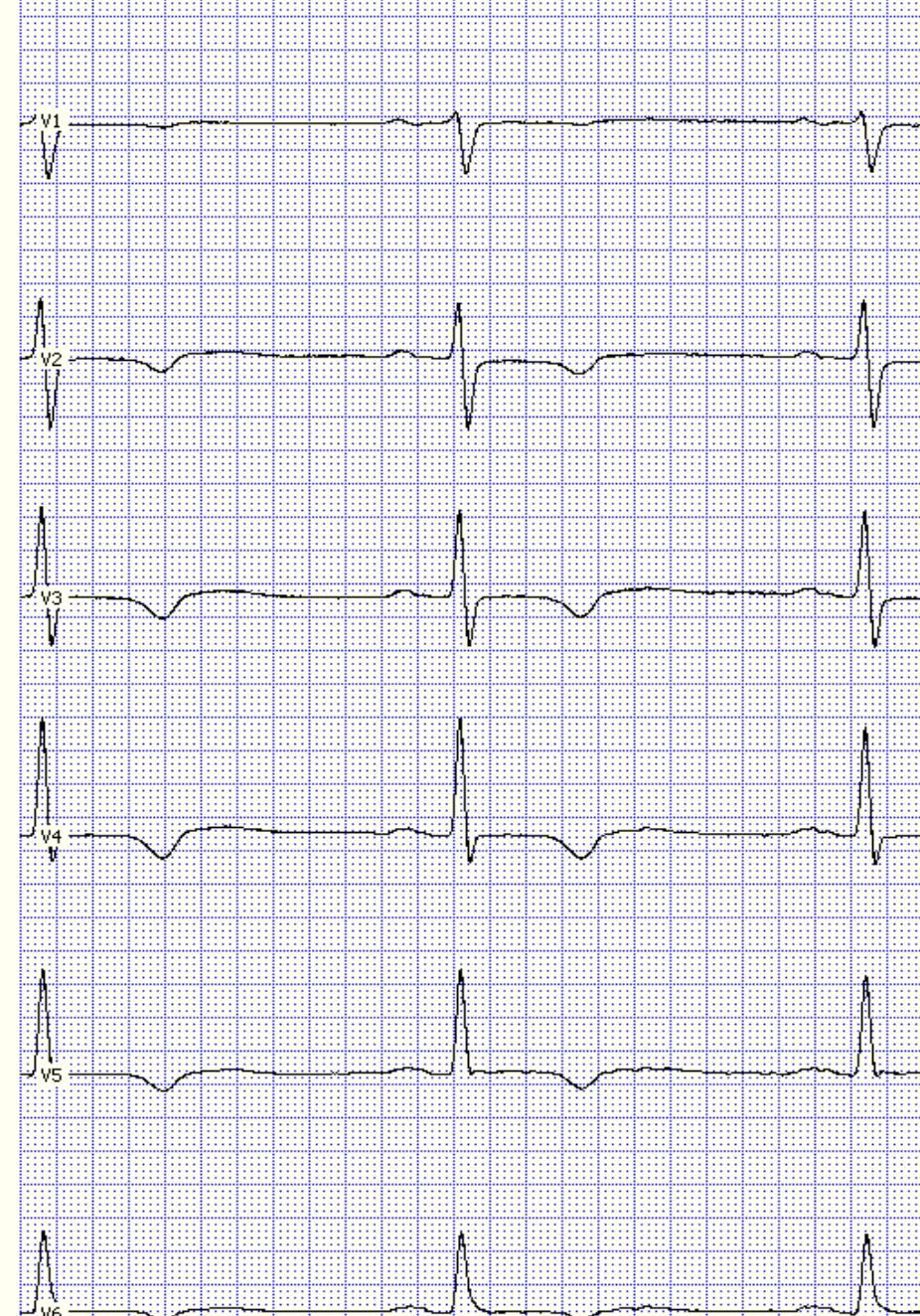

58

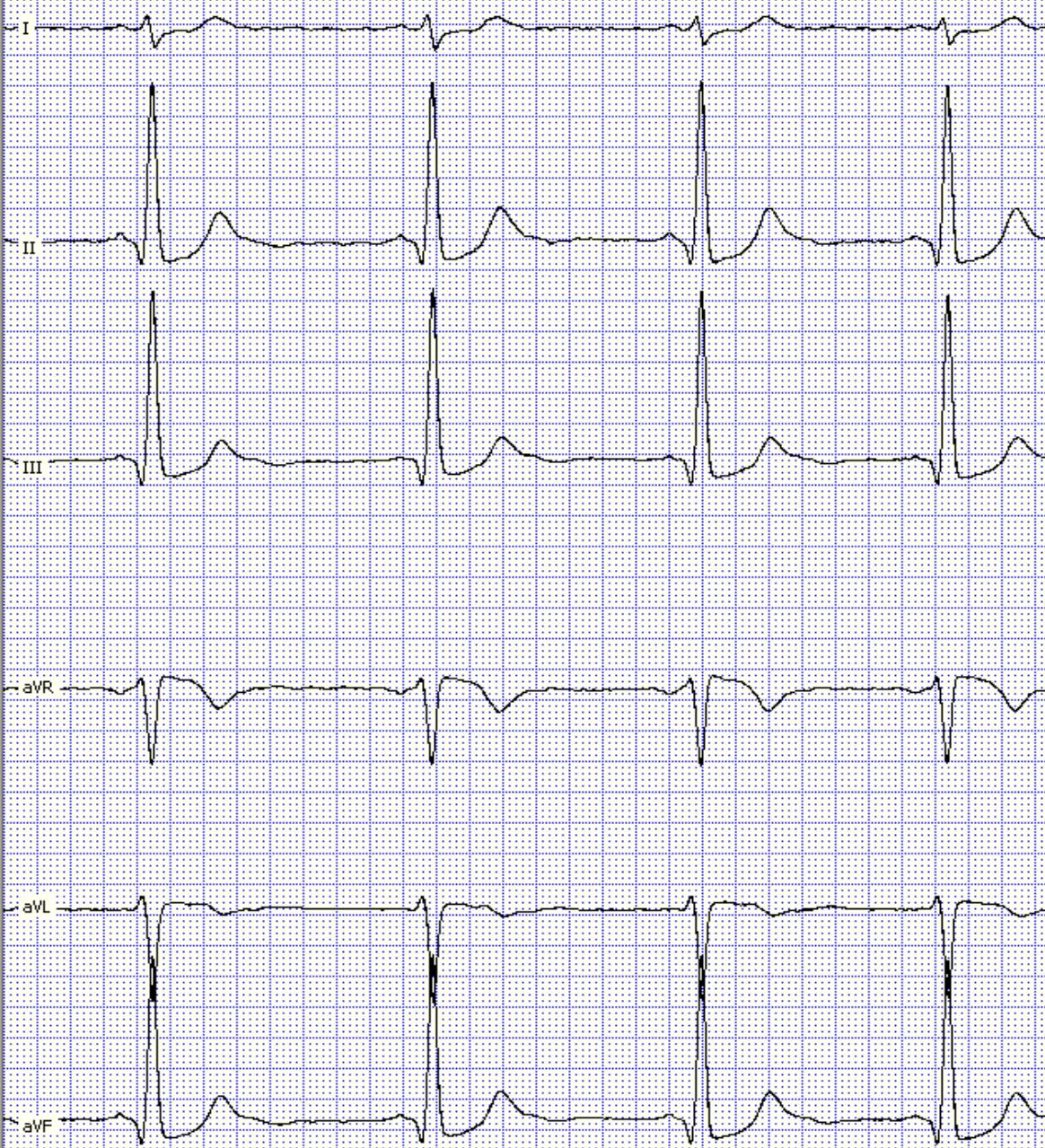

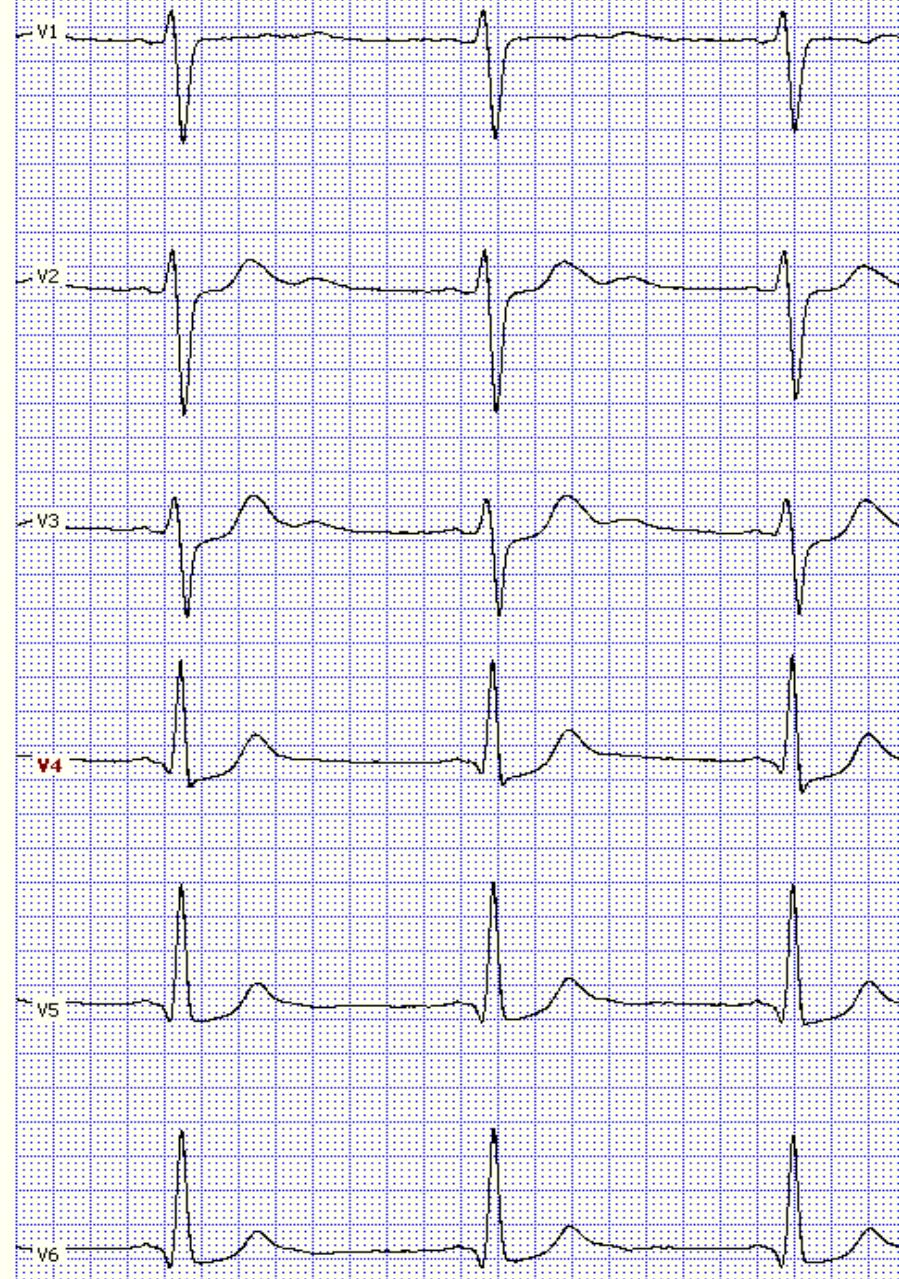

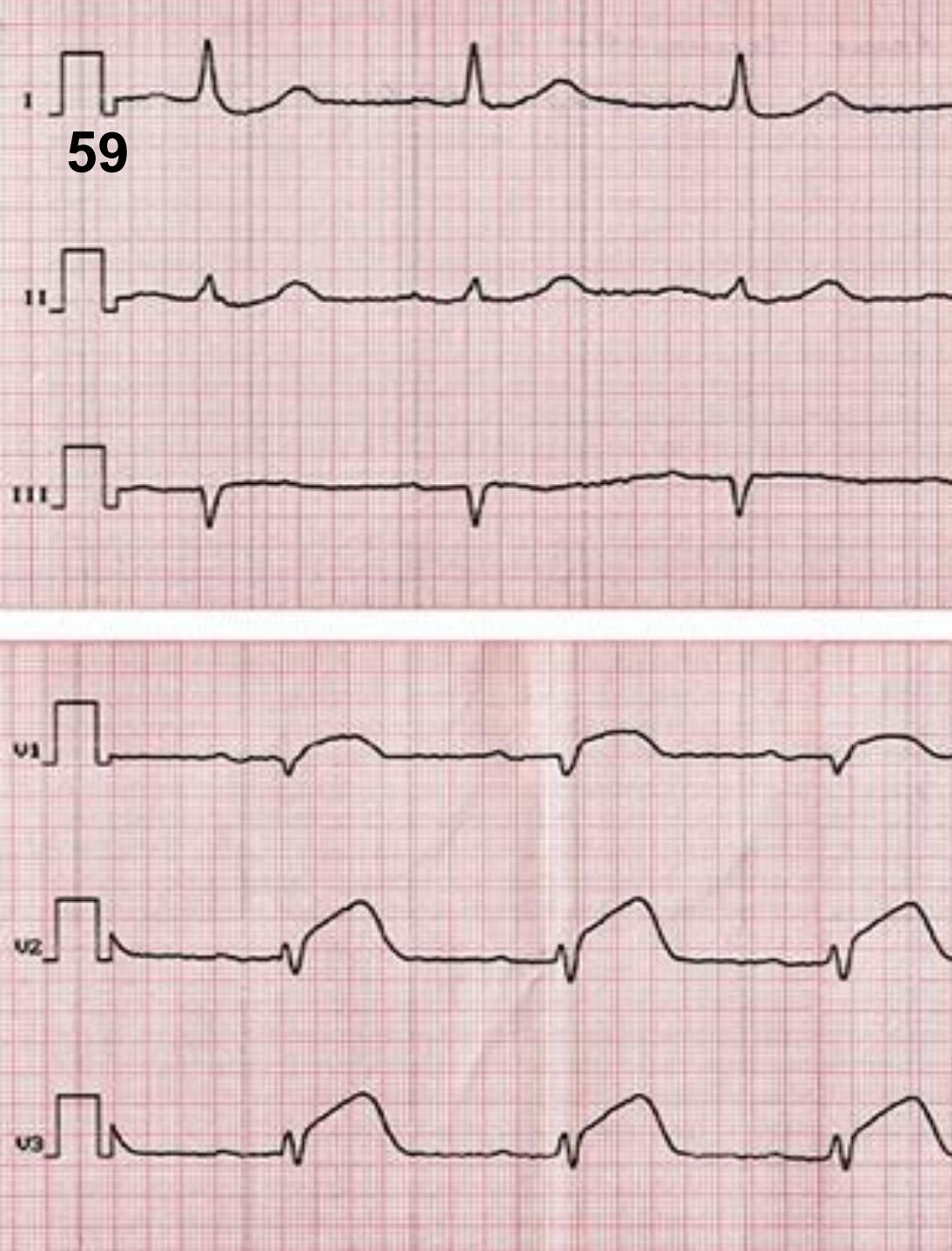

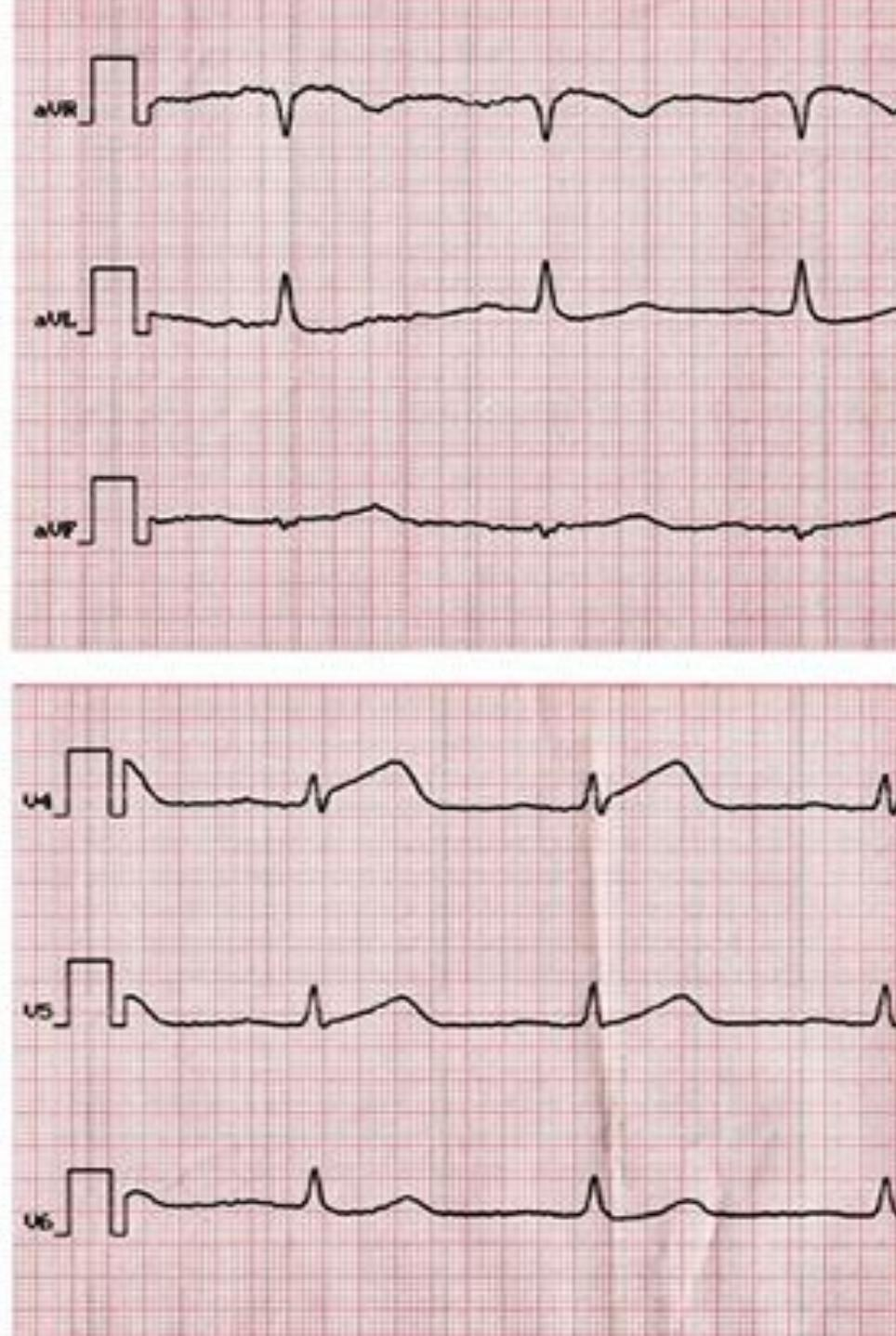

60



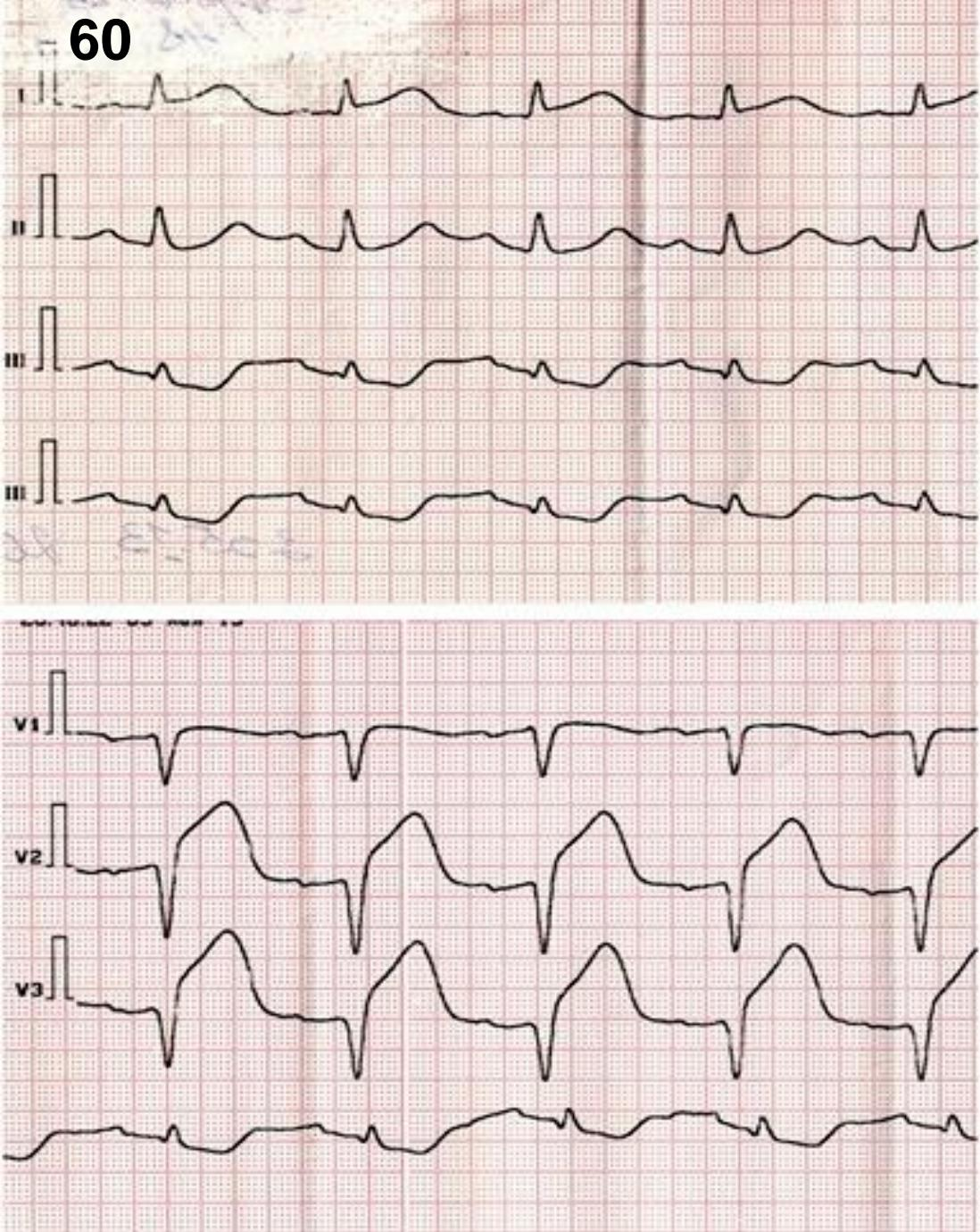

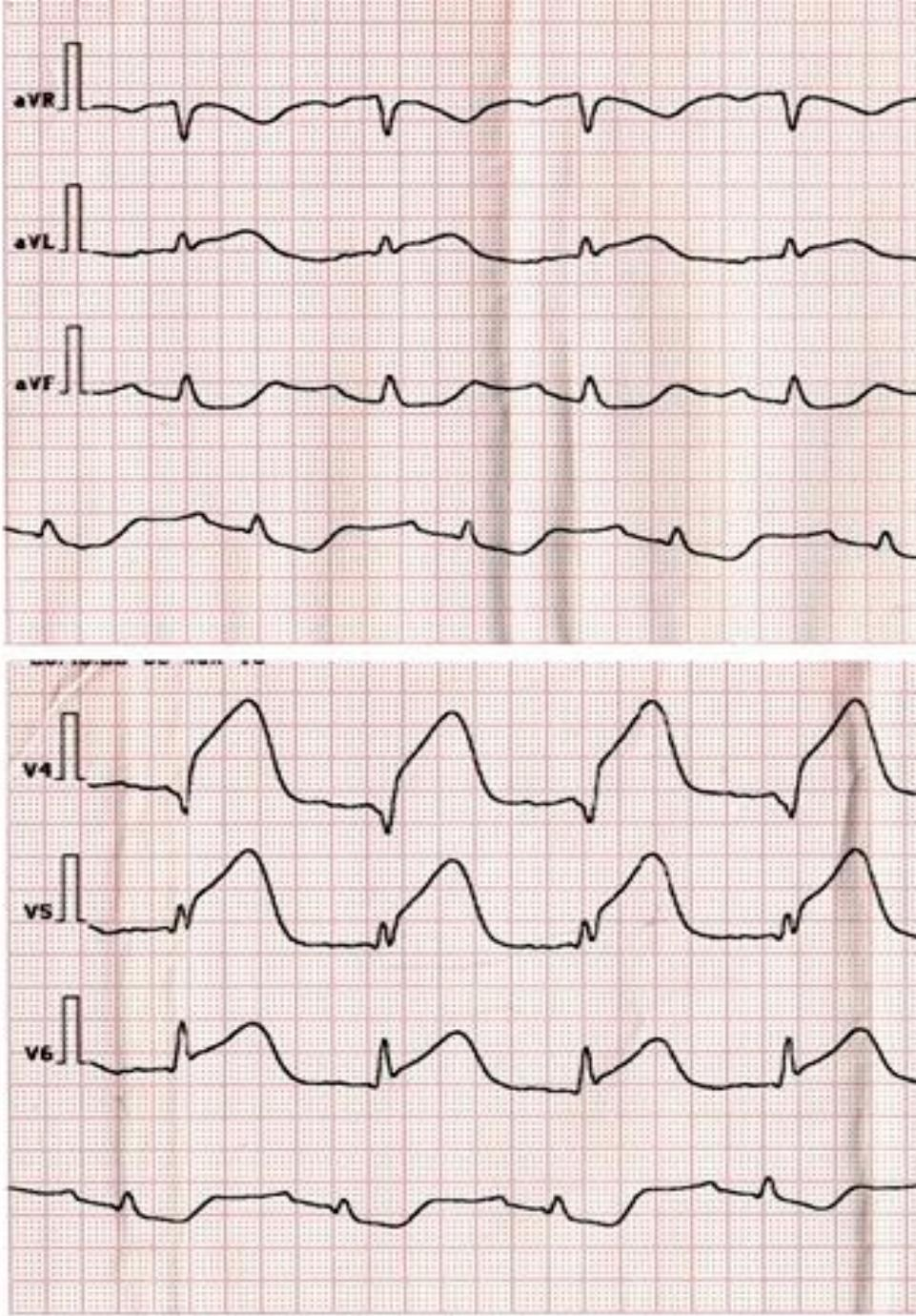

61



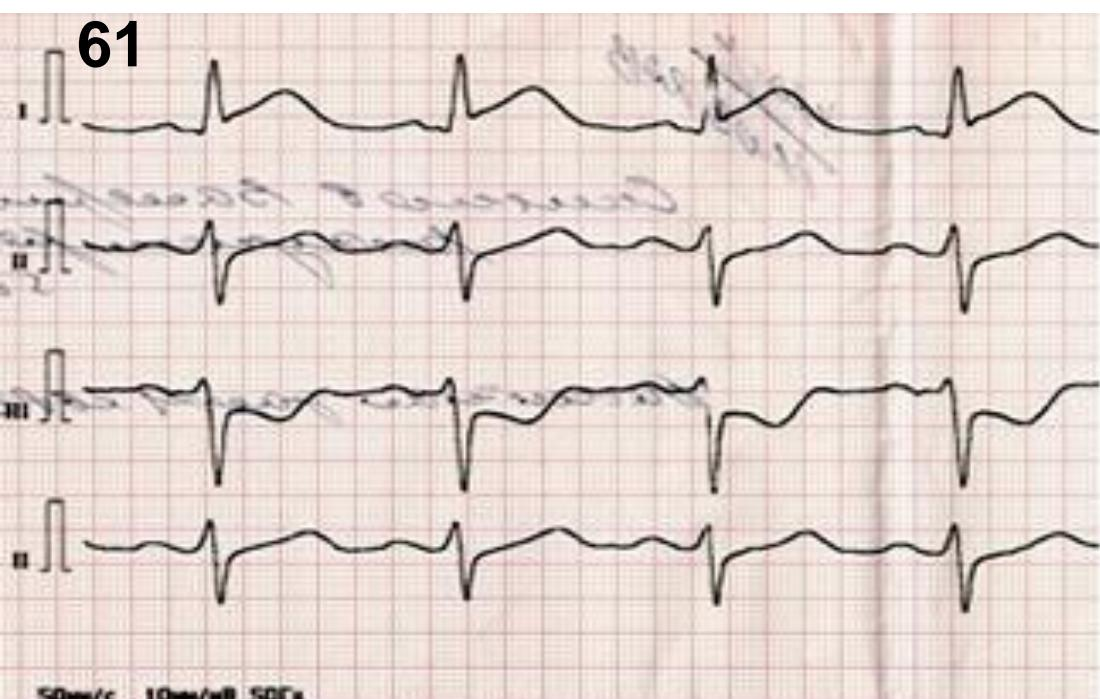

50мм/с 10мм/мВ 50Гц



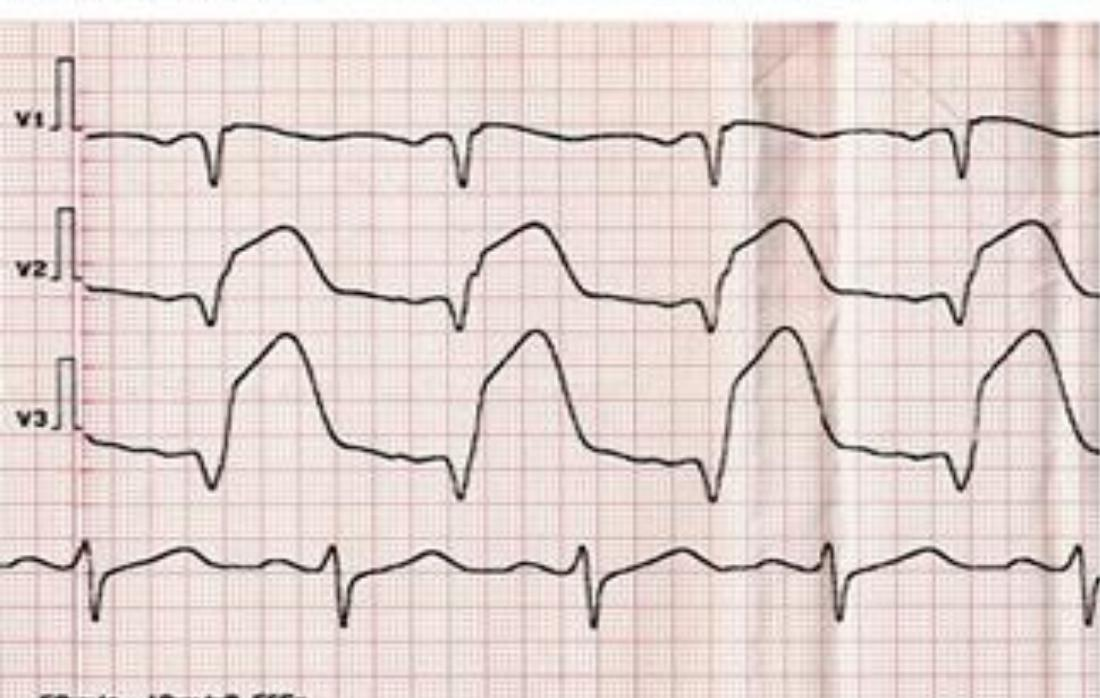

50мм/с 10мм/мВ 50Гц



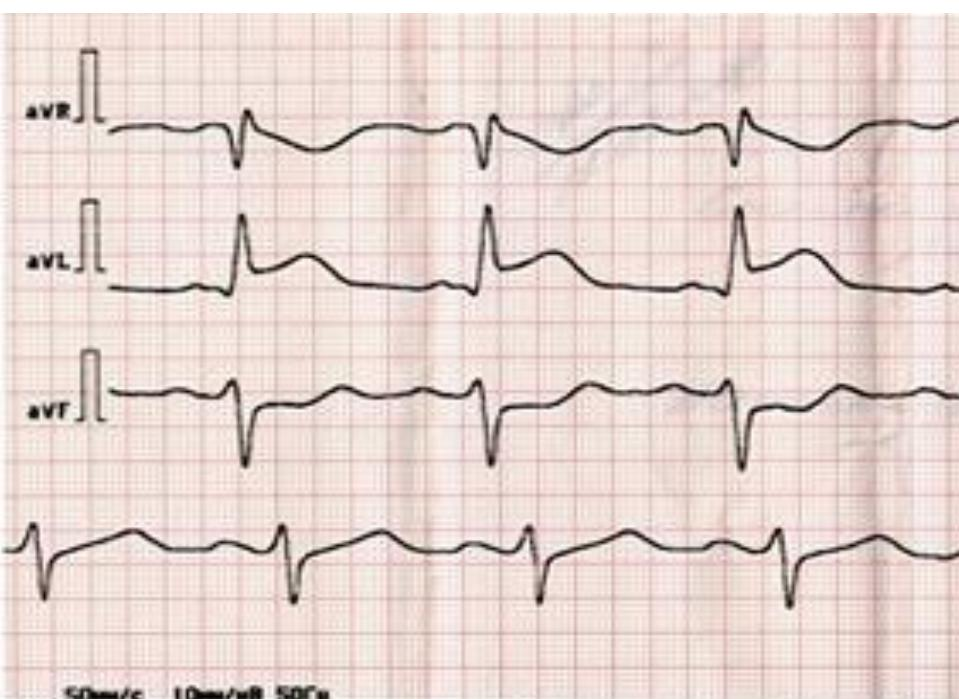

50мм/с 10мм/мВ 50Гц
23:10:09 17 мар 13



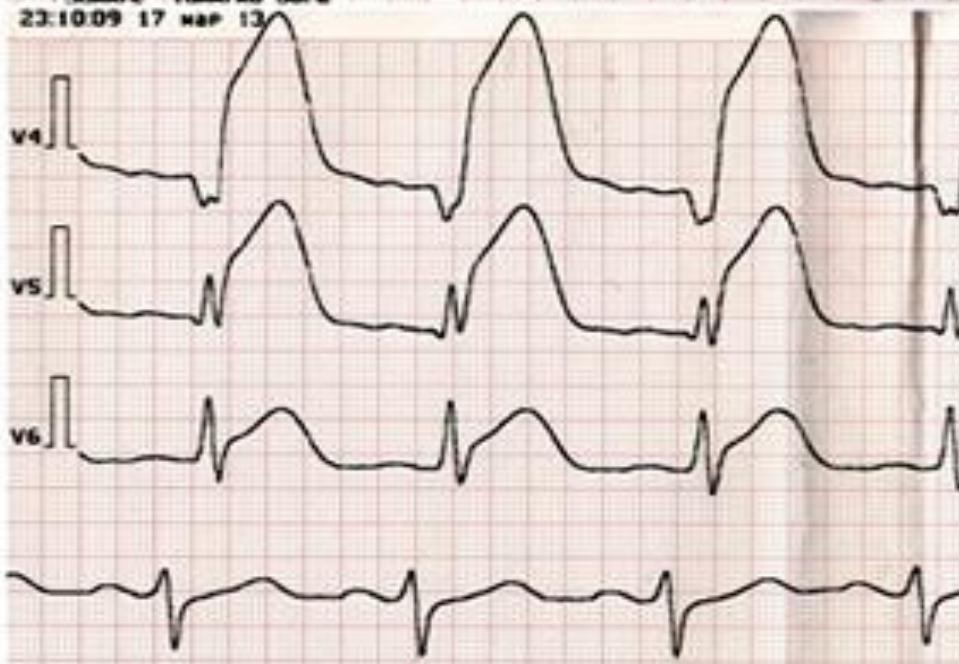

50мм/с 10мм/мВ 50Гц



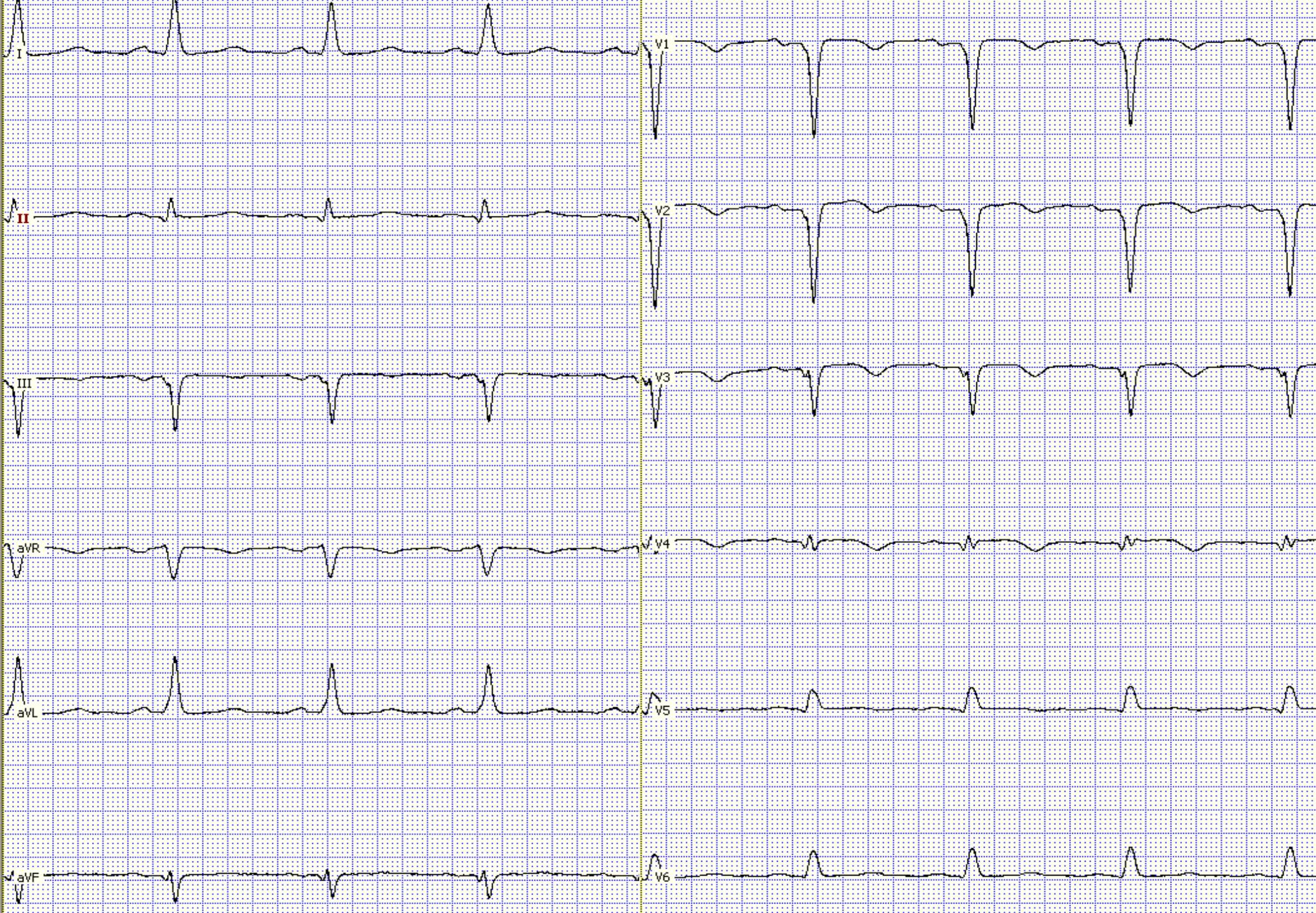

Гипертрофия правого предсердия и желудочка

