

ECG Report

DECK MOUNT

Patient Details

| | | | | | |
|-------|------------|-------|----------|---------|------|
| Name: | hotshot | Age: | 12 | Gender: | Male |
| Date: | 2025-11-10 | Time: | 12:52:46 | | |

Report Overview

| | |
|---------------------|---------|
| Maximum Heart Rate: | 0 bpm |
| Minimum Heart Rate: | 0 bpm |
| Average Heart Rate: | 119 bpm |

OBSERVATION

| Interval Names | Observed Values | Standard Range |
|----------------|-----------------|--------------------|
| Heart Rate | 119 bpm | 60-100 |
| PR Interval | 163 ms | 120 ms - 200 ms |
| QRS Complex | 64 ms | 70 ms - 120 ms |
| QT Interval | 486 ms | 300 ms - 450 ms |
| QTC Interval | 506 ms | 300 ms - 450 ms |
| QRS Axis | --° | Normal |
| ST Segment | -2 mV | -0.5 mV to +1.0 mV |

ECG Report Conclusion

| S.No. | Conclusion |
|-------|----------------------|
| 1 | Tachycardia detected |
| 2 | Normal PR interval |
| 3 | Normal QRS duration |
| 4 | Low HRV |
| 5 | --- |
| 6 | --- |
| 7 | --- |
| 8 | --- |

Name: hotshot

HR : 119 bpm

P/QRS/T : --°/0°/--°

Age: 12

PR : 163 ms

RV5/SV1 : 1.74/0.91 mV

Gender: Male

QRS : 64 ms

SV1+RV5 : 2.65 mV

Date: 2025-11-10
Time: 12:52:46

RR : 504 ms

ST : -2 mV

QT : 486 ms

QTc : 506 ms



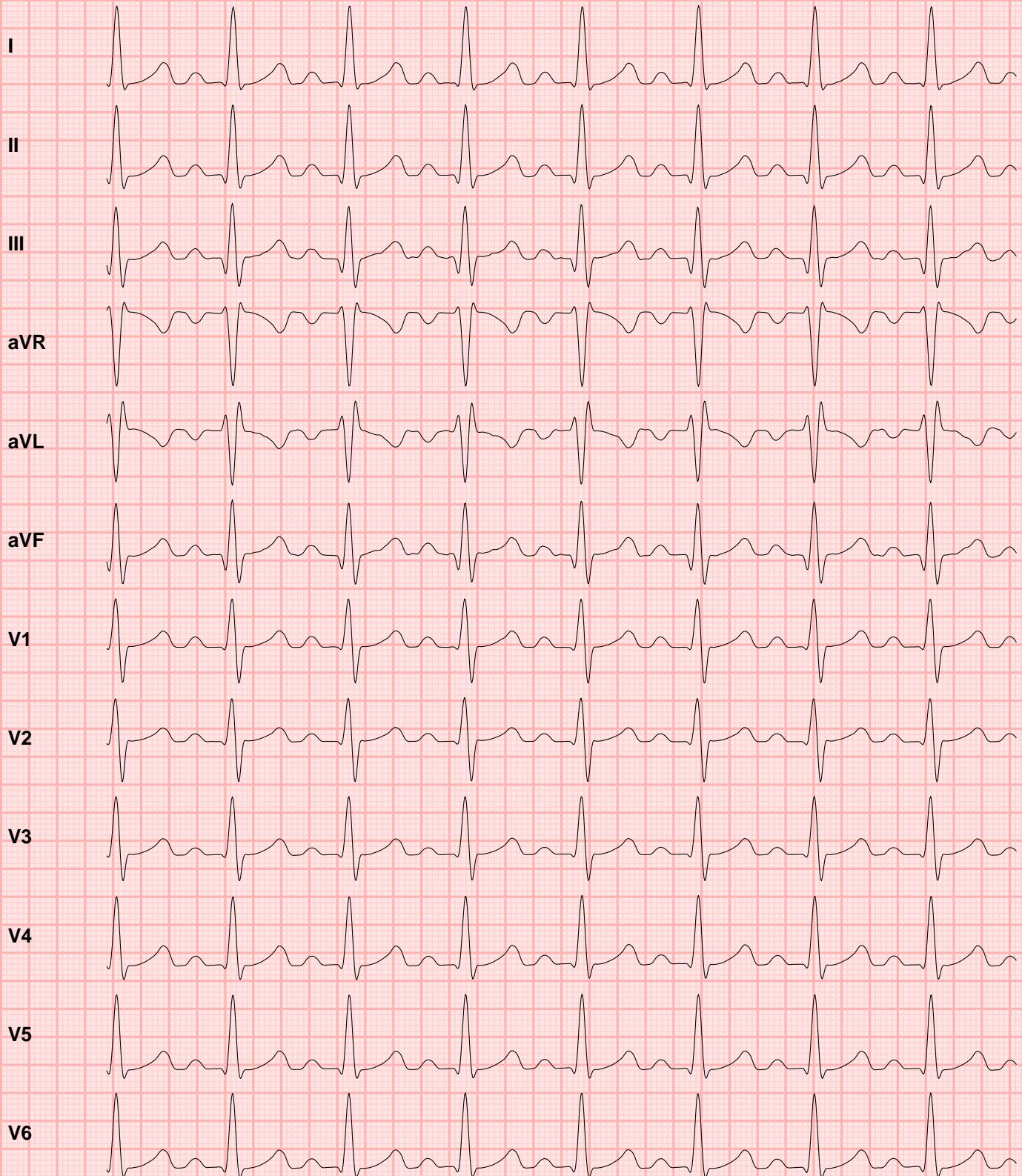

◆ CONCLUSION ◆

- | | |
|-------------------------|-----------------------|
| 1. Tachycardia detected | 2. Normal PR interval |
| 3. Normal QRS duration | 4. Low HRV |
| 5. --- | 6. --- |
| 7. --- | 8. --- |

Doctor Name: control

Doctor Sign: