

Patient Details

| | | | | | |
|-------|------------|-------|----------|---------|------|
| Name: | bakar | Age: | 19 | Gender: | Male |
| Date: | 2025-10-30 | Time: | 13:51:25 | | |

Report Overview

| | |
|---------------------|---------|
| Maximum Heart Rate: | 0 bpm |
| Minimum Heart Rate: | 0 bpm |
| Average Heart Rate: | 120 bpm |

OBSERVATION

| Interval Names | Observed Values | Standard Range |
|----------------|-----------------|-----------------|
| Heart Rate | 120 bpm | 60-100 |
| PR Interval | 162 ms | 120 ms - 200 ms |
| QRS Complex | 64 ms | 70 ms - 120 ms |
| QT Interval | 466 ms | 300 ms - 450 ms |
| QTC Interval | 486 ms | 300 ms - 450 ms |
| QRS Axis | --° | Normal |
| ST Interval | -2 ms | 80 ms - 120 ms |

ECG Report Conclusion

| S.No. | Conclusion |
|-------|----------------------|
| 1 | Tachycardia detected |
| 2 | Normal PR interval |
| 3 | Normal QRS duration |
| 4 | Low HRV |
| 5 | --- |
| 6 | --- |
| 7 | --- |
| 8 | --- |

Name: bakar

Age: 19

Gender: Male

HR : 120 bpm

PR : 162 ms

QRS: 64 ms

RR : 500 ms

P/QRS/T = 1342/12015/3191

RV5/SV1 = 1.758/0.936

QT : 466 ms

QTc: 486 ms

ST : -2 ms

RV5+SV1 = 2.695

QTCF = 0.049



Date: 2025-10-30

Time: 13:51:25



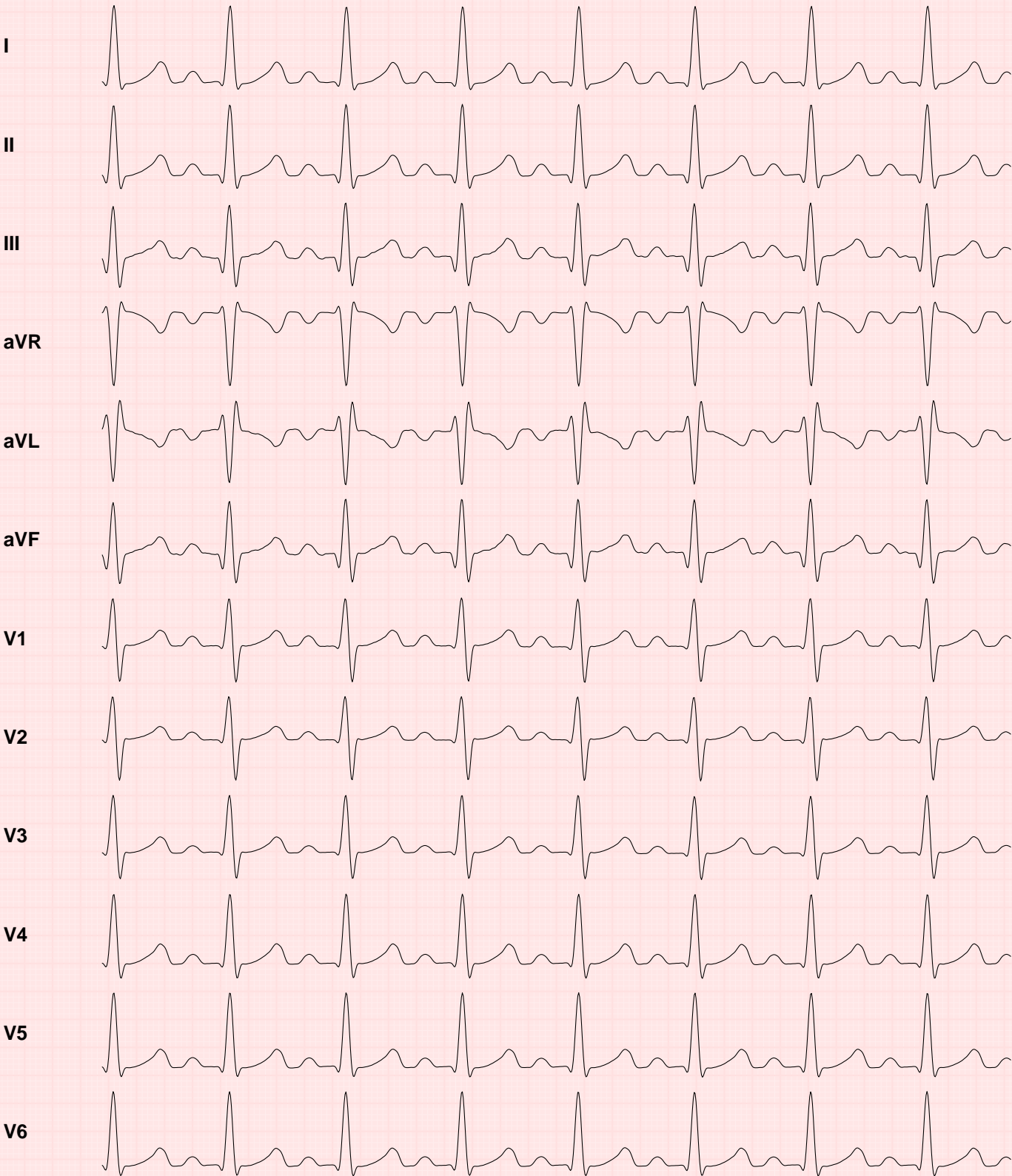

◆ CONCLUSION ◆

- | | |
|-------------------------|-----------------------|
| 1. Tachycardia detected | 2. Normal PR interval |
| 3. Normal QRS duration | 4. Low HRV |
| 5. --- | 6. --- |
| 7. --- | 8. --- |

Doctor Name: divyanshg

Doctor Sign: