

# ECG Report

**DECK MOUNT**

## Patient Details

Name:	hotshot	Age:	12	Gender:	Male
Date:	2025-11-10	Time:	12:56:30		

## Report Overview

Maximum Heart Rate:	0 bpm
Minimum Heart Rate:	0 bpm
Average Heart Rate:	120 bpm

## OBSERVATION

Interval Names	Observed Values	Standard Range
Heart Rate	120 bpm	60-100
PR Interval	162 ms	120 ms - 200 ms
QRS Complex	65 ms	70 ms - 120 ms
QT Interval	453 ms	300 ms - 450 ms
QTC Interval	473 ms	300 ms - 450 ms
QRS Axis	--°	Normal
ST Segment	-2 mV	-0.5 mV to +1.0 mV

## ECG Report Conclusion

S.No.	Conclusion
1	Tachycardia detected
2	Normal PR interval
3	Normal QRS duration
4	Low HRV
5	---
6	---
7	---
8	---

Name: hotshot

HR : 120 bpm

P/QRS/T : --°/0°/--°

Age: 12

PR : 162 ms

RV5/SV1 : 1.72/0.91 mV

Gender: Male

QRS : 65 ms

SV1+RV5 : 2.63 mV

Date: 2025-11-10

RR : 500 ms

Time: 12:56:30

QT : 453 ms

ST : -2 mV

QTc : 473 ms

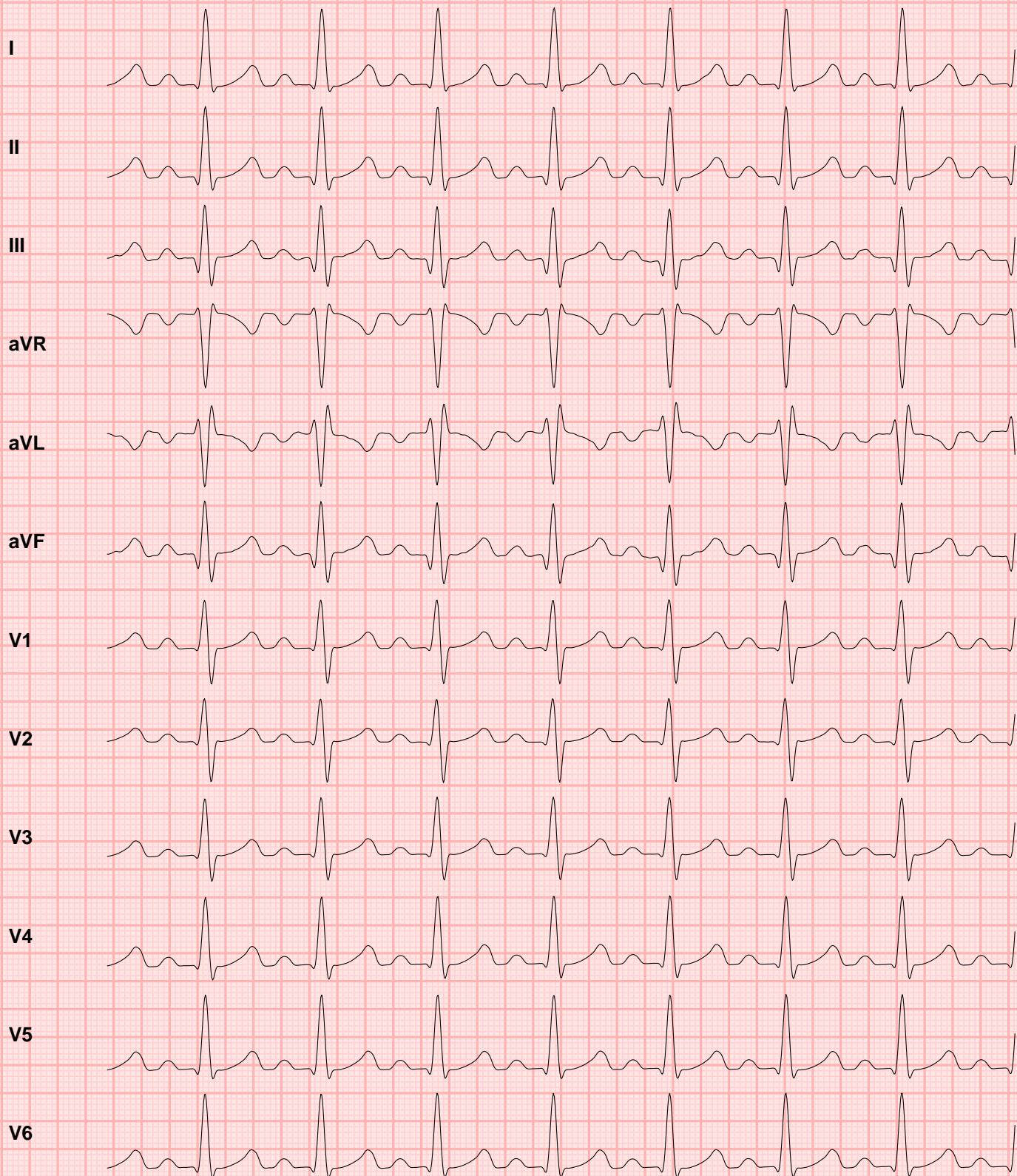

**◆ CONCLUSION ◆**

- |                         |                       |
|-------------------------|-----------------------|
| 1. Tachycardia detected | 2. Normal PR interval |
| 3. Normal QRS duration  | 4. Low HRV            |
| 5. ---                  | 6. ---                |
| 7. ---                  | 8. ---                |

Doctor Name: control

Doctor Sign: