

ECG Report

DECK MOUNT

Patient Details

| | | | | | |
|-------|------------|-------|----------|---------|------|
| Name: | asdf | Age: | 22 | Gender: | Male |
| Date: | 2025-09-25 | Time: | 09:37:34 | | |

Report Overview

| | |
|---------------------|--------|
| Maximum Heart Rate: | 0 bpm |
| Minimum Heart Rate: | 0 bpm |
| Average Heart Rate: | 62 bpm |

OBSERVATION

| Interval Names | Observed Values | Standard Range |
|----------------|-----------------|-----------------|
| Heart Rate | 62 bpm | 60-100 |
| PR Interval | 160 ms | 120 ms - 200 ms |
| QRS Complex | 62 ms | 70 ms - 120 ms |
| QT Interval | 380 ms | 300 ms - 450 ms |
| QTC Interval | 0 ms | 300 ms - 450 ms |
| QRS Axis | --° | Normal |
| ST Interval | 0 ms | 80 ms - 120 ms |

ECG Report Conclusion

| S.No. | Conclusion |
|-------|--|
| 1 | Sinus Rhythm |
| 2 | PAC (Premature Supraventricular Contraction) |
| 3 | Couplet of PAC |
| 4 | PAC Trigeminy |
| 5 | Supraventricular Tachycardia |

Name: asdf
Age: 22
Gender: Male

HR : 62 bpm
PR : 160 ms
QRS: 62 ms
QT : 380 ms
QTc: 0 ms
ST : 0 ms

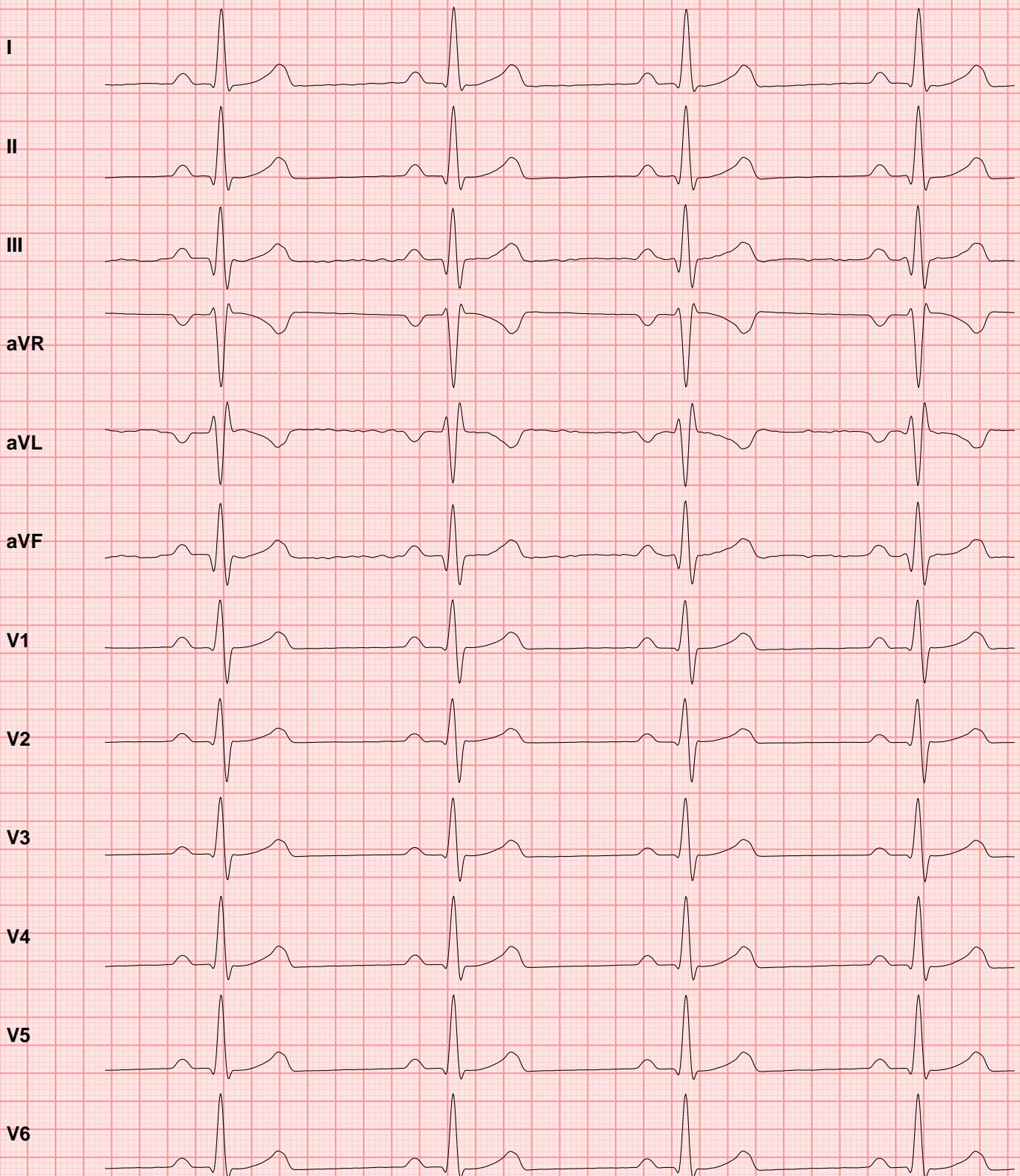

**◆ CONCLUSION ◆**

- | | |
|--------------------|---------------------|
| 1. Sinus Rhythm | 4. PAC Trigeminy |
| 2. PAC (Premature) | 5. Supraventricular |
| 3. Couplet of PAC | 6. Normal ECG |

Doctor Name: asdf

Doctor Sign: