| Patient Information                                                                                                                                                                                    | Screening Summary                                                                                           |
|--------------------------------------------------------------------------------------------------------------------------------------------------------------------------------------------------------|-------------------------------------------------------------------------------------------------------------|
| <p><b>Name:</b> pri</p> <p><b>Email:</b> priv0907@gmail.com</p> <p><b>Age:</b> 9</p> <p><b>Gender:</b> Prefer not to say</p> <p><b>Phone:</b> 1887287382</p> <p><b>Scan Time:</b> 2026-06-23 14:20</p> | <p><b>Prediction:</b> Mild DR</p> <p><b>Confidence:</b> 99.2%</p> <p><b>Risk Assessment:</b> Low-Medium</p> |

Retinal Fundus Image & Explainable AI Visualization



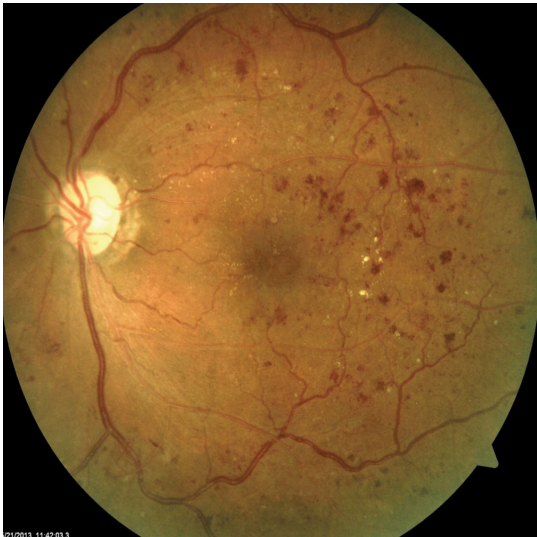

Original Scan Preview



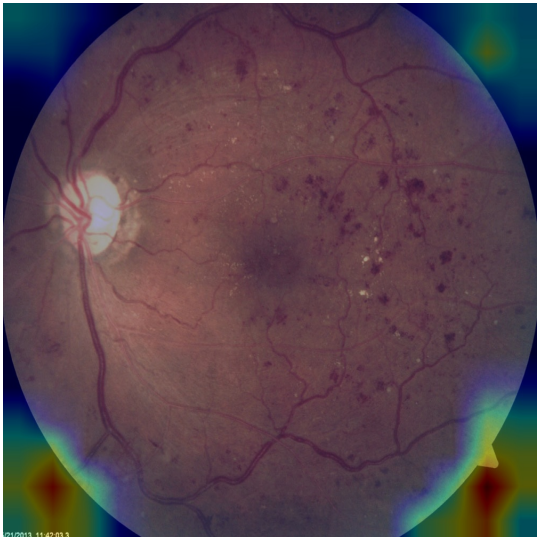

Grad-CAM Explainability Heatmap

*Note: Warm-colored regions in the heatmap represent features (hemorrhages, microaneurysms, or abnormal vessel growth) that influenced the AI screening prediction.*

DR Severity Progression Over Time



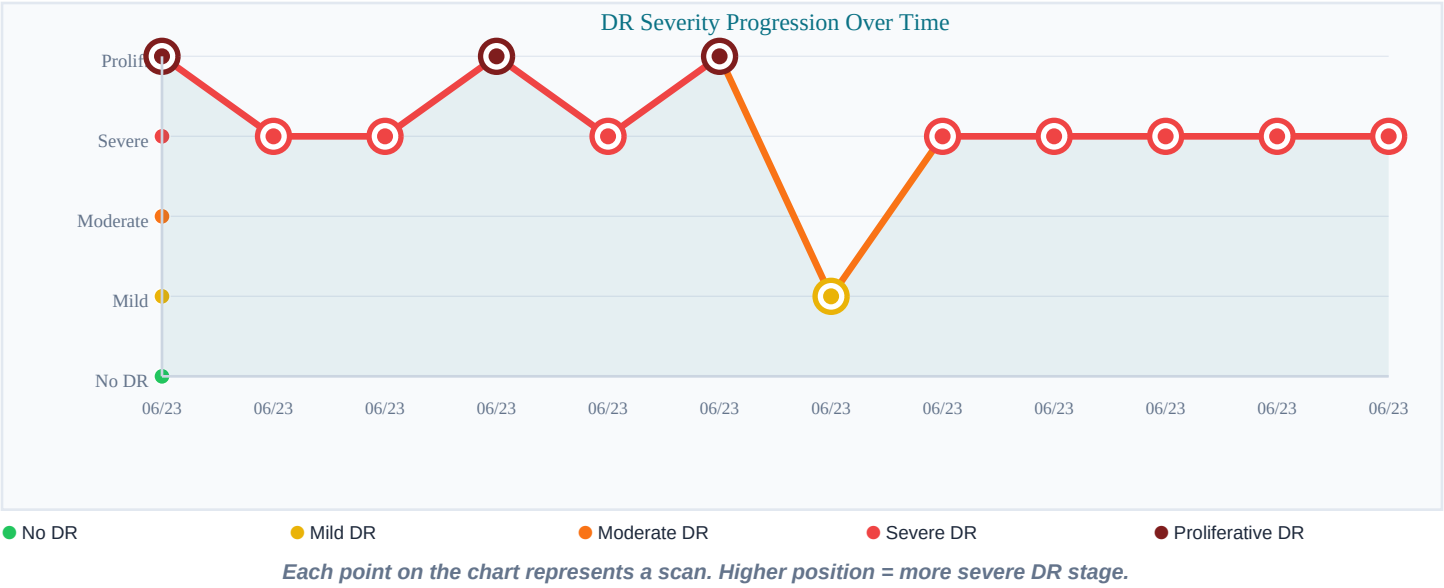

### Clinical Analysis & Findings

**AI Clinical Finding:** Early diabetic retinopathy signs present. Tiny microaneurysms detected in the retinal region. Vision is typically unaffected at this stage.

**Summary Assessment:** Mild diabetic retinopathy detected. Maintain strict diabetes control and schedule a follow-up eye examination within 6–12 months.

#### Recommended Actions:

- Maintain strict blood glucose control.
- Schedule regular eye examinations every 6–12 months.
- Monitor vision changes and report any symptoms immediately.
- Follow your doctor's recommendations for diabetes, blood pressure, and cholesterol management.
- Lifestyle modifications such as healthy eating, exercise, and smoking cessation are strongly recommended.

**CRITICAL MEDICAL DISCLAIMER:** This screening assisting report is generated by a deep learning artificial intelligence model trained on synthetic retinal data. It is intended solely for screening assistance and does not replace a comprehensive clinical ophthalmic evaluation. It is NOT an absolute medical diagnosis. The clinical findings must be verified by a board-certified ophthalmologist or specialist before any visual care intervention or treatment decisions are made.