Patient Information	Screening Summary
Name: pri Email: priv0907@gmail.com Age: 20 Gender: Female Phone: 9838734938 Scan Time: 2026-06-23 13:52	Prediction: Proliferative DR Confidence: 70.6% Risk Assessment: Critical

Retinal Fundus Image & Explainable AI Visualization



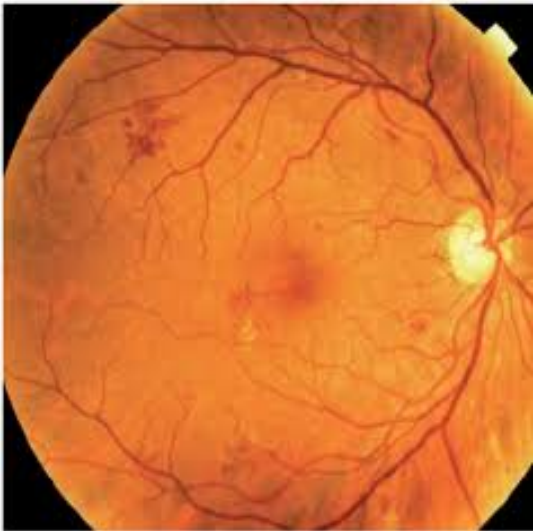

Original Scan Preview



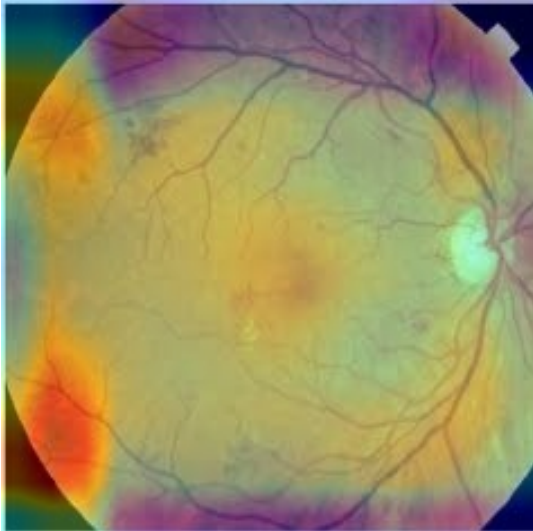

Grad-CAM Explainability Heatmap

Note: Warm-colored regions in the heatmap represent features (hemorrhages, microaneurysms, or abnormal vessel growth) that influenced the AI screening prediction.

DR Severity Progression Over Time



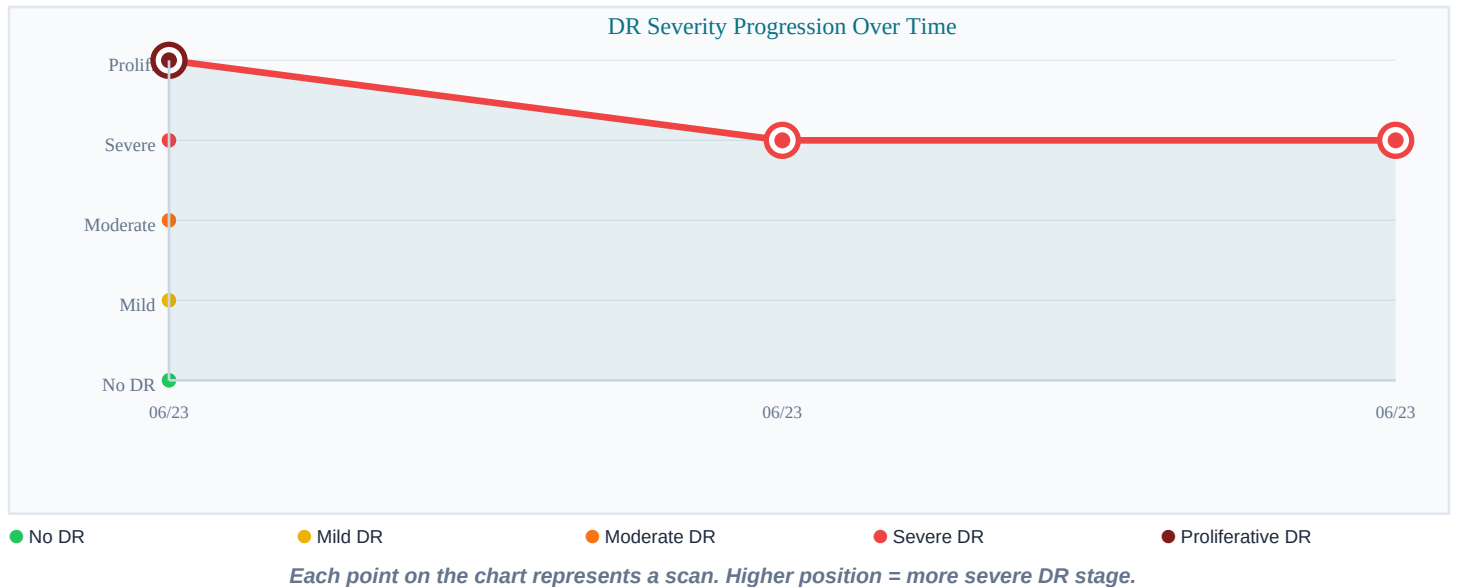

Clinical Analysis & Findings

AI Clinical Finding: Advanced proliferative diabetic retinopathy. Abnormal neovascularisation streaks and extensive lesions present. Immediate intervention is required.

Summary Assessment: Proliferative diabetic retinopathy detected. Immediate specialist evaluation is recommended. Early treatment can significantly reduce the risk of severe vision loss.

Recommended Actions:

- Seek immediate evaluation by an ophthalmologist or retina specialist.
- Early treatment is critical to reduce the risk of vision loss.
- Treatment options such as laser therapy, anti-VEGF injections, or surgery may be required.
- Maintain strict blood sugar, blood pressure, and cholesterol control.
- Seek urgent medical care if you experience sudden vision loss, flashes, floaters, or shadows in your vision.

CRITICAL MEDICAL DISCLAIMER: This screening assisting report is generated by a deep learning artificial intelligence model trained on synthetic retinal data. It is intended solely for screening assistance and does not replace a comprehensive clinical ophthalmic evaluation. It is NOT an absolute medical diagnosis. The clinical findings must be verified by a board-certified ophthalmologist or specialist before any visual care intervention or treatment decisions are made.