Patient Information	Screening Summary
Name: pri Email: priv0907@gmail.com Age: 9 Gender: Prefer not to say Phone: 1887287382 Scan Time: 2026-06-23 14:11	Prediction: Mild DR Confidence: 99.1% Risk Assessment: Low-Medium

Retinal Fundus Image & Explainable AI Visualization



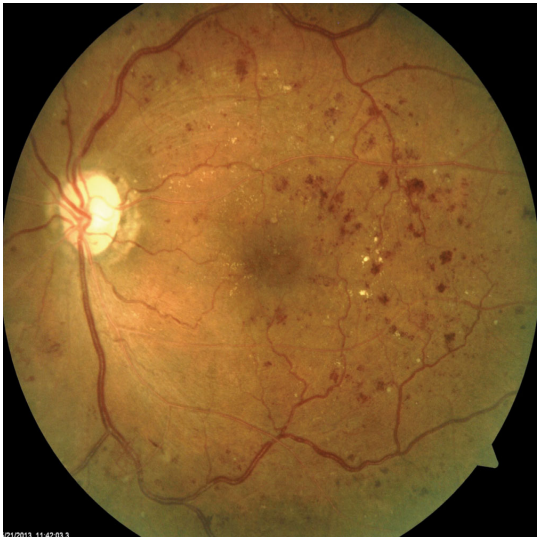

Original Scan Preview



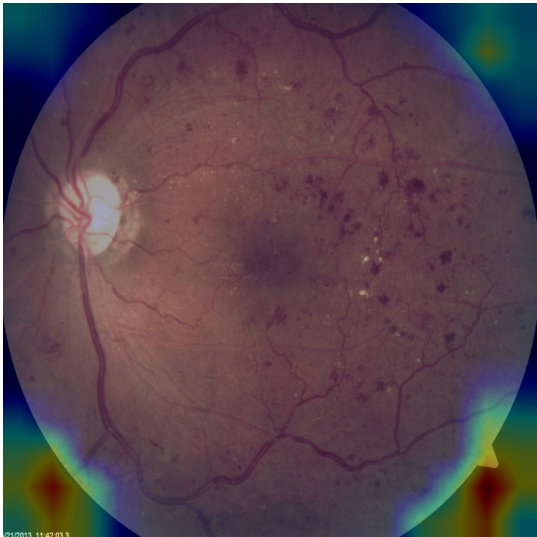

Grad-CAM Explainability Heatmap

Note: Warm-colored regions in the heatmap represent features (hemorrhages, microaneurysms, or abnormal vessel growth) that influenced the AI screening prediction.

DR Severity Progression Over Time



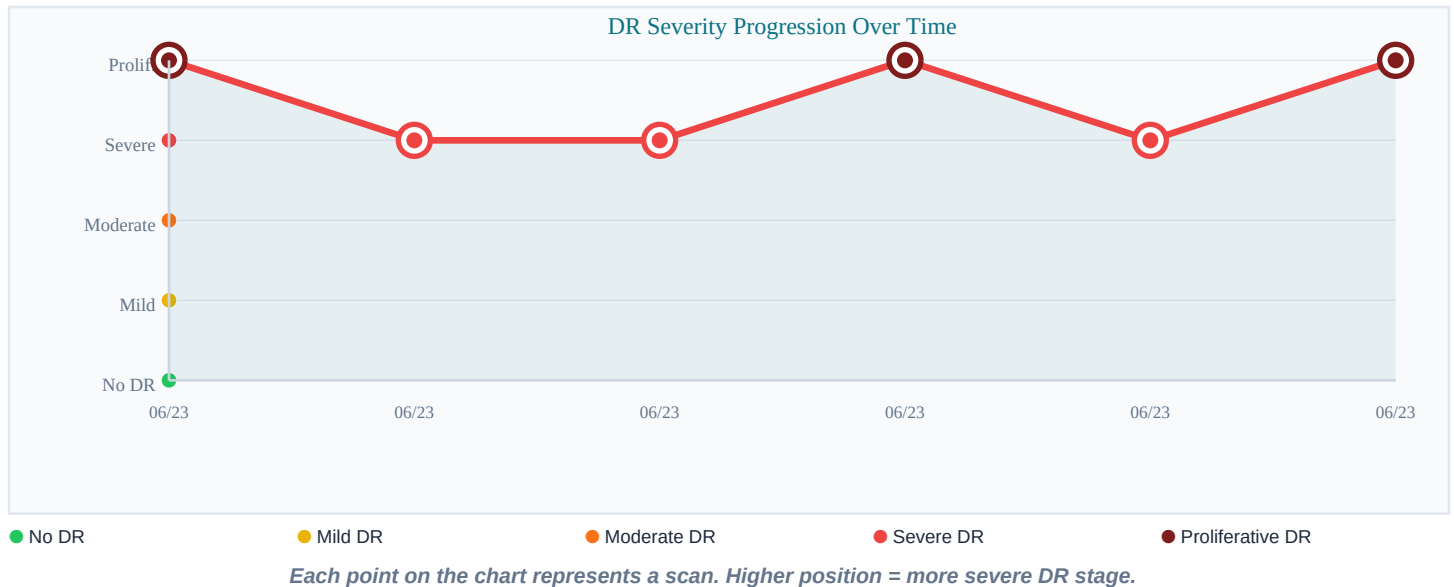

Clinical Analysis & Findings

AI Clinical Finding: Early diabetic retinopathy signs present. Tiny microaneurysms detected in the retinal region. Vision is typically unaffected at this stage.

Summary Assessment: Mild diabetic retinopathy detected. Maintain strict diabetes control and schedule a follow-up eye examination within 6–12 months.

Recommended Actions:

- Maintain strict blood glucose control.
- Schedule regular eye examinations every 6–12 months.
- Monitor vision changes and report any symptoms immediately.
- Follow your doctor's recommendations for diabetes, blood pressure, and cholesterol management.
- Lifestyle modifications such as healthy eating, exercise, and smoking cessation are strongly recommended.

CRITICAL MEDICAL DISCLAIMER: This screening assisting report is generated by a deep learning artificial intelligence model trained on synthetic retinal data. It is intended solely for screening assistance and does not replace a comprehensive clinical ophthalmic evaluation. It is NOT an absolute medical diagnosis. The clinical findings must be verified by a board-certified ophthalmologist or specialist before any visual care intervention or treatment decisions are made.