Patient Information	Screening Summary
Name: pri Email: priv0907@gmail.com Age: 9 Gender: Prefer not to say Phone: 1887287382 Scan Time: 2026-06-23 14:08	Prediction: Severe DR Confidence: 78.0% Risk Assessment: High

Retinal Fundus Image & Explainable AI Visualization



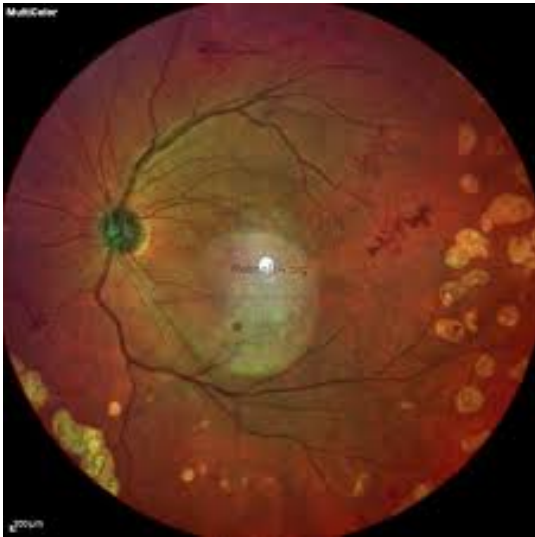

Original Scan Preview



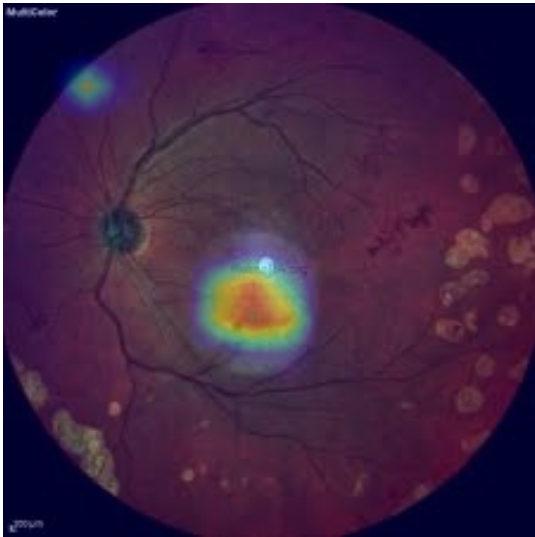

Grad-CAM Explainability Heatmap

Note: Warm-colored regions in the heatmap represent features (hemorrhages, microaneurysms, or abnormal vessel growth) that influenced the AI screening prediction.

DR Severity Progression Over Time



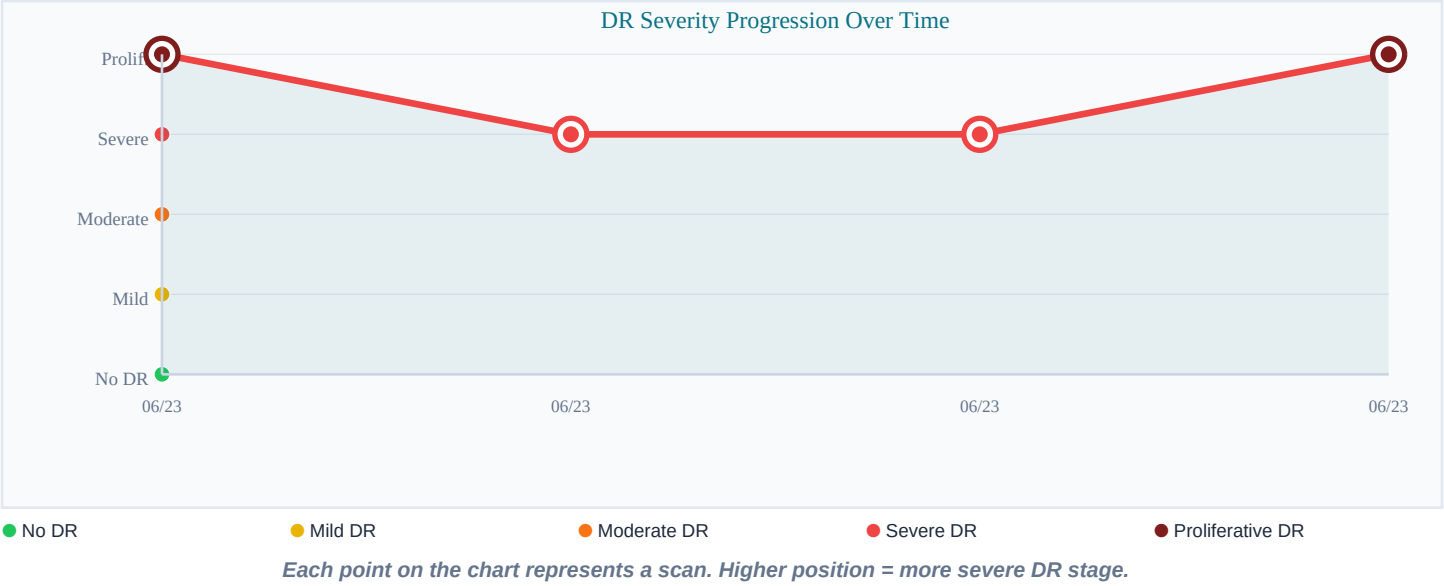

Clinical Analysis & Findings

AI Clinical Finding: Significant diabetic retinopathy. Dense microaneurysms, hemorrhages, and cotton-wool spots indicate significant ischaemic risk. Urgent review required.

Summary Assessment: Severe diabetic retinopathy detected. An urgent consultation with an ophthalmologist is strongly recommended to prevent vision deterioration.

Recommended Actions:

- Arrange an urgent ophthalmology consultation.
- Frequent retinal monitoring is necessary.
- Discuss possible treatment options with your eye specialist.
- Strictly manage diabetes and associated health conditions.
- Seek immediate medical attention if sudden vision changes occur.

CRITICAL MEDICAL DISCLAIMER: This screening assisting report is generated by a deep learning artificial intelligence model trained on synthetic retinal data. It is intended solely for screening assistance and does not replace a comprehensive clinical ophthalmic evaluation. It is NOT an absolute medical diagnosis. The clinical findings must be verified by a board-certified ophthalmologist or specialist before any visual care intervention or treatment decisions are made.