Ductile Fracture (cup-and-cone) smaller face -- necked down first

fibrous zone
(voids nucleate, grow, coalesce)



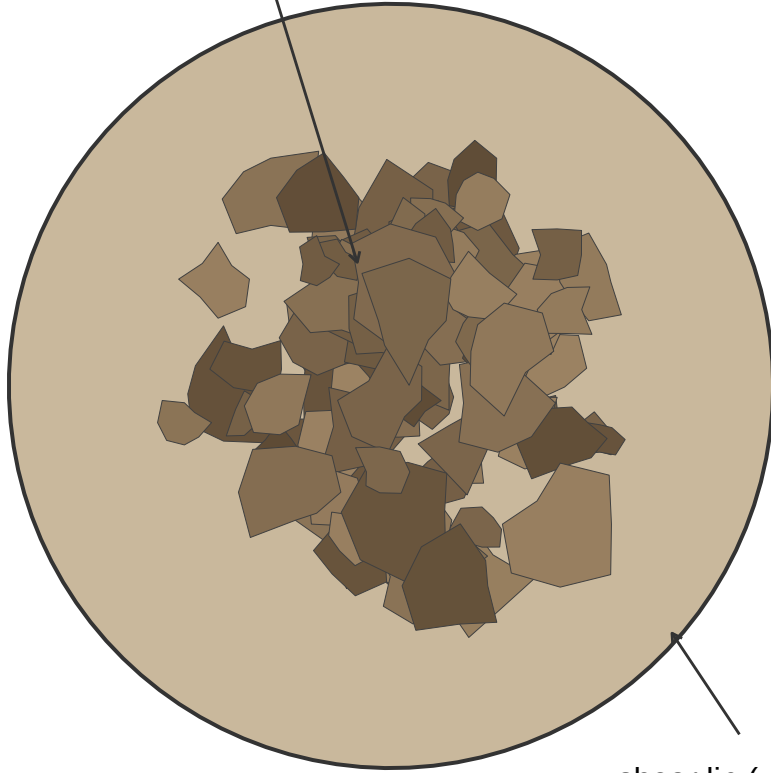

shear lip (~45 deg,
final shear separation)

Brittle Fracture (cleavage) full original diameter -- no necking

flat, bright, crystalline
(little/no plastic deformation)

