
PACIENTE: ESTEBAN ALVAREZ ZULUAGA

Sura

FECHA: 2024-02-02

EDAD: 18 años

1034988763

CONCLUSIONES

Bien

Martha Luz
RM-5-1382-97
Oftalmólogo y Corneólogo CES

Name: **ALVAREZ ZULUAGA, ESTEBAN** OD OS
ID: 1034988763 Exam Date: 02-Feb-24 02-Feb-24 CZMI
DOB: 03-Nov-05 Exam Time: 12:56 PM 12:57 PM
Gender: Male Serial Number: 6000-11514 6000-11514
Technician: Operator, Cirrus Signal Strength: 10/10 10/10



ONH and RNFL OU Analysis: Optic Disc Cube 200x200 OD ● ● OS



	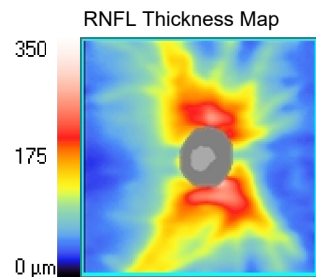 OD	OS
Average RNFL Thickness	113 μm	114 μm
RNFL Symmetry	90%	
Rim Area	1.36 mm^2	1.39 mm^2
Disc Area	1.67 mm^2	1.63 mm^2
Average C/D Ratio	0.43	0.37
Vertical C/D Ratio	0.41	0.31
Cup Volume	0.078 mm^3	0.050 mm^3



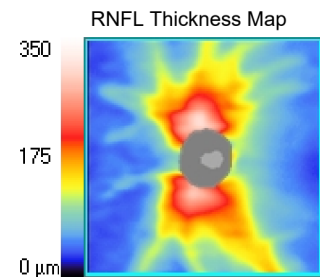

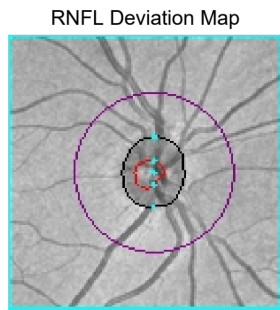

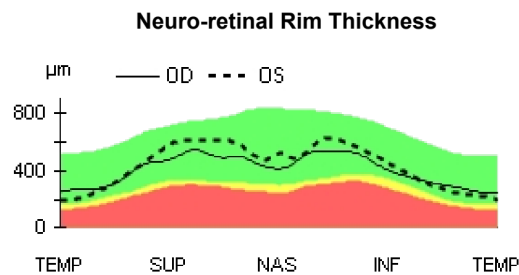

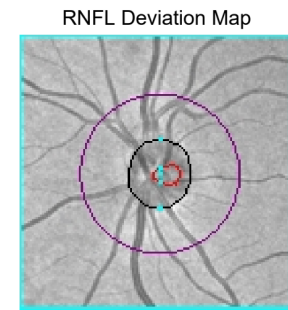

Disc Center(0.15,0.03)mm
Extracted Horizontal Tomogram



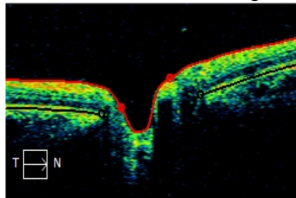

Disc Center(0.03,0.00)mm
Extracted Horizontal Tomogram



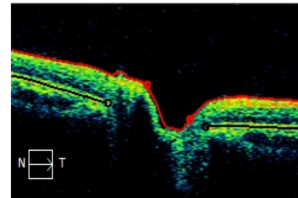

Extracted Vertical Tomogram



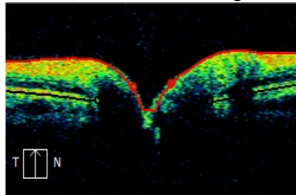

Extracted Vertical Tomogram



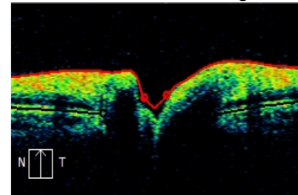

RNFL Circular Tomogram



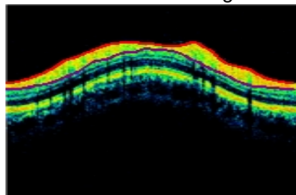

RNFL Circular Tomogram



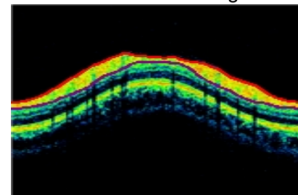

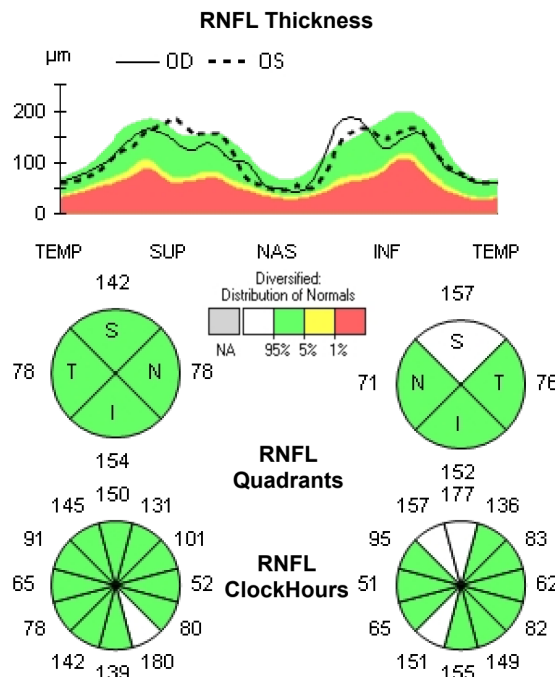

Comments

Doctor's Signature